**Supplemental Figure 1.** Animal weight during the observation period.



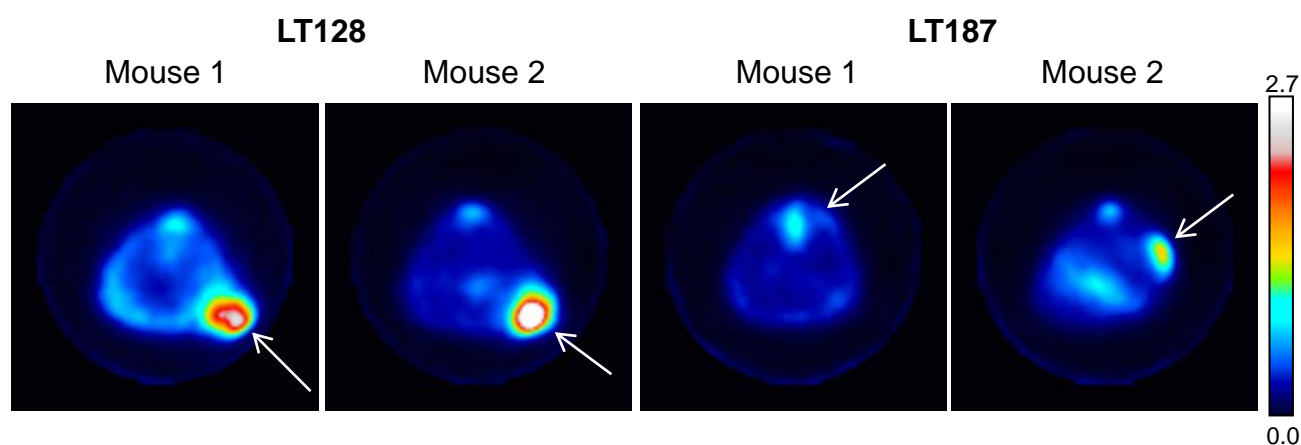

**Supplemental Figure 2.** Transaxial  $^{18}\text{F}$ -FDG PET scans of two representative LT128 and LT187 mice with same tumor dimension but different uptake. Color scale is expressed as SUV. Arrows indicate lesion.