Prospective phase II trial of prognostication by <sup>68</sup>Ga-NOTA-AE105 uPAR PET in patients with neuroendocrine neoplasms: Implications for uPAR targeted therapy

## Supplemental Figure 1:

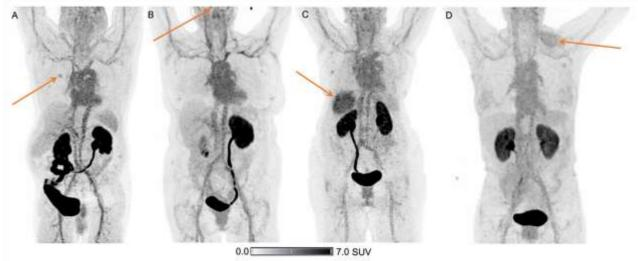

A: Arrow pointing to bronchopulmonary NET shown in Fig 1A. Tumor SUV<sub>max</sub>: 3.2. Normal liver SUV<sub>mean</sub>: 1.24. B: Arrow pointing to SI NET orbital metastasis shown in Fig 1B. Tumor SUV<sub>max</sub>: 5.8. Normal liver SUV<sub>mean</sub>: 1.42. C: Arrow pointing to pancreatic NET liver metastasis in Fig 1C. Tumor SUV<sub>max</sub>: 6.8. Normal liver SUV<sub>mean</sub>: 1.1. D: Arrow pointing to colon NEC intramuscular metastasis in Fig 1D. Tumor SUV<sub>max</sub>: 3.5. Normal liver SUV<sub>mean</sub>: 1.1.

## Supplemental Figure 2:

