Theranostics in Hematooncology

Andreas K. Buck*¹, Sebastian E. Serfling*¹, Sabrina Kraus², Samuel Samnick¹, Niklas Dreher¹, Takahiro Higuchi¹, Leo Rasche², Hermann Einsele², and Rudolf A. Werner^{1,3}

¹Department of Nuclear Medicine, University Hospital Würzburg, Würzburg, Germany; ²Department of Internal Medicine II, University Hospital Würzburg, Würzburg, Germany; and ³Russell H. Morgan Department of Radiology and Radiological Science, Johns Hopkins University School of Medicine, Baltimore, Maryland

Learning Objectives: On successful completion of this activity, participants should be able to (1) describe novel and already established radiopharmaceuticals for treatment of hematologic neoplasms such as leukemia or lymphoma; (2) explain why small molecules specifically binding to C-X-C motif chemokine receptor 4 may serve as theranostic agents, particularly for hematologic applications; and (3) describe advantages and disadvantages of lymphoma treatment using radioimmunoconjugates.

Financial Disclosure: Dr. Buck has received speaker honoraria from Novartis/AAA and PentixaPharm, is a board member/officer/trustee for PentixaPharm, and is involved in [⁶⁸Ga]Ga-Pentixafor PET Imaging in PAN Cancer (FORPAN), sponsored and planned by PentixaPharm. Dr. Werner has received speaker honoraria from Novartis/AAA and PentixaPharm, reports advisory board work for Novartis/AAA and Bayer, has received funding from the German Research Foundation (453989101, 507803309), and is involved in [⁶⁸Ga]Ga-PentixaFharm. Dr. Higuchi has received funding from the German Research Foundation (453989101). Dr. Rasche reports support from, is a consultant/advisor to, and is a meeting participant/lecturer for BMS, GSK, Pfizer, Janssen, and Amgen. The authors of this article have indicated no other relevant relationships that could be perceived as a real or apparent conflict of interest.

CME Credit: SNMMI is accredited by the Accreditation Council for Continuing Medical Education (ACCME) to sponsor continuing education for physicians. SNMMI designates each *JNM* continuing education article for a maximum of 2.0 AMA PRA Category 1 Credits. Physicians should claim only credit commensurate with the extent of their participation in the activity. For CE credit, SAM, and other credit types, participants can access this activity through the SNMMI website (http://www.snmmilearningcenter.org) through July 2026.

In the early 2000s, major clinical trials provided evidence of a favorable outcome from antibody-mediated radioimmunotherapy for hematologic neoplasms, which then led to Food and Drug Administration approval. For instance, the theranostic armamentarium for the referring hematooncologist now includes 90Y-ibritumomab tiuxetan for refractory low-grade follicular lymphoma or transformed B-cell non-Hodgkin lymphoma, as well as 131 I-tositumomab for rituximab-refractory follicular lymphoma. Moreover, the first interim results of the SIERRA phase III trial reported beneficial effects from the use of 131 I-anti-CD45 antibodies (Iomab-B) in refractory or relapsed acute myeloid leukemia. During the last decade, the concept of theranostics in hematooncology has been further expanded by C-X-C motif chemokine receptor 4-directed molecular imaging. Beyond improved detection rates of putative sites of disease, C-X-C motif chemokine receptor 4-directed PET/CT also selects candidates for radioligand therapy using \beta-emitting radioisotopes targeting the identical chemokine receptor on the lymphoma cell surface. Such image-piloted therapeutic strategies provided robust antilymphoma efficacy, along with desired eradication of the bone marrow niche, such as in patients with T- or B-cell lymphoma. As an integral part of the treatment plan, such radioligand therapy-mediated myeloablation also allows one to line up patients for stem cell transplantation, which leads to successful engraftment during the further treatment course. In this continuing education article, we provide an overview of the current advent of theranostics in hematooncology and highlight emerging clinical applications.

Key Words: theranostics; C-X-C motif chemokine receptor 4; CXCR4; lymphoma; radioimmunotherapy; hematooncology

Received Mar. 14, 2023; revision accepted May 8, 2023.

J Nucl Med 2023; 00:1–8 DOI: 10.2967/jnumed.122.265199

ueled by the favorable results of prospective clinical trials, recent years have witnessed a more widespread adoption of prostate-specific membrane antigen-targeted theranostics (1,2) or somatostatin receptor-targeted theranostics (3,4). These molecular image-guided therapeutic approaches have focused on solid tumor entities, such as prostate carcinoma or neuroendocrine neoplasms (1,4), but there is also a growing body of evidence of favorable outcomes in hematooncology (5-7). For instance, with roots back to the 80s (8), radioimmunotherapy exploits the concept of monoclonal antibodies labeled with radioisotopes, thereby allowing for β-emission mediated by antigenic binding sites that are overexpressed on the tumor cell surface but not in unaffected tissue (9,10). In this regard, radiolabeled CD20 antibodies that are conjugated to ⁹⁰Y or ¹³¹I have been extensively evaluated in clinical trials (5,6), leading to overall response rates of up to 80% in patients with B-cell lymphoma (6) and durable remissions for years (11). Not surprisingly, these beneficial results of radioimmunotherapy then led to the Food and Drug Administration approval of nonmyeloablative antibody-mediated hot treatments, including 90Y-ibritumomab tiuxetan (Zevalin; Acrotech Biopharma) for refractory low-grade follicular lymphoma or transformed B-cell non-Hodgkin lymphoma (NHL), as well as ¹³¹I-tositumomab (Bexxar; GlaxoSmithKline) for rituximabrefractory follicular lymphoma (12,13). In patients scheduled for radioimmunotherapy, pretherapeutic imaging has also allowed estimation of absorbed doses to tumor and normal organs, thereby rendering radioimmunotherapy a true theranostic approach (6,14).

In the last decade, however, novel peptide-based tracers targeting the C-X-C motif chemokine receptor 4 (CXCR4) have been applied in varying hematooncologic scenarios, including ⁶⁸Ga-pentixafor

For correspondence or reprints, contact Andreas K. Buck (buck_a@ukw.de).

^{*}Contributed equally to this work. Published online Jun. 8, 2023.

Immediate Open Access: Creative Commons Attribution 4.0 International License (CC BY) allows users to share and adapt with attribution, excluding materials credited to previous publications. License: https://creativecommons.org/licenses/by/4.0/. Details: http://jnm.snmjournals.org/site/misc/permission.xhtml.

COPYRIGHT © 2023 by the Society of Nuclear Medicine and Molecular Imaging.

for imaging and ¹⁷⁷Lu-/⁹⁰Y-pentixather for treatment (7,15,16). In a physiologic context, CXCR4 may emerge as a promising theranostic target. First, it is crucially involved in homing of stem and progenitor cells and in hematopoiesis (17,18). Second, in a pathophysiologic context, this G-protein-coupled receptor and its ligand stromal cell-derived factor 1 also mediate metastatic spread via various subcellular mechanisms, including paracrine stimulation of angiogenesis or migration of CXCR4-positive tumor cells to other organs with increasing stromal cell-derived factor 1 expression (17). As such, CXCR4-seeking radiotracers for imaging and therapy can leverage these physiologic and pathophysiologic aspects to improve diagnostic accuracy or determine the chemokine receptor extent before CXCR4-directed radioligand therapy (RLT). Systemic whole-body irradiation can then bring about antilymphoma cell kill and bone marrow (BM) eradication for hematopoietic stem cell transplantation (HSCT), in particular when combined with established radioimmunotherapeutics (NHL; Fig. 1) (7,19).

In the present review, we provide an overview of extensively tested radiolabeled immunotherapies and introduce the growing clinical applications of novel CXCR4-mediated theranostics in hematooncology.

RADIOIMMUNOTHERAPY

Concept and Targets

In patients with lymphoma, varying targets on disease manifestations have been exploited on a cellular level to deliver β-emitting radiation. For B-cell lymphoma, these include designated antigens, in particular CD20, CD22, and CD37 (9). In this article, we focus on major clinical trials that triggered Food and Drug Administration approval for selected compounds, including ⁹⁰Y-ibritumomab tiuxetan and ¹³¹I-tositumomab. We also highlight recent favorable results for ¹³¹I-anti-CD45 antibodies (¹³¹I-anti-CD45-apamistamab [Iomab-B]; Actinium Pharmaceuticals), which are currently being tested in a phase III trial on acute myeloid leukemia (AML) (20).

NHL

DeNardo et al. were among the first to apply fractionated radioimmunotherapy to refractory NHL that had been subjected to a mean of 4 previous treatment lines. ¹³¹I-labeled Lym-1, a monoclonal antibody interacting with class II histocompatibility antigens, led to a

complete response (CR) in 33%, with a mean duration of 1.2 y, along with activitydependent myeloablation (21). Mainly spearheaded by Witzig et al., clinical trials on rituximab-refractory NHL led to the approval of CD20-targeting 90Y-ibritumomab tiuxetan. Pretreatment with rituximab ensured B-cell depletion; radioimmunotherapy followed, which led to CR in 15% and a partial response (PR) in 59% (overall response rate, 74%) (22). Enrolling subjects with relapsed, refractory, or transformed CD20positive NHL, the same research group reported on a phase III trial comparing 90Yibritumomab tiuxetan with rituximab serving as a cold reference. Objective response rates were significantly higher for radioimmunotherapy (80%) than for rituximab (56%), with CR in 30% of the patients scheduled for ⁹⁰Y-ibritumomab tiuxetan (vs. only 16% in the rituximab arm). The radioimmunotherapy off-target effect most often recorded was BM toxicity with reversible myelosuppression (6). Figure 2A shows a patient with NHL achieving PR after injection of ⁹⁰Y-ibritumomab tiuxetan, along with the response rates in selected clinical trials evaluating radioimmunotherapy in lymphoma patients (Fig. 2B).

Kaminski et al. were among the first to evaluate the antilymphoma efficacy of the ¹³¹I-labeled murine anti-CD20 monoclonal antibody tositumomab in patients with refractory or transformed NHL. When compared with a patient's last qualifying chemotherapy, a single injection of the hot compound led to disease control (PR or CR) in 65%, whereas the last chemotherapy achieved such a favorable outcome in only 28%, indicating that a single ¹³¹I-tositumomab treatment is highly effective (23). In subjects experiencing progressive disease under rituximab, a phase II trial then demonstrated overall and CR rates of 65% and 38%, respectively. Median progression-free survival was more than 2 y in responders to radioimmunotherapy (24).

Follicular Lymphoma

In a phase III trial, patients with advanced stage III or IV follicular lymphoma in the first remission were randomized into a radioimmunotherapy arm (consisting of rituximab over 7 d, followed by 90Y-ibritumomab tiuxetan) or no treatment. CD20-targeted radioimmunotherapy doubled progression-free survival, with a high PR-to-CR rate, leading to a final response rate of 87%, Again, the most commonly observed side effects were hematologic, with a grade of at least 3 in 8% (25). In a follow-up study evaluating long-term response, the time to the next treatment was 8.1 y for patients who had received radioimmunotherapy, a time that was significantly prolonged when compared with the control arm without treatment (time to next treatment, 3 y) (26). In a phase III trial initiated by the Southwest Oncology Group and by Cancer and Leukemia Group B (SWOG S0016), 554 treatment-naïve subjects with advanced follicular lymphoma received cyclophosphamide, doxorubicin, vincristine, and prednisone (CHOP) along with immunotherapy using cold rituximab (CHOP-R). In the comparative arm, CHOP was combined with ¹³¹I-tositumomab consolidation (CHOP-radioimmunotherapy). Over 24 mo, however, both protocols achieved comparable progression-free survival (CHOP-R, 76%, vs. CHOPradioimmunotherapy, 80%) and overall survival rates (CHOP-R, 97%, vs. CHOP-radioimmunotherapy, 93%) (27).

FIGURE 1. Structures of established (188 Re-CD66 antibodies, 90 Y-ibritumomab tiuxetan) and novel (68 Ga-pentixafor, 90 Y-pentixather) theranostic agents applied in hematooncology.

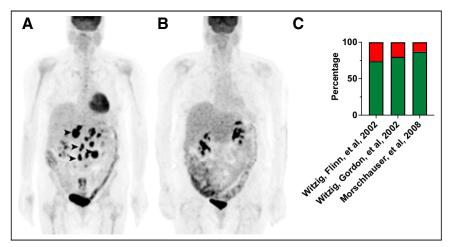

FIGURE 2. Patient with NHL treated with ⁹⁰Y-ibritumomab tiuxetan. (A) Pretherapeutic maximum-intensity projection derived from ¹⁸F-FDG PET revealed multiple lymphoma manifestations in abdomen (arrowheads). (B) PR with inactive disease was achieved as visualized on ¹⁸F-FDG PET at 3-mo follow-up. (Modified from (67).) (C) Response rates of major clinical trials using ⁹⁰Y-ibritumomab tiuxetan (6,22,25) (green indicates disease control depending on study's definition; red indicates uncontrolled disease).

Diffuse Large B-Cell Lymphoma

Recent efforts also turned toward the use of ⁹⁰Y-ibritumomab tiuxetan in diffuse large B-cell lymphoma patients for whom HSCT has failed—a clinical scenario associated with poor prognosis (28). As such, Lugtenburg et al. exploited synergistic effects using ⁹⁰Y-ibritumomab tiuxetan along with rituximab, prednisolone, etoposide, chlorambucil, and lomustine. Such combination treatments achieved 1-y survival in almost half of these difficult-to-treat patients (28).

Acute Myeloid Leukemia (AML)

Using a combination regimen of Iomab-B, fludarabine, and 2 Gy of total-body irradiation, Pagel et al. reported on 58 patients (with either AML or high-risk myelodysplastic syndrome) in a phase II trial demonstrating complete remission in all subjects, followed by successful HSCT (29). The currently recruiting phase III SIERRA trial will then shed light on the beneficial use of Iomab-B in relapsed and refractory AML by comparing this agent with conventional care. Because of an increasing rate of comorbidities, HSCT in the elderly AML patient is conducted with caution (30), and in the SIERRA trial, this issue will be addressed. Relapsed or refractory AML patients at least 55 y old receive either conventional care or Iomab-B, and subjects treated with conventional care can cross over to radioimmunotherapy. An interim analysis reported on 63 patients allocated to the conventional-care arm, and of those, 11 (17.4%) achieved CR and were then scheduled for HSCT. The remaining 52 subjects (83%) did not achieve a response; thus, 38 crossed over to Iomab-B. All patients with Iomab-B then received HSCT, which led to engraftment. This was independent of whether they had initially been randomized into the Iomab-B arm (60/60; 100%) or whether they crossed over (38/38; 100%). The rate of sepsis was also lower in the radioimmunotherapy group than in subjects with conventional-care-mediated HSCT. As such, this interim report indicated that Iomab-B conditioning enabled HSCT even in subjects for whom approved conventional care failed, led to successful neutrophile reconstitution, and was associated with fewer side effects than conventional-care—based transplantation (31).

Reasons for Declining Use of Radioimmunotherapy

Both ⁹⁰Y-ibritumomab tiuxetan and ¹³¹I-tositumomab are associated with extensive costs—approximately \$25,000 for a single

injection—leading to reimbursement challenges in the United States and Europe. Despite the remarkable outcome benefits, this obstacle may partially explain the declining application of radioimmunotherapy using ⁹⁰Y-ibritumomab tiuxetan or ¹³¹I-tositumomab in recent years (32). Radioimmunotherapy can also cause long-term adverse effects on BM function, including a severe decrease in platelets and leukocytes or the occurrence of myelodysplastic syndrome in selected cases (33). Moreover, in recent years, novel and effective therapies have also entered the clinical arena, such as CAR T-cell therapies or bispecific T-cell engagers (34).

PEPTIDE-MEDIATED THERANOSTICS

Concept and Targets

Mediating angiogenesis and tumor cell dissemination along with resistance to treatment, chemokine receptors have emerged as an attractive pan-hematologic cancer target

(17,35). For instance, in marginal zone lymphoma (MZL), AML, B-cell chronic lymphocytic leukemia, or multiple myeloma (MM), CXCR4 expression may have prognostic value (36–39). Targeting this chemokine receptor in patients with hematologic neoplasms may offer a better rate of detection of putative sites of disease or even determine a high risk of therapeutic or chemotherapeutic resistance.

First, to evaluate the diagnostic performance, a recent study pooled retrospective data on the PET agent 68 Ga-pentixafor in 690 subjects scheduled for 777 scans. Among all tested tumor entities (in total, n=35), hematologic malignancies revealed the highest in vivo CXCR4 expression (determined by SUV_{max}) and elevated target-to-background ratios. For solid cancers, however, only small cell lung and adrenocortical carcinomas showed an increased SUV_{max} and target-to-background ratio (Fig. 3) (40). As such, 68 Ga-pentixafor may emerge as a pan-hematologic tumor agent, in particular for MM, MZL, and leukemia.

On the basis of these favorable imaging results, patients were also scheduled for chemokine receptor-directed RLT. In this regard, administration of pentixather causes myeloablation due to CXCR4-moderated maintenance of hematopoietic stem progenitor cells in the BM (41). Such a pentixather-mediated myeloablation, however, can be used to prepare the patient for HSCT as an integral component of the treatment algorithm. Pretherapeutic dosimetry using 177Lu-pentixather allowed for a scintigraphically visible accumulation of radiotracer in normal organs. Absorbed doses to the hepatic or splenic parenchyma were acceptable, with a range of 0.6-0.7 Gy/GBq, whereas for the kidneys, as the dose-limiting organ, the reported dose was 0.9 Gy/GBq of ¹⁷⁷Lu-pentixather, corresponding to 3.8 Gy/GBq of ⁹⁰Y-pentixather (42). The commonly applied limit of 23 Gy for renal tissue is therefore not exceeded (43), which would be reached after 20-30 GBq of ¹⁷⁷Lu-pentixather (5–8 GBq of ⁹⁰Y-pentixather) (42). These doses, however, could be reduced through coinfusion of nephroprotective amino acids (44), and chemokine receptor-directed RLT is also normally restricted to 1 cycle. On-target doses in lymphoma tissue are substantial (42) and, thus, may also be associated with other relevant off-target effects due to lymphoma cell kill. For instance, Maurer et al. reported side effects among a broad range of patients

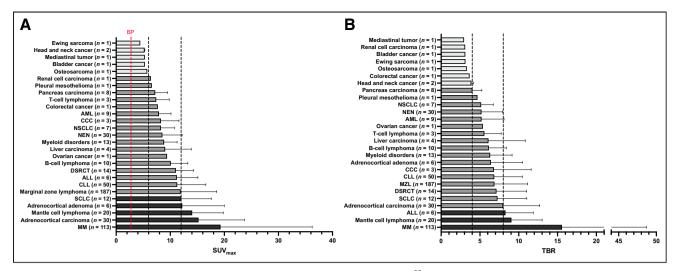

FIGURE 3. SUV_{max} (A) and target-to-background ratios (B) for 690 patients scanned with ⁶⁸Ga-pentixafor PET/CT for assessment of in vivo CXCR4 extent. Black dashed lines show SUV_{max} of 6 and 12 and target-to-background ratio of 4 and 8, respectively. ALL = acute lymphoblastoid leukemia; BP = blood pool; CCC = cholangiocarcinoma; CLL = chronic lymphocytic leukemia; DSRCT = desmoplastic small round cell tumor; NEN = neuroendocrine neoplasm; NSCLC = non-small cell lung carcinoma; SCLC = small cell lung carcinoma; adrenocortical adenoma = aldosterone-producing adrenocortical adenoma. (Modified from (40).)

with hematologic malignancies who were scheduled for last-line CXCR4-directed RLT in a salvage setting. Right after treatment, vital signs were normal, indicative of no acute toxicity. Further corroborating previous reports, however, a substantial fraction of patients died from neutropenic sepsis or progressive disease before successful engraftment after HSCT (45). To avoid these lethal events, countermeasures have been incorporated, including protocols to prevent tumor lysis syndrome before initiation of RLT (19). Another elegant approach exploits the physical properties of the used radionuclides. The short half-life of 90 Y (2.7 d) led to significantly reduced intervals between CXCR4 RLT and the onset of conditioning regimens, particularly when compared with the β -emitting alternative 177 Lu (6.7 d). The aplastic phase was thus reduced, thereby avoiding life-threatening infections (45).

ММ

In MM, CXCR4 triggers the onset of distant manifestations, such as by osteoclastogenesis and multidrug resistance (46), suggesting that targeting of this receptor may provide not only an improved diagnostic read-out but also prognostic capabilities (39). When subjects who were scheduled for a lesion-based comparison of ¹⁸F-FDG and ⁶⁸Ga-pentixafor were investigated, the latter agent detected more MM manifestations in 21% (the 2 agents were equal in 42%, and ¹⁸F-FDG was superior in the remaining 37%). CXCR4-targeted PET positivity was also associated with survival, with negative findings on PET being linked to improved outcome. This was even more pronounced for subjects showing no extramedullary lesions on ⁶⁸Ga-pentixafor PET/CT. A substantially elevated SUV_{max} has been recorded, indicating that CXCR4-targeted RLT is feasible in MM (47). Providing further evidence of the role of ⁶⁸Ga-pentixafor as a noninvasive biomarker of disease activity, a recent prospective trial reported associations between uptake in disease sites with end-organ damage and the extent of β2-microglobulin, serum free light chains, and urine light chains (48). We also investigated the usefulness of CXCR4-directed molecular imaging in the context of pseudoprogression under CAR T-cell therapy as a strategy to disentangle immune-mediated

causes for such flare-ups from true progression. Relative to ¹⁸F-FDG, chemokine receptor PET was able to differentiate between an autoimmune phenomenon and a true relapse, with single-cell RNA sequencing of biopsy samples serving as a reference. First, 3 mo after CAR T-cell therapy, ⁶⁸Ga-pentixafor PET in the lung was negative. Respective biopsies then revealed Th17.1 T-helper cells associated with a sarcoidotic reaction, suggestive of pseudoprogression. Six months after treatment, however, ⁶⁸Ga-pentixafor PET was then positive in novel extramedullary lesions, which also showed high CXCR4 expression on single-cell RNA sequencing, indicative of a true relapse (Fig. 4) (49).

Given the intense radiotracer accumulation after administration of ⁶⁸Ga-pentixafor in MM, the theranostic counterpart ¹⁷⁷Lu-pentixather was first applied in 3 subjects with heavily pretreated, advanced MM with intra- and extramedullary manifestations. In 2 of these individuals, a short-term response with reduced uptake on follow-up ¹⁸F-FDG PET/CT was recorded, indicative of therapeutic benefit (*50*). Another 8 MM patients were then scheduled for CXCR4-directed RLT, and myeloma doses of up to 70 Gy were reported, with CR in 1 patient and PR in 5 subjects (overall survival, 7.5 mo). Another patient, however, died of sepsis during the aplastic phase, whereas the remaining individual experienced lethal tumor lysis caused by RLT (*51*).

MZL

In a recent ex vivo analysis investigating extranodal MZL (or mucosa-associated lymphoid tissue [MALT] lymphomas), chemokine receptor expression was recorded in virtually all cases, whereas somatostatin receptors (as another theranostic target) were absent in half the samples (52). Duell et al. were among the first to evaluate the diagnostic benefit for imaging of MZL and investigated varying subtypes, including 22 patients with extranodal, nodal, and splenic origin. When compared with guideline-compatible routine diagnostic procedures (colonoscopy, BM biopsy, and CT as part of hybrid imaging using ¹⁸F-FDG PET), ⁶⁸Ga-pentixafor detected all true-positive and all true-negative cases (22/22) whereas conventional staging was correct in only 17 of the investigated subjects (Fig. 5).

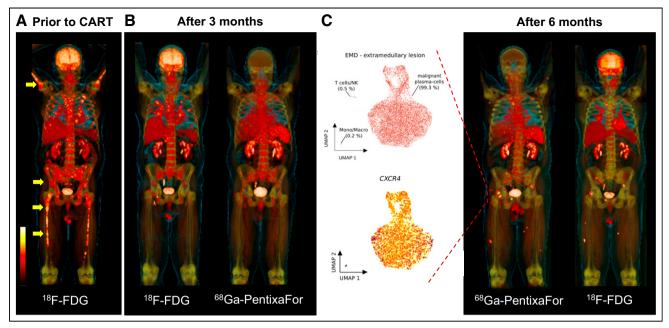

FIGURE 4. CXCR4-targeting ⁶⁸Ga-pentixafor PET/CT for dissecting true relapse and autoimmune-mediated side effects in MM patient scheduled for B-cell maturation antigen-targeting CAR T-cell therapy (idecabtagene vicleucel). (A) Before CAR T-cell therapy, ¹⁸F-FDG showed osseous lesions (arrows). (B) On restaging 3 mo after CAR T-cell therapy, myeloma clearance in skeleton was observed on maximum-intensity projections of ¹⁸F-FDG and ⁶⁸Ga-pentixafor PET. Only ¹⁸F-FDG, however, revealed uptake in pulmonary system; no such radiotracer accumulation was observed on CXCR4-directed imaging. Single-cell RNA sequencing on lung specimen demonstrated upregulation of Th17.1-positive T cells, which are associated with autoimmune diseases such as sarcoidosis. (C) Six months after CAR T-cell therapy, both imaging modalities showed novel manifestations (red box) suggestive of relapse. ⁶⁸Ga-pentixafor PET-guided biopsy was conducted, and single-cell RNA sequencing then revealed malignant plasma cells along with increased CXCR4 expression (leftmost panel in C). CART = CAR T-cell therapy. (Modified from (15).)

The latter radiotracer identified advanced disease (Ann Arbor stage \geq 3) in more than half the patients, which led to an upstaging in 7 of 22 (31.8%) and a change in treatment in 8 of 22 (36.4%). These modifications in oncologic management included intensified treatment in 6 of 8 (75%) (53). Future studies should also evaluate the role of assessing treatment response (53), such as under chemotherapeutic regimens (Fig. 6). These retrospective investigations triggered further prospective phase I/II trials focusing on MALT lymphomas.

Mayerhoefer et al. enrolled 26 patients with a gastric disease origin and determined the value of CXCR4 PET/CT for assessing incomplete remission on follow-up after guideline-compatible eradication of *Helicobacter pylori* (54,55). ⁶⁸Ga-pentixafor PET and MRI were conducted on all subjects, and comparison with biopsy-derived specimens revealed accuracy of 97%, specificity of 100%, and a slightly lower sensitivity of 95% (54,55). Thus, to identify residual disease during follow-up, ⁶⁸Ga-pentixafor PET may replace the currently

recommended intense diagnostic work-up of invasive procedures, including endoscopy and histologic assessments twice per year (54,55). To date, however, CXCR4-directed RLT has not been applied to MZL.

FIGURE 5. MZL patient with additional periorbital disease site (white arrow) identified on ⁶⁸Gapentixafor PET/CT. On ¹⁸F-FDG maximum-intensity projection (MIP, left) and transaxial PET/CT (middle, bottom), periorbital manifestation was masked by normal biodistribution in brain. On CXCR4-targeted ⁶⁸Ga-pentixafor (MIP, right; transaxial PET/CT, middle top), this additional site of disease can be identified because of missing brain accumulation. (Modified from (*53*).)

Leukemia and Lymphoma

Patients with AML may benefit from CXCR4-directed molecular imaging because of the origin of this disease in the protective BM niche, along with the antileukemia effects of CXCR4 antagonists (56,57). Herhaus et al. first investigated the primary blasts of patients and reported on an association of blast counts with CXCR4 upregulation using flow cytometry. In a dedicated animal model, ⁶⁸Ga-pentixafor small-animal PET was positive only in CXCR-positive, not CXCR4-negative, xenografts, whereas in patients with AML, PET positivity was noted in half the subjects, which was further corroborated on MRI (58). PET positivity in

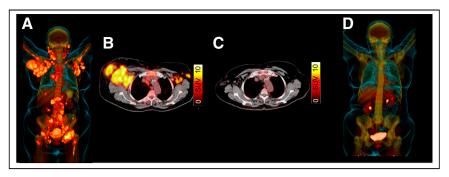

FIGURE 6. Patient with MZL and scheduled for rituximab-bendamustine. (A and B) Maximum-intensity projection (A) of ⁶⁸Ga-pentixafor PET revealed multiple lymphoma manifestations, in particular in axilla as seen on transaxial PET/CT (B). (C and D) After treatment, complete remission was achieved on follow-up imaging, indicating that CXCR4-targeted PET/CT may be useful to monitor treatment response. (Modified from (53).)

AML, however, may be exploited to identify candidates for disrupting CXCR4/CXCL12 interactions, such as plerixafor as an adjunct to chemotherapeutic regimens (59,60). In a prospective setup, ⁶⁸Gapentixafor PET/MRI was also used in chronic lymphocytic leukemia (61), as CXCR4 has been advocated to play a crucial role in BM infiltration in this leukemia subtype (62). When compared with solid tumors or other types of hematologic malignancies (MALT), the highest SUVs were recorded in the BM in this patient population, indicating that ⁶⁸Ga-pentixafor may be useful for biopsy planning (61).

CXCR4-directed RLT was then also applied to AML and patients with lymphoma. In patients with relapsed T-cell lymphoma, doses in extramedullary lesions ranged from 17.4 to 33.2 Gy, exerting relevant antilymphoma efficacy as revealed by longitudinal monitoring of lactate dehydrogenase. All 4 treated patients were also scheduled for chemotherapeutic conditioning or high-dose therapy. Lactate dehydrogenase had already peaked shortly after injection of ¹⁷⁷Lu-pentixather (but before the onset of additional conditioning), suggesting a direct antilymphoma effect

mediated by CXCR4 RLT. One of 4 patients died of septicemia 16 d after RLT, whereas the remaining 3 achieved disease control (PR or CR) with successful leukocyte reconstitution during follow-up. Patients with a favorable outcome were also scheduled for additional radioimmunotherapy using 188Relabeled anti-CD66 (Fig. 7) (7). Also investigating a small case series of 6 patients with relapsed diffuse large B-cell lymphoma, Lapa et al. reported that 2 died of central nervous system aspergillosis and sepsis. In the remaining subjects, PR was again noted in those individuals who also received concomitant radioimmunotherapy. RLT-mediated eradication of the BM niche then also led to full engraftment after HSCT (63). The respective

pretherapeutic dosimetry and baseline ⁶⁸Ga-pentixafor PET results for a patient with diffuse large B-cell lymphoma treated with such a tandem therapy (⁹⁰Y-pentixather and ⁹⁰Y-ibritumomab tiuxetan) is provided in Figure 8. PR was then observed 4 mo after treatment.

Last, in acute leukemia, an observational study reported on 3 subjects also treated with pentixather. Only in the patient who also received additional CD66-targeted radioimmunotherapy was long-lasting CR after RLT achieved (64).

Future Directions

During the annual conference of the German Society for Hematology and Oncology in 2022, an expert panel of hematooncologists and nuclear medicine physicians discussed potential clinical applications of CXCR4-targeted theranostics. There were several key findings. First, CXCR4-targeted PET/CT may have the potential to emerge as a novel diagnostic reference standard in patients with MZL, including its use for disease monitoring, such as for identifying individuals prone to transformation to large B-cell lymphoma. Second, aggressive lymphomas with involvement of

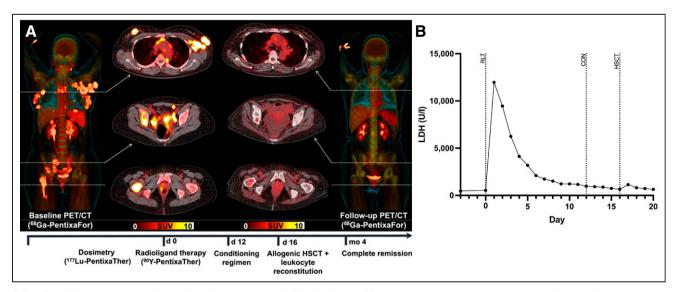

FIGURE 7. Patient with relapsed T-cell lymphoma treated with CXCR4-directed RLT and achieving complete remission. (A) Maximum-intensity projection and transaxial ⁶⁸Ga-pentixafor PET/CT at baseline showed extensive disease in skeleton and lymph nodes. Four months after treatment, CR was noted on follow-up ⁶⁸Ga-pentixafor PET/CT. (B) Lactate dehydrogenase as surrogate marker of antilymphoma efficacy peaked directly after RLT and then rapidly declined till conditioning regimen and HSCT, thereby suggesting direct antilymphoma effect caused by CXCR4 RLT. CON = conditioning regimen; LDH = lactate dehydrogenase. (Modified from (7).)

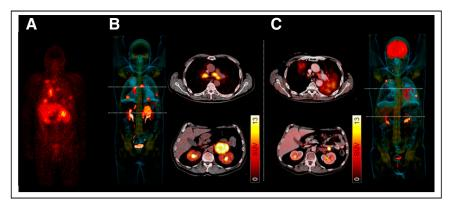

FIGURE 8. Synergistic effects of radioimmunotherapy and CXCR4-targeted RLT in patient with heavily pretreated diffuse large B-cell lymphoma. (A) Pretherapeutic scintigraphy 24 h after ¹⁷⁷Lupentixafor injection revealed multiple disease sites, allowing for calculations of absorbed doses. (B) Baseline maximum-intensity projection and transaxial ⁶⁸Ga-pentixafor PET/CT showed multiple CXCR4-expressing mediastinal and abdominal lesions. (C) ⁹⁰Y-ibritumomab tiuxetan combined with ⁹⁰Y-pentixather was initiated. On ¹⁸F-FDG PET/CT 4 mo later, sites of disease were smaller, indicating PR. (Modified from (63).)

the central nervous system may benefit from CXCR4-directed PET/CT, as the use of ¹⁸F-FDG is hampered by the physiologic biodistribution of ¹⁸F-FDG in the central nervous system (65). Third, CXCR4-targeted RLT may be most promising in patients with T-cell lymphoma, as case series reported favorable outcomes in these otherwise difficult-to-treat patients (7,66). Finally, the expert panel concluded that prospective studies on imaging of MZL and treatment of T-cell lymphoma are urgently needed.

Taken together, increasing levels of evidence on chemokine receptor–targeted imaging and therapy will guide toward implementation in national and international guidelines, ultimately leading to more widespread clinical use of CXCR4-directed theranostics. Titration studies should be conducted as a first step to determine the most appropriate activity for RLT (for both antilymphoma and myeloablative effects or for lymphoma cell kill only). These should be followed by multicenter phase II trials on the safety and efficacy of CXCR4 RLT alone. Last, competitive or additive concepts should be tested, such as through sequential tandem treatment approaches using chemokine receptor RLT and CAR T-cell therapies (15).

CONCLUSION

Given the favorable results in major clinical trials, antibodymediated radioimmunotherapy has been approved by the Food and Drug Administration for patients with refractory follicular lymphoma or transformed B-cell NHL. Inadequate reimbursement in Europe and the United States, however, has restricted more widespread adoption in clinical routine. The interim results of the SIERRA phase III trial, however, showed a favorable outcome from using Iomab-B in relapsed or refractory AML and may soon trigger a revival of radioimmunotherapy. CXCR4-targeted molecular imaging has been extensively evaluated across different hematologic and solid neoplasms, and the results indicate that ⁶⁸Ga-pentixafor may emerge as a novel pan-hematologic tumor agent. For CXCR4targeted PET/CT, promising applications include MM and MZL, whereas refractory T-cell lymphoma may benefit from CXCR4 RLT. Patients treated with chemokine receptor-targeting radiotherapeutics also experience the desired myeloablation, which then allows scheduling for HSCT. Such an eradication of the BM niche is then an integral component of the therapeutic algorithm beyond antilymphoma effects in selected cases. Last, observational studies also hinted that synergism may be achieved when combining CD20- or CD66-directed radioimmunotherapy with CXCR4-targeted RLT in advanced disease.

REFERENCES

- Sartor O, de Bono J, Chi KN, et al. Lutetium-177-PSMA-617 for metastatic castration-resistant prostate cancer. N Engl J Med. 2021;385:1091–1103.
- Hofman MS, Emmett L, Sandhu S, et al. [¹⁷⁷Lu]Lu-PSMA-617 versus cabazitaxel in patients with metastatic castration-resistant prostate cancer (TheraP): a randomised, open-label, phase 2 trial. *Lancet*. 2021; 397:797–804.
- Strosberg JR, Caplin ME, Kunz PL, et al. ¹⁷⁷Lu-Dotatate plus long-acting octreotide versus high-dose long-acting octreotide in patients with midgut neuroendocrine tumours (NETTER-1): final overall survival and long-term safety results from an open-label, randomised, controlled, phase 3 trial. *Lancet Oncol.* 2021;22:1752–1763.
- Strosberg J, El-Haddad G, Wolin E, et al. Phase 3 trial of ¹⁷⁷Lu-Dotatate for midgut neuroendocrine tumors. N Engl J Med. 2017;376:125–135.
- Kaminski MS, Tuck M, Estes J, et al. ¹³¹I-tositumomab therapy as initial treatment for follicular lymphoma. N Engl J Med. 2005;352:441–449.
- Witzig TE, Gordon LI, Cabanillas F, et al. Randomized controlled trial of yttrium-90-labeled ibritumomab tiuxetan radioimmunotherapy versus rituximab immunotherapy for patients with relapsed or refractory low-grade, follicular, or transformed B-cell non-Hodgkin's lymphoma. J Clin Oncol. 2002;20:2453–2463.
- Buck AK, Grigoleit GU, Kraus S, et al. C-X-C motif chemokine receptor 4-targeted radioligand therapy in patients with advanced T-cell lymphoma. J Nucl Med. 2023;64:34–39.
- DeNardo SJ, DeNardo GL, O'Grady LF, et al. Treatment of a patient with B cell lymphoma by I-131 LYM-1 monoclonal antibodies. *Int J Biol Markers*. 1987;2: 49–53.
- Larson SM, Carrasquillo JA, Cheung NK, Press OW. Radioimmunotherapy of human tumours. Nat Rev Cancer. 2015;15:347–360.
- Witzig TE. Efficacy and safety of ⁹⁰Y ibritumomab tiuxetan (Zevalin) radioimmunotherapy for non-Hodgkin's lymphoma. Semin Oncol. 2003;30:11–16.
- 11. Gordon LI, Witzig T, Molina A, et al. Yttrium 90-labeled ibritumomab tiuxetan radioimmunotherapy produces high response rates and durable remissions in patients with previously treated B-cell lymphoma. Clin Lymphoma. 2004;5:98–101.
- Friedberg JW, Fisher RI. Iodine-131 tositumomab (Bexxar): radioimmunoconjugate therapy for indolent and transformed B-cell non-Hodgkin's lymphoma. Expert Rev Anticancer Ther. 2004;4:18–26.
- Sánchez Ruiz AC, de la Cruz-Merino L, Provencio Pulla M. Role of consolidation with yttrium-90 ibritumomab tiuxetan in patients with advanced-stage follicular lymphoma. Ther Adv Hematol. 2014;5:78–90.
- Larson SM, Pentlow KS, Volkow ND, et al. PET scanning of iodine-124-3F9 as an
 approach to tumor dosimetry during treatment planning for radioimmunotherapy in
 a child with neuroblastoma. J Nucl Med. 1992;33:2020–2023.
- Leipold AM, Werner RA, Dull J, et al. Th17.1 cell driven sarcoidosis-like inflammation after anti-BCMA CAR T cells in multiple myeloma. *Leukemia*. 2023;37: 650–658.
- Lewis R, Habringer S, Kircher M, et al. Investigation of spleen CXCR4 expression by [⁶⁸Ga]pentixafor PET in a cohort of 145 solid cancer patients. *EJNMMI Res.* 2021;11:77.
- Chatterjee S, Behnam Azad B, Nimmagadda S. The intricate role of CXCR4 in cancer. Adv Cancer Res. 2014;124:31–82.
- Karpova D, Ritchey JK, Holt MS, et al. Continuous blockade of CXCR4 results in dramatic mobilization and expansion of hematopoietic stem and progenitor cells. *Blood*. 2017;129:2939–2949.
- Buck AK, Serfling SE, Lindner T, et al. CXCR4-targeted theranostics in oncology. *Eur J Nucl Med Mol Imaging*, 2022;49:4133–4144.
- Gyurkocza B, Natgh R, Seropian S, et al. Clinical experience in the randomized phase 3 SIERRA trial: anti-CD45 iodine (¹³¹I) apamistamab [Iomab-B] conditioning enables hematopoietic cell transplantation with successful engraftment and acceptable safety in patients with active, relapsed/refractory AML not responding to targeted therapies. *Blood.* 2021;138:1791–1793.

- DeNardo GL, DeNardo SJ, Goldstein DS, et al. Maximum-tolerated dose, toxicity, and efficacy of ¹³¹I-Lym-1 antibody for fractionated radioimmunotherapy of non-Hodgkin's lymphoma. *J Clin Oncol.* 1998;16:3246–3256.
- Witzig TE, Flinn IW, Gordon LI, et al. Treatment with ibritumomab tiuxetan radioimmunotherapy in patients with rituximab-refractory follicular non-Hodgkin's lymphoma. J Clin Oncol. 2002;20:3262–3269.
- Kaminski MS, Zelenetz AD, Press OW, et al. Pivotal study of iodine I 131 tositumomab for chemotherapy-refractory low-grade or transformed low-grade B-cell non-Hodgkin's lymphomas. J Clin Oncol. 2001;19:3918–3928.
- Horning SJ, Younes A, Jain V, et al. Efficacy and safety of tositumomab and iodine-131 tositumomab (Bexxar) in B-cell lymphoma, progressive after rituximab. J Clin Oncol. 2005;23:712–719.
- Morschhauser F, Radford J, Van Hoof A, et al. Phase III trial of consolidation therapy with yttrium-90-ibritumomab tiuxetan compared with no additional therapy after first remission in advanced follicular lymphoma. *J Clin Oncol.* 2008;26: 5156–5164.
- 26. Morschhauser F, Radford J, Van Hoof A, et al. ⁹⁰Yttrium-ibritumomab tiuxetan consolidation of first remission in advanced-stage follicular non-Hodgkin lymphoma: updated results after a median follow-up of 7.3 years from the international, randomized, phase III first-line indolent trial. *J Clin Oncol.* 2013;31:1977–1983.
- Press OW, Unger JM, Rimsza LM, et al. Phase III randomized intergroup trial of CHOP plus rituximab compared with CHOP chemotherapy plus ¹³¹iodinetositumomab for previously untreated follicular non-Hodgkin lymphoma: SWOG S0016. J Clin Oncol. 2013;31:314–320.
- Lugtenburg PJ, Zijlstra JM, Doorduijn JK, et al. Rituximab-PECC induction followed by ⁹⁰Y-ibritumomab tiuxetan consolidation in relapsed or refractory DLBCL patients who are ineligible for or have failed ASCT: results from a phase II HOVON study. *Br J Haematol.* 2019;187:347–355.
- Pagel JM, Gooley TA, Rajendran J, et al. Allogeneic hematopoietic cell transplantation after conditioning with ¹³¹I-anti-CD45 antibody plus fludarabine and low-dose total body irradiation for elderly patients with advanced acute myeloid leukemia or high-risk myelodysplastic syndrome. *Blood.* 2009;114:5444–5453.
- Deeg HJ. Not all patients with AML over 60 years of age should be offered early allogeneic stem cell transplantation. Blood Adv. 2022;6:1623–1627.
- 31. Gyurkocza B, Nath R, Seropian S, et al. High rates of transplantation in the phase III Sierra trial utilizing anti-CD45 (iodine) ¹³¹L-apamistamab (Iomab-B) conditioning with successful engraftment and tolerability in relapsed refractory (R/R) acute myeloid leukemia (AML) patients after lack of response to conventional care and targeted therapies. Tandem Meetings website. https://tandem.confex.com/tandem/2022/meetingapp.cgi/Paper/19041. Published April, 23, 2022. Accessed May 18 2023.
- Ostuni E, Taylor MRG. Commercial and business aspects of alpha radioligand therapeutics. Front Med (Lausanne). 2023;9:1070497.
- Hohloch K, Delaloye AB, Windemuth-Kieselbach C, et al. Radioimmunotherapy confers long-term survival to lymphoma patients with acceptable toxicity: registry analysis by the International Radioimmunotherapy Network. J Nucl Med. 2011;52: 1354–1360.
- Kegyes D, Constantinescu C, Vrancken L, et al. Patient selection for CAR T or BiTE therapy in multiple myeloma: which treatment for each patient? *J Hematol Oncol.* 2022:15:78.
- Sison EA, McIntyre E, Magoon D, Brown P. Dynamic chemotherapy-induced upregulation of CXCR4 expression: a mechanism of therapeutic resistance in pediatric AML. Mol Cancer Res. 2013;11:1004–1016.
- Deutsch AJ, Steinbauer E, Hofmann NA, et al. Chemokine receptors in gastric MALT lymphoma: loss of CXCR4 and upregulation of CXCR7 is associated with progression to diffuse large B-cell lymphoma. *Mod Pathol*. 2013;26:182–194.
- Peled A, Tavor S. Role of CXCR4 in the pathogenesis of acute myeloid leukemia. Theranostics. 2013;3:34–39.
- Barretina J, Junca J, Llano A, et al. CXCR4 and SDF-1 expression in B-cell chronic lymphocytic leukemia and stage of the disease. *Ann Hematol.* 2003;82: 500–505.
- Bao L, Lai Y, Liu Y, et al. CXCR4 is a good survival prognostic indicator in multiple myeloma patients. Leuk Res. 2013;37:1083–1088.
- Buck AK, Haug A, Dreher N, et al. Imaging of C-X-C motif chemokine receptor 4 expression in 690 patients with solid or hematologic neoplasms using ⁶⁸Gapentixafor PET. J Nucl Med. 2022;63:1687–1692.
- Ratajczak MZ, Serwin K, Schneider G. Innate immunity derived factors as external modulators of the CXCL12-CXCR4 axis and their role in stem cell homing and mobilization. *Theranostics*. 2013;3:3–10.
- Hänscheid H, Schirbel A, Hartrampf P, et al. Biokinetics and dosimetry of ¹⁷⁷Lupentixather. J Nucl Med. 2022;63:754–760.

- Emami B, Lyman J, Brown A, et al. Tolerance of normal tissue to therapeutic irradiation. *Int J Radiat Oncol Biol Phys.* 1991;21:109–122.
- Bodei L, Mueller-Brand J, Baum RP, et al. The joint IAEA, EANM, and SNMMI practical guidance on peptide receptor radionuclide therapy (PRRNT) in neuroendocrine tumours. Eur J Nucl Med Mol Imaging. 2013;40:800–816.
- Maurer S, Herhaus P, Lippenmeyer R, et al. Side effects of CXC-chemokine receptor 4-directed endoradiotherapy with pentixather before hematopoietic stem cell transplantation. J Nucl Med. 2019;60:1399–1405.
- Ullah TR. The role of CXCR4 in multiple myeloma: cells' journey from bone marrow to beyond. J Bone Oncol. 2019;17:100253.
- Lapa C, Schreder M, Schirbel A, et al. [⁶⁸Ga]pentixafor-PET/CT for imaging of chemokine receptor CXCR4 expression in multiple myeloma: comparison to [¹⁸F]FDG and laboratory values. *Theranostics*. 2017;7:205–212.
- 48. Pan Q, Cao X, Luo Y, Li J, Feng J, Li F. Chemokine receptor-4 targeted PET/CT with ⁶⁸Ga-pentixafor in assessment of newly diagnosed multiple myeloma: comparison to ¹⁸F-FDG PET/CT. Eur J Nucl Med Mol Imaging. 2020;47:537–546.
- Leipold AM, Werner RA, Dull J, et al. Th17.1 cell driven sarcoidosis-like inflammation after anti-BCMA CAR T cells in multiple myeloma. *Leukemia*. 2023;37: 650–658
- Herrmann K, Schottelius M, Lapa C, et al. First-in-human experience of CXCR4directed endoradiotherapy with ¹⁷⁷Lu- and ⁹⁰Y-labeled pentixather in advancedstage multiple myeloma with extensive intra- and extramedullary disease. *J Nucl Med.* 2016;57:248–251.
- Lapa C, Herrmann K, Schirbel A, et al. CXCR4-directed endoradiotherapy induces high response rates in extramedullary relapsed multiple myeloma. *Theranostics*. 2017;7:1589–1597.
- Stollberg S, Kammerer D, Neubauer E, et al. Differential somatostatin and CXCR4 chemokine receptor expression in MALT-type lymphoma of gastric and extragastric origin. J Cancer Res Clin Oncol. 2016;142:2239–2247.
- Duell J, Krummenast F, Schirbel A, et al. Improved primary staging of marginalzone lymphoma by addition of CXCR4-directed PET/CT. J Nucl Med. 2021;62: 1415–1421.
- Mayerhoefer ME, Raderer M, Lamm W, et al. CXCR4 PET/MRI for follow-up of gastric mucosa-associated lymphoid tissue lymphoma after first-line *Helicobacter* pylori eradication. *Blood.* 2022;139:240–244.
- Zucca E, Copie-Bergman C, Ricardi U, et al. Gastric marginal zone lymphoma of MALT type: ESMO clinical practice guidelines for diagnosis, treatment and follow-up. Ann Oncol. 2013;24(suppl 6):vi144–vi148.
- Behrmann L, Wellbrock J, Fiedler W. Acute myeloid leukemia and the bone marrow niche: take a closer look. Front Oncol. 2018;8:444.
- Nervi B, Ramirez P, Rettig MP, et al. Chemosensitization of acute myeloid leukemia (AML) following mobilization by the CXCR4 antagonist AMD3100. *Blood*. 2009:113:6206–6214.
- Herhaus P, Habringer S, Philipp-Abbrederis K, et al. Targeted positron emission tomography imaging of CXCR4 expression in patients with acute myeloid leukemia. *Haematologica*. 2016;101:932–940.
- Konoplev S, Rassidakis GZ, Estey E, et al. Overexpression of CXCR4 predicts adverse overall and event-free survival in patients with unmutated FLT3 acute myeloid leukemia with normal karyotype. *Cancer*. 2007;109:1152–1156.
- Uy GL, Rettig MP, Motabi IH, et al. A phase 1/2 study of chemosensitization with the CXCR4 antagonist plerixafor in relapsed or refractory acute myeloid leukemia. *Blood.* 2012;119:3917–3924.
- Mayerhoefer ME, Jaeger U, Staber P, et al. [68Ga]Ga-pentixafor PET/MRI for CXCR4 imaging of chronic lymphocytic leukemia: preliminary results. *Invest Radiol.* 2018;53:403

 –408.
- Burger JA, Burger M, Kipps TJ. Chronic lymphocytic leukemia B cells express functional CXCR4 chemokine receptors that mediate spontaneous migration beneath bone marrow stromal cells. *Blood.* 1999;94:3658–3667.
- Lapa C, Hanscheid H, Kircher M, et al. Feasibility of CXCR4-directed radioligand therapy in advanced diffuse large B-cell lymphoma. J Nucl Med. 2019;60:60–64.
- Habringer S, Lapa C, Herhaus P, et al. Dual targeting of acute leukemia and supporting niche by CXCR4-directed theranostics. *Theranostics*. 2018;8:369–383.
- Kawai N, Miyake K, Yamamoto Y, Nishiyama Y, Tamiya T. ¹⁸F-FDG PET in the diagnosis and treatment of primary central nervous system lymphoma. *BioMed Res* Int. 2013:2013:247152.
- Nandagopal L, Mehta A. Treatment approaches of hard-to-treat non-Hodgkin lymphomas. Expert Rev Hematol. 2017;10:259–273.
- Iagaru A, Gambhir SS, Goris ML. ⁹⁰Y-ibritumomab therapy in refractory non-Hodgkin's lymphoma: observations from ¹¹¹In-ibritumomab pretreatment imaging. *J Nucl Med.* 2008;49:1809–1812.