Clinical Evaluation of ⁶⁸Ga-FAPI-RGD for Imaging of Fibroblast Activation Protein and Integrin $\alpha_v \beta_3$ in Various Cancer Types

Liang Zhao^{*1-4}, Xuejun Wen^{*5}, Weizhi Xu^{*1}, Yizhen Pang^{1,2}, Long Sun¹, Xiaoming Wu⁶, Pengfei Xu^{3,4,7}, Jingjing Zhang^{3,4,7}, Zhide Guo⁵, Qin Lin², Xiaoyuan Chen^{3,4,7}, and Haojun Chen¹

¹Department of Nuclear Medicine and Minnan PET Center, Xiamen Cancer Center, First Affiliated Hospital of Xiamen University, School of Medicine, Xiamen University, Xiamen, China; ²Department of Radiation Oncology, Xiamen Key Laboratory of Radiation Oncology, Xiamen Cancer Center, First Affiliated Hospital of Xiamen University, School of Medicine, Xiamen University, Xiamen, China; ³Departments of Diagnostic Radiology, Surgery, Chemical and Biomolecular Engineering, and Biomedical Engineering, Yong Loo Lin School of Medicine and Faculty of Engineering, National University of Singapore, Singapore; ⁴Clinical Imaging Research Centre, Centre for Translational Medicine, Yong Loo Lin School of Medicine, National University of Singapore, Singapore; ⁵State Key Laboratory of Molecular Vaccinology and Molecular Diagnostics and Center for Molecular Imaging and Translational Medicine, School of Public Health, Xiamen University, Xiamen, China; ⁶College of Nuclear Science and Technology, Harbin Engineering University, Harbin, China; and ⁷Nanomedicine Translational Research Program, NUS Center for Nanomedicine, Yong Loo Lin School of Medicine, National University of Singapore, Singapore, Singapore

Radiolabeled fibroblast activation protein (FAP) inhibitors (FAPIs) and Arg-Gly-Asp (RGD) peptides have been extensively investigated for imaging of FAP- and integrin $\alpha_{\nu}\beta_3$ -positive tumors. In this study, a FAPI-RGD heterodimer was radiolabeled with ⁶⁸Ga and evaluated in patients with cancer. We hypothesized that the heterodimer, recognizing both FAP and integrin $\alpha_{\nu}\beta_{3}$, would be advantageous because of its dual-receptor-targeting property. Methods: The effective dose of ⁶⁸Ga-FAPI-RGD was evaluated in 3 healthy volunteers. The clinical feasibility of ⁶⁸Ga-FAPI-RGD PET/CT was evaluated in 22 patients with various types of cancer, and the results were compared with those of ¹⁸F-FDG and ⁶⁸Ga-FAPI-46. Results: ⁶⁸Ga-FAPI-RGD was tolerated well, with no adverse events in any of the healthy volunteers or patients. The effective dose from ⁶⁸Ga-FAPI-RGD PET/CT was 1.01×10^{-2} mSv/MBq. In clinical investigations with different types of cancer, the radiotracer uptake and tumor-to-background ratio (TBR) of primary and metastatic lesions in ⁶⁸Ga-FAPI-RGD PET/CT were significantly higher than those in ¹⁸F-FDG PET/CT (primary tumors: SUV_{max}, 18.0 vs. 9.1 [P < 0.001], and TBR, 15.2 vs. 5.5 [P < 0.001]; lymph node metastases: SUV_{max}, 12.1 vs. 6.1 [P < 0.001], and TBR, 13.3 vs. 4.1 [P < 0.001]), resulting in an improved lesion detection rate and tumor delineation, particularly for the diagnosis of lymph node (99% vs. 91%) and bone (100% vs. 80%) metastases. ⁶⁸Ga-FAPI-RGD PET/CT also yielded a higher radiotracer uptake and TBR than ⁶⁸Ga-FAPI-46 PET/CT did. Conclusion: 68 Ga-FAPI-RGD exhibited improved tumor uptake and TBR compared with ¹⁸F-FDG and ⁶⁸Ga-FAPI PET/CT. This study demonstrated the safety and clinical feasibility of ⁶⁸Ga-FAPI-RGD PET/CT for imaging of various types of cancer.

Received Dec. 30, 2022; revision accepted Mar. 17, 2023.

*Contributed equally to this work.

Published online May. 04, 2023.

COPYRIGHT © 2023 by the Society of Nuclear Medicine and Molecular Imaging.

Key Words: fibroblast activation protein; integrin $\alpha_v\beta_3$; heterodimer; cancer-associated-fibroblasts; PET

J Nucl Med 2023; 00:1–8 DOI: 10.2967/jnumed.122.265383

Т

umor receptor imaging is an important component of oncologic molecular imaging and plays a key role in cancer diagnosis and management. It is made possible by the intense expression of specific biomarkers in the cellular membrane. Integrin $\alpha_{v}\beta_{3}$ is a heterodimeric transmembrane glycoprotein that is highly expressed in activated endothelial cells, newly formed blood vessels, and several types of tumor cells. In contrast, it exhibits low or no expression in normal cells (1). Therefore, integrin $\alpha_{v}\beta_{3}$ is a promising target for tumor imaging and therapy (2). The tripeptide Arg-Gly-Asp (RGD) moiety exhibits a high binding affinity and specificity for integrin $\alpha_{v}\beta_{3}$. Various RGD-based cyclic peptides have been labeled with radionuclides and extensively evaluated for PET or SPECT imaging of cancers (2). However, the rapid blood clearance of RGD peptides is one of the reasons that their application is limited in radionuclide therapy (3). The need to improve the pharmacokinetics of RGD peptides has led to multimeric strategies or conjugation with albuminbinding moieties (3,4). These approaches allow the transformation of a drug into a theranostic agent for use as both an imaging agent and a therapeutic agent.

The importance of the tumor microenvironment in cancer development and clinical prognosis is now widely appreciated (5). Besides tumor cells and tumor angiogenesis, cancer-associated fibroblasts of the tumor microenvironment are the major components of solid tumors (6). Fibroblast activation protein (FAP)– α is highly expressed in cancer-associated fibroblasts in most epithelial cancers but is weakly expressed in normal tissues, making it an attractive target for cancer imaging and therapy (7). In the past few years, quinolinebased FAP inhibitor (FAPI) PET/CT has become an active field in nuclear oncology (7,8). Various studies have demonstrated that

For correspondence or reprints, contact Haojun Chen (leochen0821@ foxmail.com) or Xiaoyuan Chen (chen.shawn@nus.edu.sg).

Immediate Open Access: Creative Commons Attribution 4.0 International License (CC BY) allows users to share and adapt with attribution, excluding materials credited to previous publications. License: https://creativecommons.org/licenses/by/4.0/. Details: http://jnm.snmjournals.org/site/misc/permission.xhtml.

FAPI-based radiopharmaceuticals are promising radiotracers for cancer diagnosis, staging, and restaging. They may be better alternatives for cancer types that exhibit low to moderate uptake of ¹⁸F-FDG, including gastric, pancreatic, and liver cancers (9).

Recently, a heterodimeric peptide, denoted as FAPI-RGD, was synthesized from FAPI-02 and cyclo-RGD-D-Phe-Lys (c[RGDfK]) for targeting both FAP and integrin $\alpha_{\nu}\beta_3$ receptors (10). It was radiolabeled with ⁶⁸Ga for preclinical evaluation and was further assessed in a pilot clinical study. The tumor uptake and retention of ⁶⁸Ga-FAPI-RGD were significantly greater than those of ⁶⁸Ga-FAPI-46 and ⁶⁸Ga-c(RGDfK) in mouse xenografts (10). Furthermore, this pilot clinical study on 6 patients demonstrated that ⁶⁸Ga-FAPI-RGD PET/CT enabled visualization of tumor lesions with favorable imaging contrast. These results encouraged us to further explore the role of ⁶⁸Ga-FAPI-RGD PET/CT for cancer imaging.

The aim of this study was to evaluate, in patients with various types of cancer, the radiotracer uptake and clinical feasibility of ⁶⁸Ga-FAPI-RGD PET/CT compared with those of ¹⁸F-FDG and ⁶⁸Ga-FAPI-46 PET/CT.

MATERIALS AND METHODS

Chemistry and Radiochemistry

The detailed synthesis procedure for FAPI-RGD was reported recently (*10*). Information on the chemicals and reagents is briefly presented in the supplemental materials (available at http://jnm.snmjournals. org). ⁶⁸Ga-radiolabeling of FAPI-02, FAPI-46, c(RGDfK), and FAPI-RGD variants was performed as previously described (*11–13*). In brief, 25 nmol of FAPI-RGD in 1 mL of sodium acetate buffer (0.25 M) were reacted with 4 mL of ⁶⁸Ga-solution (1.1 GBq in 0.6 M HCl) at 100°C for 15 min. For clinical imaging, the final product was passed through a 0.22- μ m Millipore filter for sterilization of each preparation of ⁶⁸Ga-FAPI-RGD. Quality control was performed using ultraviolet and radio-high-performance liquid chromatography (supplemental materials). The stability of the radiolabeled compound was determined by incubating the product in phosphate-buffered saline at 37°C and analyzing it via radio-high-performance liquid chromatography after 1, 2, and 4 h of incubation.

Clinical PET/CT Imaging in Healthy Volunteers and Patients with Cancer

The prospective clinical study protocol was approved by the institutional review board of the First Affiliated Hospital of Xiamen University and was registered at ClinicalTrials.gov (NCT05543317). Written informed consent was obtained from all healthy volunteers and patients. The dose of intravenously injected ⁶⁸Ga-FAPI-RGD was calculated according to the participants' body weight (3.0–3.7 MBq/kg), which corresponds to approximately 7–8 nmol per subject. Safety data (blood pressure, heart rate, and temperature) and adverse events were recorded before and 4 h after injection of ⁶⁸Ga-FAPI-RGD. The PET/CT scanning and reconstruction protocols are presented in the supplemental materials. For dosimetry evaluation, ⁶⁸Ga-FAPI-RGD PET imaging was performed at 30, 60, and 180 min after tracer injection. Time–activity curve fitting and subsequent dose calculations were performed using OLINDA/EXM software, version 1.1 (*14*).

All patients underwent paired ⁶⁸Ga-FAPI-RGD and ¹⁸F-FDG PET/ CT scans. An additional ⁶⁸Ga-FAPI-46 PET/CT scan was performed for comparative purposes depending on the patient's willingness. We evaluated the in vivo distribution pattern of ⁶⁸Ga-FAPI-RGD at later time points, by performing 3-h-delayed ⁶⁸Ga-FAPI-RGD PET/CT scans for all patients (because of the relatively short half-life [68 min] of ⁶⁸Ga). All PET images were evaluated by 2 board-certified and experienced nuclear medicine physicians. Disagreements were resolved via consensus. For quantitative analysis, the SUV_{max} was used to quantify radiopharmaceutical uptake by normal organs and tumor tissues. Tracer uptake in normal organs (background) was quantified by SUV_{mean} , which was delineated with a sphere that had a diameter of 1 cm (for small organs, including thyroid, salivary gland, and pancreas) to 2 cm (for other organs, including brain, heart, liver, kidney, spleen, muscle, and bone marrow) placed inside the organ parenchyma. The tumor-tobackground ratio (TBR) was calculated as tumor SUV_{max} /background SUV_{mean} .

To evaluate the diagnostic performance of ⁶⁸Ga-FAPI-RGD and ¹⁸F-FDG PET imaging, the results of the visually interpreted PET images were compared with the histopathologic results (via surgery or biopsy), which were used as the gold standard for the final diagnosis. For patients for whom tissue diagnosis was not applicable, clinical and radiographic follow-up data were used as the reference standard to validate the PET/CT findings. Lesions were considered malignant on the basis of any of the following follow-up criteria: typical malignant features confirmed by multimodal medical imaging, significant progression on follow-up imaging, or a significant decrease in posttreatment tumor size. The minimum follow-up period was 3 mo. Histopathologic staining of surgical and biopsy samples was performed as previously described (*15*).

Statistical Analysis

All statistical analyses were conducted using Prism (version 8.0; GraphPad Software Inc.) and SPSS Statistics (version 22.0; IBM Corp.). All quantitative data are expressed as the mean. The Wilcoxon matched-pairs signed-rank test was used to compare SUVs derived from ¹⁸F-FDG, ⁶⁸Ga-FAPI-RGD, and ⁶⁸Ga-FAPI-46 PET/CT. The McNemar test was used to compare the lesion detectability of the different PET/CT scans. Statistical significance was defined as a *P* value of less than 0.05.

RESULTS

Synthesis and Radiolabeling

⁶⁸Ga-FAPI-RGD was radiolabeled at a specific activity of approximately 33 GBq/μmol, with over 99% radiochemical purity after purification (Supplemental Fig. 1A). High-performance liquid chromatography analysis revealed that ⁶⁸Ga-FAPI-RGD had a high stability for up to 4 h, with no significant demetallation observed in phosphate-buffered saline (>99%) (Supplemental Figs. 1B–1D).

Safety and Radiation Dosimetry in Healthy Volunteers

All observed vital signs (including temperature, heart rate, and blood pressure) remained normal during the injection and 4-h postinjection follow-up. ⁶⁸Ga-FAPI-RGD was tolerated well, with no adverse events in any of the healthy volunteers or patients. Representative PET images and biodistribution data of healthy volunteers (n = 3) are provided in Figure 1. Tracer uptake rapidly decreased in most normal organs from 30 to 180 min, particularly in the thyroid, pancreas, and salivary glands. The ⁶⁸Ga-FAPI-RGD effective dose was 1.01×10^{-2} mSv/MBq (Supplemental Table 1), which was comparable to that of ⁶⁸Ga-FAPI-02 (1.80×10^{-2} mSv/MBq) (*16*). The organ with the highest effective dose was the thyroid (3.01×10^{-3} mSv/MBq), followed by the urinary bladder wall (1.37×10^{-3} mSv/MBq), liver (1.10×10^{-3} mSv/MBq), and lungs (1.09×10^{-3} mSv/MBq).

Patients' Characteristics

From July 1 to September 15, 2022, 22 patients with cancer (15 men; median age, 57 y; range, 34–79 y; 17 for staging and 5 for restaging) who underwent paired ⁶⁸Ga-FAPI-RGD and ¹⁸F-FDG PET/CT were enrolled in this study. The median interval between

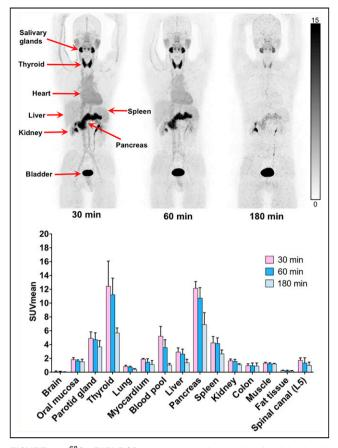

FIGURE 1. ⁶⁸Ga-FAPI-RGD at 30, 60, and 180 min after injection in healthy volunteers, and SUV_{mean} of normal organs at corresponding time points (n = 3).

the 2 scans was 4 d (range, 1–7 d). Furthermore, 7 of the 22 patients underwent additional ⁶⁸Ga-FAPI-46 PET/CT for comparison. Among the 22 patients, the final diagnosis was based on the histopathologic results for 20 and diagnostic radiology results for 2. Detailed information on the enrolled patients is provided in

Supplemental Table 2.

Dual-Time-Point ⁶⁸Ga-FAPI-RGD PET/CT Imaging in Patients with Cancer

To evaluate the in vivo distribution pattern of the radiotracer and tumor uptake over time, dual-time-point ⁶⁸Ga-FAPI-RGD PET/CT (1 vs. 3 h) was performed for all patients. As demonstrated in Figure 2, most tumor lesions demonstrated increased uptake over time. Specifically, SUV_{max} derived from the delayed scan (3 h) was significantly higher than SUV_{max} derived from routine scans (1 h) in the primary tumors (18.0 vs. 12.6; P < 0.001), lymph node metastases (12.1 vs. 9.3; P < 0.001), lung metastases (median, 8.0 vs. 4.6; P < 0.001), and bone metastases (16.2 vs. 13.2; P <0.001). Interestingly, background activity decreased greatly over time. Consequently, TBR improved significantly in primary tumors with involved lymph nodes and with lung, liver, peritoneal, and bone metastases. Detailed data are presented in Supplemental Table 3.

Comparison of ⁶⁸Ga-FAPI-RGD and ¹⁸F-FDG Uptake in Patients with Cancer

Among the 17 patients who underwent paired ⁶⁸Ga-FAPI-RGD and ¹⁸F-FDG PET/CT for initial staging, ⁶⁸Ga-FAPI-RGD PET/ CT allowed detection of all primary tumors (19/19) with intense radiotracer uptake, whereas ¹⁸F-FDG PET/CT resulted in 3 missed tumor lesions in 1 patient with multifocal breast cancer. In all primary tumors, SUV_{max} was significantly higher when derived from ⁶⁸Ga-FAPI-RGD PET/CT than from ¹⁸F-FDG (18.0 vs. 9.1, P <0.001). Furthermore, the TBRs of the primary tumors from ⁶⁸Ga-FAPI-RGD PET/CT were approximately 3 times greater than those from ¹⁸F-FDG PET/CT (15.2 vs. 5.5, P < 0.001). Detailed data and representative images are presented in Table 1 and Figure 3, respectively.

Among the 22 patients who underwent paired ⁶⁸Ga-FAPI-RGD and ¹⁸F-FDG PET/CT, 129 lymph node metastases and 149 bone and visceral metastases were evaluated (including bone [n = 80], lung [n = 25], liver [n = 14], peritoneal [n = 17], and other [n = 17]13] metastases). 68Ga-FAPI-RGD PET/CT revealed a significantly higher SUV_{max} and TBR than did ¹⁸F-FDG PET/CT in most metastatic lesions. Interestingly, the SUV_{max} and TBR of lymph node metastases derived from ⁶⁸Ga-FAPI-RGD PET/CT were 2 to 3 times greater than those derived from ¹⁸F-FDG PET/CT (SUV_{max}, 12.1 vs. 6.1 [P < 0.001]; TBR, 13.3 vs. 4.1 [P < 0.001]), resulting in a greater number of metastatic lesions detected by ⁶⁸Ga-FAPI-RGD than by ¹⁸F-FDG PET/CT (99% [128/129] vs. 91% [117/ 129], P = 0.003). Regarding imaging of bone and visceral metastases, ⁶⁸Ga-FAPI-RGD PET/CT demonstrated significantly higher radiotracer uptake and a 2- to 3-fold higher TBR than did ¹⁸F-FDG PET/CT in most tumor lesions, including the lung, liver, bone, and peritoneal metastases. Consequently, ⁶⁸Ga-FAPI-RGD PET/CT yielded significantly higher lesion detection rates than ¹⁸F-FDG for the diagnosis of bone and visceral metastases (96% [143/149] vs. 79% [118/149], P < 0.001). Representative PET/CT images with FAP and integrin $\alpha_v \beta_3$ staining are presented in Figure 4.

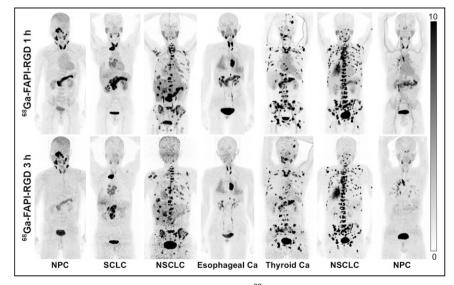

FIGURE 2. Maximum-intensity-projection images of 68 Ga-FAPI-RGD PET/CT at 1 and 3 h after injection in different types of cancer. Ca = cancer; NPC = nasopharyngeal carcinoma; SCLC = small cell lung cancer.

	Compa	Comparison of SUV _{max}	ax trom "Gé	a-FAPI-RGD and	from "Ga-FAPI-FIGU and "F-FUG PEI/CI in Primary and Metastatic lumors	l in Primary	and Metastatic	lumors		
			Ū	68Ga-FAPI-RGD PET/CT	ET/CT		¹⁸ F-FDG PET/CT	л 	P (FAPI-RGD vs. FDG)	D vs. FDG)
Tumor type	и	Size (cm)	Positive tumors <i>(n</i>)	SUV _{max}	TBR	Positive tumors <i>(n</i>)	SUV _{max}	TBR	Median SUV _{max}	TBR
Primary										
Total	19	2.5 (0.6–6.5)	19	18.0 (7.0–40.3)	15.2 (7.0–57.6)	16	9.1 (1.7–15.5)	5.5 (1.7–14.3)	<0.001	<0.001
NPC	e	1.9 (1.3–2.4)	က	19.3 (16.5–25.8)	13.8 (10.3–15.2)	e	10.9 (7.8–11.8)	5.5 (4.9–7.9)	0.109	0.109
Breast cancer*	n	0.8 (0.6–0.8)	ო	16.2 (7.1–18.9)	27.0 (11.8–31.5)	0	2.1 (1.7–2.4)	2.1 (1.7–2.4)	0.109	0.109
Esophageal cancer	4	2.4 (1.8–2.7)	4	30.1 (21.3–40.3)	33.4 (23.7–57.6)	4	12.1 (9.1–15.5)	7.2 (5.4–10.2)	0.068	0.068
NSCLC	n	2.6 (2.5–6.5)	ო	14.8 (12.9–18.0)	16.1 (14.5–24.7)	ი	7.8 (6.8–12.9)	10.4 (3.2–14.3)	0.18	0.109
SCLC	2	4.2 (3.6–4.8)	2	9.1 (8.9–9.2)	7.5 (6.1–8.9)	2	6.7 (5.5–7.8)	3.4 (3.2–3.5)	NA	NA
Pancreatic cancer	-	4.3 (NA)	-	36.3 (NA)	51.9 (NA)	-	13.8 (NA)	6.6 (NA)	NA	NA
Ovarian cancer	с	3.8 (3.2–4.5)	С	12.4 (7.0–25.6)	12.4 (7.0–14.2)	S	9.9 (8.1–12.6)	5.7 (5.0–6.8)	0.285	0.109
Metastases										
Lymph node mets (total)	129	1.1 (0.4–3.6)	128	12.1 (2.0–27.1)	13.3 (1.8–38.7)	117	6.1 (1.0–13.7)	4.1 (1.0–14.2)	<0.001	<0.001
Lung mets	25	0.9 (0.3–3.5)	19	8.0 (0.9–15.7)	15.6 (1.1–39.3)	17	4.9 (0.7–7.1)	10.0 (0.9–22.3)	<0.001	<0.001
Liver mets	14	1.4 (0.6–3.9)	14	11.2 (3.9–19.4)	7.3 (3.6–16.8)	5	5.3 (2.3–12.0)	1.9 (1.0–5.0)	0.005	0.001
Bone mets	80	1.3 (0.5–8.2)	80	16.2 (5.6–49.6)	15.6 (6.3–70.9)	64	5.2 (0.9–11.8)	4.7 (0.9–13.8)	<0.001	<0.001
Peritoneal mets	17	NA⁺	17	16.0 (6.4–18.8)	16.8 (3.6–22.9)	17	10.3 (4.7–14.1)	7.1 (2.6–10.1)	<0.001	<0.001
Other mets [‡]	13	0.8 (0.4–2.3)	13	8.6 (4.0–10.0)	10.0 (6.3–207.5)	თ	6.6 (3.4–11.9)	3.4 (1.0–6.0)	0.196	0.001
*One patient was diagnosed with multifocal breast cancer (4 primary tumors). 1 ocianaiza contract ha colo dated handloo of difference from of activated metabolis (macerilar chande)	ith multifoc	al breast cance	r (4 primary tu	mors). motoctacio (izrocu						
testori size carriet be calculated because of unities type of periodical interastasis (in egular single): [†] Other mets included splenic ($n = 2$), adrenal ($n = 1$), brain ($n = 4$), and subcutaneous ($n = 5$) mets.	n = 2, plet	rral (n = 1), adre	and $(n = 1)$, br	ain $(n = 4)$, and su	the strape). The strape is the strape of the strape is the strape of th) mets.				
NPC = nasopnaryngeal carcinoma; SULC = small lung cancer; mets = metastases; NA = not applicable. Continuous data are median and range. Quantitative data from ⁶⁸ Ga-FAPI-RGD and ¹⁸ F-FDG PET/CT were acquired at 3 h and 1 h after injection, respectively.	ioma; SULU nd range. G	uantitative data	ancer; mets = u from ⁶⁸ Ga-F/	API-RGD and ¹⁸ F-F	= not applicable. -DG PET/CT were	acquired at 3	h and 1 h after inj	jection, respective	ely.	

from ⁶⁸Ga-FAPI-BGD and ¹⁸F-FDG PET/CT in Primary and Metastatic Tumors TABLE 1 Comparison of SUM...

4 The Journal of Nuclear Medicine • Vol. 00 • No. 00 • XXXX 2023

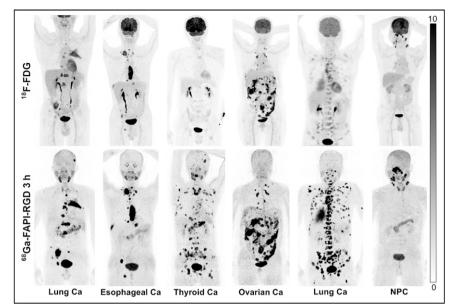

FIGURE 3. Maximum-intensity-projection images of ¹⁸F-FDG and ⁶⁸Ga-FAPI-RGD PET/CT in patients with different types of cancer. Ca = cancer; NPC = nasopharyngeal carcinoma.

Comparison of ⁶⁸Ga-FAP-RGD and ⁶⁸Ga-FAPI-46 Uptake in Patients with Cancer

⁶⁸Ga-FAPI-RGD and ⁶⁸Ga-FAPI-46 PET/CT were compared among 7 patients with 5 types of cancer. Three patients were treatment-naïve, and 4 had recurrent or progressive disease. Although the SUV_{max} and TBR of primary tumors from ⁶⁸Ga-FAPI-RGD PET/CT seemed higher than those from ⁶⁸Ga-FAPI-46 (SUV_{max}, 25.8 vs. 14.5 [P = 0.109]; TBR, 15.2 vs. 7.6 [P = 0.109]), no statistical difference was observed (Table 2). Regarding the 102 metastatic lesions evaluated, 68Ga-FAPI-RGD PET/CT yielded a significantly higher SUV_{max} and TBR than did ⁶⁸Ga-FAPI-46 in lymph node metastases (SUV_{max}, 15.5 vs. 8.7 [P < 0.001]; TBR, 13.2 vs. 8.1 [P < 0.001]), lung metastases (SUV_{max}, 9.5 vs. 6.4 [P = 0.004]; TBR, 18.8 vs. 12.5 [P = 0.003]), and bone metastases (SUV_{max}, 13.7 vs. 6.8 [P < 0.001]; TBR, 14.5 vs. 6.3 [P < 0.001]) (Fig. 5). Representative PET images are presented in Figure 6. Interestingly, in 1 patient with small cell lung cancer, 4 bone metastases and 3 liver metastases exhibited no abnormal uptake of ⁶⁸Ga-FAPI-46, but

uptake of ⁶⁸Ga-FAPI-RGD was increased. Immunohistochemical staining of a liver metastasis demonstrated negative FAP expression but positive integrin $\alpha_v\beta_3$ expression (Fig. 7A). Notably, in another patient with nasopharyngeal carcinoma, both tracers exhibited similar uptake in several metastatic lung lesions, which demonstrated positive FAP expression and negative integrin $\alpha_v\beta_3$ expression (Fig. 7B).

DISCUSSION

As pan-cancer biomarkers, FAP with radiolabeled FAPI-based molecules (including FAPI-04/46) have yielded encouraging results for PET imaging of cancer (7,9). However, the relatively short tumor retention time may hamper the use of FAP molecules for radioligand therapy applications. We and others have applied the polyvalence effect to develop homomultimers to enhance tumor uptake and retention, and dimeric FAPI-based tracers have been syn-

thesized and evaluated (17,18). A dual-receptor-targeting approach with a heterodimer is another strategy to improve the tumortargeting efficacy, especially for imaging probes that recognize only 1 receptor (19). Considering that our previous data showed tumor uptake and retention of ⁶⁸Ga-FAPI-RGD to be significantly greater than those of ⁶⁸Ga-FAPI-46 and ⁶⁸Ga-c(RGDfK) in mouse xenografts (10), we speculated that ⁶⁸Ga-FAPI-RGD would be a promising radiotracer for imaging tumors expressing either FAP or integrin $\alpha_{v}\beta_{3}$. In the present study, ⁶⁸Ga-FAPI-RGD, a heterodimeric PET tracer that targets both FAP and integrin $\alpha_v\beta_3$, was evaluated in 3 healthy volunteers and 22 patients with cancer. Our clinical studies demonstrated ⁶⁸Ga-FAPI-RGD to be a promising PET agent that allows imaging of various types of cancer. Its dualreceptor-targeting property results in improved tumor uptake and retention, allowing imaging of tumors with either or both receptor expression patterns.

⁶⁸Ga-FAPI-RGD was safe and well tolerated in all healthy volunteers and patients with cancer. The average effective whole-

body dose of 68 Ga-FAPI-RGD was 1.01 imes 10^{-2} mSv/MBq, which is comparable to the effective doses of ⁶⁸Ga-FAPI-02 and 68 Ga-FAPI-04 (1.64 \times 10⁻² mSv/MBg and 1.80×10^{-2} mSv/MBq) (16). However, intense physiologic 68Ga-FAPI-RGD uptake was observed in the thyroid and pancreas, with a distribution pattern similar to that of ⁶⁸Ga-FAPI dimers previously reported by us and others (17.18). Interestingly, significantly decreased 68Ga-FAPI-RGD activity was observed in normal organs (particularly in the thyroid, pancreas, and salivary glands), whereas increased uptake was observed in tumor lesions from 0.5 to 3 h after injection, resulting in optimized lesion contrast in delayed scans. Therefore, we speculate that additional delayed 68Ga-FAPI-RGD PET/CT scans may help improve the lesion

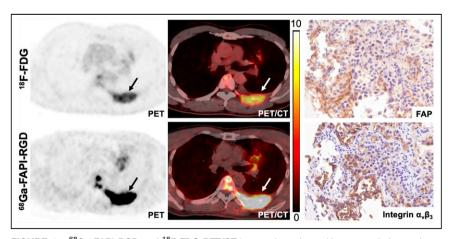

FIGURE 4. ⁶⁸Ga-FAPI-RGD and ¹⁸F-FDG PET/CT images in patient with metastatic lung adenocarcinoma. Immunohistochemical staining from left rib metastasis (arrow) revealed positive FAP and integrin $\alpha_{v}\beta_{3}$ expression.

 TABLE 2

 Comparison of SUV_{max} on ⁶⁸Ga-FAPI-RGD and ⁶⁸Ga-FAPI-46 PET/CT Images in Primary and Metastatic Lesions

				Positive	SUV _{max}	¢.	TBR	
Tumor type	n	Tumor size (cm)	Tracer	lesions (n)	Median	Р	Median	Р
Primary tumors								
NPC	1	2.4 (NA)	⁶⁸ Ga-FAPI-RGD		25.8	NA	15.2	NA
			⁶⁸ Ga-FAPI-46		14.5		7.6	
SCLC	1	4.8 (NA)	⁶⁸ Ga-FAPI-RGD		9.2	NA	6.1	NA
			⁶⁸ Ga-FAPI-46		5.8		3.4	
Pancreatic cancer	1	4.3 (NA)	⁶⁸ Ga-FAPI-RGD		36.3	NA	51.9	NA
			⁶⁸ Ga-FAPI-46		31.1		38.9	
Total	3	4.3 (2.4–4.8)	⁶⁸ Ga-FAPI-RGD		25.8 (9.2–36.3)	0.109	15.2 (6.1–51.9)	0.109
			⁶⁸ Ga-FAPI-46		14.5 (5.8–31.1)		7.6 (3.4–38.9)	
Metastases								
Lymph node mets (total)	46	1.1 (0.6–2.8)	⁶⁸ Ga-FAPI-RGD	46	15.5 (4.3–27.1)	<0.001	13.2 (3.3–38.7)	<0.001
			⁶⁸ Ga-FAPI-46	46	8.7 (3.3–23.3)		8.1 (2.7–18.2)	
Brain mets	4	0.7 (0.4–0.7)	⁶⁸ Ga-FAPI-RGD	4	5.8 (4.0-8.3)	0.068	143.8 (80.0–207.5)	0.068
			⁶⁸ Ga-FAPI-46	4	3.0 (2.5–4.2)		83.7 (65.0–85.0)	
Lung mets	15	1.1 (0.5–1.4)	⁶⁸ Ga-FAPI-RGD	13	9.5 (2.0–15.7)	0.004	18.8 (2.0–39.3)	0.003
			⁶⁸ Ga-FAPI-46	13	6.4 (1.6–13.3)		12.5 (1.6–33.3)	
Liver mets	7	1.1 (0.6–1.4)	⁶⁸ Ga-FAPI-RGD	7	6.9 (3.9–16.8)	0.028	6.3 (3.6–16.8)	0.028
			⁶⁸ Ga-FAPI-46	4	3.4 (1.8–16.2)		3.4 (1.8–16.2)	
Subcutaneous mets	5	0.8 (0.7–0.9)	⁶⁸ Ga-FAPI-RGD	5	8.6 (6.6–10.0)	0.138	7.2 (5.5–10.0)	0.08
			⁶⁸ Ga-FAPI-46	5	7.2 (6.1–9.0)		5.1 (3.6–8.2)	
Bone mets	29	1.2 (0.5–8.2)	⁶⁸ Ga-FAPI-RGD	29	13.7 (6.1–27.6)	< 0.001	14.5 (6.3–27.6)	< 0.001
			⁶⁸ Ga-FAPI-46	25	6.8 (1.2–19.6)		6.3 (1.8–21.8)	

NPC = nasopharyngeal carcinoma; NA = not applicable; SCLC = small lung cancer; mets = metastases. Data in parentheses are ranges.

detection rate and offer advantages for discrimination of tumor and nontumor lesions. However, the clinical benefits of delayed scans require further investigation in a larger patient population.

The SUV_{max} and TBR of primary tumors from ⁶⁸Ga-FAPI-RGD PET/CT were significantly higher than those from ¹⁸F-FDG PET/CT, particularly in non–small cell lung cancer (NSCLC) and in esophageal, breast, and pancreatic cancers. The reason for this finding is that all primary tumors (19/19) were satisfactorily visualized via ⁶⁸Ga-FAPI-RGD, whereas 3 breast cancer lesions were missed via ¹⁸F-FDG. ⁶⁸Ga-FAPI-RGD PET/CT also demonstrated significantly

greater radiotracer uptake in lymph node, bone, and visceral metastases and a significantly higher TBR than ¹⁸F-FDG PET/CT, resulting in an improved lesion detection rate, particularly for the diagnosis of lymph node (99% vs. 91%) and bone (100% vs. 80%) metastases. However, in our previous ⁶⁸Ga-FAPI-RGD PET/CT study on 6 patients, the tumor uptake of ⁶⁸Ga-FAPI-RGD did not differ from that of ¹⁸F-FDG (*10*). Possible explanations may be the limited number of patients, different cancer types investigated, and different acquisition time after injection (30–120 min vs. 60–180 min). According to the results of the present study, ⁶⁸Ga-FAPI-RGD may

be more suitable for imaging tumors with both FAP and integrin $\alpha_v\beta_3$ expression, particularly for NSCLC and esophageal cancer (20,21). First, the radiotracer uptake and TBR derived from ⁶⁸Ga-FAPI-RGD PET/ CT were higher than those from ¹⁸F-FDG in these cancer types, resulting in improved lesion detectability, particularly of liver, bone, and brain metastases. These results suggest that ⁶⁸Ga-FAPI-RGD PET/CT may contribute to the diagnosis of NSCLC and esophageal cancer, especially in detecting

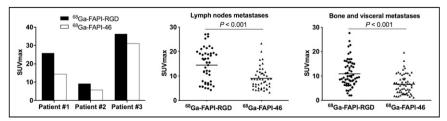

FIGURE 5. Quantitative comparison between ⁶⁸Ga-FAPI-RGD and ⁶⁸Ga-FAPI-46 in primary tumor (left), lymph node (middle), and bone and visceral metastases (right).

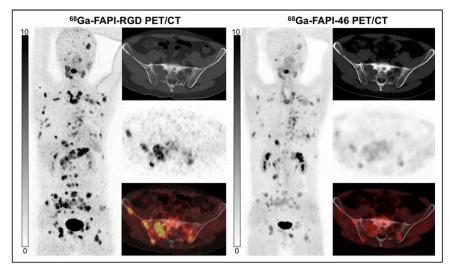

FIGURE 6. ⁶⁸Ga-FAPI-RGD PET/CT shows significantly higher radiotracer uptake than ⁶⁸Ga-FAPI-46 in patient with metastatic thyroid cancer.

small metastases with low-to-moderate uptake on ¹⁸F-FDG PET/ CT. Second, false-positive findings in the mediastinal lymph nodes often confound interpretation of preoperative ¹⁸F-FDG PET/CT images in NSCLC and esophageal cancer. On the basis of previous publications, nonmetastatic reactive lymph nodes presenting increased ¹⁸F-FDG uptake might be correctly diagnosed either by FAP or by integrin $\alpha_v\beta_3$ -targeting radiotracers (*21–24*). Therefore, ⁶⁸Ga-FAPI-RGD PET/CT may be more suitable than ¹⁸F-FDG PET/ CT for determining the preoperative lymph node status in these cancer types. Taken together, the results indicate that NSCLC and esophageal cancer may be potential indications for future clinical use of ⁶⁸Ga-FAPI-RGD, and further prospective studies are warranted to confirm this possibility.

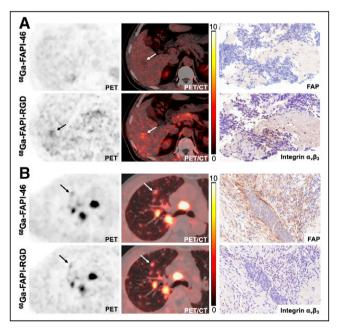

FIGURE 7. ⁶⁸Ga-FAPI-RGD and ⁶⁸Ga-FAPI-46 PET/CT images and immunohistochemical staining in patients with metastatic small cell lung cancer (A) and nasopharyngeal carcinoma (B). Biopsy site is indicated by arrow.

PET imaging demonstrated that the radiotracer uptake and TBR of 68Ga-FAPI-RGD were significantly higher than those of ⁶⁸Ga-FAPI-46, especially in the involved lymph node, bone, and visceral metastases. Interestingly, we noted that several lesions from metastatic small cell lung cancer and thyroid cancer exhibited low uptake of ⁶⁸Ga-FAPI-46 but higher uptake of ⁶⁸Ga-FAPI-RGD. Histopathologic results revealed low expression of FAP but higher expression of integrin $\alpha_{v}\beta_{3}$. Therefore, ⁶⁸Ga-FAPI-RGD PET/CT may be used to image tumors that are either FAP-positive or integrin $\alpha_{\nu}\beta_{3}$ -positive, whereas ⁶⁸Ga-FAPI-46 failed to visualize lesions that were FAP-negative and integrin $\alpha_v \beta_3$ -positive. Moreover, both tracers showed similar uptake in lesions with FAP-positive and integrin $\alpha_v\beta_3$ -negative expression, suggesting comparable FAPtargeting ability between ⁶⁸Ga-FAPI-RGD

and ⁶⁸Ga-FAPI-46. On the basis of these findings, we speculate that ⁶⁸Ga-FAPI-RGD PET/CT would be superior to ⁶⁸Ga-FAPI-46 PET/CT for the diagnosis of cancer, especially when ⁶⁸Ga-FAPI-46 PET/CT findings are inconclusive.

With the rather rapid washout from tumors and unsatisfactory therapeutic efficacy, ¹⁷⁷Lu-FAPI-04/46 may not be an optimal targeting vector for radioligand therapy (25,26). Besides the improved tumor uptake of ⁶⁸Ga-FAPI-RGD, the prolonged tumor retention was an unexpected finding in this study, as may be explained by the synergistic interaction between the 2 binding motifs in the heterodimer. It is possible that the binding of the first motif, even if only temporary, may first direct ⁶⁸Ga-FAPI-RGD to the target surface or reduce the off-rate of ⁶⁸Ga-FAPI-RGD, allowing the second binding motif to also attach to the tumor and therefore increasing the overall binding and the probability of adhering to the tumor (27). Improved tumor accumulation and prolonged tumor retention are the potential advantages of FAPI-RGD over the current FAPI variants, making it a suitable targeting vector after labeling with ¹⁷⁷Lu/⁹⁰Y/²²⁵Ac for therapeutic applications. In addition, the rapid clearance of ⁶⁸Ga-FAPI-RGD in normal organs, particularly in the thyroid, salivary glands, and blood pool, may decrease the absorbed dose delivered to normal human tissues. This possibility should be extensively studied in nuclear oncology research in the future.

Our study had several limitations. First, because of the relatively short half-life of ⁶⁸Ga, the in vivo distribution pattern and tumor retention of FAPI-RGD could not be fully investigated. Second, because few patients underwent paired ⁶⁸Ga-FAPI-RGD/¹⁸F-FDG (n = 22) or ⁶⁸Ga-FAPI-RGD/⁶⁸Ga-FAPI-46 PET/CT imaging (n = 7), only a descriptive comparison was possible. Third, this study focused primarily on lesion detection rates, and the specificity of ⁶⁸Ga-FAPI-RGD PET/CT requires further investigations with histopathologic confirmation. Furthermore, we were unable to compare ⁶⁸Ga-FAPI-RGD PET/CT with ⁶⁸Ga-RGD PET/CT in the same group of patients because of ethical considerations. ⁶⁸Ga-FAPI-RGD and ⁶⁸Ga-RGD PET/CT should be compared in future clinical research.

CONCLUSION

The study demonstrated the safety and clinical feasibility of ⁶⁸Ga-FAPI-RGD PET/CT for imaging of various types of cancer.

Further investigation of the diagnostic accuracy of ⁶⁸Ga-FAPI-RGD as a PET tracer, as well as its antitumor efficacy after labeling with therapeutic radionuclides, is necessary.

DISCLOSURE

This work was funded by the National Natural Science Foundation of China (82071961), Key Scientific Research Program for Young Scholars in Fujian (2021ZQNZD 016), Fujian Natural Science Foundation for Distinguished Young Scholars (2022J01310623), Fujian Research and Training Grants for Young and Middle-aged Leaders in Healthcare, Key Medical and Health Projects in Xiamen (3502Z20209002), The National University of Singapore Start-up Grant (NUHSRO/2020/133/Startup/08), NUS School of Medicine Nanomedicine Translational Research Programme (NUHSRO/2021/ 034/TRP/09/Nanomedicine), and National Medical Research Council (NMRC) Centre Grant Programme (CG21APR1005). Liang Zhao was partially funded by the China Scholarship Council (CSC). No other potential conflict of interest relevant to this article was reported.

KEY POINTS

QUESTION: Will a heterodimer that recognizes both FAP and integrin $\alpha_{\nu}\beta_3$ yield improved tumor uptake compared with ¹⁸F-FDG or ⁶⁸Ga-FAPI-46?

PERTINENT FINDINGS: This clinical study revealed that the tumor uptake and TBR of ⁶⁸Ga-FAPI-RGD were significantly higher than those of either ¹⁸F-FDG or ⁶⁸Ga-FAPI-46 in various types of cancer.

IMPLICATIONS FOR PATIENT CARE: The dual-receptortargeting property of ⁶⁸Ga-FAPI-RGD results in improved tumor uptake compared with ¹⁸F-FDG or ⁶⁸Ga-FAPI-46, enabling imaging of tumors with either or both receptor expression patterns.

REFERENCES

- Pang X, He X, Qiu Z, et al. Targeting integrin pathways: mechanisms and advances in therapy. *Signal Transduct Target Ther.* 2023;8:1–42.
- Chen H, Niu G, Wu H, Chen X. Clinical application of radiolabeled RGD peptides for PET imaging of integrin α_vβ₃. *Theranostics*. 2016;6:78–92.
- Zhao L, Chen H, Guo Z, et al. Targeted radionuclide therapy in patient-derived xenografts using ¹⁷⁷Lu-EB-RGD. *Mol Cancer Ther.* 2020;19:2034–2043.
- Carlsen EA, Loft M, Loft A, et al. Prospective phase II trial of [⁶⁸Ga]Ga-NODAGA-E[c(RGDyK)]₂ PET/CT imaging of integrin α_vβ₃ for prognostication in patients with neuroendocrine neoplasms. *J Nucl Med.* 2023;64:252–259.
- Bejarano L, Jordao MJC, Joyce JA. Therapeutic targeting of the tumor microenvironment. *Cancer Discov*. 2021;11:933–959.

- Kalluri R. The biology and function of fibroblasts in cancer. Nat Rev Cancer. 2016;16:582–598.
- Kratochwil C, Flechsig P, Lindner T, et al. ⁶⁸Ga-FAPI PET/CT: tracer uptake in 28 different kinds of cancer. J Nucl Med. 2019;60:801–805.
- Loktev A, Lindner T, Mier W, et al. A tumor-imaging method targeting cancerassociated fibroblasts. J Nucl Med. 2018;59:1423–1429.
- Sollini M, Kirienko M, Gelardi F, Fiz F, Gozzi N, Chiti A. State-of-the-art of FAPI-PET imaging: a systematic review and meta-analysis. *Eur J Nucl Med Mol Imaging*. 2021;48:4396–4414.
- Zang J, Wen X, Lin R, et al. Synthesis, preclinical evaluation and radiation dosimetry of a dual targeting PET tracer [⁶⁸Ga]Ga-FAPI-RGD. *Theranostics*. 2022;12: 7180–7190.
- Wen X, Xu P, Shi M, et al. Evans blue-modified radiolabeled fibroblast activation protein inhibitor as long-acting cancer therapeutics. *Theranostics*. 2022;12:422–433.
- Pang Y, Zhao L, Meng T, et al. PET imaging of fibroblast activation protein in various types of cancer using ⁶⁸Ga-FAP-2286: comparison with ¹⁸F-FDG and ⁶⁸Ga-FAPI-46 in a single-center, prospective study. *J Nucl Med.* 2023;64:386–394.
- Mitsuyuki K, Watabe T, Naka S, et al. Evaluation of integrin α_vβ₃ expression in murine xenograft models: [⁶⁸Ga]Ga-DOTA-C(RGDfK) PET study with immunohistochemical confirmation. *Diagnostics (Basel)*. 2021;11:1295–1303.
- Stabin MG, Sparks RB, Crowe E. OLINDA/EXM: the second-generation personal computer software for internal dose assessment in nuclear medicine. *J Nucl Med.* 2005;46:1023–1027.
- Chen H, Zhao L, Fu K, et al. Integrin α_yβ₃-targeted radionuclide therapy combined with immune checkpoint blockade immunotherapy synergistically enhances antitumor efficacy. *Theranostics*. 2019;9:7948–7960.
- Giesel FL, Kratochwil C, Lindner T, et al. ⁶⁸Ga-FAPI PET/CT: biodistribution and preliminary dosimetry estimate of 2 DOTA-containing FAP-targeting agents in patients with various cancers. *J Nucl Med.* 2019;60:386–392.
- Moon ES, Ballal S, Yadav MP, et al. Fibroblast activation protein (FAP) targeting homodimeric FAP inhibitor radiotheranostics: a step to improve tumor uptake and retention time. *Am J Nucl Med Mol Imaging*. 2021;11:476–491.
- Zhao L, Niu B, Fang J, et al. Synthesis, preclinical evaluation, and a pilot clinical PET imaging study of ⁶⁸Ga-labeled FAPI dimer. J Nucl Med. 2022;63:862–868.
- Boinapally S, Lisok A, Lofland G, et al. Hetero-bivalent agents targeting FAP and PSMA. *Eur J Nucl Med Mol Imaging*. 2022;49:4369–4381.
- Gao S, Wu H, Li W, et al. A pilot study imaging integrin αvβ3 with RGD PET/CT in suspected lung cancer patients. *Eur J Nucl Med Mol Imaging*. 2015;42:2029–2037.
- Dong Y, Wei Y, Chen G, et al. Relationship between clinicopathological characteristics and PET/CT uptake in esophageal squamous cell carcinoma: [¹⁸F]alfatide versus [¹⁸F]FDG. *Mol Imaging Biol.* 2019;21:175–182.
- 22. Jin X, Liang N, Wang M, et al. Integrin imaging with ^{99m}Tc-3PRGD2 SPECT/CT shows high specificity in the diagnosis of lymph node metastasis from non-small cell lung cancer. *Radiology*. 2016;281:958–966.
- Shang Q, Zhao L, Pang Y, Meng T, Chen H. Differentiation of reactive lymph nodes and tumor metastatic lymph nodes with ⁶⁸Ga-FAPI PET/CT in a patient with squamous cell lung cancer. *Clin Nucl Med.* 2022;47:458–461.
- Zhou X, Wang S, Xu X, et al. Higher accuracy of [⁶⁸Ga]Ga-DOTA-FAPI-04 PET/CT comparing with 2-[¹⁸F]FDG PET/CT in clinical staging of NSCLC. *Eur J Nucl Med Mol Imaging*. 2022;49:2983–2993.
- Assadi M, Rekabpour SJ, Jafari E, et al. Feasibility and therapeutic potential of ¹⁷⁷Lu-fibroblast activation protein inhibitor-46 for patients with relapsed or refractory cancers: a preliminary study. *Clin Nucl Med.* 2021;46:e523–e530.
- Zhao L, Chen J, Pang Y, et al. Fibroblast activation protein-based theranostics in cancer research: a state-of-the-art review. *Theranostics*. 2022;12:1557–1569.
- Chittasupho C. Multivalent ligand: design principle for targeted therapeutic delivery approach. *Ther Deliv.* 2012;3:1171–1187.