

Antibody-Guided Molecular Imaging of *Aspergillus* Lung Infections in Leukemia Patients

Johannes Schwenck*¹, Andreas Maurer*¹, Nicolas Beziere¹, Francesco Fiz¹, Frederic Boschetti², Susanne Geistlich³, Dominik Seyfried¹, Matthias Gunzer⁴, Gerald Reischl¹, Jöri Wehrmüller³, Walter Ehrlichmann¹, Marius Horger¹, Sergios Gatidis¹, Genna Davies⁵, Wichard Vogel¹, Christian la Fougère*¹, Bernd Pichler*¹, and Christopher Thornton*⁵

¹University Hospital of Tübingen, Tübingen, Germany; ²Chematech, Dijon, France; ³Paul Scherrer Institute, Villigen, Switzerland; ⁴University of Duisburg–Essen, Essen, Germany; and ⁵University of Exeter, Exeter, United Kingdom

Invasive pulmonary aspergillosis (IPA) caused by the fungus *Aspergillus fumigatus* (Fig. 1A) is a life-threatening lung disease of acute myeloid leukemia patients, with the diagnosis currently being reliant on invasive, slow, or nonspecific procedures, including chest CT (1). Here, we showcase the (to our knowledge)

first-time use in humans of an *Aspergillus*-specific radiotracer (2,3) administered to acute myeloid leukemia patients diagnosed with no IPA or with IPA according to consensus definitions of the disease. The subjects underwent ⁶⁴Cu-NODAGA-hJF5-PET/MRI on a compassionate-use basis according to the German

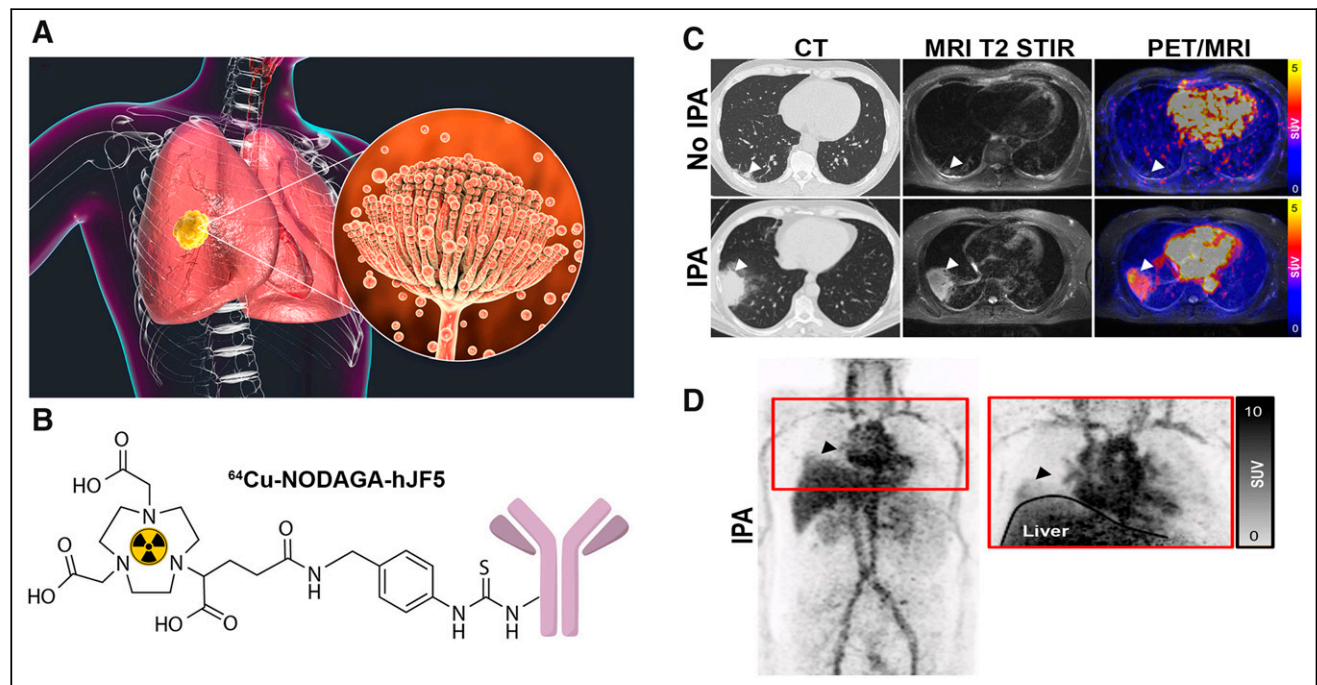

FIGURE 1. (A) Inhaled spores of opportunistic fungal pathogen *Aspergillus fumigatus* (inset) can lead to IPA in AML patients. (B) Chemical structure is shown for *Aspergillus*-specific radiotracer ⁶⁴Cu-NODAGA-hJF5. (C) Immuno-PET/MRI of patient 1 (no IPA) shows no tracer uptake in lung lesion (arrowheads); patient 2, diagnosed with IPA, shows enhanced tracer uptake in pulmonary lesion of right lower lobe (arrowheads). CT scans were acquired 1 wk before PET/MRI. (D) Maximum-intensity projection of ⁶⁴Cu-NODAGA-hJF5 in patient 2 shows pulmonary lesion (arrowheads).

Received Oct. 18, 2021; revision accepted Jan. 12, 2022.
 For correspondence or reprints, contact Christopher Thornton (c.r.thornton@exeter.ac.uk).
 *Contributed equally to this work.
 Published online Jul 21, 2022
 COPYRIGHT © 2022 by the Society of Nuclear Medicine and Molecular Imaging.
 DOI: 10.2967/jnumed.121.263251

Medicinal Products Act (Arzneimittelgesetz §13.2b). Scientific analysis was approved by the institutional review board (approval 206/2020BO2). Written informed consent was obtained from all patients.

Uptake of the tracer in pulmonary lesions was determined using PET/MRI 15–18 h after intravenous injection with 196–287 MBq (Figs. 1B and 1C). In patient 1, no tracer uptake (SUV_{max}, 2.5; SUV_{mean}, 1.1;

size [CT], $1.3 \times 1.2 \times 1.6$ cm) above background levels (SUV_{mean} liver, 5.9; SUV_{mean} blood pool, 6.5; SUV_{mean} lung, 0.9) was observed in the lung lesion, concordant with no IPA. Patient 2, diagnosed with IPA, showed pronounced uptake of the tracer in the pulmonary lesion of the right lower lobe (SUV_{max} , 5.94; size [CT], $6.2 \times 4.0 \times 4.1$ cm; SUV_{mean} liver, 6.1; SUV_{mean} blood pool, 7.0; SUV_{mean} lung, 0.8; maximum-intensity projection, Fig. 1D). This first-in-humans study shows the potential of antibody-guided PET for noninvasive IPA detection.

DISCLOSURE

Christopher Thornton is the director of ISCA Diagnostics Limited. No other potential conflict of interest relevant to this article was reported.

ACKNOWLEDGMENT

We thank the Werner Siemens Foundation and EU 7th Framework Programme (grant 602820) for funding.

REFERENCES

1. Rolle A-M, Hasenberg M, Thornton CR, et al. ImmunoPET/MR imaging allows specific detection of *Aspergillus* lung infection *in vivo*. *Proc Natl Acad Sci USA*. 2016;113:E1026–E1033.
2. Davies G, Rolle A-M, Maurer A, et al. Towards translational immunoPET/MR imaging of invasive pulmonary aspergillosis: the humanised monoclonal antibody JF5 detects *Aspergillus* lung infections *in vivo*. *Theranostics*. 2017;7:3398–3414.
3. Henneberg S, Hasenberg A, Maurer A, et al. Antibody-guided *in vivo* imaging of *Aspergillus fumigatus* lung infections during anti-fungal azole treatment. *Nat Commun*. 2021;12:1707.