

An Exocrine Pancreatic Stress Test with ^{11}C -Acetate PET and Secretin Stimulation

Joo Hyun O¹, Martin A. Lodge¹, Sanjay Jagannath², Jonathan M. Buscaglia³, Yetunde Olagbemiro¹, and Richard L. Wahl¹

¹Division of Nuclear Medicine, Russell H. Morgan Department of Radiology and Radiological Science, Johns Hopkins University School of Medicine, Baltimore, Maryland; ²Pancreas Center, Mercy Medical Center, Baltimore, Maryland; and ³Department of Medicine, Stony Brook University School of Medicine, Stony Brook, New York

The purpose of this study was to develop a noninvasive imaging test of pancreatic exocrine function. **Methods:** In this pilot study, 5 healthy volunteers underwent two 60-min dynamic ^{11}C -acetate PET studies, one before and one after intravenous secretin administration. Kinetic analysis of the pancreas was performed using a 1-compartment model and an image-derived input function. From summed images, standardized uptake values were measured from the pancreas and the liver, and the pancreas-to-liver ratio was computed. **Results:** The baseline k_1 and k_2 data for all 5 volunteers were consistent. After secretin stimulation, the k_1 and k_2 significantly increased (paired t test $P = 0.046$ and $P = 0.023$, respectively). In the summed PET images, the pancreas-to-liver ratio decreased ($P = 0.037$). Increased ^{11}C -acetate activity was observed in the duodenum after secretin stimulation consistent with secretin-induced secretion. **Conclusion:** ^{11}C -acetate PET studies with secretin stimulation show potential as a noninvasive method for assessing pancreatic exocrine function.

Key Words: ^{11}C -acetate PET; pancreas; secretin

J Nucl Med 2014; 55:1–4

DOI: 10.2967/jnumed.113.135681

Chronic pancreatitis has a high prevalence in developed countries, 25–30 cases per 100,000 people, and an even higher prevalence of approximately 5% in autopsy studies (1,2). The transition from acute pancreatitis, which is the second most common gastrointestinal discharge diagnosis in the United States, to chronic pancreatitis is challenging to identify. Accurate diagnosis of early chronic pancreatitis is difficult with imaging studies such as CT, MR imaging, endoscopic retrograde cholangiopancreatography, or endoscopic ultrasound. Pancreatic volume loss is evident only in the late stages, taking 5–10 y or longer to develop (3). Although imaging and function tests at the early stages of the disease are often negative, early recognition is important to help with accurate diagnosis, reduce disease progression, and prevent unnecessary interventions (4).

A pancreas function test is the most sensitive test described but is not readily performed at most centers (5). The pancreas function test involves passing a tube into the duodenum, injecting a supra-physiologic dose of secretin, and then collecting the pancreatic secretions over an hour to measure the bicarbonate concentration. Secretin is a hormone that stimulates the pancreatic ductal cells to excrete fluid and bicarbonate, and normally, the bicarbonate concentration will double after secretin stimulation in 15 min (6). The pancreas function test is uncomfortable for the patient, expensive, and time-consuming. A shorter-duration endoscopic collection of the pancreatic secretions is an alternative but is less sensitive (7). These current pancreatic function tests are so cumbersome and insensitive that they are essentially obsolete and not being used by most practitioners.

^{11}C -acetate PET was developed first to study oxygen metabolism in the myocardium and is currently applied in oncology for prostate cancer, hepatocellular carcinoma, and brain tumors (8). Intense ^{11}C -acetate uptake is consistently noted in the pancreas, plainly demarcating the organ, and ^{11}C -acetate PET has been used to discriminate between malignant and benign pancreatic diseases (9).

The purpose of this pilot study was to develop a noninvasive and sensitive pancreas function test. Such a test could aid in the diagnosis of early pancreatic dysfunction resulting from chronic pancreatitis. We evaluated ^{11}C -acetate PET in the basal and secretin-stimulated state to determine whether it had potential for this application.

MATERIALS AND METHODS

Five volunteers with no known diseases of the pancreas were studied. The study was approved by the institutional review board at Johns Hopkins University, and all volunteers provided written informed consent. During the volunteers' first visit, blood was drawn to assess the levels of liver enzymes, pancreatic enzymes, and basic electrolytes. The laboratory values had to be within reference limits.

During the volunteers' second visit, dynamic ^{11}C -acetate PET studies were performed twice—before and after administration of secretin. All PET data were acquired on a Discovery RX VCT PET/CT system (GE Healthcare) using identical techniques. After a low-dose CT scan for organ localization, ^{11}C -acetate was given intravenously (10 MBq/kg of body weight), and dynamic emission PET was immediately performed over 60 min (6×10 s, 6×20 s, 6×30 s, 6×60 s, 11×180 s, 3×300 s). PET data were acquired in 3-dimensional mode and reconstructed using ordered-subsets expectation maximization (2 iterations, 21 subsets, gaussian filter of 3 mm in full width at half maximum), incorporating corrections for randoms, dead time, scatter,

Received Dec. 9, 2013; revision accepted Mar. 14, 2014.

For correspondence or reprints contact: Richard L. Wahl, 601 N. Caroline St., Suite 3223, Baltimore, MD, 21287.

E-mail: rwahl@jhmi.edu

Published online

COPYRIGHT © 2014 by the Society of Nuclear Medicine and Molecular Imaging, Inc.

RGB

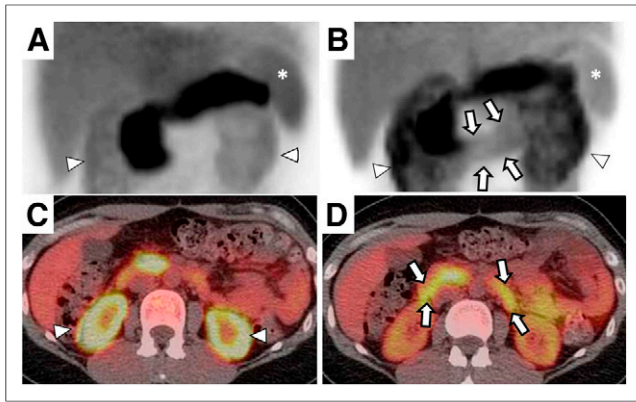

FIGURE 1. ^{11}C -acetate PET images. (A) In maximum-intensity-projection image at baseline, intense radiotracer activity is seen in pancreas. (B) In postsecretin stress image, pancreas is again clearly visualized, and additional activity is newly observed in duodenum (arrows). Kidneys (arrowheads) and spleen (asterisks) are also visualized. (C and D) Axial PET/CT fusion images of different subject before (C) and after (D) secretin stress.

attenuation, and detector normalization. Approximately 120 min after injection of ^{11}C -acetate for the first scan, recombinant human secretin (targeted dose, $0.4 \mu\text{g}/\text{kg}$) was injected intravenously over 1 min. Approximately 10 min after the secretin injection, the volunteers received a second injection of ^{11}C -acetate and a postsecretin dynamic PET scan was performed.

Kinetic analysis was performed using a 1-compartment model with a blood volume term and an image-derived input function. The pancreas was manually outlined on the baseline scan, and the same volume of interest was manually repositioned for the follow-up study. An image-derived input function was estimated from the aorta using a series of 6-mm-diameter circular regions of interest manually positioned in all but the end slices. Kinetic analysis was restricted to the first 10 min to minimize contamination of the input function at later times due to spill-in from surrounding organs. The uptake rate, k_1 , and the washout rate, k_2 , were computed using PMOD software (PMOD Technologies Ltd.).

Standardized uptake values in a 1-cm^3 spheric volume of interest, corrected for lean body mass (SUL_{peak}), were measured in the pancreas and liver from the 0- to 60-min summed PET images. The pancreas-to-liver SUL_{peak} ratio was also computed. The SUL_{peak} was measured using XD3 software (Mirada Medical).

RESULTS

The 5 healthy subjects ranged in age from 27 to 34 y (2 men, 3 women), and no abnormality was seen in their baseline metabolic profiles.

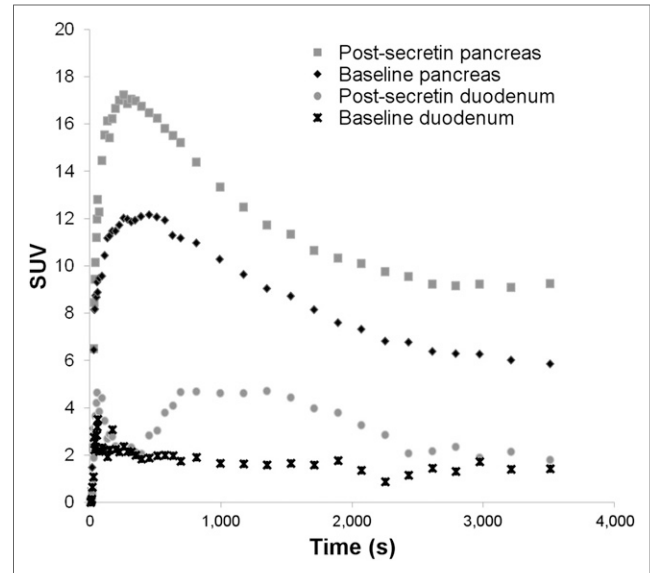

FIGURE 2. Time-activity curves: changes in SUV over time derived from dynamic ^{11}C -acetate PET studies before and after secretin stimulation in healthy volunteer.

On visual assessment, intense radiotracer uptake was noted in the pancreas in all 5 subjects both at baseline and after secretin stimulation. The summed PET images obtained after secretin stress had an additional shared feature: diffuse duodenal uptake became noticeable in each case after the secretin stress (Fig. 1). Time-activity curves for the pancreas and duodenum are shown in Figure 2.

Pancreas k_1 and k_2 values at baseline and after secretin stimulation are shown with scatterplots (Table 1; Fig. 3). Compared with the kinetics of the baseline dynamic PET image, k_1 and k_2 were significantly increased after secretin stimulation in the 5 subjects.

The SUL_{peak} s were measured from the pancreas using the summed PET images, and the pancreas-to-liver SUL_{peak} ratios were computed (Table 2). In all cases, the pancreas-to-liver ratios decreased after secretin stimulation ($P = 0.037$).

DISCUSSION

To our knowledge, this was the first PET study to apply secretin stress to the imaging and quantification of pancreatic exocrine function. The addition of secretin stress is a noninvasive physiologic way to induce the pancreatic ductal cells to produce

TABLE 1
 k_1 and k_2 Values from Dynamic ^{11}C -Acetate PET Studies

Subject no.	k_1			k_2		
	Baseline	After secretin	Paired t test P	Baseline	After secretin	Paired t test P
1	0.85	0.87*	0.046	0.13	0.17*	0.023
2	0.97	1.13		0.12	0.14	
3	0.96	2.02		0.10	0.24	
4	1.00	1.34		0.12	0.24	
5	0.85	1.86		0.13	0.22	

*In subject 1, slightly less than intended dose of secretin was administered.

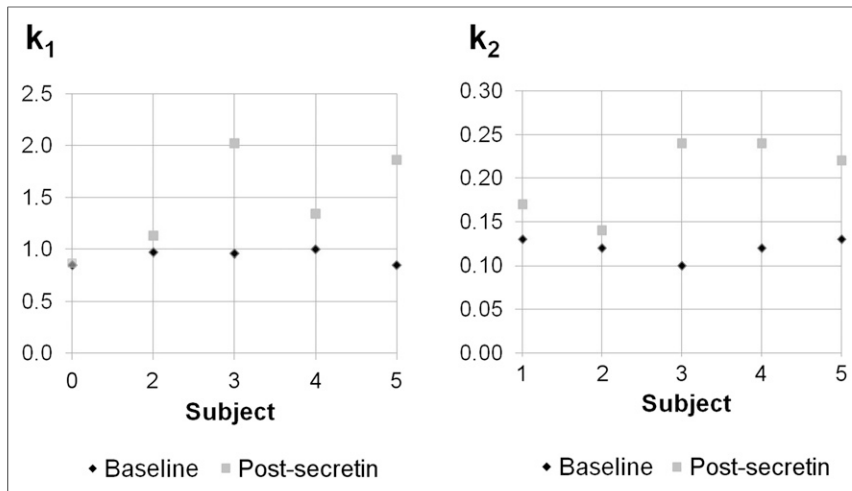

FIGURE 3. Scatterplots: k_1 and k_2 values from dynamic ^{11}C -acetate PET studies.

bicarbonate. The idea of using ^{11}C -acetate to diagnose pancreatic diseases was introduced over 15 y ago (10). ^{11}C -methionine, as a marker of amino acid metabolism in the pancreas, has also been helpful for assessing pancreatic function before and after pancreatectomy (11,12). Another previous study suggested the application of MR cholangiopancreatography using secretin to assess visual changes in the caliber of the pancreatic duct and the amount of pancreatic fluid excreted to the duodenum (13).

Several features were observed after secretin stress in this study: increased k_1 and k_2 in the pancreas and more prominent duodenal uptake. These findings may be explained by increased perfusion after secretin administration and by the metabolic pathway of ^{11}C -acetate after entry into the pancreas. After β oxidation, the product $^{11}\text{CO}_2$ can enter the bicarbonate pool as H^{11}CO_3 and be excreted to the duodenum. When secretin binds to the secretin receptor on pancreatic ductal cells, activated ion channels and exchangers will increase the bicarbonate, water, and electrolyte content of the pancreatic secretion (14,15). Since more bicarbonate is expected to promptly exit the pancreas and enter the duodenum after secretin stimulation, it could be expected that the washout rate of ^{11}C -acetate would increase and the duodenum be better visualized. k_1 is often reflective of blood flow, and an increase in blood flow to the pancreas after secretin stimulation might be expected to help meet the metabolic demands of the pancreas. Dynamic MR imaging without and with secretin stimulation was studied in healthy volunteers in a previous study, and the significant increase in pancreas perfusion observed in that study is consistent with our results (16). The greater activity in the duodenum could poten-

tially be related to washout from the first administration, but on the basis of the half-life of ^{11}C and the 2-h delay between the 2 scans, any residual activity would be expected to be negligible.

The k_1 and k_2 values were consistent in a tight range at baseline in the 5 subjects. The pancreas-to-liver SUL_{peak} ratios observed in this study at baseline were also within the reference range (from 2.1 to 4.5) reported in a 1997 study (10) and suggest that subjects with normal pancreas exocrine function have a stable and narrow range of pancreas-to-liver SUL_{peak} ratios. Note, however, that the distribution of ^{11}C -acetate in the pancreas, liver, and other organs changes rapidly as a function of time. Furthermore, secretin seems to influence the time-activity curves, not only of the pancreas but of other organs including

the liver and blood. Tracer kinetic modeling appears to be helpful in understanding these complex dynamic changes.

^{11}C is limited by the short half-life. However, it is feasible, given the widespread distribution of medical cyclotrons, to have ^{11}C tracers used clinically—as evidenced by the global use of ^{11}C -methionine and ^{11}C -choline, which recently received Food and Drug Administration approval in the United States. And although ^{18}F -fluoroacetate has been described (17), further studies are needed to assess whether it is equivalent to ^{11}C acetate in behavior.

In addition to being noninvasive, ^{11}C -acetate PET has the additional advantage of causing only low radiation exposure. The use of 500 MBq of ^{11}C -acetate produces an effective dose of approximately 2.45 mSv (18). A limitation of our study was our small sample size. A future study using ^{11}C -acetate and secretin stress is planned for patients with pancreatic diseases.

CONCLUSION

Dynamic ^{11}C -acetate PET studies before and after secretin stimulation are a promising and innovative, noninvasive approach for assessing basal and stimulated pancreatic exocrine function. Future studies should include both additional control subjects and additional patients with pancreatic diseases.

DISCLOSURE

The costs of publication of this article were defrayed in part by the payment of page charges. Therefore, and solely to indicate this fact, this article is hereby marked “advertisement” in accordance with 18 USC section 1734. No potential conflict of interest relevant to this article was reported.

ACKNOWLEDGMENT

We thank Judy Buchanan for scientific editing of the manuscript.

REFERENCES

1. Longo DL, Harrison TR. *Harrison's Principles of Internal Medicine*. 18th ed. New York, NY: McGraw-Hill; 2012:2634–2648.
2. Cecil RL, Goldman L, Schafer AI. *Goldman's Cecil Medicine*. 24th ed. Philadelphia, PA: Elsevier/Saunders; 2012:937–944.

TABLE 2
Pancreas-to-Liver SUL_{peak} Ratios from Summed ^{11}C -Acetate PET Studies

Subject no.	Baseline	After secretin	Decrease from baseline
1	2.7	0.9	67%
2	3.1	2.9	6%
3	2.2	1.9	14%
4	3.7	2.5	32%
5	2.4	1.3	46%

3. Layer P, Yamamoto H, Kalthoff L, Clain JE, Bakken LJ, DiMagno EP. The different courses of early- and late-onset idiopathic and alcoholic chronic pancreatitis. *Gastroenterology*. 1994;107:1481–1487.
4. Forsmark CE. Management of chronic pancreatitis. *Gastroenterology*. 2013;144:1282–1291.
5. Conwell DL, Zuccaro G Jr, Vargo JJ, et al. An endoscopic pancreatic function test with synthetic porcine secretin for the evaluation of chronic abdominal pain and suspected chronic pancreatitis. *Gastrointest Endosc*. 2003;57:37–40.
6. Barrett KE, Boitano S, Barman SM, Brooks HL. *Ganong's Review of Medical Physiology*. 24th ed. New York, NY: McGraw-Hill Medical; 2010:chapter 25.
7. Stevens T, Conwell DL, Zuccaro G, et al. Electrolyte composition of endoscopically collected duodenal drainage fluid after synthetic porcine secretin stimulation in healthy subjects. *Gastrointest Endosc*. 2004;60:351–355.
8. Grassi I, Nanni C, Allegri V, et al. The clinical use of PET with ¹¹C-acetate. *Am J Nucl Med Mol Imaging*. 2012;2:33–47.
9. Rasmussen I, Sorensen J, Langstrom B, Haglund U. Is positron emission tomography using ¹⁸F-fluorodeoxyglucose and ¹¹C-acetate valuable in diagnosing indeterminate pancreatic masses? *Scand J Surg*. 2004;93:191–197.
10. Shreve PD, Gross MD. Imaging of the pancreas and related diseases with PET carbon-11-acetate. *J Nucl Med*. 1997;38:1305–1310.
11. Otsuki K, Yoshikawa K, Kenmochi T, et al. Evaluation of segmental pancreatic function using ¹¹C-methionine positron emission tomography for safe living donor operation of pancreas transplantation. *Transplant Proc*. 2011;43:3273–3276.
12. Otsuki K, Kenmochi T, Saigo K, et al. Evaluation of segmental pancreatic function using ¹¹C-methionine positron emission tomography for safe operation of living donor pancreas transplantation. *Transplant Proc*. 2008;40:2562–2564.
13. Lee NJ, Kim KW, Kim TK, et al. Secretin-stimulated MRCP. *Abdom Imaging*. 2006;31:575–581.
14. Afroze S, Meng F, Jensen K, et al. The physiological roles of secretin and its receptor. *Ann Transl Med*. 2013;29:1–14.
15. Ishiguro H, Yamamoto A, Nakakuki M, et al. Physiology and pathophysiology of bicarbonate secretion by pancreatic duct epithelium. *Nagoya J Med Sci*. 2012;74:1–18.
16. Bali MA, Metens T, Denolin V, De Maertelaer V, Deviere J, Matos C. Pancreatic perfusion: noninvasive quantitative assessment with dynamic contrast-enhanced MR imaging without and with secretin stimulation in healthy volunteers—initial results. *Radiology*. 2008;247:115–121.
17. Matthies A, Ezziddin S, Ulrich EM, et al. Imaging of prostate cancer metastases with ¹⁸F-fluoroacetate using PET/CT. *Eur J Nucl Med Mol Imaging*. 2004;31:797.
18. Seltzer MA, Jahan SA, Sparks R, et al. Radiation dose estimates in humans for ¹¹C-acetate whole-body PET. *J Nucl Med*. 2004;45:1233–1236.