

Combined Striatal Binding and Cerebral Influx Analysis of Dynamic ^{11}C -Raclopride PET Improves Early Differentiation Between Multiple-System Atrophy and Parkinson Disease

Koen Van Laere¹, Kristien Clerinx², Eduard D'Hondt¹, Tjibbe de Groot¹, and Wim Vandenberghe²

¹Division of Nuclear Medicine, Leuven University Hospital and Katholieke Universiteit Leuven, Leuven, Belgium; and ²Department of Neurology, Leuven University Hospital and Katholieke Universiteit Leuven, Leuven, Belgium

Striatal dopamine D₂ receptor (D2R) PET has been proposed to differentiate between Parkinson disease (PD) and multiple-system atrophy with predominant parkinsonism (MSA-P). However, considerable overlap in striatal D₂ binding may exist between PD and MSA-P. It has been shown that imaging of neuronal activity, as determined by metabolism or perfusion, can also help distinguish PD from MSA-P. We investigated whether the differential diagnostic value of ^{11}C -raclopride PET could be improved by dynamic scan analysis combining D2R binding and regional tracer influx. **Methods:** ^{11}C -raclopride PET was performed in 9 MSA-P patients (mean age \pm SD, 56.2 \pm 10.2 y; disease duration, 2.9 \pm 0.8 y; median Hoehn-Yahr score, 3), 10 PD patients (mean age \pm SD, 65.7 \pm 8.1 y; disease duration, 3.3 \pm 1.5 y; median Hoehn-Yahr score, 1.5), and 10 healthy controls (mean age \pm SD, 61.6 \pm 6.5 y). Diagnosis was obtained after prolonged follow-up (MSA-P, 5.5 \pm 2.0 y; PD, 6.0 \pm 2.3 y) using validated clinical criteria. Spatially normalized parametric images of binding potential (BP) and local influx ratio ($R_1 = K_1/K'_1$) of ^{11}C -raclopride were obtained using voxelwise reference tissue model with occipital cortex as reference region. Stepwise forward discriminant analysis with cross-validation, with and without the inclusion of regional R_1 values, was performed using a predefined volume-of-interest template. **Results:** Using conventional BP values, we correctly classified 65.5% (all values given with cross-validation) of 29 cases only. The combination of BP and R_1 information increased discrimination accuracy to 79.3%. When healthy controls were not included and patients only were considered, BP information alone discriminated PD and MSA-P in 84.2% of cases, but the combination with R_1 data increased accuracy to 100%. **Conclusion:** Discriminant analysis using combined striatal D2R BP and cerebral influx ratio information of a single dynamic ^{11}C -raclopride PET scan distinguishes MSA-P and PD patients with high accuracy and is superior to conventional methods of striatal D2R binding analysis.

Key Words: ^{11}C -raclopride; Parkinson disease; multiple-system atrophy; tracer influx; binding potential; discriminant analysis

J Nucl Med 2010; 51:588–595

DOI: 10.2967/jnumed.109.070144

Multiple-system atrophy (MSA) is a neurodegenerative disease characterized clinically by various combinations of parkinsonian, cerebellar, autonomic, and pyramidal features (*1*). MSA is more rapidly progressive than Parkinson disease (PD) and shows a more widespread pattern of neurodegeneration. Two main motor presentations of MSA can be distinguished clinically. Parkinsonian features predominate in approximately 80% of cases (MSA-P subtype), whereas the remaining patients have cerebellar ataxia as their major motor feature (*1*).

Clinical differentiation between PD and MSA-P is often difficult, especially in early disease stages. Early differentiation is nevertheless important, mainly for 2 reasons. First, the accurate early diagnosis of MSA permits earlier counseling about prognosis, thus allowing patient and caregivers to take more timely measures to prepare for the expected deterioration. Second, reliable early discrimination between MSA-P and PD is crucial for clinical trials that recruit patients in early disease stages, such as trials with neuroprotective agents.

During life, the diagnosis of MSA is still largely based on clinical grounds. Clinical diagnostic criteria for MSA have been developed and validated pathologically (*2,3*). These consensus criteria show excellent positive predictive values (PPVs), but have rather poor sensitivity and are generally of little help in the early detection of MSA-P (*1*). Several technical investigations have been proposed to aid in the differential diagnosis of MSA-P and PD, including autonomic function testing; imaging of cardiac sympathetic

Received Sep. 2, 2009; revision accepted Jan. 11, 2010.

For correspondence or reprints contact: Koen Van Laere, Division of Nuclear Medicine, Leuven University Hospital, Gasthuisberg, Herestraat 49, 3000 Leuven, Belgium.

E-mail: koen.vanlaere@uzleuven.be

COPYRIGHT © 2010 by the Society of Nuclear Medicine, Inc.

innervation; sphincter electromyography; conventional, volumetric and diffusion-weighted MRI; and transcranial ultrasound (1,4,5). In addition, ^{18}F -FDG PET or perfusion SPECT has been used as an adjunct in this differential diagnosis (6–11). Finally, previous work has also suggested that discrimination between PD and MSA-P can be improved by dopamine D₂ receptor (D2R) imaging, using the PET D2R ligands ^{11}C -raclopride (6–9) or ^{18}F -desmethoxyfallypride (10) or the SPECT D2R ligands ^{123}I -IBZM (11–14), ^{123}I -epidepride (15), or ^{123}I -benzofuran (16). The rationale behind these studies is that D2R-expressing striatal neurons tend to degenerate in MSA-P but not in PD. Indeed, D2R binding in the striatum (especially the posterior putamen) of MSA-P patients, compared with healthy controls, was reported to be reduced (6,7,9,12,14,16). In PD patients, compared with healthy controls, striatal DR2 binding was found to be normal, increased, or decreased (6,7,9,12). Importantly, most (6,9,11–13), but not all (7), studies found substantial overlap in striatal D2R binding measures between MSA-P and PD, which may limit the diagnostic value of D2R imaging in individual cases (5).

In our present study, we sought to determine whether the differential diagnostic value of ^{11}C -raclopride PET in the early stages of MSA-P and PD can be increased by including not only data on striatal ^{11}C -raclopride binding potential (BP) but also information on regional ^{11}C -raclopride tracer delivery as an approximate relative indicator of regional blood flow.

MATERIALS AND METHODS

Subjects

We started from a database of 80 subjects who had undergone ^{11}C -raclopride PET for differential diagnosis of parkinsonism at the University Hospital Leuven from 2001 to 2005. In each of these cases, ^{11}C -raclopride PET had been performed at the request of the treating neurologist to assist in a clinically difficult differential diagnosis between PD and MSA-P or progressive supranuclear palsy. In this database, we identified all patients who eventually fulfilled established clinical diagnostic criteria for MSA-P ($n = 8$) or PD ($n = 5$) after extended clinical follow-up. For the diagnosis of MSA-P, the consensus criteria—which have a PPV of 91% for the pathologic diagnosis of MSA for probable MSA-P—were used (2,3). The diagnosis of PD was made using the Gelb criteria for possible or probable PD (17), which have a PPV of 92% and 93%, respectively, for the pathologic diagnosis of PD (18). Clinical diagnosis based on these criteria was assigned retrospectively by an investigator who was unaware of the ^{11}C -raclopride PET results and was used as the diagnostic gold standard in this study. Patients who took dopamine agonists (bromocriptine, cabergoline, pergolide, pramipexole, or ropinirole) or neuroleptics were excluded.

In addition to this retrospective part, 1 and 5 patients fulfilling clinical criteria for probable MSA-P (3) and probable PD (17), respectively, and 10 age-matched healthy controls were recruited for ^{11}C -raclopride PET. This additional prospective recruitment was approved by the local ethics committee, and written informed consent was obtained.

To calculate levodopa-equivalent daily dose, we assumed that 100 mg of standard levodopa was equivalent to 133 mg of

controlled-release levodopa or 75 mg of levodopa plus entacapone.

Radiotracer Preparation

^{11}C -Raclopride was produced by alkylation of norraclopride with ^{11}C -CH₃OTf (methyl triflate). The ^{11}C -methyl triflate was prepared from ^{11}C -CH₄, which was obtained through an IBA Cyclone 18/9 irradiation of a mixture of N₂/H₂ (94.5/5.5 v/v) with 18-MeV protons. The radiochemical purity was always greater than 95%, and the maximal amount of raclopride in a recipient was 20 μg (specific activity > 740 GBq/mmol).

Imaging

All subjects received 222 MBq (6 mCi, ±5%) of ^{11}C -raclopride in a slow intravenous bolus. Patients were asked to omit their morning levodopa dose on the day of the scan. All scans were performed on an HR+ PET camera (Siemens). Images were acquired dynamically immediately after injection, over 60 min (6 × 30 s, 2 × 60 s, and 11 × 300 s). Reconstruction was done using 3-dimensional filtered backprojection with measured attenuation, scatter, and randoms correction. Isotropic 2-dimensional gaussian postreconstruction filtering was used (full width at half maximum, 0.48 cm).

Data Analysis

Reference tissue modeling was used for the calculation of voxelwise parametric images (MRTM2 model, PMOD, version 2.7; PMOD Technologies). Parametric images of BP and local influx values relative to the whole brain (R₁), defined as the ratio of regional tracer influx K_1 to the influx of the reference region K_1' ($R_1 = K_1/K_1'$), were calculated. The occipital region was used as reference region because in MSA cerebellar degeneration could hamper the use of the cerebellum as reference region (19,20). Parametric maps were spatially normalized using statistical parametric mapping (SPM2; The MathWorks), based on the R₁ images, and the same transformation was given to the aligned BP images.

To evaluate voxel-based differences between the studied groups, in addition SPM2 was performed on BP and influx images, using a 3-group categoric comparison design. Data were smoothed with an isotropic 12-mm gaussian kernel. For BP maps, no proportional scaling was used, and a relative (gray matter) analysis threshold of 80% was applied. For regional R₁ influx analysis, proportional scaling was used. Standardly, we explored data using a voxel-intensity P value (P_{height}) less than 0.001 (uncorrected) and an extent threshold greater than 50 voxels (0.4 cm³), unless otherwise specified.

For individual results, a predefined volume-of-interest (VOI) approach was used, with a previously published template (21) based on Brodmann areas and division of the putamen in anterior and posterior parts divided by the commissural line. Because of the known distortion and incomplete accuracy of spatial normalization in deep areas of gray matter (21), the striatal and thalamic VOIs were individually adjusted by a restricted manual procedure (allowing only shifts, taking into account both BP and R₁ images). Conventional statistical discriminant analysis was performed on these VOI values and ratios, using BP in combination with R₁ values (SPSS, version 11). A stepwise forward model was used, based on the significant VOIs (determined by 1-way ANOVA with post hoc Tukey test) and using the F-ratio method. Cross-validation was performed using the leave-one-out technique, meaning that each case was classified by the functions derived from all cases other than that case, to obtain realistic classification

accuracy values for new clinical cases. Differences were considered significant at the P equals 0.05 level.

RESULTS

Clinical Characteristics of Study Subjects

[Table 1] ^{11}C -raclopride PET was performed in 9 patients with MSA-P, 10 patients with PD, and 10 healthy controls. Table 1 shows demographic and clinical subject characteristics. Age at the time of PET was not significantly different among the 3 groups. There was no significant difference in disease duration at the time of PET, total duration of clinical follow-up, or levodopa-equivalent daily dose between the MSA-P and the PD groups. The proportion of males was significantly higher in the PD group than in the MSA-P group. Parkinsonism (as expressed by Hoehn-Yahr stage) at the time of PET was clinically more severe in the MSA-P than in the PD group, consistent with the more rapid progression of MSA.

Group Differences in ^{11}C -Raclopride BP and Influx

[Fig. 1] Transverse slices of ^{11}C -raclopride BP and transverse, sagittal, and coronal slices of ^{11}C -raclopride R_1 from individual representative subjects are shown in Figure 1.

[Fig. 2] We performed SPM analysis of the group differences in ^{11}C -raclopride BP among controls, MSA, and PD. As shown in Figure 2A, the PD group had slightly lower ^{11}C -raclopride BP in the caudate and slightly higher binding in the posterior putamen than did the controls. By contrast, MSA patients, compared with controls, showed decreased binding in the caudate and especially the putamen. Compared with PD, the MSA group showed a bilateral decrease in the putamen, most prominently in the posterior part.

Figure 2B shows the results of SPM analysis of the group differences in ^{11}C -raclopride R_1 among the 3 groups. Compared with controls, PD patients had relative increases in ^{11}C -raclopride R_1 in the medial temporal and left insular cortex, temporofrontal areas, striatum, and thalamus. The MSA group, compared with controls, showed decreased cerebellar influx; in addition, the MSA group, compared with

the PD group, showed decreased striatal, ventral mesencephalic, pontine and cerebellar influx.

Discriminant Analysis

BP Indices Alone. Figure 3 shows the individual data **[Fig. 3]** plots for ^{11}C -raclopride BP in the caudate, putamen, and anterior and posterior putamen and ^{11}C -raclopride anterior-to-posterior putamen and caudate-to-putamen BP ratios. The 3 subject groups showed substantial overlap for all ^{11}C -raclopride BP indices. ANOVA with post hoc Tukey's test showed significant differences between PD and MSA only for the ratio indices: the anterior-to-posterior putamen BP ratio was 1.13 ± 0.11 in PD versus 1.44 ± 0.25 in MSA ($P = 0.001$), and the caudate-to-putamen BP ratio was 0.70 ± 0.07 in PD versus 0.98 ± 0.22 in MSA ($P = 0.0008$).

We next performed discriminant analysis using the anterior-to-posterior putamen and caudate-to-putamen BP ratio data only. With and without cross-validation, 65.5% (19/29) of the grouped cases were correctly classified (Supplemental Table 1; supplemental materials are available online only at <http://jnm.snmjournals.org>). In particular, 4 of 9 MSA-P cases were misclassified (2 as normal and 2 as PD).

When we considered the clinically more realistic situation in which only patients with parkinsonism (MSA or PD) were included but not healthy controls, discriminant analysis resulted in 84.2% (16/19) correct classification with and without cross-validation (Supplemental Table 2).

R_1 Indices Alone. Next, discriminant analysis was performed using ^{11}C -raclopride R_1 information alone. For input, we considered only those regions with significant 1-way ANOVA differences in R_1 : bilateral cerebellum, bilateral pons, thalamus, left insula, bilateral parahippocampal gyrus, and posterior putamen and anterior-to-posterior putamen R_1 ratio. These discriminant R_1 indices showed substantial overlap between the 3 subject groups, as illustrated for some of these indices in Figure 4. Discriminant analysis based on **[Fig. 4]** R_1 imaging alone enabled discrimination of 62.1% (18/29) of cases (with cross-validation).

TABLE 1. Demographic and Clinical Subject Characteristics

Characteristic	Controls	PD	MSA	P
n	10	10	9	
Sex (M/F)	5/5	8/2	2/7	0.04
Age (y)	61.6 ± 6.5	65.7 ± 8.1	56.2 ± 10.2	NS
Disease duration (mo)	NA	40.0 ± 17.6	35.4 ± 16.6	NS
L-DOPA equivalent dose (mg)	NA	277 ± 203	139 ± 226	NS
Disease severity (H&Y)	NA	1.5 (1.5–2)	3 (2–4)	0.002
Follow-up duration (mo)	NA	72.3 ± 27.3	66.2 ± 24.6	NS

Values of age, disease severity, and L-DOPA equivalent daily dose refer to time of PET. Disease duration refers to period between symptom onset and PET, and follow-up duration refers to period between symptom onset and last clinical follow-up visit. Data are expressed as mean \pm SD, except for disease severity (expressed as median, with interquartile range in parentheses). Significance of differences was tested with Student t test for disease duration, L-DOPA equivalent daily dose, and follow-up duration; with 1-way ANOVA for age; with χ^2 test for sex; and with Mann-Whitney rank sum test for disease severity. NA = not applicable; NS = not significant; H&Y = Hoehn-Yahr stage.

RGB

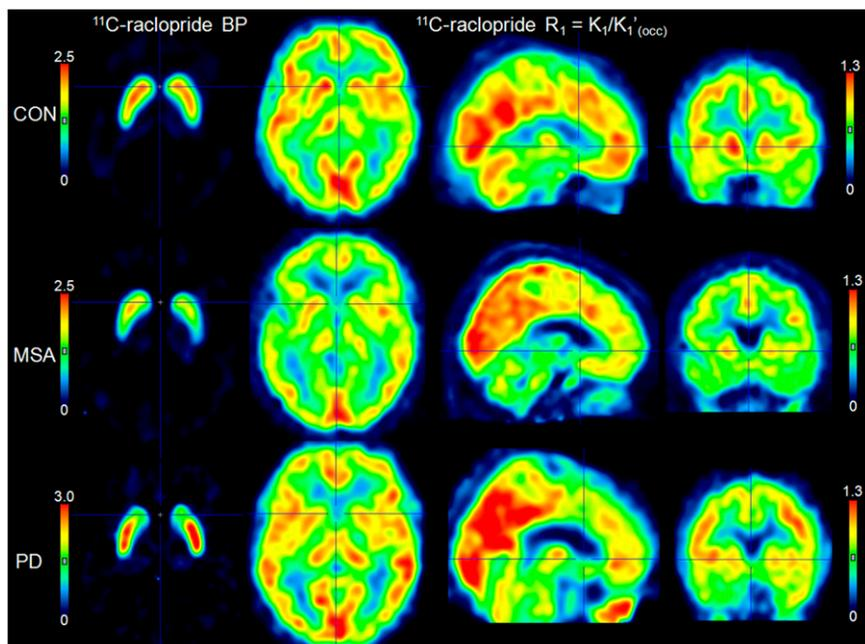

FIGURE 1. Representative transverse slices of ^{11}C -raclopride BP and orthogonal slices of ^{11}C -raclopride R_1 (parametric maps) in healthy volunteer, MSA patient, and PD patient. Images are in radiologic orientation. CON = control; OCC = occipital.

Combination of BP and R_1 Indices. Finally, we performed discriminant analysis based on combined ^{11}C -raclopride BP and R_1 information, using the same BP and R_1 indices as in the separate discriminant analyses. This led to the correct classification of 79.3% of cross-validation cases (93.1% without cross-validation) (Table 2). When only MSA and PD patients were included, imaging correctly classified [Table 2] 100% (19/19) of cross-validated PD and MSA-P cases (Table 3). Supplemental Figure 1 shows the canonical discriminant cluster plot for the 3-group classification.

DISCUSSION

In the present study, we analyzed the value of ^{11}C -raclopride PET in the differential diagnosis of MSA-P and PD. Three studies have previously investigated the ability of ^{11}C -raclopride PET to discriminate between MSA-P and PD (5,7,9). However, a major difference between the present study and the 3 previous reports is that we included both BP and regional influx of ^{11}C -raclopride in the analysis, whereas the previous studies analyzed ^{11}C -raclopride BP only. We show that combined analysis of striatal BP and regional influx of ^{11}C -raclopride considerably increases the ability of ^{11}C -raclopride PET to discriminate between PD and MSA-P.

When we limited our analysis to striatal ^{11}C -raclopride BP, we found that anteroposterior BP gradients were the most discriminating parameters: the caudate-to-putamen and anterior-to-posterior putamen BP ratios were significantly higher in MSA-P than in PD. This preferential loss of D2R binding in the putamen, especially the posterior putamen, in MSA-P is consistent with previous studies (5,9,16). However, even these anteroposterior BP gradients showed substantial overlap between the PD and MSA-P groups. Similar overlap between MSA and PD has been

noted in several previous D2R imaging studies (6,9,11–13,15), and this limits the differential diagnostic usefulness of ^{11}C -raclopride BP analysis in individual patients. On the other hand, analysis of regional ^{11}C -raclopride influx revealed significant differences between the PD and MSA groups in several brain areas. For example, R_1 values in the bilateral pons, bilateral cerebellum, and posterior putamen were significantly lower in the MSA-P group than in the PD group, consistent with previous perfusion and metabolic imaging studies (7,9,22–24). However, we again observed extensive overlap between the MSA-P and the PD populations, even for the regions with the most significant R_1 differences. Importantly, combined analysis of striatal BP and regional R_1 indices of ^{11}C -raclopride resulted in improved separation of MSA-P and PD patients and correctly classified all patients. This combined analysis did not require any additional costs or create extra burden for the patient, because both types of information were extracted from a single ^{11}C -raclopride PET scan.

Although similar to the increases in ^{18}F -FDG studies, the relative increases in ^{11}C -raclopride influx observed in PD versus controls and MSA patients, especially in the striatum, do not necessarily represent a surrogate marker of altered neuronal activity and may be influenced by the choice of normalization region, as demonstrated recently by Borghammer et al. (25,26).

Previous ^{11}C -raclopride PET studies included only patients who already had a clinically well-established diagnosis of PD or MSA-P at the time of the scan (7,9). Consequently, ^{11}C -raclopride PET in these previous studies was performed in relatively advanced disease stages, after an average disease duration of approximately 5 y or more (7,9). In the present study, patients were scanned at earlier disease stages, after an average disease duration of only approximately 3 y. In most

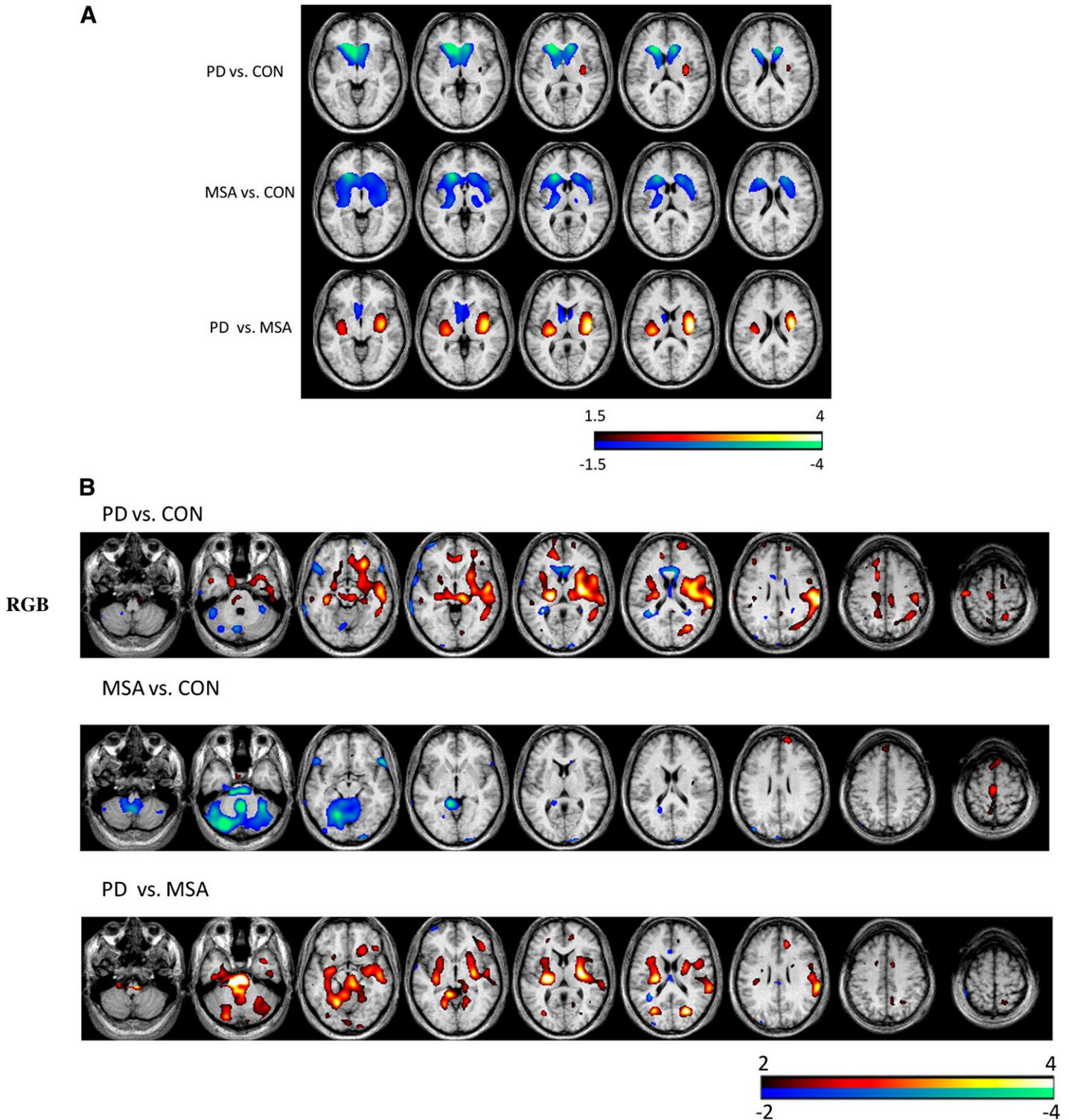

FIGURE 2. Results of SPM analysis of group difference among controls (CON), MSA, and PD for ^{11}C -raclopride BP images (A) and R_1 relative influx images (B). Images are in radiologic orientation.

of our subjects, the clinical diagnosis was still uncertain at the time of PET and became established only after prolonged subsequent follow-up. Thus, we believe our study design more closely matches the clinically relevant situation in which clinicians are in need of a technical investigation to

assist them in the differential diagnosis of patients with an unclear, relatively early-stage parkinsonian syndrome.

Our study had several methodologic limitations. First, there was no pathologic confirmation of the clinical diagnosis. Still, the clinical diagnosis was made after extended

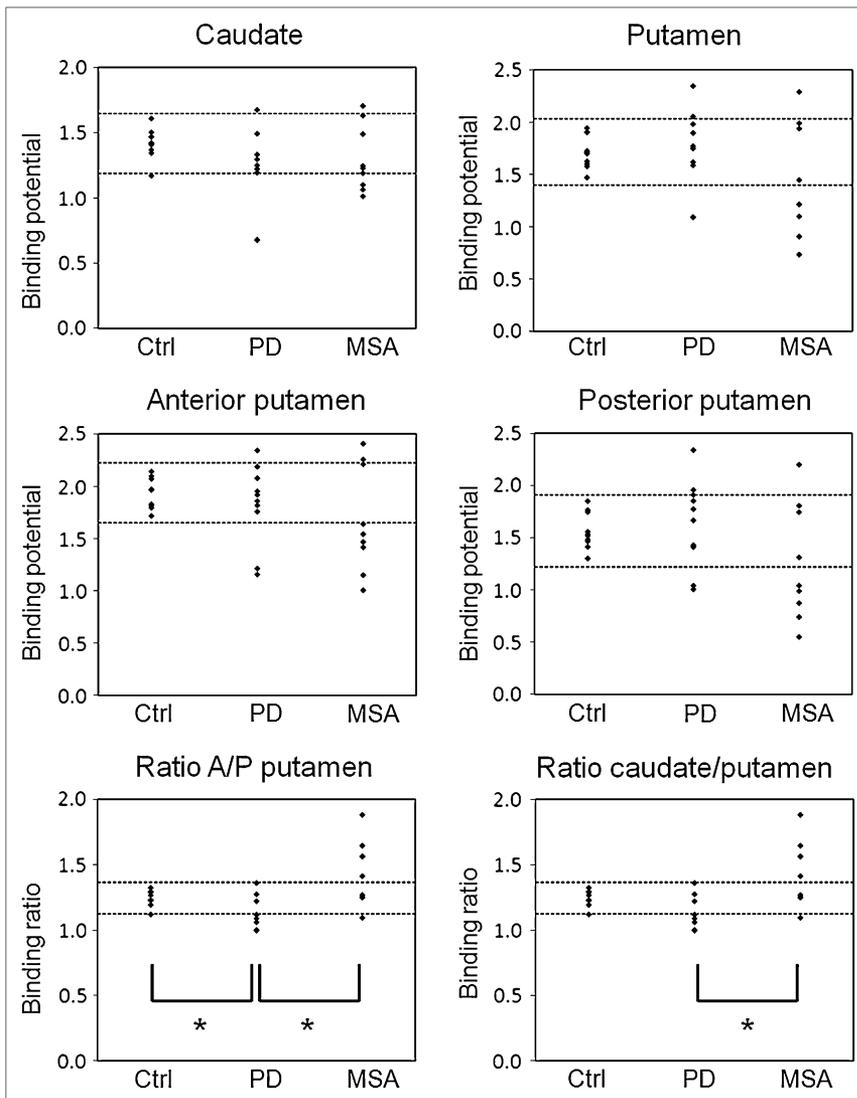

FIGURE 3. Binding indices derived from ^{11}C -raclopride BP images. Horizontal dashed lines indicate normal limits, defined as mean \pm 2 SD of control values. Asterisks indicate statistically significant differences (1-way ANOVA followed by post hoc Tukey test, $P < 0.01$). Ctrl = control.

follow-up in strict accordance with validated diagnostic criteria that were shown to have a PPV of more than 90% for the pathologic diagnosis (3,18). Second, the partly retrospective nature of the study made it impossible to have all subjects examined clinically by the same investigator. Thus, there may have been interrater differences in the way the clinical findings were reported. A third limitation of the study is related to the use of levodopa. Patients were asked to omit their morning dose of levodopa on the day of the scan. However, because of the partly retrospective design of the study, it was difficult to ascertain in retrospect whether all patients had followed this request. The administration of 250 mg of oral levodopa to PD patients has been shown to result in a slight ($\sim 10\%$) reduction of striatal ^{11}C -raclopride BP during the subsequent “on” state (27). However, it seems unlikely that possible inadvertent intake of levodopa by some of our patients would have influenced the results, as we did not find correlations between regular morning levodopa dose and ^{11}C -raclopride BP either by SPM or VOI analysis (data not shown). Another limitation was that we used relative

^{11}C -raclopride influx R_1 , rather than a conventional perfusion or metabolism marker, as an indirect measure of neuronal function. To our knowledge, there is no existing study that has directly compared these influx values with regional perfusion imaging for ^{11}C -raclopride. However, the regional pattern of significant changes in ^{11}C -raclopride R_1 closely matched that observed in other perfusion studies and implies striatum, pons, and cerebellum as the most significant discriminators between MSA and PD (22,28). Finally, the number of patients in our study was relatively small. However, we cross-validated our discriminant function using the statistical leave-one-out technique, thus increasing the probability that our predictive model would perform accurately in an independent set of patients. Such cross-validation techniques have not been used in any previous D2R imaging studies. It would be of interest to determine how many patients could already be classified correctly as PD or MSA purely based on visual inspection of ^{11}C -raclopride images. Although we did not perform a formal interobserver reading study on these data, it can be seen in Figure 3 that only about 5

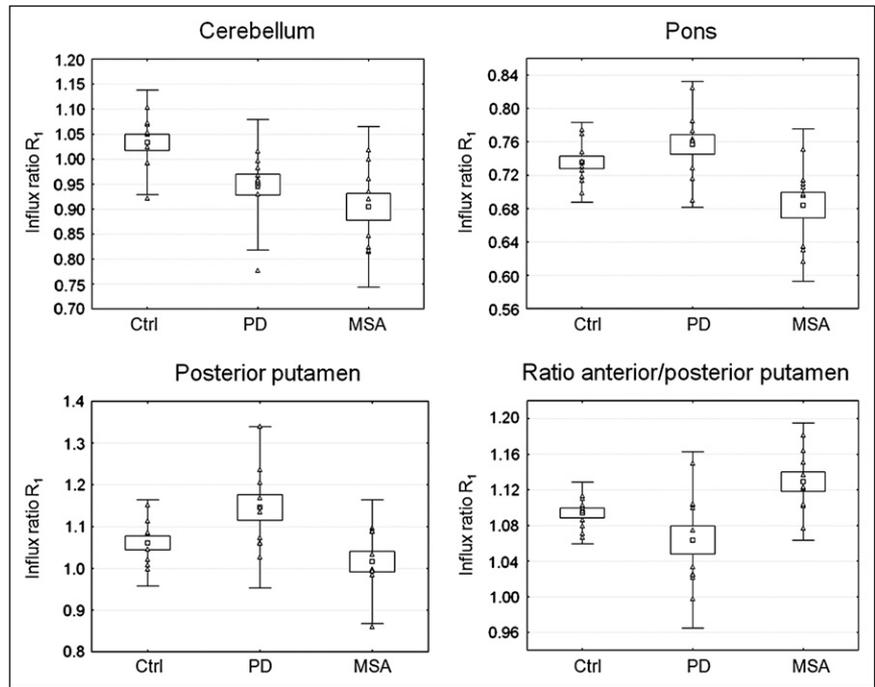

FIGURE 4. Box plots of most discriminating R_1 regions: cerebellum (A), pons (B), putamen (C), and anterior-to-posterior putamen ratio (D). Means are denoted by square marker, individual data points by triangular markers. Box shows mean \pm 1 SE and bars mean \pm 2 SDs. Ctrl = control.

of 10 MSA cases, compared with controls, had an appreciably lower BP in the (especially posterior) putamen. Figure 3 and the R_1 images in Figure 4 indicate that the PD cases showed marked overlap with controls and MSA cases in the different regions, making it unlikely that PD, MSA, and control cases could be discriminated by visual inspection alone. Thus, statistical discriminant analysis substantially improves the accuracy of diagnostic classification.

We are aware that only a limited number of nuclear medicine centers have the ability to produce ^{11}C -raclopride, and therefore overall accessibility to this technique may be limited. On the other hand, for the differential diagnosis between MSA and PD it may be worthwhile to centralize this specialized methodology to tertiary care centers to obtain maximal diagnostic accuracy. Alternatively, a combination of dual perfusion imaging (e.g., using $^{99\text{m}}\text{Tc}$ -ethyl cysteinate dimer or hexamethylpropyleneamine oxime SPECT) and dopamine receptor imaging (e.g., by ^{123}I -IBZM or ^{123}I -epidepride SPECT) may be able to provide

similar information with more widespread clinical penetration.

Despite these limitations, our results suggest that combined analysis of striatal BP and regional influx of ^{11}C -raclopride is superior to traditional methods of striatal ^{11}C -raclopride binding analysis for early discrimination between PD and MSA-P. Recently, revised criteria have been proposed for the diagnosis of MSA (29). One of the differences from the original consensus criteria for MSA (2) is that the revised criteria include neuroimaging features for the diagnostic category of possible MSA (5,29). Our study suggests that the classification accuracy of our method for early-stage MSA-P and PD is similar to that reported for diffusion-weighted MRI of the striatum (12) and higher than that of transcranial ultrasound of the substantia nigra (4,30) or imaging of cardiac sympathetic innervation (5). Future research should be conducted to prospectively confirm the predictive accuracy of our ^{11}C -raclopride PET analysis method in a new cohort of patients with early-stage, clinically uncertain parkinsonian syndromes.

TABLE 2. Predicted Group Membership Table for Discriminant Analysis Based on BP and R_1 (All Groups)

Type of analysis	Group	Predicted group membership			Total
		Control	MSA	PD	
Original	Control	9	1	0	10
	MSA	0	9	0	9
	PD	1	0	9	10
Cross-validated	Control	7	2	1	10
	MSA	1	8	0	9
	PD	0	2	8	10

TABLE 3. Predicted Group Membership Table for Discriminant Analysis Based on BP and R_1 (only PD and MSA)

Type of analysis	Group	Predicted group membership		Total
		MSA	PD	
Original	MSA	9	0	9
	PD	0	10	10
Cross-validated	MSA	9	0	9
	PD	0	10	10

Furthermore, this study underlines that it is imperative to evaluate D2R imaging quantitatively in this differential diagnosis and that visual assessment is unsatisfactory (31).

CONCLUSION

Discriminant analysis combining striatal ¹¹C-raclopride binding with striatal gradient analysis and regional ¹¹C-raclopride influx distinguishes MSA and PD patients with high accuracy and outperforms more conventional methods of ¹¹C-raclopride PET analysis.

ACKNOWLEDGMENTS

We thank the staff of the PET radiopharmacy for their expertise. Koen Van Laere and Wim Vandenberghe are senior clinical investigators of the Fund for Scientific Research, Flanders, Belgium (FWO).

REFERENCES

1. Wenning GK, Colosimo C, Geser F, Poewe W. Multiple system atrophy. *Lancet Neurol.* 2004;3:93–103.
2. Gilman S, Low PA, Quinn N, et al. Consensus statement on the diagnosis of multiple system atrophy. *J Neurol Sci.* 1999;163:94–98.
3. Osaki Y, Wenning GK, Daniel SE, et al. Do published criteria improve clinical diagnostic accuracy in multiple system atrophy? *Neurology.* 2002;59:1486–1491.
4. Gaenslen A, Unmuth B, Godau J, et al. The specificity and sensitivity of transcranial ultrasound in the differential diagnosis of Parkinson's disease: a prospective blinded study. *Lancet Neurol.* 2008;7:417–424.
5. Brooks DJ, Seppi K. Proposed neuroimaging criteria for the diagnosis of multiple system atrophy. *Mov Disord.* 2009;24:949–964.
6. Brooks DJ, Ibanez V, Sawle GV, et al. Striatal D2 receptor status in patients with Parkinson's disease, striatonigral degeneration, and progressive supranuclear palsy, measured with ¹¹C-raclopride and positron emission tomography. *Ann Neurol.* 1992;31:184–192.
7. Antonini A, Leenders KL, Vontobel P, et al. Complementary PET studies of striatal neuronal function in the differential diagnosis between multiple system atrophy and Parkinson's disease. *Brain.* 1997;120:2187–2195.
8. Nakagawa M, Kuwabara Y, Taniwaki T, et al. PET evaluation of the relationship between D2 receptor binding and glucose metabolism in patients with parkinsonism. *Ann Nucl Med.* 2005;19:267–275.
9. Ghaemi M, Hilker R, Rudolf J, Sobesky J, Heiss WD. Differentiating multiple system atrophy from Parkinson's disease: contribution of striatal and midbrain MRI volumetry and multi-tracer PET imaging. *J Neurol Neurosurg Psychiatry.* 2002;73:517–523.
10. Schreckenberger M, Hagele S, Siessmeier T, et al. The dopamine D2 receptor ligand ¹⁸F-desmethoxyfallypride: an appropriate fluorinated PET tracer for the differential diagnosis of parkinsonism. *Eur J Nucl Med Mol Imaging.* 2004;31:1128–1135.
11. Plotkin M, Amthauer H, Klaffke S, et al. Combined ¹²³I-FP-CIT and ¹²³I-IBZM SPECT for the diagnosis of parkinsonian syndromes: study on 72 patients. *J Neural Transm.* 2005;112:677–692.
12. Seppi K, Schocke MF, Donnemiller E, et al. Comparison of diffusion-weighted imaging and [¹²³I]IBZM-SPECT for the differentiation of patients with the Parkinson variant of multiple system atrophy from those with Parkinson's disease. *Mov Disord.* 2004;19:1438–1445.
13. Schulz JB, Klockgether T, Petersen D, et al. Multiple system atrophy: natural history, MRI morphology, and dopamine receptor imaging with 123IBZM-SPECT. *J Neurol Neurosurg Psychiatry.* 1994;57:1047–1056.
14. van Royen E, Verhoeff NF, Speelman JD, Wolters EC, Kuiper MA, Janssen AG. Multiple system atrophy and progressive supranuclear palsy: diminished striatal D2 dopamine receptor activity demonstrated by ¹²³I-IBZM single photon emission computed tomography. *Arch Neurol.* 1993;50:513–516.
15. Pirker W, Asenbaum S, Wenger S, et al. Iodine-123-epidepride-SPECT: studies in Parkinson's disease, multiple system atrophy and Huntington's disease. *J Nucl Med.* 1997;38:1711–1717.
16. Kim YJ, Ichise M, Ballinger JR, et al. Combination of dopamine transporter and D2 receptor SPECT in the diagnostic evaluation of PD, MSA, and PSP. *Mov Disord.* 2002;17:303–312.
17. Gelb DJ, Oliver E, Gilman S. Diagnostic criteria for Parkinson disease. *Arch Neurol.* 1999;56:33–39.
18. Hughes AJ, Daniel SE, Lees AJ. Improved accuracy of clinical diagnosis of Lewy body Parkinson's disease. *Neurology.* 2001;57:1497–1499.
19. Cumming P, Rosa-Neto P, Watanabe H, et al. Effects of acute nicotine on hemodynamics and binding of [¹¹C]raclopride to dopamine D2,3 receptors in pig brain. *Neuroimage.* 2003;19:1127–1136.
20. Guardia J, Catafau AM, Batlle F, et al. Striatal dopaminergic D2 receptor density measured by [¹²³I]iodobenzamide SPECT in the prediction of treatment outcome of alcohol-dependent patients. *Am J Psychiatry.* 2000;157:127–129.
21. Van Laere K, Nuttin B, Gabriels L, et al. Metabolic imaging of anterior capsular stimulation in refractory obsessive-compulsive disorder: a key role for the subgenual anterior cingulate and ventral striatum. *J Nucl Med.* 2006;47:740–747.
22. Van Laere K, Casteels C, De CL, et al. Dual-tracer dopamine transporter and perfusion SPECT in differential diagnosis of parkinsonism using template-based discriminant analysis. *J Nucl Med.* 2006;47:384–392.
23. Eckert T, Tang C, Ma Y, et al. Abnormal metabolic networks in atypical parkinsonism. *Mov Disord.* 2008;23:727–733.
24. Eckert T, Eidelberg D. The role of functional neuroimaging in the differential diagnosis of idiopathic Parkinson's disease and multiple system atrophy. *Clin Auton Res.* 2004;14:84–91.
25. Borghammer P, Cumming P, Aanerud J, Forster S, Gjedde A. Subcortical elevation of metabolism in Parkinson's disease: a critical reappraisal in the context of global mean normalization. *Neuroimage.* 2009;47:1514–1521.
26. Borghammer P, Jonsdottir KY, Cumming P, et al. Normalization in PET group comparison studies: the importance of a valid reference region. *Neuroimage.* 2008;40:529–540.
27. Pavese N, Evans AH, Tai YF, et al. Clinical correlates of levodopa-induced dopamine release in Parkinson disease: a PET study. *Neurology.* 2006;67:1612–1617.
28. Bosman T, Van LK, Santens P. Anatomically standardised ^{99m}Tc-ECD brain perfusion SPET allows accurate differentiation between healthy volunteers, multiple system atrophy and idiopathic Parkinson's disease. *Eur J Nucl Med Mol Imaging.* 2003;30:16–24.
29. Gilman S, Wenning GK, Low PA, et al. Second consensus statement on the diagnosis of multiple system atrophy. *Neurology.* 2008;71:670–676.
30. Behnke S, Berg D, Naumann M, Becker G. Differentiation of Parkinson's disease and atypical parkinsonian syndromes by transcranial ultrasound. *J Neurol Neurosurg Psychiatry.* 2005;76:423–425.
31. Van Laere K, Varrone A, Booij J, et al. European Association of Nuclear Medicine guidelines for brain neurotransmission SPECT/PET using dopamine D2 receptor ligands, v2. *Eur J Nucl Med Mol Imaging.* 2010;37:434–442.