

High ^{18}F -FDG Uptake in Synthetic Aortic Vascular Grafts on PET/CT in Symptomatic and Asymptomatic Patients

Johan Wassélius^{1,2}, Jonas Malmstedt^{1,3}, Bo Kalin^{1,2}, Stig Larsson^{4,5}, Anders Sundin^{1,2}, Ulf Hedin^{1,3}, and Hans Jacobsson^{1,2}

¹Department of Molecular Medicine and Surgery, Karolinska University Hospital, Stockholm, Sweden; ²Department of Radiology, Karolinska University Hospital, Stockholm, Sweden; ³Department of Vascular Surgery, Karolinska University Hospital, Stockholm, Sweden; ⁴Department of Oncology and Pathology, Karolinska University Hospital, Stockholm, Sweden; and ⁵Department of Hospital Physics, Karolinska University Hospital, Stockholm, Sweden

Graft infection is a serious complication to vascular surgery. The aim of this study was to assess ^{18}F -FDG uptake in vascular grafts in patients with or without symptoms of graft infection. **Methods:** In all 2,045 patients examined by PET/CT at our clinic, 16 patients with synthetic aortic grafts were identified and reevaluated for ^{18}F -FDG accumulation. Clinical and biochemical data were obtained from patient records. **Results:** High ^{18}F -FDG uptake was found in 10 of 12 grafts in the patients who underwent open surgery and in 1 of 4 grafts in patients who underwent endovascular aneurysm repair. On the basis of biochemical and clinical data, it was concluded that 1 of the 16 patients had a graft infection at the time of investigation. **Conclusion:** ^{18}F -FDG uptake in vascular grafts was found in the vast majority of patients without graft infection. The risk of a false-positive diagnosis of graft infection by ^{18}F -FDG PET/CT is evident.

Key Words: graft infection; imaging; nuclear medicine; ^{18}F -FDG PET/CT; vascular surgery

J Nucl Med 2008; 49:1601–1605

DOI: 10.2967/jnumed.108.053462

Postoperative infection in synthetic vascular grafts is a serious complication to vascular surgery, with an incidence of 1%–3% (1). Leukocyte scintigraphy is a diagnostic cornerstone, with a sensitivity and specificity of more than 90% (2,3).

^{18}F -FDG PET/CT has developed into a widely used diagnostic modality primarily for malignant diseases. ^{18}F -FDG uptake also accumulates in infectious lesions (4,5) and in inflammatory lesions such as large-vessel arteritis (6). Consequently, PET/CT theoretically has a potential to

visualize vascular graft infections, as illustrated in several case reports (7–10) and in 2 systematic evaluations (11,12).

However, synthetic grafts provoke a chronic low-grade inflammation (13–15). This chronic inflammation constitutes a potential site for ^{18}F -FDG uptake and, therefore, a risk for false-positive results.

This study was performed to assess ^{18}F -FDG activity in synthetic abdominal aortic grafts during ^{18}F -FDG PET/CT scans in patients with or without graft infection. We report the results on ^{18}F -FDG accumulation in all 16 identified patients with synthetic abdominal aortic grafts out of our total of 2,045 patients.

MATERIALS AND METHODS

Patients

All 2,045 patients examined by ^{18}F -FDG PET/CT at the Karolinska University Hospital, from the installation of the integrated PET/CT in May 2006 until February 2008, were matched with the national Swedish registry for vascular surgery for abdominal aortic repair procedures, which resulted in 20 matches. Four patients had been examined before surgery and were therefore excluded. The examinations of the remaining 16 patients were reevaluated, and clinical and biochemical data were obtained from patient records.

Integrated PET/CT Examination

Examinations were performed using a PET scanner (Biograph 64 TruePoint; Siemens Medical Solutions) with an axial field of view of 21.5 cm. After 1 h of rest, 4 MBq of ^{18}F -FDG per kilogram of body weight were administered intravenously. Sixty minutes later, examination started with a low-dose CT scan to correct the ensuing PET images for photon attenuation and scatter. PET examination was performed and followed by CT examination before and during intravenous injection of ioversol (Optiray; Tyco Healthcare Deutschland GmbH) contrast enhancement (350 mg of iodine/mL, 1 mL/kg body weight). The CT scan was performed using a continuous-spiral 64-detector-row technique with a tube voltage of 120 kV, pitch of 0.8, slice thickness of 1.2 mm, and rotation speed of 0.5 s/revolution. PET acquisition was made during 3 min at each bed position.

Received Apr. 14, 2008; revision accepted Jun. 9, 2008.

For correspondence or reprints contact: Johan Wassélius, Department of Molecular Medicine and Surgery, Karolinska University Hospital, Stockholm, Sweden 17176.

E-mail: johan.wasselius@karolinska.se

COPYRIGHT © 2008 by the Society of Nuclear Medicine, Inc.

Image Analysis and PET Measurements

Examinations were reviewed by 2 radiologists aware of the clinical data, and a consensus was reached.

Examinations were reviewed in 3 orthogonal views. Fused PET/CT images were used to correlate PET signal with morphologic findings.

A 3-grade arbitrary scale was used to indicate high, low, or no ^{18}F -FDG accumulation within the graft. CT examinations were reviewed to identify graft wall thickening, edema, or gas surrounding the graft or any other signs of graft infection.

In all examinations, 1 cm or larger circular regions of interest (ROIs) were drawn at 5 different levels of the descending and suprarenal abdominal aorta. The average mean standardized uptake value (SUV_{mean}) of all ROIs was considered the mean blood-pool activity, and PET signal below this level was excluded when the radiologists reviewed the images. The target-to-background ratio (TBR) was calculated by dividing the maximum SUV (SUV_{max}) in the graft material with the mean blood-pool activity.

RESULTS

Of the 16 patients with synthetic abdominal aortic grafts, 4 patients had undergone the endovascular technique (EVAR). Fifteen of the patients experienced uneventful postoperative recoveries. The mean time between surgery and PET/CT was 6 y. Table 1 describes patient characteristics.

[Table 1] Table 2 illustrates the primary reasons for referral to PET/CT, the primary diagnosis obtained by PET/CT, and the results of the reevaluation.

No increased ^{18}F -FDG accumulation in the normal vessel wall of the large arteries in any patient was demonstrated. All 12 patients operated on with conventional open surgery (patients 1–12) displayed elevated ^{18}F -FDG accumulation in the graft material. This accumulation was subjectively high in 10 patients and low in 2 patients (patients 5 and 7; Fig. 1). TBRs ranged from 1.4 to 5.7 (mean, 3.0) (Table 2). TBR

was greater than 2.0 in all cases with subjectively high ^{18}F -FDG accumulation and 2.0 or lower in grafts considered to have low ^{18}F -FDG accumulation (Table 2).

For the EVAR group, TBR ranged from 1.3 to 2.9, with a mean of 1.8. ^{18}F -FDG accumulation was assessed as high in 1 EVAR graft (patient 13; Fig. 1) and low or absent in 2 grafts (patients 15 and 16; Fig. 1). Figure 2 demonstrates marked ^{18}F -FDG accumulation in a soft-tissue capsule around the aneurysmal sac, but not in the graft itself, in 1 patient (patient 14).

On the basis of the high ^{18}F -FDG uptake in the aortic graft, leukocyte scintigraphy was performed on patient 3, with a normal imaging result.

Patient 12 presented with fever 5 y after uneventful abdominal aortic aneurysm surgery. Blood cultures tested positive for *Staphylococcus aureus*. ^{18}F -FDG accumulation was seen throughout the entire graft, with a markedly increased uptake in the ventral distal part of the graft. CT displayed a mass corresponding to the maximal ^{18}F -FDG accumulation. Leukocyte scintigraphy showed increased activity in the same region (Fig. 3), and the radiologic diagnosis was graft infection.

CT examination of patient 14 showed thickening of the wall of the aneurysmal sac, indicating a reaction to the EVAR procedure (Fig. 2). The patient recovered completely without antibiotic treatment.

In the remaining 14 patients (patients 1–11, 13, 15 and 16), no signs of ongoing graft infection were found. No graft infection developed in patients during a 2- to 18-mo (mean, 8 mo) follow-up period after PET/CT examination.

Biochemical analyses of white blood cell (WBC) count and C-reactive protein (CRP), performed before PET/CT examination, were normal or discretely elevated in 13 of 15 patients (Table 1). The significance of discrete elevations in

TABLE 1
Clinical Characteristics of Patients

| Patient no. | Age (y) | Sex | Years after surgery | Surgery | Postoperative events | CRP (mg/L) | WBC ($\times 10^9/\text{L}$) |
|-------------|---------|-----|---------------------|---------|-------------------------|------------|--------------------------------|
| 1 | 83 | M | 13.0 | Open | None | 6 | 8.3 |
| 2 | 77 | M | 5.7 | Open | None | 10 | 12.2 |
| 3 | 75 | M | 20.0 | Open | None | 12 | 9.1 |
| 4 | 75 | F | 8.1 | Open | None | 4 | 5.8 |
| 5 | 74 | M | 6.7 | Open | None | 34 | 6.5 |
| 6 | 74 | M | 1.3 | Open | None | 34 | 14.2 |
| 7 | 74 | M | 3.4 | Open | None | 3 | 7.5 |
| 8 | 73 | M | 5.4 | Open | None | 72 | 6.8 |
| 9 | 70 | M | 7.8 | Open | None | 19 | 11.6 |
| 10 | 67 | M | 1.7 | Open | None | 25 | 1.2 |
| 11 | 62 | M | 11.2 | Open | None | 7 | 5.5 |
| 12 | 64 | M | 5.0 | Open | None | 42 | 9.0 |
| 13 | 81 | M | 1.7 | EVAR | None | 11 | 7.2 |
| 14 | 81 | M | 0.8 | EVAR | Inflamed aneurysmal sac | 6 | 8.9 |
| 15 | 72 | M | 1.6 | EVAR | None | 1 | 4.2 |
| 16 | 70 | M | 0.1 | EVAR | None | 92 | 5.4 |

CRP and WBC were analyzed before PET/CT examination. Reference values were <10 mg/L for CRP and $3.5\text{--}8.8 \times 10^9/\text{L}$ for WBC.

TABLE 2
Data from PET/CT Examinations

| Patient no. | Reason for PET/CT referral | Radiologic diagnosis | Antibiotics | Blood-pool SUV _{mean} | Graft SUV _{max} | TBR |
|-------------|----------------------------|-------------------------|-------------|--------------------------------|--------------------------|-----|
| 1 | Lung cancer | Lung cancer | No | 1.3 | 3.7 | 2.8 |
| 2 | Lung cancer | Lung cancer | No | 1.2 | 5.2 | 4.3 |
| 3 | Any infection | Normal | No | 2.2 | 6.0 | 2.7 |
| 4 | Vaginal cancer | Normal | No | 1.1 | 4.1 | 3.7 |
| 5 | Aortitis | Thyroiditis | No | 2.0 | 2.8 | 1.4 |
| 6 | Tumor | Colon cancer | No | 1.5 | 4.0 | 2.7 |
| 7 | Research | Normal | No | 1.4 | 2.8 | 2.0 |
| 8 | Graft infection | Pneumonia | Yes* | 1.8 | 4.2 | 2.3 |
| 9 | Lung cancer | Lung cancer | No | 1.3 | 4.4 | 3.4 |
| 10 | Tumor | Thymoma | No | 2.3 | 4.9 | 2.1 |
| 11 | Lung cancer | Lung cancer | No | 2.6 | 6.5 | 2.5 |
| 12 | Graft infection | Graft infection | Yes† | 1.4 | 8.0 | 5.7 |
| 13 | Lung cancer | Lung cancer | No | 1.9 | 5.4 | 2.8 |
| 14 | Graft infection | Inflamed aneurysmal sac | No | 1.3 | 1.7 | 1.3 |
| 15 | Lung cancer | Lung cancer | No | 1.9 | 2.4 | 1.3 |
| 16 | Research | Normal | No | 1.0 | 1.8 | 1.8 |

*Patient 8 was prescribed oral sulfamethoxazol/trimetoprim (Bactrim; F. Hoffmann-La Roche Ltd.) and metronidazol (Flagyl; Sanofi-aventis).

†Patient 12 was administered intravenously piperacillin and tazobaktam (Tazocin; WyethFive Giralda Farms).

TBR = SUV_{max}/blood-pool SUV_{mean}.

this patient population is low; there were, for example, several patients with malignancies that may well explain these results. Patient 8 had an elevated CRP of 72, and the radiologic and clinical diagnosis was pneumonia. Patient 16

was examined by ¹⁸F-FDG PET/CT shortly after EVAR, and CRP decreased over time and normalized shortly after examination. This result was interpreted as a normal post-operative reaction.

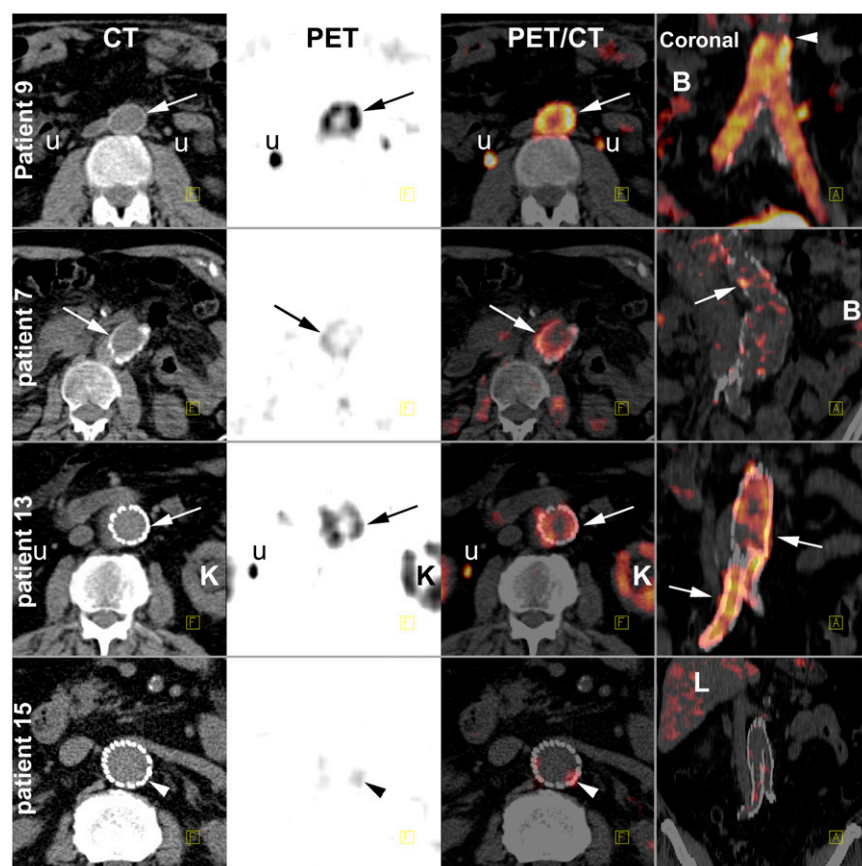

FIGURE 1. CT, PET, and merged PET/CT images in transaxial plane and merged PET/CT images in coronal plane. Top 2 rows illustrate patients who underwent conventional open surgery, and bottom 2 rows illustrate patients operated with EVAR. Normal ¹⁸F-FDG accumulation in kidneys (K), ureters (u), liver (L), and bowel segments (B) is indicated in images. Patient 9 illustrates typical appearance of majority of conventional synthetic aortic grafts in material (arrows), with high ¹⁸F-FDG accumulation in virtually entire length of graft (SUV_{max} = 4.4; TBR = 3.4). Marked difference between normal vessel wall and graft is seen at site of proximal anastomosis (arrowhead). Patient 7 illustrates that few patients had low levels of ¹⁸F-FDG accumulation in their grafts (SUV_{max} = 2.8; TBR = 2.0). Patient 13 illustrates the only case of EVAR graft with high ¹⁸F-FDG accumulation (SUV_{max} = 5.4; TBR = 2.8), whereas patient 15 exemplifies low ¹⁸F-FDG accumulation seen at the grafts in the other EVAR patients (SUV_{max} = 2.4; TBR = 1.3).

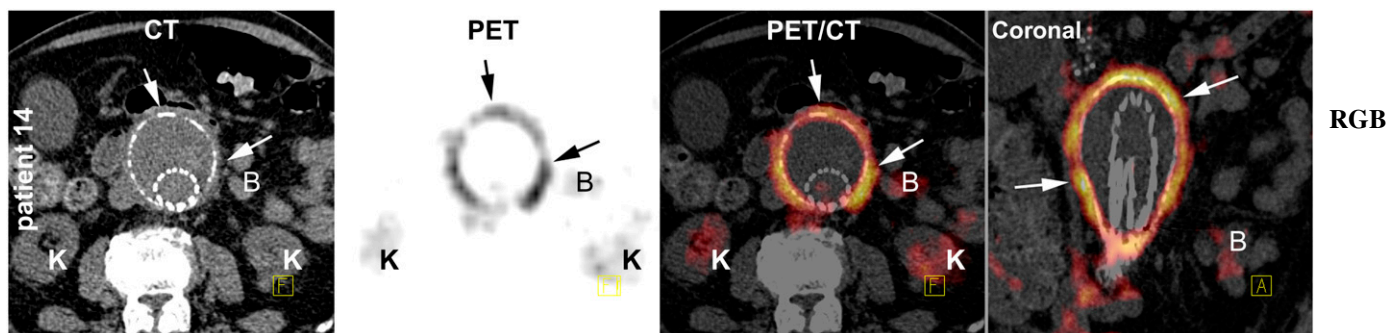

FIGURE 2. Patient 14 referred for suspected graft infection after presenting with fever 7 mo after EVAR. CT, PET, and merged PET/CT images in transaxial plane and merged PET/CT images in coronal plane illustrate high ^{18}F -FDG accumulation around aneurysmal sac. Results were interpreted as aseptic postoperative inflammation, and patient made full recovery without antibiotic treatment. Normal ^{18}F -FDG accumulation in kidneys (K) and bowel segments (B) is indicated in images.

DISCUSSION

This study describes ^{18}F -FDG accumulation in synthetic abdominal aortic grafts. Prominent ^{18}F -FDG accumulation in the vast majority of these 16 grafts was demonstrated, although careful reviewing of all case records revealed evidence for only 1 case of graft infection at the time of examination. No other graft infection developed in patients during the 2- to 18-mo follow-up period.

Keidar et al. (12) reported a sensitivity of 93%, specificity of 91%, positive predictive value of 88%, and negative predictive value of 96% for infection in synthetic vascular grafts for ^{18}F -FDG PET/CT in a population of 39 patients with suspected graft infection. In their material, no elevated ^{18}F -FDG accumulation in graft material of any of the 12 patients considered free from graft infection was demonstrated. These results are well within the range of the best results on leukocyte scintigraphy (2,3). However, for

reasons unknown, our results disagree with those reported in the study by Keidar et al. (in which SUV_{max} and TBR were not reported). It is possible that relative differences in intensity, and thus different subjective cutoff values for TBR, may explain the vast differences in results.

Fukuchi et al. (11) also reported a sensitivity of 91% for ^{18}F -FDG PET, compared with a sensitivity of 64% for CT, in 33 patients with suspected graft infections. However, the specificity for ^{18}F -FDG PET was merely 64%, compared with 86% for that of CT, with 8 cases of false-positive findings for ^{18}F -FDG PET and 3 for CT. The patient material reported by Fukuchi et al. (11) is different from ours, but their results appear to be more comparable to those of our study than do the findings of Keidar et al. (12).

The only positive case of graft infection (patient 12) had the highest SUV_{max} and TBR, suggesting that very high SUV_{max} and TBR may be more specific for graft infection.

FIGURE 3. Patient 12, who was referred for suspected graft infection after presenting with fever of unknown origin 5 y after uneventful open surgery and postoperative recovery. Shown are CT, PET, and merged PET/CT images in transaxial plane and merged PET/CT images in coronal plane (top row) and sagittal plane (middle row) and leukocyte scintigraphy in region of aortic graft (bottom row). Normal ^{18}F -FDG accumulation in kidneys (K) and bowel segments (B) is indicated in images. Top row and coronal and sagittal planes illustrate ^{18}F -FDG accumulation (arrows) in area close to proximal anastomosis, which was assessed as noninfected. Middle row illustrates ^{18}F -FDG accumulation close to bifurcation corresponding to soft-tissue mass seen on CT ventral to graft (arrowheads) (not well illustrated on coronal projection [top row on far right] but well illustrated on sagittal projection [middle row on far right]). Bottom row illustrates results of leukocyte scintigraphy, with distinct uptake corresponding to area of graft bifurcation (arrows).



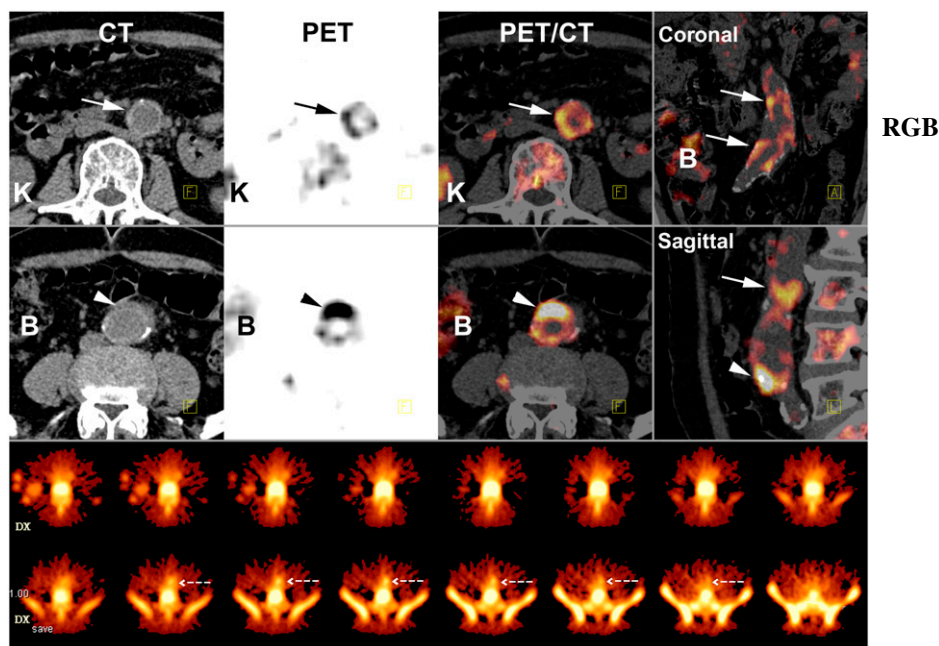

Prospective investigations may be able to identify a threshold level for SUV_{max} or TBR below which graft infection is unlikely.

The chronic aseptic inflammation in synthetic graft material, mediated primarily by macrophages, fibroblasts, and foreign-body giant cells, constitutes a potential base for ^{18}F -FDG uptake, even a long time after the operation (13–15).

In our material, 10 of 12 patients with synthetic abdominal aortic grafts who underwent conventional operations displayed markedly high ^{18}F -FDG uptake in the grafts; 1 of 4 patients displayed the same result after EVAR. No clinical or biochemical evidence for graft infection at the time of examination was observed in any of these patients.

CONCLUSION

It is likely that a large portion of patients with synthetic vascular grafts will display high ^{18}F -FDG accumulation in the graft material during PET/CT examination, even a long time after surgery, without having a graft infection. The basis for this ^{18}F -FDG accumulation may be the chronic inflammation known to occur on the surface of synthetic graft material (13–15). Although not statistically significant, the ^{18}F -FDG accumulation appears to be less prominent in endovascular grafts than in conventional grafts.

On the basis of the data reported here and in the absence of large prospective investigations, we suggest caution when using ^{18}F -FDG PET/CT to diagnose infection in synthetic vascular grafts because of the apparent risk of false-positive results.

ACKNOWLEDGMENT

This study was supported by the SWEDVASC Steering Committee.

REFERENCES

1. Swain TW III, Calligaro KD, Dougherty MD. Management of infected aortic prosthetic grafts. *Vasc Endovascular Surg*. 2004;38:75–82.
2. Prats E, Banzo J, Abós MD, et al. Diagnosis of prosthetic vascular graft infection by technetium-99m-HMPAO-labeled leukocytes. *J Nucl Med*. 1994;35:1303–1307.
3. Liberatore M, Iurilli AP, Ponzo F, et al. Clinical usefulness of technetium-99m-HMPAO-labeled leukocyte scan in prosthetic vascular graft infection. *J Nucl Med*. 1998;39:875–879.
4. Stumpe KD, Strobel K. ^{18}F FDG-PET imaging in musculoskeletal infection. *Q J Nucl Med Mol Imaging*. 2006;50:131–142.
5. Vos FJ, Bleeker-Rovers CP, Corstens FH, Kullberg BJ, Oyen WJ. FDG-PET for imaging of non-osseous infection and inflammation. *Q J Nucl Med Mol Imaging*. 2006;50:121–130.
6. Bleeker-Rovers CP, Bredie SJ, van der Meer JW, Corstens FH, Oyen WJ. F-18-fluorodeoxyglucose positron emission tomography in diagnosis and follow-up of patients with different types of vasculitis. *Neth J Med*. 2003;61:323–329.
7. Keidar Z, Engel A, Nitecki S, Bar Shalom R, Hoffman A, Israel O. PET/CT using 2-deoxy-2-[^{18}F]fluoro-D-glucose for the evaluation of suspected infected vascular graft. *Mol Imaging Biol*. 2003;5:23–25.
8. Stádler P, Bilohrávek O, Spacek M, Michálek P. Diagnosis of vascular prosthesis infection with FDG-PET/CT. *J Vasc Surg*. 2004;40:1246–1247.
9. Balink H, Reijnen MM. Diagnosis of abdominal aortic prosthesis infection with FDG-PET/CT. *Vasc Endovascular Surg*. 2007;41:428–432.
10. Tegler G, Sörensen J, Björck M, Savitcheva I, Wanhainen A. Detection of aortic graft infection by 18-fluorodeoxyglucose positron emission tomography combined with computed tomography. *J Vasc Surg*. 2007;45:828–830.
11. Fukuchi K, Ishida Y, Higashi M, et al. Detection of aortic graft infection by fluorodeoxyglucose positron emission tomography: comparison with computed tomographic findings. *J Vasc Surg*. 2005;42:919–925.
12. Keidar Z, Engel A, Hoffman A, Israel O, Nitecki S. Prosthetic vascular graft infection: the role of ^{18}F -FDG PET/CT. *J Nucl Med*. 2007;48:1230–1236.
13. Hagerly RD, Salzmänn DL, Kleinert LB, Williams SK. Cellular proliferation and macrophage populations associated with implanted expanded polytetrafluoroethylene and polyethyleneterephthalate. *J Biomed Mater Res*. 2000;49:489–497.
14. Salzmänn DL, Kleinert LB, Berman SS, Williams SK. Inflammation and neovascularization associated with clinically used vascular prosthetic materials. *Cardiovasc Pathol*. 1999;8:63–71.
15. van Bilsen PH, Popa ER, Brouwer LA, et al. Ongoing foreign body reaction to subcutaneous implanted (heparin) modified Dacron in rats. *J Biomed Mater Res A*. 2004;68:423–427.