

The Added Value of ^{68}Ga -FAPI PET/CT in Patients with Head and Neck Cancer of Unknown Primary with ^{18}F -FDG–Negative Findings

Bingxin Gu¹⁻⁴, Xiaoping Xu¹⁻⁴, Ji Zhang¹⁻⁴, Xiaomin Ou⁵, Zuguang Xia⁶, Qing Guan⁷, Silong Hu¹⁻⁴, Zhongyi Yang¹⁻⁴, and Shaoli Song¹⁻⁴

¹Department of Nuclear Medicine, Fudan University Shanghai Cancer Center, Shanghai, China; ²Department of Oncology, Shanghai Medical College, Fudan University, Shanghai, China; ³Center for Biomedical Imaging, Fudan University, Shanghai, China; ⁴Shanghai Engineering Research Center of Molecular Imaging Probes, Shanghai, China; ⁵Department of Radiation Oncology, Fudan University Shanghai Cancer Center, Shanghai, China; ⁶Department of Medical Oncology, Fudan University Shanghai Cancer Center, Shanghai, China; and ⁷Department of Head and Neck Surgery, Fudan University Shanghai Cancer Center, Shanghai, China

J Nucl Med 2022; 63:875–881

DOI: 10.2967/jnumed.121.262790

^{18}F -FDG PET/CT plays an important role in locating the primary tumor for patients with head and neck cancer of unknown primary (HNCUP). Nevertheless, in some cases it can be challenging to locate the primary malignancy on ^{18}F -FDG PET/CT scans. Because ^{68}Ga -radiolabeled fibroblast activation protein inhibitor (FAPI) PET/CT has promising results in detecting different tumor entities, our study aimed to evaluate the performance of ^{68}Ga -FAPI PET/CT for detecting the primary tumor in HNCUP patients with negative ^{18}F -FDG findings. **Methods:** Eighteen patients (16 men and 2 women; median age, 55 y; age range, 24–72 y) with negative ^{18}F -FDG findings were enrolled in this study. All patients underwent ^{18}F -FDG and ^{68}Ga -FAPI PET/CT within 1 wk. Biopsy and histopathologic examinations were performed in the sites with positive ^{68}Ga -FAPI PET/CT findings. **Results:** ^{68}Ga -FAPI PET/CT detected the primary tumor in 7 of 18 patients (38.89%). Among these 7 patients, primary tumor sites included the nasopharynx ($n = 1$), palatine tonsil ($n = 2$), submandibular gland ($n = 2$), and hypopharynx ($n = 2$). The primary tumors showed moderate to intensive uptake of ^{68}Ga -FAPI (mean SUV_{max} , 8.79; range, 2.60–16.50) and excellent tumor-to-contralateral normal-tissue ratio (mean SUV_{max} ratio, 4.50; range, 2.17–8.21). In lesion-based analysis, 65 lymph nodes and 17 bone metastatic lesions were identified. The mean SUV_{max} of lymph node metastases was 9.05 ± 5.29 for ^{18}F -FDG and 9.08 ± 4.69 for ^{68}Ga -FAPI ($P = 0.975$); the mean SUV_{max} of bone metastases was 8.11 ± 3.00 for ^{18}F -FDG and 6.96 ± 5.87 for ^{68}Ga -FAPI ($P = 0.478$). The mean tumor-to-background ratios of lymph node and bone metastases were 10.65 ± 6.59 versus 12.80 ± 8.11 ($P = 0.100$) and 9.08 ± 3.35 versus 9.14 ± 8.40 ($P = 0.976$), respectively. **Conclusion:** We present the first evidence, to our knowledge, of a diagnostic role of ^{68}Ga -FAPI PET/CT in HNCUP. Our study demonstrated that ^{68}Ga -FAPI PET/CT has the potential to improve the detection rate of primary tumor in HNCUP patients with negative ^{18}F -FDG findings. Moreover, ^{68}Ga -FAPI had a performance in assessing metastases similar to that of ^{18}F -FDG.

Key Words: ^{68}Ga -FAPI; head and neck; cancer of unknown primary; metastases

Head and neck cancer of unknown primary (HNCUP) is defined as a metastatic disease in the cervical lymph nodes with an unidentifiable primary tumor (1), even after a thorough diagnostic workup according to the National Comprehensive Cancer Network (2) and American Society of Clinical Oncology guidelines (3). HNCUP constitutes 1%–5% of all head and neck cancers (4,5). Squamous cell carcinoma (SCC) is the most common pathologic type of HNCUP, and approximately 90% of these cases are associated with human papillomavirus (1). The most frequent primary site of HNCUP is the oropharynx, accounting for 80%–90% (6). However, factors such as small tumor volume, hidden location, slow growth rate, and tumor involution hinder primary site identification (7). The absence of primary tumor identification may result in uncertain treatment decisions and increasing psychologic burden for patients with HNCUP (8).

Medical imaging plays an important role in oncology, particularly in tumor location (9). Conventional imaging modalities, CT and MRI, can provide plentiful anatomic information about primary and metastatic malignancies. However, the detection rates of the primary site for these 2 imaging modalities range from 9% to 23% in HNCUP (10–12). PET/CT, a typical molecular imaging modality, outperforms CT and MRI in identifying the primary tumor, with a detection rate of 25%–69% using ^{18}F -FDG (13–16). Nevertheless, some limitations hamper the application of ^{18}F -FDG PET/CT in primary tumor identification for HNCUP (17,18). First, physiologic ^{18}F -FDG uptake can be seen in any lymphatic structure (especially Waldeyer's ring), salivary glands, and brown fat. Second, uptake in the symmetric vocal cords and neck muscles is commonly seen if the patient talks or coughs during the uptake period. Third, infection and chronic inflammation (e.g., nasopharyngitis, amygdalitis, and gingivitis) can also result in high ^{18}F -FDG uptake. These limitations may lead to false-positive findings, with a rate of 16%–25% (4,13,16). Last, false-negative ^{18}F -FDG uptake can be seen in small, mucinous, well-differentiated, and necrotic lesions (18). Therefore, novel specific radiopharmaceuticals with low background uptake in the head and neck, which may better improve the detection rate of the primary tumor in HNCUP, are in urgent need.

Received Jun. 28, 2021; revision accepted Sep. 21, 2021.

For correspondence or reprints, contact Shaoli Song (shaoli-song@163.com) or Zhongyi Yang (yangzhongyi21@163.com).

Published online Sep. 30, 2021.

Immediate Open Access: Creative Commons Attribution 4.0 International License (CC BY) allows users to share and adapt with attribution, excluding materials credited to previous publications. License: <https://creativecommons.org/licenses/by/4.0/>. Details: <http://jnm.snmjournals.org/page/permissions>.

COPYRIGHT © 2022 by the Society of Nuclear Medicine and Molecular Imaging.

Cancer-associated fibroblasts (CAFs), accounting for high proportion of most solid tumor mass, play a vital role in tumor growth, migration, and progression (19). The major feature discriminating CAFs from normal fibroblasts is the overexpression of fibroblast activation protein (FAP) (20). The presence of FAP was observed on a variety of epithelial and mesenchymal malignancies (21,22). Recently, ⁶⁸Ga-radiolabeled fibroblast activation protein inhibitor (FAPI), a novel FAP-targeted PET tracer, has shown great value in the diagnosis of diverse carcinomas (23,24). Furthermore, studies (25,26) have demonstrated that ⁶⁸Ga-FAPI revealed high uptake in primary tumors and low background noise in the head and neck region. These promising findings indicate that ⁶⁸Ga-FAPI could serve as a potential alternative to ¹⁸F-FDG for the assessment of head and neck cancers.

Thus, the aim of this study was to investigate the value of ⁶⁸Ga-FAPI PET/CT for identifying the primary tumor of ¹⁸F-FDG-negative HNCUP.

MATERIALS AND METHODS

Patient Selection

For patients whose primary tumor could not be identified by thorough medical history, clinical examination, medical imaging (e.g., contrast-enhanced CT, contrast-enhanced MRI, ultrasound, and ¹⁸F-FDG PET/CT), and endoscopy, ⁶⁸Ga-FAPI PET/CT was recommended, based on the decision of a multidisciplinary team in head and neck cancer (Fig. 1A). In addition to patients in whom ¹⁸F-FDG findings were negative for localizing the primary tumor, ⁶⁸Ga-FAPI PET/CT was also recommended to patients in whom ¹⁸F-FDG findings were positive for localizing the primary tumor who had undergone a biopsy that resulted in a negative finding. To further investigate the role of ⁶⁸Ga-FAPI PET/CT in HNCUP, inclusion criteria were as follows: adult patients (age > 18 and < 80 y); pathology-confirmed metastatic cervical carcinoma by fine-needle aspiration; conventional imaging modalities (e.g., contrast-enhanced CT, contrast-enhanced MRI, or ultrasound) could not provide positive finding of primary tumor; both ¹⁸F-FDG and ⁶⁸Ga-FAPI PET/CT were performed. The exclusion criteria were patients with lymphomas or non-head and neck original cancers, confirmed by immunohistochemistry; patients with both positive ¹⁸F-FDG and ⁶⁸Ga-FAPI PET/CT findings for primary tumors, including anaplastic thyroid carcinoma, lymphoepithelioma-like carcinoma, and biopsy-negative but clinically diagnosed nasopharyngeal carcinoma; patients with 2 or more malignant

tumors history; and patients unwilling to undergo ¹⁸F-FDG or ⁶⁸Ga-FAPI PET/CT. ¹⁸F-FDG PET/CT reported negatively for localization of primary tumor in patients with HNCUP would be regarded as negative ¹⁸F-FDG PET/CT findings. This prospective study was approved by Fudan University Shanghai Cancer Center Institutional Review Board (ID 2004216-25) conducted in accordance with the 1964 Declaration of Helsinki and its later amendments or comparable ethical standards, and all subjects signed an informed consent form.

Radiopharmaceuticals and PET/CT Scanning Procedure

¹⁸F-FDG was produced automatically using the Explora FDG₄ module with cyclotron (Siemens CTI RDS Eclips ST) in our center. DOTA-FAPI-04 (Jiangsu Huayi Technology Co., Ltd.) was radiolabeled with ⁶⁸Ga solution (elution from the ⁶⁸Ge generator IGG100, Eckert & Ziegler) according to the procedure of Lindner et al. (27). The radiochemical purities of ¹⁸F-FDG and ⁶⁸Ga-FAPI were both more than 95%.

¹⁸F-FDG PET/CT was performed first, and ⁶⁸Ga-FAPI PET/CT imaging was then performed within 1 wk. For ¹⁸F-FDG PET/CT scanning, patients fasted at least 6 h, maintaining venous blood glucose levels under 10 mmol/L before ¹⁸F-FDG administration. This fasting process was not necessary for ⁶⁸Ga-FAPI PET/CT scanning. After injection of with 260.64 ± 40.81 MBq of ¹⁸F-FDG or 143.71 ± 16.19 MBq of ⁶⁸Ga-FAPI, patients were kept in a quiet environment for approximately 60 min before examination. All images were obtained on a Biograph mCT Flow scanner (Siemens Medical Solutions). PET image datasets were reconstructed iteratively using an ordered-subset expectation maximization iterative reconstruction by applying CT data for attenuation correction. Two experienced nuclear medicine physicians independently analyzed and interpreted the images masked, and they reached a consensus in the case of inconsistency.

Increased radioactivity of primary and metastatic lesions compared with the muscle background uptake was defined as being positive, verified by biopsy or follow-up. For quantitative analysis, maximum or mean of SUV (SUV_{max} or SUV_{mean}) normalized to body weight was manually computed for primary and metastatic lesions and healthy tissues by drawing a 3-dimensional volume of interest. Meanwhile, the SUV_{max} ratio for primary tumor was defined as the quotient of the SUV_{max} of primary tumor and the contralateral normal tissue, and tumor-to-background ratio (TBR) for primary and metastatic lesions was calculated according to the formula $TBR = tSUV_{max}/bSUV_{mean}$, where $tSUV_{max}$ is the SUV_{max} of the tumor lesion, and $bSUV_{mean}$ is the SUV_{mean} of muscle. The size of primary and metastatic lesions was measured by CT.

Statistical Analysis

All statistical analyses were performed using SPSS 25.0 (IBM). Means with SDs or medians with ranges were used to describe continuous characteristics. To compare the uptake of ¹⁸F-FDG and ⁶⁸Ga-FAPI in metastatic lesions, 2-sample *t* tests were used. Two-tailed *P* values less than 0.05 were considered statistically significant.

RESULTS

Patients

A total of 32 patients were enrolled consecutively from our center from June 2020 to February 2021, and 18 patients were included for further analysis according to the inclusion and exclusion criteria (Fig. 1B). The basic clinical characteristics are presented in Table 1. Among the included 18 patients (16 men and 2 women; median age, 55 y;

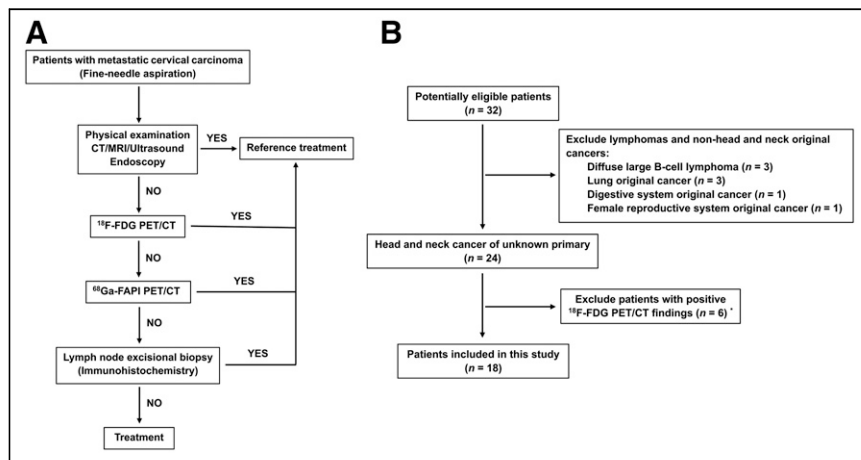

FIGURE 1. Flowchart of diagnostic workup (A) and patient selection (B). “YES” means the primary tumor was identified by these techniques and further confirmed by pathology, and “NO” indicates these techniques could not identify the primary tumor. ⁶⁸Ga-FAPI PET/CT could also identify the primary tumor in these patients.

TABLE 1
Patients Characteristics

Patient	Sex	Age (y)	EBV-DNA status	HPV status	p16 status	Pathologic type of cervical lymph node
1	M	52	P	U	U	SCC
2	M	63	N	P	P	SCC
3	M	58	N	P	P	SCC
4	M	50	N	U	U	AC
5	M	41	U	P	P	AC
6	M	55	N	U	U	SCC
7	M	54	N	N	N	SCC
8	M	72	N	U	U	SCC
9	M	61	N	P	N	SCC
10	M	47	N	N	P	SCC
11	M	62	N	N	N	SCC
12	F	55	P	N	N	SCC
13	M	63	N	U	U	SCC
14	F	67	N	U	U	SCC
15	M	40	N	P	P	SCC
16	M	24	N	N	N	SCC
17	M	55	N	U	U	SCC
18	M	51	U	P	P	SCC

EBV-DNA = Epstein-Barr virus DNA; HPV = human papillomavirus; P = positive; U = unknown; N = negative; AC = adenocarcinoma.

age range, 24–72 y), 2 (11.11%) were infected with Epstein-Barr virus, 6 (33.33%) were infected with human papillomavirus, 16 (88.89%) were pathologically diagnosed with cervical lymph node SCC, and 2 (11.11%) had adenocarcinoma.

Comparison of ¹⁸F-FDG and ⁶⁸Ga-FAPI PET/CT in Metastatic Lesions

A total of 65 lymph node and 17 bone metastases were detected by both ¹⁸F-FDG and ⁶⁸Ga-FAPI PET/CT (Fig. 2, Table 2, and Supplemental Table 1 [supplemental materials are available at <http://jnm.snmjournals.org>]). Both tracers showed intensive uptake in lymph node and bone metastases. The mean SUV_{max} of lymph node metastases was 9.05 ± 5.29 for ¹⁸F-FDG and 9.08 ± 4.69 for ⁶⁸Ga-FAPI

(*P* = 0.975). The TBR for ⁶⁸Ga-FAPI was a slightly higher than that for ¹⁸F-FDG (12.80 ± 8.11 vs. 10.65 ± 6.59, respectively); however, the difference was not significant (*P* = 0.100). For bone metastases, the mean SUV_{max} was 8.11 ± 3.00 for ¹⁸F-FDG and 6.96 ± 5.87 for ⁶⁸Ga-FAPI (*P* = 0.478), and the mean TBR values were 9.08 ± 3.35 and 9.14 ± 8.40 (*P* = 0.976), respectively. Generally, no significant uptake difference was observed between ¹⁸F-FDG and ⁶⁸Ga-FAPI in lymph node and bone metastases, indicating that ⁶⁸Ga-FAPI PET/CT had a performance similar to that of ¹⁸F-FDG PET/CT in assessing metastases of head and neck cancers.

⁶⁸Ga-FAPI PET/CT Imaging Results of Primary Tumors

Primary tumors in 7 of 18 (38.89%) patients with ¹⁸F-FDG–negative results were identified by ⁶⁸Ga-FAPI PET/CT and pathologically confirmed by subsequent biopsy. ⁶⁸Ga-FAPI PET/CT showed a higher detection rate in adenocarcinoma (2/2, 100%) than in SCC (5/16, 31.25%). Primary sites included the nasopharynx (*n* = 1), palatine tonsil (*n* = 2) (Fig. 3), submandibular gland (*n* = 2) (Fig. 4), and hypopharynx (*n* = 2) (Supplemental Fig. 1 and Table 3).

American Joint Committee on Cancer (AJCC) TNM stages for the 7 patients with ¹⁸F-FDG–negative results ranged from I to IVC (eighth edition of the AJCC TNM staging system) (28). The smallest primary tumor size detected by ⁶⁸Ga-FAPI PET/CT was 5 × 3 mm. The mean SUV_{max} of ⁶⁸Ga-FAPI for primary tumors was 8.79 (range, 2.60–16.50), and the mean TBR value was 11.50 (range, 2.36–27.50). When compared with the contralateral normal tissue, the primary tumor showed a remarkably higher uptake of ⁶⁸Ga-FAPI, with a mean SUV_{max} ratio of 4.50 (range, 2.17–8.21).

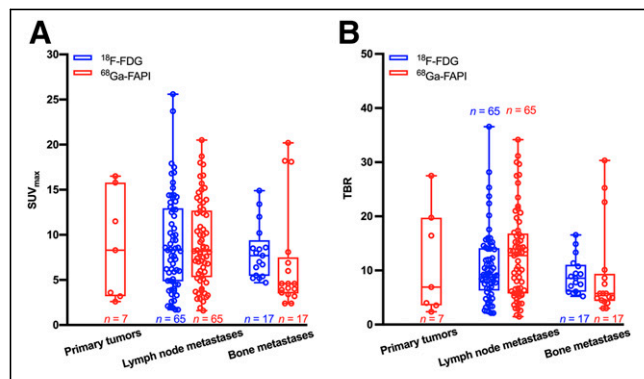

FIGURE 2. Box plots of SUV_{max} (A) and TBR (B) on ¹⁸F-FDG versus ⁶⁸Ga-FAPI PET/CT.

TABLE 2
Comparison of Metastatic Lesions on ¹⁸F-FDG and ⁶⁸Ga-FAPI PET/CT in 18 Patients with HNCUP

Patient	Metastases		Range of metastases size (mm)	¹⁸ F-FDG		⁶⁸ Ga-FAPI		P	
	Location	No.		SUV _{max}	TBR	SUV _{max}	TBR	SUV _{max}	TBR
1	LN	3	7–8	5.27 ± 1.29	4.39 ± 1.07	2.27 ± 0.91	2.06 ± 0.82		
2	LN	2	7–20	6.55 ± 0.92	7.28 ± 1.02	7.10 ± 0.42	5.92 ± 0.35		
3	LN	2	10–16	8.10 ± 1.84	9.00 ± 2.04	14.40 ± 0.85	20.57 ± 1.21		
4	LN	16	7–22	10.78 ± 3.13	11.98 ± 3.48	13.69 ± 4.19	22.81 ± 6.98		
	Bone	1	N/A	8.00	8.89	18.20	30.33		
5	LN	8	4–8	2.70 ± 1.07	3.38 ± 1.33	9.41 ± 2.40	11.77 ± 3.00		
	Bone	1	N/A	8.60	10.75	20.20	25.25		
6	LN	2	17–22	5.60 ± 4.24	8.00 ± 6.06	5.35 ± 0.92	5.94 ± 1.02		
7	LN	1	17	7.60	8.44	12.80	14.22		
8	LN	1	38	25.60	36.57	15.20	19.00		
9	LN	4	7–17	15.78 ± 1.61	13.15 ± 1.34	3.83 ± 1.32	4.25 ± 1.47		
10	LN	1	27	7.30	9.13	3.10	2.58		
11	LN	2	13–20	15.35 ± 3.61	19.19 ± 4.51	5.60 ± 2.69	8.00 ± 3.84		
12	LN	3	13–21	10.80 ± 5.17	18.00 ± 8.62	5.63 ± 3.82	8.05 ± 5.46		
13	LN	1	10	6.20	8.86	8.60	9.56		
14	LN	8	5–11	6.81 ± 4.30	11.35 ± 7.17	7.60 ± 3.31	8.44 ± 3.68		
15	LN	1	5	2.10	2.63	2.90	3.63		
16	LN	3	12–26	12.63 ± 2.29	14.04 ± 2.55	11.87 ± 3.27	14.83 ± 4.08		
	Bone	15	N/A	8.08 ± 3.19	8.98 ± 3.55	5.33 ± 3.86	6.66 ± 4.83		
17	LN	3	10–19	8.80 ± 1.28	8.00 ± 1.16	7.60 ± 0.50	15.20 ± 1.00		
18	LN	4	4–18	11.08 ± 9.02	11.08 ± 9.02	7.58 ± 3.51	9.47 ± 4.39		
Sum	LN	65	4–26	9.05 ± 5.29	10.65 ± 6.59	9.08 ± 4.69	12.80 ± 8.11	0.975	0.100
	Bone	17	N/A	8.11 ± 3.00	9.08 ± 3.35	6.96 ± 5.87	9.14 ± 8.40	0.478	0.976

PET semiquantitative parameters were presented as means with SD.
TBR = tumor-to-background ratio; LN = lymph node; N/A = not applicable.

DISCUSSION

Identifying the primary tumor remains a concern for patients with HNCUP, though the development in imaging, endoscopy, and pathology techniques has progressed quickly. When no positive findings are obtained using noninvasive procedures, invasive diagnostic procedures such as tonsillectomy are then performed; these invasive procedures have a risk of bleeding or infection (5). Thus, noninvasive methods may be needed for improving the detection rate of primary tumor in HNCUP patients. This study investigated the performance of ⁶⁸Ga-FAPI PET/CT in identifying the primary tumor of ¹⁸F-FDG–negative HNCUP. Our results demonstrated that ⁶⁸Ga-FAPI can dramatically improve the detection rate of primary tumor in HNCUP patients compared with ¹⁸F-FDG. Furthermore, ⁶⁸Ga-FAPI may show a performance similar to ¹⁸F-FDG in assessing metastases.

In the current study, the detection rate of the primary tumor by ⁶⁸Ga-FAPI PET/CT was 38.89% (7/18). Notably, these patients all exhibited false-negative ¹⁸F-FDG PET/CT findings. Sites of false-negative ¹⁸F-FDG PET/CT findings included the nasopharynx, palatine tonsil, submandibular gland, and hypopharynx; these sites are different from previously reported observations that the tonsil was

the most frequent false-negative location (16). Recently, Serfling et al. (26) reported ⁶⁸Ga-FAPI PET/CT showed a better visual detection of the malignant primary in Waldeyer's tonsillar ring than ¹⁸F-FDG PET/CT. However, the representative cases could provide positive findings of the primary site by ¹⁸F-FDG PET/CT alone in terms of HNCUP. Another study demonstrated that an SUV_{max} ratio of ¹⁸F-FDG uptake between tonsils of ≥1.6 could be regarded as malignancy and used to guide biopsy (29). In this study, 2 patients were diagnosed with palatine tonsil carcinoma by tonsillectomy. Puzzlingly, ¹⁸F-FDG PET/CT revealed no visual difference between right and left palatine tonsils in both cases. Furthermore, the SUV_{max} ratios of ¹⁸F-FDG uptake were all approximately equivalent to 1.00 (1.07 and 1.04 for patients 2 and 3, respectively), which was mistaken as physiologic uptake. By contrast, ⁶⁸Ga-FAPI PET/CT showed intensive uptake in the tumor site and low uptake in the normal site, resulting in a visual difference (SUV_{max} ratio = 3.46 and 8.21, respectively). In line with our results, Syed et al. (25) demonstrated high ⁶⁸Ga-FAPI avidity within tumorous lesions and low background uptake in healthy tissues of the head and neck region, again emphasizing the potential role of ⁶⁸Ga-FAPI PET/CT in detecting palatine tonsil carcinoma, particularly in patients with ¹⁸F-FDG–negative results.

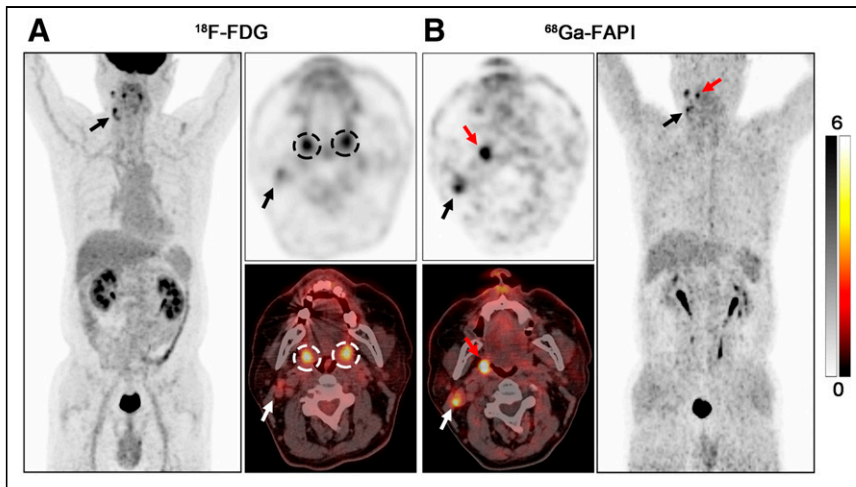

FIGURE 3. PET/CT scans with ^{18}F -FDG (A) and ^{68}Ga -FAPi (B) in 63-y-old male patient (patient 2) with metastatic SCC of right neck. ^{18}F -FDG PET/CT was negative for detection of primary. Increased uptake of ^{18}F -FDG was detected in palatine tonsils of both right and left sides (A, black and white dashed circles; $\text{SUV}_{\text{max}} = 6.40$ and 6.00 , respectively), resulting an SUV_{max} ratio of 1.07. On ^{68}Ga -FAPi PET/CT, there was asymmetric fullness with intensive uptake in right palatine tonsil (B, red arrow; $\text{SUV}_{\text{max}} = 8.30$), whereas low background uptake was seen in left palatine tonsil (SUV_{max} ratio = 3.46). Subsequent tonsillectomy confirmed SCC. Black and white arrows indicate metastatic lymph nodes.

In addition to high-grade physiologic uptake in the head and neck, small lesion size was the major reason for the false-negative ^{18}F -FDG findings due to the partial-volume effect and low tumor glucose metabolic activity (30,31). In the current study, ^{18}F -FDG PET/CT missed 3 of 7 primary tumors because of their small size (diameter < 10 mm). Encouragingly, ^{68}Ga -FAPi PET/CT revealed moderate uptake ($\text{SUV}_{\text{max}} = 2.60, 3.20,$ and 3.60 for patients 1, 6, and 7, respectively) and a clearly visual difference (SUV_{max} ratio = 2.17, 2.91, and 3.27, respectively) in these primary tumors with small size, which was consistent with previous research (24). ^{68}Ga -FAPi uptake is primarily based on the expression of FAP on CAFs in a

(33). However, these tracers are too specific to identify all types of head and neck cancers. Promisingly, recent studies have demonstrated ^{68}Ga -FAPi can evaluate a broad spectrum of malignancies, including adenocarcinoma, neuroendocrine carcinoma, and well-differentiated carcinoma (23,24). In this study, ^{68}Ga -FAPi showed intensive uptake in the submandibular gland ($\text{SUV}_{\text{max}} = 16.50$ and 15.80 , respectively), providing sufficient information following surgery. Notably, ^{68}Ga -FAPi had a higher detection rate in adenocarcinoma (2/2, 100%) than SCC (5/16, 31.25%) of HNCUP, indicating that ^{68}Ga -FAPi was more sensitive to adenocarcinoma. However, further research with larger sample sizes is needed to verify this result.

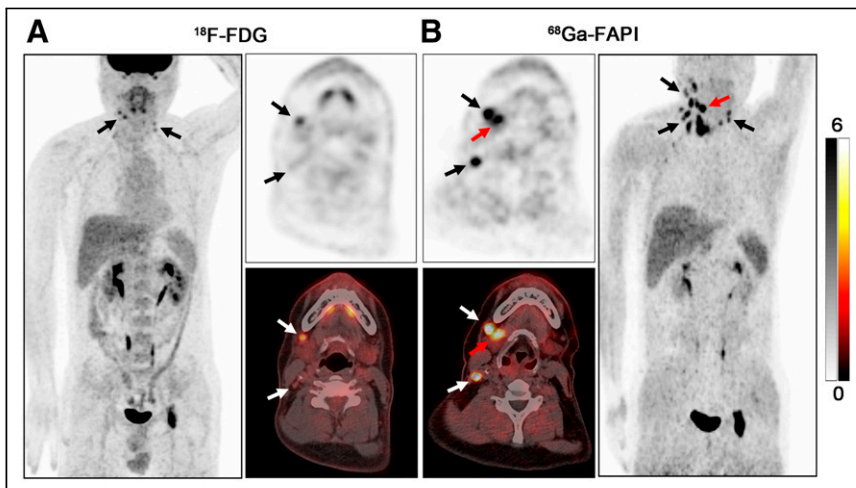

FIGURE 4. PET/CT scans with ^{18}F -FDG (A) and ^{68}Ga -FAPi (B) in a 41-y-old male patient (patient 5) with metastatic adenocarcinoma of right neck. ^{18}F -FDG PET/CT was negative for detection of primary. On ^{68}Ga -FAPi PET/CT, there was intensive uptake in right submandibular gland (B, red arrow; $\text{SUV}_{\text{max}} = 15.80$), whereas low background uptake was seen in left submandibular gland (SUV_{max} ratio = 6.87). Subsequent surgery confirmed salivary ductal carcinoma. Black and white arrows indicate metastatic lymph nodes.

solid tumor microenvironment, and even small T1 stage primary tumors could show a moderate FAP expression (26). Thus, to reduce the false-negative results by ^{18}F -FDG PET/CT, ^{68}Ga -FAPi could serve as an alternative tracer for identifying small primary tumors.

Most of the research focuses on SCC, as it is the most frequent pathologic type of HNCUP (3–5). However, other pathologic types, such as adenocarcinoma and neuroendocrine carcinoma, may cause diagnostic difficulties in clinical practice because of the lack of information regarding these pathologic types. Moreover, for cervical metastatic adenocarcinoma, diagnostic resection of the salivary gland is not recommended even after thorough noninvasive investigations. Furthermore, salivary gland cancers show a paucity of ^{18}F -FDG avidity (32), which was proven again in our study (patients 4 and 5). Several non- ^{18}F -FDG radiopharmaceuticals, for example, ^{18}F -fluorothymidine, ^{68}Ga -DOTA-somatostatin analogs, and ^{18}F -fluoromisonidazole, are recommended for detecting the primary tumor of HNCUP

Regarding the detection of regional and distant metastases, the performance of ^{68}Ga -FAPi PET/CT varies among different studies (24,26). In our study, ^{68}Ga -FAPi PET/CT showed a performance ($P > 0.05$) similar to that of ^{18}F -FDG PET/CT in detecting both lymph node and bone metastases. Because radiation therapy is one of the most important modalities of treating HNCUP, the advantages of ^{68}Ga -FAPi PET/CT in both primary tumors and metastases may play a vital role in gross tumor volume delineation.

There are some limitations in this study. The main limitation is the relatively small number of patients and that the number of pathologic types is imbalanced. In the future, larger population cohort studies with more cancer types need to be considered. Additionally, immunohistochemistry for FAP expression of primary tumors and metastases is lacking. Hence, FAPi imaging and FAP expression control studies are also necessary in the future.

TABLE 3
Primary Tumor Characteristics and Semiquantitative Parameters of ⁶⁸Ga-FAPI PET/CT

Patient	TNM	Primary tumor location	Pathologic type	Tumor size (mm)	⁶⁸ Ga-FAPI		
					SUV _{max}	TBR	SUV _{max} ratio
1	T1N1M0 Stage II	Nasopharynx top wall	NDSKC	6 × 5	2.60	2.36	2.17
2	T1N1M0 Stage I	Palatine tonsil right side	SCC	11 × 10	8.30	6.92	3.46
3	T1N1M0 Stage I	Palatine tonsil right side	SCC	13 × 10	11.50	16.43	8.21
4	T2N2M1 Stage IVC	Submandibular gland right side	SDC	23 × 20	16.50	27.50	4.58
5	T1N2M1 Stage IVC	Submandibular gland right side	SDC	17 × 13	15.80	19.75	6.87
6	T1N1M0 Stage III	Hypopharynx posterior wall	SCC	5 × 3	3.20	3.56	2.91
7	T1N1M0 Stage III	Sinus piriformis right side	SCC	6 × 5	3.60	4.00	3.27

NDSKC = nonkeratinizing differentiated squamous cell carcinomas; SDC = salivary ductal carcinoma.

CONCLUSION

This study demonstrated that ⁶⁸Ga-FAPI PET/CT can improve the detection rate of the primary tumor in HNCUP patients with negative ¹⁸F-FDG findings. Furthermore, for evaluating metastatic lesions, ⁶⁸Ga-FAPI PET/CT showed a performance similar to that of ¹⁸F-FDG PET/CT. Because an improved detection rate is necessary in HNCUP, future research on more patients with HNCUP should be considered to evaluate the clinical value of ⁶⁸Ga-FAPI PET/CT.

DISCLOSURE

This work was funded by National Natural Science Foundation of China (grants 81771861, 81971648, and 81901778) and Shanghai Anticancer Association Program (grant no. HYXH2021004). No other potential conflict of interest relevant to this article was reported.

ACKNOWLEDGEMENT

We thank the head and neck cancer multidisciplinary team in our center for the great help to our work.

KEY POINTS

QUESTION: Does ⁶⁸Ga-FAPI PET/CT have value for identifying the primary tumor in HNCUP patients with ¹⁸F-FDG-negative results?

PERTINENT FINDINGS: In this prospective study, ⁶⁸Ga-FAPI PET/CT improved the detection rate (38.89%) of the primary tumor in HNCUP patients with negative ¹⁸F-FDG findings.

IMPLICATIONS FOR PATIENT CARE: Our study provides a new strategy for identifying the primary tumor in patients with HNCUP, which may change their treatment decisions.

REFERENCES

- Kennel T, Garrel R, Costes V, Boisselier P, Crampette L, Favier V. Head and neck carcinoma of unknown primary. *Eur Ann Otorhinolaryngol Head Neck Dis.* 2019; 136:185–192.
- Pfister DG, Spencer S, Adelstein D, et al. Head and neck cancers, version 2.2020, NCCN clinical practice guidelines in oncology. *J Natl Compr Canc Netw.* 2020; 18:873–898.
- Maghami E, Ismaila N, Alvarez A, et al. Diagnosis and management of squamous cell carcinoma of unknown primary in the head and neck: ASCO guideline. *J Clin Oncol.* 2020;38:2570–2596.
- Galloway TJ, Ridge JA. Management of squamous cancer metastatic to cervical nodes with an unknown primary site. *J Clin Oncol.* 2015;33:3328–3337.
- Moy J, Li R. Approach to the patient with unknown primary squamous cell carcinoma of the head and neck. *Curr Treat Options Oncol.* 2020;21:93.
- Keller LM, Galloway TJ, Holdbrook T, et al. p16 status, pathologic and clinical characteristics, biomolecular signature, and long-term outcomes in head and neck squamous cell carcinomas of unknown primary. *Head Neck.* 2014;36: 1677–1684.
- Golusinski P, Di Maio P, Pehlivan B, et al. Evidence for the approach to the diagnostic evaluation of squamous cell carcinoma occult primary tumors of the head and neck. *Oral Oncol.* 2019;88:145–152.
- Arosio AD, Pignataro L, Gaini RM, Garavello W. Neck lymph node metastases from unknown primary. *Cancer Treat Rev.* 2017;53:1–9.
- Junn JC, Soderlund KA, Glastonbury CM. Imaging of head and neck cancer with CT, MRI, and US. *Semin Nucl Med.* 2021;51:3–12.
- Regelink G, Brouwer J, de Bree R, et al. Detection of unknown primary tumours and distant metastases in patients with cervical metastases: value of FDG-PET versus conventional modalities. *Eur J Nucl Med Mol Imaging.* 2002;29:1024–1030.
- Freudenberg LS, Fischer M, Antoch G, et al. Dual modality of ¹⁸F-fluorodeoxyglucose-positron emission tomography/computed tomography in patients with cervical carcinoma of unknown primary. *Med Princ Pract.* 2005;14:155–160.
- Waltonen JD, Ozer E, Hall NC, Schuller DE, Agrawal A. Metastatic carcinoma of the neck of unknown primary origin: evolution and efficacy of the modern workup. *Arch Otolaryngol Head Neck Surg.* 2009;135:1024–1029.
- Rusthoven KE, Koshy M, Paulino AC. The role of fluorodeoxyglucose positron emission tomography in cervical lymph node metastases from an unknown primary tumor. *Cancer.* 2004;101:2641–2649.
- Zhu L, Wang N. ¹⁸F-fluorodeoxyglucose positron emission tomography-computed tomography as a diagnostic tool in patients with cervical nodal metastases of unknown primary site: a meta-analysis. *Surg Oncol.* 2013;22:190–194.
- Lee JR, Kim JS, Roh JL, et al. Detection of occult primary tumors in patients with cervical metastases of unknown primary tumors: comparison of ¹⁸F-FDG PET/CT with contrast-enhanced CT or CT/MR imaging-prospective study. *Radiology.* 2015;274:764–771.
- Liu Y. FDG PET/CT for metastatic squamous cell carcinoma of unknown primary of the head and neck. *Oral Oncol.* 2019;92:46–51.
- Goel R, Moore W, Sumer B, Khan S, Sher D, Subramaniam RM. Clinical practice in PET/CT for the management of head and neck squamous cell cancer. *AJR.* 2017;209:289–303.

18. Szyszko TA, Cook GJR. PET/CT and PET/MRI in head and neck malignancy. *Clin Radiol*. 2018;73:60–69.
19. Kuzet SE, Gaggioli C. Fibroblast activation in cancer: when seed fertilizes soil. *Cell Tissue Res*. 2016;365:607–619.
20. Koczorowska MM, Tholen S, Bucher F, et al. Fibroblast activation protein-alpha, a stromal cell surface protease, shapes key features of cancer associated fibroblasts through proteome and degradome alterations. *Mol Oncol*. 2016;10:40–58.
21. Rettig WJ, Garin-Chesa P, Beresford HR, Oettgen HF, Melamed MR, Old LJ. Cell-surface glycoproteins of human sarcomas: differential expression in normal and malignant tissues and cultured cells. *Proc Natl Acad Sci USA*. 1988;85:3110–3114.
22. Scanlan MJ, Raj BK, Calvo B, et al. Molecular cloning of fibroblast activation protein alpha, a member of the serine protease family selectively expressed in stromal fibroblasts of epithelial cancers. *Proc Natl Acad Sci USA*. 1994;91:5657–5661.
23. Kratochwil C, Flechsig P, Lindner T, et al. ⁶⁸Ga-FAPI PET/CT: tracer uptake in 28 different kinds of cancer. *J Nucl Med*. 2019;60:801–805.
24. Chen H, Pang Y, Wu J, et al. Comparison of [⁶⁸Ga]Ga-DOTA-FAPI-04 and [¹⁸F]FDG PET/CT for the diagnosis of primary and metastatic lesions in patients with various types of cancer. *Eur J Nucl Med Mol Imaging*. 2020;47:1820–1832.
25. Syed M, Flechsig P, Liermann J, et al. Fibroblast activation protein inhibitor (FAPI) PET for diagnostics and advanced targeted radiotherapy in head and neck cancers. *Eur J Nucl Med Mol Imaging*. 2020;47:2836–2845.
26. Serfling S, Zhi Y, Schirbel A, et al. Improved cancer detection in Waldeyer's tonsillar ring by ⁶⁸Ga-FAPI PET/CT imaging. *Eur J Nucl Med Mol Imaging*. 2021;48:1178–1187.
27. Lindner T, Loktev A, Altmann A, et al. Development of quinoline-based theranostic ligands for the targeting of fibroblast activation protein. *J Nucl Med*. 2018;59:1415–1422.
28. Amin MB, Edge SB, Greene FL, et al. *AJCC Cancer Staging Manual*. 8th ed. New York: Springer; 2017.
29. Pencharz D, Dunn J, Connor S, et al. Palatine tonsil SUVmax on FDG PET-CT as a discriminator between benign and malignant tonsils in patients with and without head and neck squamous cell carcinoma of unknown primary. *Clin Radiol*. 2019;74:165.e17–165.e23.
30. Redondo-Cerezo E, Martinez-Cara JG, Jimenez-Rosales R, et al. Endoscopic ultrasound in gastric cancer staging before and after neoadjuvant chemotherapy: a comparison with PET-CT in a clinical series. *United European Gastroenterol J*. 2017;5:641–647.
31. Spadafora M, Pace L, Evangelista L, et al. Risk-related ¹⁸F-FDG PET/CT and new diagnostic strategies in patients with solitary pulmonary nodule: the ITALIAN multicenter trial. *Eur J Nucl Med Mol Imaging*. 2018;45:1908–1914.
32. Wong WL. PET-CT for staging and detection of recurrence of head and neck cancer. *Semin Nucl Med*. 2021;51:13–25.
33. Eisenmenger LB. Non-FDG radiopharmaceuticals in head and neck PET imaging: current techniques and future directions. *Semin Ultrasound CT MR*. 2019;40:424–433.