
Retrospective Analysis of ^{18}F -FDG PET/CT for Staging Asymptomatic Breast Cancer Patients Younger Than 40 Years

Christopher C. Riedl¹, Elina Slobod¹, Maxine Jochelson^{1,2}, Monica Morrow³, Debra A. Goldman⁴, Mithat Gonen⁴, Wolfgang A. Weber^{1,2}, and Gary A. Ulaner^{1,2}

¹Department of Radiology, Memorial Sloan Kettering Cancer Center, New York, New York; ²Department of Radiology, Weill Cornell Medical College, New York, New York; ³Department of Surgery, Memorial Sloan Kettering Cancer Center, New York, New York; and ⁴Department of Epidemiology and Biostatistics, Memorial Sloan Kettering Cancer Center, New York, New York

National Comprehensive Cancer Network guidelines consider ^{18}F -FDG PET/CT for only clinical stage III breast cancer patients. However, there is debate whether TNM staging should be the only factor in considering if PET/CT is warranted. Patient age may be an additional consideration, because young breast cancer patients often have more aggressive tumors with potential for earlier metastases. This study assessed PET/CT for staging of asymptomatic breast cancer patients younger than 40 y. **Methods:** In this Institutional Review Board–approved retrospective study, our hospital information system was screened for breast cancer patients younger than 40 y who underwent staging PET/CT before any treatment. Patients with symptoms or conventional imaging findings suggestive of distant metastases or with prior malignancy were excluded. Initial stage was based on physical examination, mammography, ultrasound, and breast MR imaging. PET/CT was then evaluated to identify unsuspected extraaxillary regional nodal and distant metastases. **Results:** One hundred thirty-four patients with initial breast cancer stage I to IIIC met inclusion criteria. PET/CT findings led to upstaging to stage III or IV in 28 patients (21%). Unsuspected extraaxillary regional nodes were found in 15 of 134 patients (11%) and distant metastases in 20 of 134 (15%), with 7 of 134 (5%) demonstrating both. PET/CT revealed stage IV disease in 1 of 20 (5%) patients with initial clinical stage I, 2 of 44 (5%) stage IIA, 8 of 47 (17%) stage IIB, 4 of 13 (31%) stage IIIA, 4 of 8 (50%) stage IIIB, and 1 of 2 (50%) stage IIIC. All 20 patients upstaged to stage IV were histologically confirmed. Four synchronous thyroid and 1 rectal malignancies were identified. **Conclusion:** PET/CT revealed distant metastases in 17% of asymptomatic stage IIB breast cancer patients younger than 40 y. Although guidelines of the National Comprehensive Cancer Network recommend against systemic staging in patients with stage II disease, our data suggest that PET/CT might be valuable in younger patients with stage IIB and III disease. Use of PET/CT in younger patients has the potential to reduce the morbidity and cost of unnecessary therapies in young breast cancer patients.

Key Words: breast cancer; PET; FDG; staging; metastases

J Nucl Med 2014; 55:1578–1583

DOI: 10.2967/jnumed.114.143297

PET/CT with ^{18}F -FDG is useful in staging selected breast cancer patients. The question of which clinical stages of breast cancer patients benefit from a PET/CT scan remains a matter of debate. The 2013 guidelines of the National Comprehensive Cancer Network consider the use of PET/CT scanning in patients with stage III disease or when standard staging studies are equivocal or suspicious (1). Earlier studies reported a high impact of PET/CT mainly for staging of large or inflammatory primary cancers (2–4). More recent reports have demonstrated that PET/CT may also lead to stage changes in patients with earlier stage disease (5–8). For example, Bernsdorf et al. studied 103 stage I–III patients with primary tumors of 2 cm or more (5), with upstaging of the initial stage in 14 (14%).

There is debate whether initial clinical TNM staging of breast cancer is the only factor that should be considered when deciding if a staging PET/CT scan is warranted. In a letter regarding the Bernsdorf study, Gilardi et al. suggested that biologic differences of breast cancers should also be considered, because certain biologic subtypes of breast cancer have a greater propensity to develop metastases even at an early stage (9,10). One clinical factor that portends biologic aggressiveness is patient age. Breast cancer in women younger than 40 y is associated with a higher incidence of biologically unfavorable factors such as higher grade, larger size, and estrogen receptor (ER)–negative histology (11,12). Furthermore, in a retrospective study of 240,012 breast cancer patients, women with stage I/II breast cancer who were younger than 40 y were more likely to die of breast cancer than older women (11). This may be due to higher frequency of metastatic disease undetected by conventional staging techniques. Consequently, staging with ^{18}F -FDG PET/CT may have greater impact in younger breast cancer patients. In this study, we evaluated the impact of ^{18}F -FDG PET/CT staging in clinical stage I–III breast cancer patients younger than 40 y and compared the rate of upstaging between biologic subgroup categories.

MATERIALS AND METHODS

Study Design

This retrospective single-institution study was performed under Health Insurance Portability Account Act compliance and Institutional Review Board approval, with the requirement to obtain informed consent waived by the board. The Memorial Sloan Kettering Cancer Center (MSKCC) Hospital Information System (HIS) was screened for stage I–IIIC breast cancer patients younger than 40 y who had ^{18}F -FDG PET/CT performed before beginning treatment at our institution between January 2003 and December 2012. This range of dates was

Received May 17, 2014; revision accepted Jul. 30, 2014.

For correspondence or reprints contact: Gary A. Ulaner, Department of Radiology, Memorial Sloan Kettering Cancer Center, 1275 York Ave., P.O. Box 77, New York, NY 10065.

E-mail: ulanerg@mskcc.org

Published online Sep. 11, 2014.

COPYRIGHT © 2014 by the Society of Nuclear Medicine and Molecular Imaging, Inc.

selected because PET/CT, rather than PET alone, was initiated at our institution in 2002, and data analysis for this study began in January 2013. Electronic medical records were reviewed and patients with the following characteristics were excluded: known stage IV disease before PET/CT; patients with prior malignancies (except nonmelanoma skin cancer); and patients with any treatment before PET/CT, including systemic cancer therapy, local radiation treatment, or curative surgery. In addition, to minimize the selection bias that is inherent to a specialized cancer referral center, we excluded patients with symptoms or conventional imaging findings equivocal or suspicious for stage IV disease before PET/CT and patients with PET/CT scanning performed before their first presentation at our institution.

Electronic medical records were reviewed in the MSKCC HIS, and the following patient characteristics were recorded for each patient who underwent PET/CT: age at diagnosis, race, clinical stage before PET/CT, histology, tumor grade, and receptor phenotype. To address potential selection bias in our cohort of patients who underwent PET/CT, we compared the patient characteristics of our PET/CT cohort with a cohort of all stage I–IIIC breast cancer patients at our institution in the same time period who did not undergo a staging PET/CT before treatment but met all other inclusion and exclusion criteria.

The ^{18}F -FDG PET/CT scan was reviewed, and the following data were recorded: extraaxillary regional (infraclavicular, supraclavicular, and internal mammary) nodal metastases, distant metastases, synchronous malignancies, and the method of verification of PET/CT findings. Histology was the preferred method to verify malignancy for PET/CT findings. When histology was not available, follow-up imaging was used. Lesions had to show typical features of metastatic disease on initial imaging and show response to treatment. For internal mammary lymph nodes without histopathology or follow-up imaging, maximum standardized uptake values (SUVs) of 2.0 or higher were used to validate malignancy. This validation was based on the well-accepted notion that reactive ^{18}F -FDG avidity is rare in internal mammary nodes, especially in patients without prior surgery, and that reactive internal mammary nodes tend to have maximum SUVs below 2.0 (13).

Determination of Stage and Stage Modification

Cancer stages were determined according to the American Joint Committee on Cancer staging manual (14). Initial clinical stage was determined by reviewing the clinical notes of the physical examination, mammography, breast ultrasound, and, if available, breast MR imaging. PET/CT results were then used to determine the patient's stage after PET/CT. The initial clinical stage was compared with clinical stage after PET/CT to determine the rate of upstaging.

Imaging and Interpretation

Before ^{18}F -FDG injection for PET/CT, patients fasted for at least 6 h. Each patient was injected intravenously with 444–555 MBq (12–15 mCi) of ^{18}F -FDG when plasma glucose was less than 200 mg/dL. After ^{18}F -FDG injection, patients rested for a 60- to 90-min uptake period, followed by image acquisition. PET/CT scans were acquired with the patient supine from the base of the skull to the mid thigh. In most of the cases, low-dose CT scans with oral contrast were obtained. Rarely, intravenous contrast was administered. In all cases, attenuation-corrected images were reviewed on a PACS workstation (AW suite 2.0; GE Healthcare), displaying a maximum-intensity-projection image and multiplanar PET, CT, and PET/CT fusion images. SUVs, normalized to body weight, were determined on the AW suite. According to standard ^{18}F -FDG PET/CT reporting, uptake was considered abnormal when it was focal, it was not considered physiologic or inflammatory, and it had intensity greater than local background. Suspicion for malignancy was based on the integration of the metabolic information from the PET images, the anatomic information on CT images, and the fused PET/CT images.

One reader with 4 y of PET/CT experience evaluated all PET/CTs masked to the original PET/CT report and final diagnosis. If the assessment of the primary reader differed from the original PET/CT report, a second reader, with 9 y of PET/CT experience and masked to the original PET/CT report and final diagnosis, was consulted to determine a consensus.

Statistics

Medians and ranges were used to summarize continuous variables and frequencies, and percentages were used to summarize categorical variables, including extraaxillary lymph node metastases, distant metastases, and upstaging to stage III or IV. Patient subgroups were defined on the basis race, histology, tumor grade, and receptor phenotype, to see if these characteristics were associated with a higher yield on PET/CT. Race was grouped into African American, Asian, Caucasian, and other. Histology was grouped as ductal, lobular, mixed ductal/lobular, and other. Pathologic grade was dichotomized into grade 1–2 versus grade 3. Receptor profiles were grouped as ER-positive/human epidermal growth factor 2-negative (ER+/HER2-), HER2-positive (HER2+), triple negative, and other. The associations between clinical parameters and upstaging, extraaxillary nodal disease, and distant metastases were evaluated using logistic regression. The odds ratio, along with its 95% confidence interval, was provided for each comparison.

The cohort of patients who received PET/CT was compared with a cohort of patients who met all other inclusion criteria but did not undergo PET/CT using the Fisher exact test for categorical variables and the Wilcoxon rank sum test for continuous variables. All analyses were performed using SAS 9.2 (SAS Institute).

RESULTS

Patient and Tumor Characteristics

An HIS search revealed 345 stage I–IIIC breast cancer patients younger than 40 y who underwent ^{18}F -FDG PET/CT before beginning treatment at our institution between January 2003 and December 2012. Of the 345 patients, 211 were excluded because of the following reasons: prior malignancies ($n = 18$), symptoms ($n = 35$) or conventional imaging findings ($n = 65$) suggesting stage IV disease, PET/CT performed at an outside facility before presentation at our hospital ($n = 92$), and prior outside treatments ($n = 68$). Some patients met more than one exclusion criterion. The remaining 134 patients form the PET/CT cohort.

The median age of the PET/CT cohort was 36.2 y and ranged from 22.2 to 39.9 y. The median time between initial diagnosis and PET/CT was 21.5 d (range, 0–112 d). Before PET imaging, 15% of the 134 patients were clinical stage I, 33% stage IIA, 35% stage IIB, and 17% stage III. Most patients had invasive ductal cancers (92%), most of the cancers were grade 3 tumors (82%), and most of the cancers were ER+/HER2- (56%). Details on patient and tumor characteristics are summarized in Table 1.

To address potential selection bias in our cohort of patients who underwent PET/CT, we compared the patient characteristics of our cohort with a cohort of stage I–III breast cancer patients who did not undergo a staging PET/CT but met all other inclusion and exclusion criteria, to see if our PET/CT cohort differed in a systematic way. There was no difference between the 2 groups in terms of age ($P = 0.41$), race ($P = 0.16$), histology ($P = 0.16$), tumor grade ($P = 1.00$), or receptor phenotype ($P = 0.11$). However, as expected, the 2 groups differed in terms of clinical stage ($P < 0.0001$). Patients who received PET/CT were of higher stages than the patients who did not receive PET/CT. Details on how patients in our PET/CT cohort compared with patients who did not receive PET/CT are summarized in Table 1.

TABLE 1
Characteristics of Patients and Tumors

Characteristic	PET/CT cohort		Comparison cohort (without staging PET/CT)	
	n	%	n	%
Total	134	100	925	100
American Joint Committee on Cancer clinical stage (14) before PET/CT*				
I	20	15	455	49
IIA	44	33	296	32
IIB	47	35	107	12
IIIA	13	10	47	5
IIIB	8	6	20	2
IIIC	2	1	0	0
Race				
African American	24	18	102	11
Asian	13	10	95	10
Caucasian	95	71	706	76
Other	2	1	22	2
Histology				
Invasive ductal cancer	124	92	883	95
Mixed invasive ductal cancer + invasive lobular cancer	4	3	33	4
Invasive lobular cancer	1	1	2	0
Others	5	4	7	1
Tumor grade				
1	1	1	12	1
2	23	17	159	17
3	110	82	754	82
Receptor phenotype				
ER+/HER2-	75	56	522	56
HER2+	26	19	175	19
Triple-	28	21	219	24
Others/unspecified	5	4	9	1

*Clinical classification according to seventh edition of American Joint Committee on Cancer staging manual. Clinical stage was based on clinical examination, mammography, breast MR imaging, and ultrasound of breast and locoregional nodal basins.

Age of cohorts: PET/CT, median, 36.2 y (range, 22.2–39.9 y); comparison cohort (without staging PET/CT), median, 35 y (19–39.9 y).

Upstaging by PET/CT

PET/CT demonstrated unexpected extraaxillary regional nodal and distant metastases in 28 of 134 patients (21%), including 15 (11%) with extraaxillary regional nodal metastases and 20 (15%) with distant metastases, with 7 cases demonstrating both.

Distant Metastases. All 20 patients upstaged to stage IV were proven by histopathology (Figs. 1–3). Of the 20 patients, 16 had osseous metastases, 6 had distant nodal metastases, 5 had liver metastases, 2 had lung metastases, and 1 had a splenic metastasis, with 7 patients having more than one distant metastatic site. Upstaging to stage IV occurred in 1 of 20 initial clinical stage I patients, 2 of 44 stage IIA, 8 of 47 stage IIB, 4 of 13 stage IIIA, 4 of 8 IIIB, and 1 of 2 stage IIIC (Table 2). None of the lesions suspicious for distant metastasis on ¹⁸F-FDG PET/CT was false-positive, as all the lesions were biopsy-proven.

Of the 20 patients with distant metastases detected on PET/CT, 5 (25%) were grade 2 primary malignancies and 15 (75%) were

grade 3. In comparison, 17% of the total cohort had grade 2 primary malignancies and 82% were grade 3 (Table 1).

Extraaxillary Regional Nodal Metastases. Fifteen cases of unsuspected extraaxillary regional nodal metastases were included in this analysis. Seven of these also demonstrated distant metastases. In these 7 patients, the extraaxillary nodal metastases were not sampled because biopsy proof of distant metastases confirmed stage IV disease and made regional node biopsy dispensable (Fig. 3). Of the remaining 8 cases, 2 were suspicious infraclavicular nodes that were proven on pathology; 3 were verified by changes on imaging follow-up (Fig. 4); and 3 were suspicious internal mammary nodes with no biopsy or adequate imaging follow-up, which were considered malignant based on their SUV above 2 (3.6, 4.3, and 5.1) (13). One additional internal mammary node called suspicious in the PET/CT report, with an SUV of 1.1 and no means of verification, was not considered positive for the purpose of this

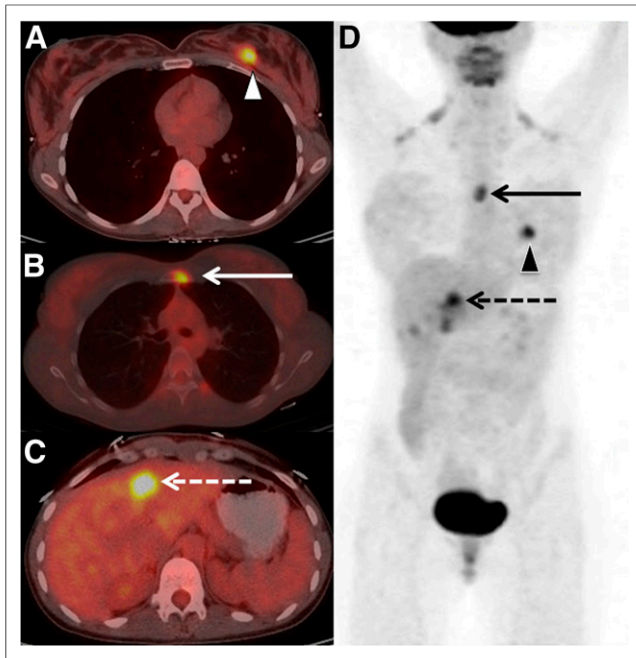

FIGURE 1. A 29-y-old woman with clinical stage IIA breast cancer upstaged to stage IV by ^{18}F -FDG PET/CT. Axial PET/CT images demonstrated known primary left breast cancer (arrowhead) (A), previously unknown osseous metastasis (solid arrow) (B), and previously unknown liver metastasis (dashed arrow) (C) proven by biopsy. (D) Maximum-intensity-projection PET gives overview of all lesions.

analysis. Of the 15 extraaxillary regional nodal metastases, 11 included internal mammary nodes, 4 included supraclavicular nodes, and 2 included infraclavicular nodes.

Subgroup Analysis

We examined the relationship between receptor status and upstaging by PET/CT, metastases, and extraaxillary lymphadenopathy. No statistically significant relationships were found between upstaging and race ($P = 0.27$), tumor grade ($P = 0.99$), or receptor phenotype ($P = 0.52$). Similarly, race, grade, and receptor phenotype were not found to relate to distant metastases ($P = 0.33$ – 0.41) or extraaxillary lymphadenopathy ($P = 0.63$ – 0.96). Supplemental Table 1 (supplemental materials are available at <http://jnm.snmjournals.org>) provides more information.

Synchronous Malignancies

Five synchronous malignancies (4%) were found in 134 cases. Four of these cases were papillary thyroid cancers and 1 was a rectal cancer (T3N0M0) that measured 8×3 cm in a 35-y-old woman.

DISCUSSION

To maximize yield of ^{18}F -FDG PET/CT, while reducing cost and unnecessary radiation, it is important to determine appropriate criteria for use. Patient age may be 1 criterion that alters the yield of ^{18}F -FDG PET/CT. Several studies suggest that breast cancers arising in young patients may differ from those occurring in older women (11,12). Younger women have tumors that are more likely to be high grade, larger size, ER–/PR–, and lymph node–positive and have a shorter tumor doubling time (11). Indeed, early-stage breast cancer in women younger than 40 y has been reported to have a worse prognosis than in older women (11). One possible explanation for this discrepancy is that younger women more often

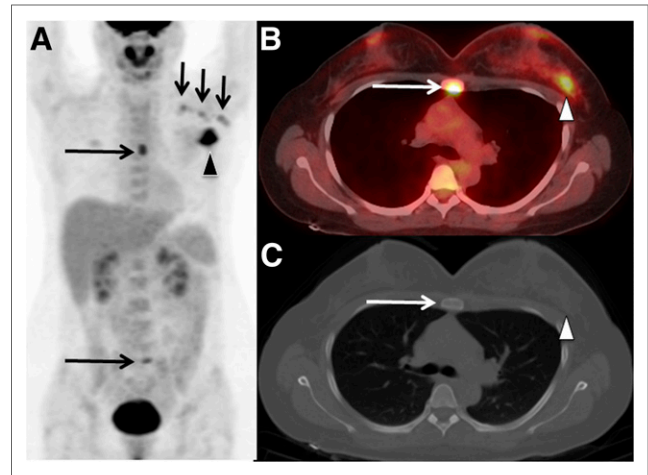

FIGURE 2. A 32-y-old woman with clinical stage IIB breast cancer upstaged to stage IV by ^{18}F -FDG PET/CT. (A) Maximum-intensity-projection PET demonstrated known primary left breast cancer (arrowhead), known axillary nodal metastases (short arrows), and 2 foci of ^{18}F -FDG uptake in midline of body (long arrows). Axial PET/CT (B) and axial CT (C) through chest demonstrated primary breast cancer (arrowhead) and localized 1 of the midline foci to sternum without osteolytic or osteosclerotic correlate on CT (long arrows). Biopsy of sternum demonstrated osseous metastasis unknown before PET/CT. Second midline focus was subsequently proven to be sacral metastasis (not shown).

have unsuspected higher stage disease at the time of diagnosis. Our study investigated the value of PET/CT for detecting unsuspected higher stage disease at the time of diagnosis in women younger than 40 y. PET/CT outperforms conventional imaging modalities in the assessment of distant metastases (2,3,15), which upstage a patient to stage IV. Timely detection of distant metastases spares women futile breast surgeries and changes the intent of systemic therapy from cure to palliation. In addition, early detection of

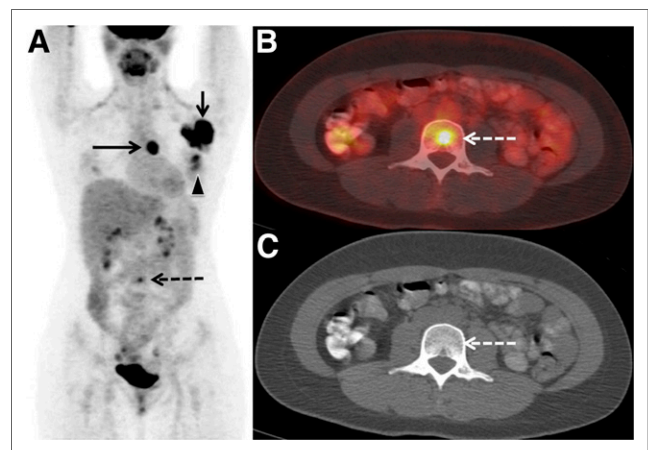

FIGURE 3. A 35-y-old woman with clinical stage IIIA breast cancer upstaged to stage IV by ^{18}F -FDG PET/CT. (A) Maximum-intensity-projection PET demonstrated known primary left breast cancer (arrowhead), known axillary nodal metastases (short arrow), previously unknown internal mammary node (solid long arrow), and focus of ^{18}F -FDG uptake in region of lumbar spine (dashed long arrow). Axial PET/CT (B) and CT (C) localize latter focus to L3 vertebral body without osteolytic or osteosclerotic correlate on CT (dashed long arrows). Biopsy of L3 lesion demonstrated osseous metastasis and stage IV disease unknown before PET/CT. Given stage IV disease, biopsy of internal mammary nodal focus was unnecessary.

TABLE 2

Summary of Cases Upstaged by PET/CT Based on Initial Clinical American Joint Committee on Cancer Stages (14)

Initial clinical stage	Total	PET/CT stage						
		I	IIA	IIB	IIIA	IIIB	IIIC	IV (%)
I	20	17	2					1 (5)
IIA	44		37	3	1		1	2 (5)
IIB	47			34	1		4	8 (17)
IIIA	13				8		1	4 (31)
IIIB	8					4		4 (50)
IIIC	2						1	1 (50)
Total	134	17	39	37	10	4	7	20 (15)

oligometastatic disease may lead to local therapies that are potentially curative (16). In our study, PET/CT revealed unsuspected distant metastases in 5% of stage I, 5% of stage IIA, 17% of stage IIB, 31% of stage IIIA, 50% of IIIB, and 50% of stage IIIC patients. Our data suggest that PET/CT identifies clinically unsuspected stage IV disease in 10% of women younger than 40 y with initial clinical stage I and II breast cancers, a population not currently recommended to undergo ¹⁸F-FDG PET/CT. As evident from the figures in this article, many of our patients with stage IV disease could be considered oligometastatic (16).

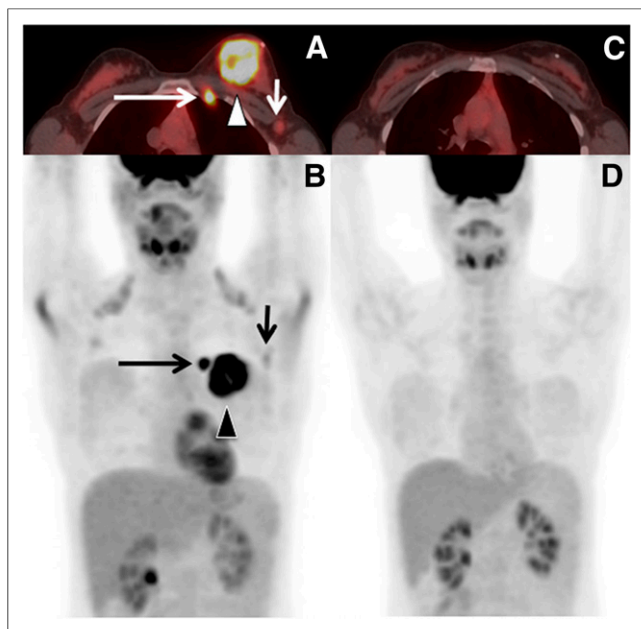

FIGURE 4. A 38-y-old breast cancer patient with internal mammary nodal metastasis detected by ¹⁸F-FDG PET/CT and verified by imaging follow-up. Axial PET/CT (A) and maximum-intensity-projection PET images (B) demonstrate known primary left breast cancer (arrowheads), known left axillary node (short arrows), and previously unknown left internal mammary node (long arrows). Axial PET/CT (C) and maximum-intensity-projection PET images (D) following 5 mo of neoadjuvant chemotherapy demonstrated complete resolution of all ¹⁸F-FDG-avid lesions. Findings on imaging follow-up were considered validation of extraaxillary nodal metastasis.

Other studies have reported false-positive distant metastases on PET/CT in 6% of patients (13/225) (15). There were no known false-positive distant metastases in our PET/CT cohort.

Many studies have pointed to the advantage of PET/CT over conventional imaging modalities in detecting extraaxillary regional lymph nodal involvement, including infraclavicular, supraclavicular, and internal mammary nodes (3,13,17–20). Detection of such disease involvement may upstage patients to stage III, impacts prognosis, and may modify the patient’s initial treatment regimen to include, for example, resection of infraclavicular nodes or radiotherapy to extraaxillary nodes (21). In this study, extraaxillary regional metastases were found in 15 (11%) of 134 patients.

Given the high accuracy of physical examination and conventional regional breast imaging modalities (mammography, ultrasound, and MR imaging) for staging of the primary tumor, as well as the high accuracy of sentinel node biopsy for staging of the clinically negative axilla, PET/CT plays a minor role in the assessment of the primary breast cancer and axillary nodal metastases (17,18,20,22). The impact of PET/CT on the primary breast cancer and axillary nodal staging was therefore not the focus of this study.

Some groups have suggested that young age is only a surrogate for an aggressive tumor subtype (23). In our study, no significant difference could be identified in the rate of upstaging between subgroups based on race, tumor grade, or receptor phenotype, although the statistical power for these comparisons was limited.

¹⁸F-FDG PET/CT may detect unsuspected synchronous malignancies, unrelated to the known primary (24,25). The 4% rate of total synchronous malignancies and 1% rate of relevant life-threatening synchronous malignancies in this study are slightly lower than in prior reports, likely because of younger patient population in the current study (24,25).

Because of the retrospective nature of the study, we were not able to evaluate the percentage of cases with modifications in clinical management. In a prospective study, Groheux et al. report detection of additional locoregional involved lymph nodes and distant metastases in 7 (18%) of 39 breast cancer patients and a modification of treatment in 5 (71%) of these cases (6). Another prospective study compared PET/CT and ultrasound for regional staging in 60 patients with invasive breast cancers larger than 3 cm or positive lymph nodes (26). All known extraaxillary lymph node metastases in 17 patients were detected by PET/CT, and 10 (17%) were detected only by PET/CT. Detection of 7 of 10 (70%) led to a modification of treatment.

There are several limitations to our study. Selection bias could affect the rate of upstaging after PET/CT. We attempted to minimize selection bias by excluding all patients with prior equivocal findings on conventional imaging, patients with other suspicion for stage IV disease, and patients who had PET/CT performed at outside facilities before presentation to our hospital. In addition, to evaluate whether patients who underwent PET/CT differed systematically from patients who did not undergo PET/CT, we compared our PET/CT cohort with a cohort of patients who did not undergo a staging PET/CT but met all other inclusion criteria. The only statistically significant difference between these 2 groups was initial clinical stage, with patients undergoing PET/CT having higher clinical stages. This difference was expected, as stage is a dominant factor in determining which breast cancer patients are considered for PET/CT evaluation. Other than stage, there were no significant differences in patient characteristics, including, age, race, histology, tumor grade, and receptor phenotype.

Another limitation involves the histologic subtypes in our cohort: 92% of the patients had ductal malignancies. Thus, the applicability of our results to other histologic subtypes is limited.

Finally, whereas all 20 patients who were upstaged because of distant metastases were proven by histopathology, 6 of 8 patients upstaged because of extraaxillary lymph node metastases were not. Strict imaging criteria were used for extraaxillary nodal metastases without histologic proof; thus, we believe the likelihood for falsely upgraded cases is low.

CONCLUSION

Overall ¹⁸F-FDG PET/CT revealed stage IV disease in 10% of breast cancer patients younger than 40 y with clinical stage I and II breast cancers. In particular, 17% of women younger than 40 y with stage IIB disease were found to have distant metastases. Although current National Comprehensive Cancer Network breast cancer guidelines recommend against systemic staging with ¹⁸F-FDG PET/CT in women with stage II disease and recommend that use of the modality be considered optional for the work-up of stage III breast cancer, our data suggest that women younger than 40 y might benefit from PET/CT staging even at stage IIB. A prospective study, which minimizes selection bias, should verify these findings.

DISCLOSURE

The costs of publication of this article were defrayed in part by the payment of page charges. Therefore, and solely to indicate this fact, this article is hereby marked "advertisement" in accordance with 18 USC section 1734. We acknowledge the Susan G. Komen for the Cure Research grant KG110441 and the MSKCC Biostatistics Core (P30 CA008748) for financial support of this study. No other potential conflict of interest relevant to this article was reported.

ACKNOWLEDGMENTS

We thank both Jane Howard and Jonathan Wills for patient database assistance.

REFERENCES

- Theriault RL, Carlson RW, Allred C, et al. Breast cancer, version 3.2013: featured updates to the NCCN guidelines. *J Natl Compr Canc Netw*. 2013;11:753–760.
- Carkaci S, Macapinlac HA, Cristofanilli M, et al. Retrospective study of ¹⁸F-FDG PET/CT in the diagnosis of inflammatory breast cancer: preliminary data. *J Nucl Med*. 2009;50:231–238.
- Fuster D, Duch J, Paredes P, et al. Preoperative staging of large primary breast cancer with [¹⁸F]fluorodeoxyglucose positron emission tomography/computed tomography compared with conventional imaging procedures. *J Clin Oncol*. 2008;26:4746–4751.
- Alberini JL, Lerebours F, Wartski M, et al. ¹⁸F-fluorodeoxyglucose positron emission tomography/computed tomography (FDG-PET/CT) imaging in the staging and prognosis of inflammatory breast cancer. *Cancer*. 2009;115:5038–5047.
- Bernsdorf M, Berthelsen AK, Wielenga VT, et al. Preoperative PET/CT in early-stage breast cancer. *Ann Oncol*. 2012;23:2277–2282.
- Groheux D, Giacchetti S, Espie M, et al. The yield of ¹⁸F-FDG PET/CT in patients with clinical stage IIA, IIB, or IIIA breast cancer: a prospective study. *J Nucl Med*. 2011;52:1526–1534.
- Groheux D, Hindie E, Delord M, et al. Prognostic impact of ¹⁸F-FDG-PET-CT findings in clinical stage III and IIB breast cancer. *J Natl Cancer Inst*. 2012;104:1879–1887.
- Groves AM, Shastry M, Ben-Haim S, et al. Defining the role of PET-CT in staging early breast cancer. *Oncologist*. 2012;17:613–619.
- Gilardi L, Fumagalli L, Paganelli G. Preoperative PET/CT in early-stage breast cancer: is the TNM classification enough? *Ann Oncol*. 2013;24:852.
- Bernsdorf M. Reply to 'preoperative PET/CT in early-stage breast cancer: is the TNM classification enough?' *Ann Oncol*. 2013;24:852–853.
- Gnerlich JL, Deshpande AD, Jeffe DB, Sweet A, White N, Margenthaler JA. Elevated breast cancer mortality in women younger than age 40 years compared with older women is attributed to poorer survival in early-stage disease. *J Am Coll Surg*. 2009;208:341–347.
- Sidoni A, Cavaliere A, Bellezza G, Scheibel M, Bucciarelli E. Breast cancer in young women: clinicopathological features and biological specificity. *Breast*. 2003;12:247–250.
- Seo MJ, Lee JJ, Kim HO, et al. Detection of internal mammary lymph node metastasis with ¹⁸F-fluorodeoxyglucose positron emission tomography/computed tomography in patients with stage III breast cancer. *Eur J Nucl Med Mol Imaging*. 2014;41:438–445.
- Edge S, Byrd DR, Compton CC. *AJCC Cancer Staging Manual*. 7th ed. New York, NY: Springer; 2010.
- Niikura N, Costelloe CM, Madewell JE, et al. FDG-PET/CT compared with conventional imaging in the detection of distant metastases of primary breast cancer. *Oncologist*. 2011;16:1111–1119.
- Corbin KS, Hellman S, Weichselbaum RR. Extracranial oligometastases: a subset of metastases curable with stereotactic radiotherapy. *J Clin Oncol*. 2013;31:1384–1390.
- Cermik TF, Mavi A, Basu S, Alavi A. Impact of FDG PET on the preoperative staging of newly diagnosed breast cancer. *Eur J Nucl Med Mol Imaging*. 2008;35:475–483.
- Groheux D, Hindie E, Rubello D, et al. Should FDG PET/CT be used for the initial staging of breast cancer? *Eur J Nucl Med Mol Imaging*. 2009;36:1539–1542.
- Groheux D, Moretti JL, Baillet G, et al. Effect of ¹⁸F-FDG PET/CT imaging in patients with clinical stage II and III breast cancer. *Int J Radiat Oncol Biol Phys*. 2008;71:695–704.
- Veronesi U, De Cicco C, Galimberti VE, et al. A comparative study on the value of FDG-PET and sentinel node biopsy to identify occult axillary metastases. *Ann Oncol*. 2007;18:473–478.
- Brito RA, Valero V, Buzdar AU, et al. Long-term results of combined-modality therapy for locally advanced breast cancer with ipsilateral supraclavicular metastases: The University of Texas M.D. Anderson Cancer Center experience. *J Clin Oncol*. 2001;19:628–633.
- Wahl RL, Siegel BA, Coleman RE, Gatsonis CG. Prospective multicenter study of axillary nodal staging by positron emission tomography in breast cancer: a report of the staging breast cancer with PET Study Group. *J Clin Oncol*. 2004;22:277–285.
- Anders CK, Fan C, Parker JS, et al. Breast carcinomas arising at a young age: unique biology or a surrogate for aggressive intrinsic subtypes? *J Clin Oncol*. 2011;29:e18–e20.
- Agress H, Cooper BZ. Detection of clinically unexpected malignant and premalignant tumors with whole-body FDG PET: histopathologic comparison. *Radiology*. 2004;230:417–422.
- Sebro R, Aparici CM, Pampaloni MH. Frequency and clinical implications of incidental new primary cancers detected on true whole-body ¹⁸F-FDG PET/CT studies. *Nucl Med Commun*. 2013;34:333–339.
- Aukema TS, Straver ME, Peeters MJ, et al. Detection of extra-axillary lymph node involvement with FDG PET/CT in patients with stage II-III breast cancer. *Eur J Cancer*. 2010;46:3205–3210.