
Evaluation of ^{18}F -FDG PET and MRI Associations in Pediatric Diffuse Intrinsic Brain Stem Glioma: A Report from the Pediatric Brain Tumor Consortium

Katherine A. Zukotynski^{1,2}, Frederic H. Fahey^{2,3}, Mehmet Kocak⁴, Abass Alavi⁵, Terence Z. Wong⁶, S. Ted Treves^{2,3}, Barry L. Shulkin⁷, Daphne A. Haas-Kogan⁸, Jeffrey R. Geyer⁹, Sridhar Vajapeyam^{2,3}, James M. Boyett⁴, Larry E. Kun⁷, and Tina Young Poussaint^{2,3}

¹Department of Imaging, Dana-Farber Cancer Institute, Boston, Massachusetts; ²Department of Radiology, Harvard Medical School, Boston, Massachusetts; ³Department of Radiology, Children's Hospital Boston, Boston, Massachusetts; ⁴Department of Biostatistics, St. Jude Children's Research Hospital, Memphis, Tennessee; ⁵Department of Radiology, University of Pennsylvania, Philadelphia, Pennsylvania; ⁶Department of Radiology, Duke University Medical Center, Durham, North Carolina; ⁷Department of Radiological Sciences, St. Jude Children's Research Hospital, Memphis, Tennessee; ⁸Department of Radiation Oncology, University of California at San Francisco, San Francisco, California; and ⁹Department of Hematology/Oncology, Children's Hospital and Regional Medical Center, Seattle, Washington

The purpose of this study was to assess ^{18}F -FDG uptake in children with a newly diagnosed diffuse intrinsic brain stem glioma (BSG) and to investigate associations with progression-free survival (PFS), overall survival (OS), and MRI indices.

Methods: Two Pediatric Brain Tumor Consortium (PBTC) therapeutic trials in children with newly diagnosed BSG were designed to test radiation therapy combined with molecularly targeted agents (PBTC-007: phase I/II study of gefitinib; PBTC-014: phase I/II study of tipifarnib). Baseline brain ^{18}F -FDG PET scans were obtained in 40 children in these trials. Images were evaluated by consensus between 2 PET experts for intensity and uniformity of tracer uptake. Associations of ^{18}F -FDG uptake intensity and uniformity with both PFS and OS, as well as associations with tumor MRI indices at baseline (tumor volume on fluid-attenuated inversion recovery, baseline intratumoral enhancement, diffusion and perfusion values), were evaluated.

Results: In most of the children, BSG ^{18}F -FDG uptake was less than gray-matter uptake. Survival was poor, irrespective of intensity of ^{18}F -FDG uptake, with no association between intensity of ^{18}F -FDG uptake and PFS or OS. However, hyperintense ^{18}F -FDG uptake in the tumor, compared with gray matter, suggested poorer survival rates. Patients with ^{18}F -FDG uptake in 50% or more of the tumor had shorter PFS and OS than did patients with ^{18}F -FDG uptake in less than 50% of the tumor. There was some evidence that tumors with higher ^{18}F -FDG uptake were more likely to show enhancement, and when the diffusion ratio was lower, the uniformity of ^{18}F -FDG uptake appeared higher. **Conclusion:** Children with BSG for which ^{18}F -FDG uptake involves at least half the tumor appear to have poorer survival than children with uptake in less than 50% of the tumor. A larger independent study is needed to verify this hypothesis. Intense tracer uptake in the tumors, compared with

gray matter, suggests decreased survival. Higher ^{18}F -FDG uptake within the tumor was associated with enhancement on MR images. Increased tumor cellularity as reflected by restricted MRI diffusion may be associated with increased ^{18}F -FDG uniformity throughout the tumor.

Key Words: pediatric; brain stem glioma; ^{18}F -FDG PET; MRI; diffusion; enhancement; perfusion; brain tumor

J Nucl Med 2011; 52:188–195

DOI: 10.2967/jnumed.110.081463

Brain stem tumors account for 10%–20% of intracranial tumors in children (1,2). The most common is the diffuse intrinsic brain stem glioma (BSG), usually a fibrillary (World Health Organization [WHO] grade 2) or malignant (WHO grade 3 or 4) astrocytoma involving the pons (3,4). Standard MRI has high diagnostic sensitivity when a T2-weighted hyperintense tumor expands and diffusely infiltrates the pons (4) but is limited in assessing tumor metabolic activity (5–7). Biopsies are not routinely performed because of potential morbidity, limiting correlations among tumor grade and outcome. Radiation therapy is the standard treatment, with improved neurologic function, but median progression-free survival (PFS) remains less than 6 mo, and median overall survival (OS) is approximately 10 mo (8). Investigations of molecular signaling agents have yet to improve the dismal prognosis (9–14).

PET using ^{18}F -labeled FDG fused with MRI can demonstrate metabolically active disease (15) and can be helpful in diagnosing and following up children with brain stem gliomas (16). The intensity of ^{18}F -FDG uptake in adults with brain tumors may reflect malignancy grade and predict survival (17–20). Preliminary data indicate that ^{18}F -FDG uptake in children may be associated with malignancy

Received Jul. 20, 2010; revision accepted Nov. 18, 2010.

For correspondence or reprints contact: Tina Young Poussaint, Department of Radiology, Children's Hospital Boston, 300 Longwood Ave., Boston, MA 02115.

E-mail: tina.poussaint@childrens.harvard.edu

COPYRIGHT © 2011 by the Society of Nuclear Medicine, Inc.

grade and add prognostic information in BSG (21,22) and related brain tumors (23,24).

The aim of this study was to assess the prognostic value of baseline intensity and uniformity of ^{18}F -FDG uptake in a large series of children with newly diagnosed BSG and to investigate associations among ^{18}F -FDG uptake, PFS and OS, and baseline MRI indices of tumor volume, enhancement, diffusion, and perfusion.

MATERIALS AND METHODS

Study Description

The institutional review boards of the Pediatric Brain Tumor Consortium (PBTC) approved the studies before patient enrollment; continuing approval was maintained throughout the studies. Patients or legal guardians gave written informed consent; assent was obtained as appropriate. The 2 clinical trials of children with newly diagnosed BSGs were designed to investigate the efficacy of concurrent radiation therapy with molecular targeting agents. PBTC-007 was a phase I/II study of gefitinib (ZD1839, Iressa; AstraZeneca); PBTC-014 was a phase I/II study of tipifarnib (R115777, Zarnestra; Johnson and Johnson Pharmaceutical Research and Development). Analyses in this report are restricted to the baseline PET and MRI studies. Images were acquired at participating institutions and electronically transferred to the PBTC Operations and Biostatistics Center and, after deidentification, to the PBTC Neuroimaging Center (NIC) for analysis (25). Investigators at the NIC were unaware of patient outcome at the time of image evaluation.

MR Image Acquisition

Standard MR images were acquired at each institution using a 1.5-T scanner with axial fluid-attenuated inversion recovery (FLAIR), axial T2-weighting, axial diffusion, axial T2*-weighted perfusion, and axial T1-weighted postgadolinium imaging. Baseline MRI was performed within 2 wk before treatment. FLAIR images were obtained with 4-mm contiguous slice thickness using the following sequence: repetition time (TR)/inversion time/echo time (TE), 10,000/2,200/162. Axial T2-weighted fast spin-echo (FSE) images were obtained with the following sequence: TR/effective echo time, 4,000–6,000/80–100; echo train length, 10–16; receiver bandwidth, ± 16 kHz; field of view, 18–24 cm; slice thickness/gap, 4/0 mm interleaved; number of excitations, 2; matrix, 256×192 ; flow compensation option; and frequency in the anterior–posterior direction. Diffusion images were obtained using a single-shot echoplanar spin-echo sequence (TR/TE, 2,000/80; matrix, 128×128 ; b-factor, 5/1,000 s/mm^2 ; 3 directions (x,y,z) for trace imaging; receiver bandwidth, ± 64 kHz; frequency in the R/L direction; and slice thickness/gap, 4/0 mm. Perfusion imaging consisted of axial echoplanar imaging; gradient echo mode; single shot; matrix, 128×128 ; TR/TE, 1,500/45–60; field of view, 18–24 cm; number of excitations, 1; slice thickness, 4/0 mm; frequency in the R/L direction; and 45–60 phases, 10 phases before bolus injection of gadolinium diethylenetriamine pentaacetic acid (0.1 mmol/kg). Postgadolinium axial T1-weighted spin-echo images were 4-mm contiguous slices of the whole head using a TR of 500–700 ms and a minimum full TE.

PET Acquisition and Reconstruction

^{18}F -FDG was available across all PBTC institutions. Because the PET scans were acquired in a multicenter consortium on a variety of scanners (Advance NXI [GE Healthcare], Discovery

LS [GE Healthcare], Discovery STE [GE Healthcare], G-PET [Philips], HR+ [Siemens], and HiRez Bioscan [Siemens]) with specified spatial resolutions of 4.0–5.0 mm, considering the filtering as a consequence of the reconstruction algorithms, the spatial resolution was in the 7- to 10-mm range.

The consistency of the PET data was maintained by adherence to a standard quality assurance program, with daily blank scans and quarterly normalization, calibration, and preventive maintenance. Two phantoms were imaged at each site to ensure consistent quantitation, as previously described (24,26). Baseline ^{18}F -FDG PET scans of the brain were acquired on all subjects within 2 wk before therapy. Patients fasted for 4 h before PET. The baseline brain PET scan was acquired in 3-dimensional mode for 10 min, 40–60 min after the intravenous administration of ^{18}F -FDG (5.55 MBq/kg) (minimum dose, 18 MBq; maximum dose, 370 MBq). Attenuation correction was performed using either a 3-min segmented transmission scan with $^{68}\text{Ge}/^{68}\text{Ga}$ rods or a CT-based approach, depending on whether the scanner was a PET or PET/CT scanner, respectively. The acquired data were reconstructed using Fourier rebinning, followed by a 2-dimensional (2D) ordered-subset expectation maximum reconstruction algorithm.

Image Registration

Fused PET/MR images were obtained using a workstation (Hermes Medical Solutions) and a mutual-information approach, with the PET data resampled along the planes of the MR image. This method provides excellent results, with median errors on fused images of less than 2 mm (27). For each case, the quality of the image registration was assessed subjectively and was based on alignment of the cortical surface and gray matter.

Image Analysis

Anatomic tumor extent was evaluated by a pediatric neuro-radiologist using axial T1-weighted postcontrast, FLAIR, and T2-weighted MR images. Diffusion images and regions of interest (ROIs) were analyzed using ImageJ (U.S. National Institutes of Health). From the apparent diffusion coefficient (ADC) map, an ROI (3–5 mm in diameter) within the solid part of the tumor was determined using the T1-weighted, FLAIR, T2-weighted, and postgadolinium T1-weighted sequences as reference. In turn, the mean ADC of the ROI was divided by the mean ADC value from an ROI in the normal frontal white matter to obtain the normalized ADC value within the tumor. The perfusion images were transferred to an UltraSPARC II workstation (Sun Microsystems); relative cerebral blood volume (rCBV) maps were generated from the dynamic susceptibility-weighted perfusion MRI data. ROIs (3–5 mm in diameter) were placed in the highest regions of perfusion in the tumor from the generated rCBV maps; the mean rCBV of the tumor ROI was divided by the mean rCBV of an ROI obtained from the frontal white matter to get a normalized tumor rCBV value.

All PET and fused PET/MR images were evaluated by a pediatric neuroradiologist and nuclear medicine physicist for intensity and uniformity of tracer uptake in the tumor. Intensity was graded on a 5-point scale (1, no uptake; 2, uptake similar to normal white matter; 3, uptake between normal white and gray matter; 4, uptake similar to normal gray matter; and 5, uptake greater than normal gray matter). Uniformity was defined as the percentage of the tumor (as delineated on the FLAIR MR image) demonstrating ^{18}F -FDG uptake and was graded on a 4-point scale (0, <25%; 1, 25%–50%; 2, 51%–75%; and 3, >75%). Uniformity was determined by visual estimation from the corresponding multiplanar MR and PET images through the tumor. For cases with

FIGURE 1. Illustrative examples of grading scheme for intensity and uniformity of ^{18}F -FDG PET uptake by BSG. (A) 12-y-old girl with intensity of BSG ^{18}F -FDG uptake between normal white and gray matter; percentage of tumor demonstrates ^{18}F -FDG uptake less than 25% (as demonstrated on FLAIR MR image marked with red ROI), PFS of 258 d, and OS of 348 d. (B) 7-y-old boy with intensity of BSG ^{18}F -FDG uptake greater than normal gray matter; percentage of tumor demonstrates ^{18}F -FDG uptake greater than 75% (as demonstrated on FLAIR MR image marked with red ROI), PFS of 169 d, and OS of 196 d.



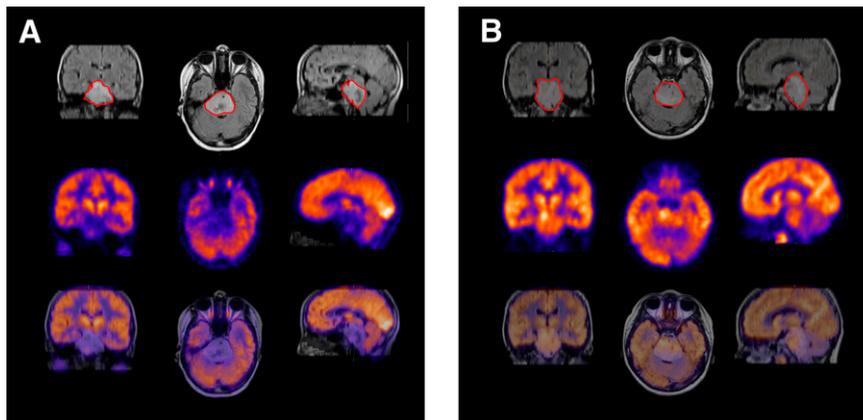

negligible ^{18}F -FDG uptake in the tumor, uniformity was grade 0. Figure 1 illustrates the grading scheme for intensity and uniformity of tracer uptake. 2D image analysis was also performed. The axial image through the tumor containing the maximum activity per pixel (highest ^{18}F -FDG uptake) was identified, and a 2D ROI was manually drawn using the ^{18}F -FDG definition of the tumor. Because of the wide range of uptake in these tumors, a set threshold could not be used; ROIs were defined subjectively. Because the PET data analyzed in this study were from a multicenter trial, they were transmitted by the different centers to the NIC in a variety of formats, with pixel values represented as either raw counts, activity concentration (in Bq/mL), or standardized uptake value. To standardize the ROI values, they were normalized by values obtained in a comparison region, as previously reported (24). A slice at the level of the thalamus and basal ganglia was chosen, and an ROI in the temporoparietal region was used for normal-gray-matter values. The mean and maximum pixel values within the tumor ROI were normalized by those for normal gray matter and normal white matter to provide ratios of tumor to gray matter and tumor to white matter.

Statistical Analysis

Cox proportional hazards models were used to investigate possible associations of PET variables with PFS and OS distributions. Subjects were followed for up to 3 y from the time of enrollment. PFS was measured from treatment start date to the earliest of date of progression or death; similarly, OS was measured from treatment start date until date of death. Patients who did not experience an event for PFS or OS were censored at their last follow-up date. Because Cox proportional hazards models are known to produce spurious results if fewer than 10 events per covariate are available, associations with PFS and OS were explored only when at least 9 events were available for a given neuroimaging variable for the univariable Cox models.

Log-rank and χ^2 tests were used when statistically appropriate. An ordinal logistic regression model was used to evaluate the association of subjective BSG ^{18}F -FDG uptake intensity and uniformity grading with 2D continuous PET variables. Linear-by-linear association tests were used to explore the associations of baseline ^{18}F -FDG uptake and uniformity with baseline tumor volume on FLAIR/T2-weighted imaging, baseline diffusion values, and baseline tumor perfusion values. The Exact Cochran–Armitage trend test was used to examine ^{18}F -FDG uptake versus volume of tumor enhancement.

Because reported P values are not adjusted for multiplicity, the usual 0.05 level cannot be used to determine statistical significance; therefore, each P value reported must be considered in light of the multiplicity-adjusted significance level of 0.00076.

RESULTS

One hundred six children were enrolled in the PBTC-007 phase I/II and PBTC-014 phase I/II studies. Of these, 40 children (38%; age, 3.4–18.7 y; 26 girls and 14 boys) underwent both baseline brain ^{18}F -FDG PET and MRI. Twenty-three children were enrolled in PBTC-007 phase I/II (9 in phase I and 14 in phase II) and 17 in PBTC-014 phase I/II (6 in phase I and 11 in phase II).

The 12-mo PFS rates (\pm SE) were $15.0\% \pm 5.2\%$ and $12.1\% \pm 3.8\%$, respectively, for patients with and without baseline PET scans; 12-mo OS rates (\pm SE) were $49.0\% \pm 7.8\%$ and $42.5\% \pm 6.0\%$, respectively, for patients with and without baseline PET scans. There was no evidence that the subset of children with baseline PET was biased with respect to PFS distribution ($P = 0.52$) or OS distribution ($P = 0.52$) (Fig. 2).

Table 1 shows the 1-y PFS and OS estimates corresponding to the intensity of ^{18}F -FDG uptake on the baseline PET. In 33 of the 40 children evaluated (83%), ^{18}F -FDG uptake was less than normal-gray-matter uptake. The current data show no association between intensity of ^{18}F -FDG uptake, PFS ($P = 0.36$), or OS ($P = 0.48$) (Fig. 3).

Table 2 shows the 1-y PFS and OS rates (\pm SE) corresponding to the uniformity of BSG ^{18}F -FDG uptake. ^{18}F -FDG uptake was seen in more than half the tumors in 17 of the 40 children (43%). When more than 50% of the tumor was ^{18}F -FDG-avid, PFS and OS appeared to be decreased (Fig. 4). One-year PFS (\pm SE) estimates were $21.7\% \pm 7.9\%$ and $5.9\% \pm 4.0\%$, respectively, for patients with less than 50% ^{18}F -FDG-avid tumor versus those with 50% or more ^{18}F -FDG-avid tumor (exact log-rank test, $P = 0.031$). One-year OS (\pm SE) estimates were $54.9\% \pm 10.2\%$ and $41.2\% \pm 11.2\%$, respectively (exact log-rank test, $P = 0.086$). There was some evidence of a positive linear association between intensity of ^{18}F -FDG uptake and uni-

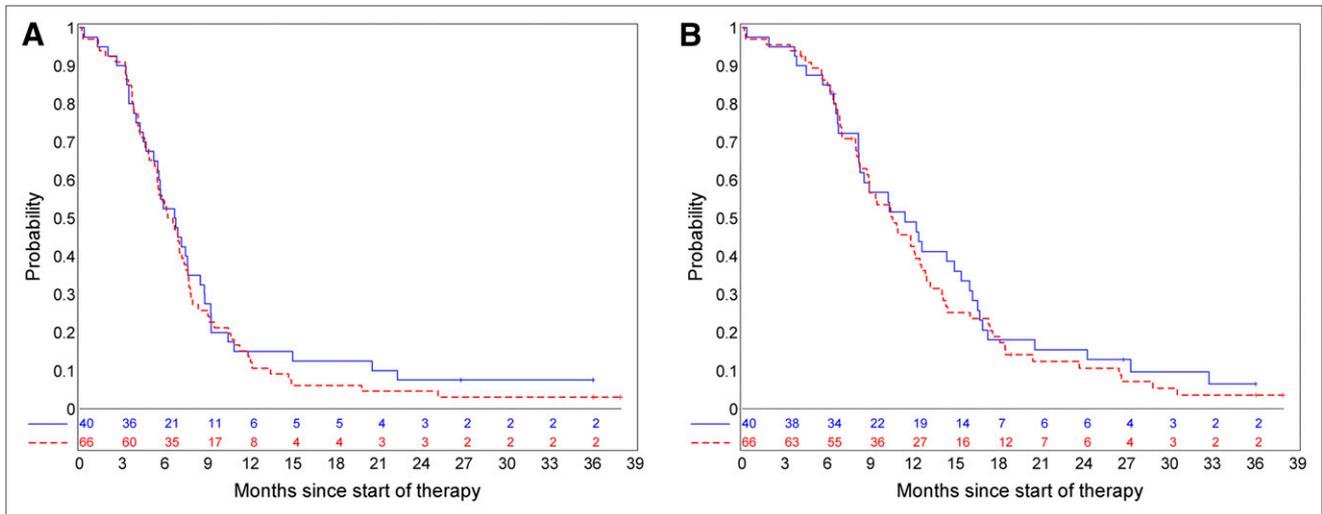

FIGURE 2. PFS rate (A) and OS rate (B) for patients with baseline PET (blue solid line) vs. patients without baseline PET (red dashed line). There was no evidence that subset of children for whom baseline PET was available was biased with respect to PFS ($P = 0.52$) or OS distributions ($P = 0.52$).

formity of ^{18}F -FDG uptake (Table 3), with a linear-linear association test P value of 0.0003, suggesting that as tumor ^{18}F -FDG uptake increases, compared with uptake in normal tissue, the proportion of ^{18}F -FDG-avid tumor also increases.

Continuous PET variables were not found to be associated with PFS. Although not significant on the basis of the multiplicity-adjusted significance level, the available data showed some evidence in this exploratory analysis that all continuous PET scans suggest associations with OS (Table 4). Patients with higher ^{18}F -FDG uptake values in tumors than in comparative tissues (gray matter, white matter, or entire brain) seemed to have earlier death on average.

There is some evidence of an association between 2D continuous PET variables and intensity of ^{18}F -FDG uptake. Specifically, for higher values of continuous PET variables the odds of being in a higher ^{18}F -FDG uptake intensity grade were increased (Fig. 5A). In particular, a higher ratio of tumor ^{18}F -FDG uptake to gray matter uptake was asso-

ciated with a higher ^{18}F -FDG uptake intensity grade ($P \leq 0.001$). There was some evidence of association between 2D continuous PET variables and uniformity of ^{18}F -FDG uptake, although this association was not as strong (Fig. 5B). For example, a higher ratio of tumor ^{18}F -FDG uptake to gray matter uptake was associated with a higher BSG ^{18}F -FDG uptake uniformity grade ($P = 0.03$). There was no trend in association between intensity of ^{18}F -FDG uptake on the baseline PET image with tumor size on the MR image, perfusion ratio, or diffusion ratio. There was no trend in association between uniformity of ^{18}F -FDG uptake on the baseline PET image with tumor size on the MR image or perfusion ratio. However, there was some evi-

TABLE 1
One-Year PFS and OS by ^{18}F -FDG Uptake

Baseline ^{18}F -FDG uptake	<i>n</i>	1-y PFS \pm SE	1-y OS \pm SE
<White matter (no further data)	6	15.2% \pm 5.7%	53.4% \pm 8.6%
=White matter	4		
>White matter	23		
< gray matter			
=Gray matter	1	14.3% \pm 9.4%	28.6% \pm 13.9%
>Gray matter	6		

Patients with ^{18}F -FDG uptake similar to or greater in tumor than in gray matter were compared with the others (Fig. 3).

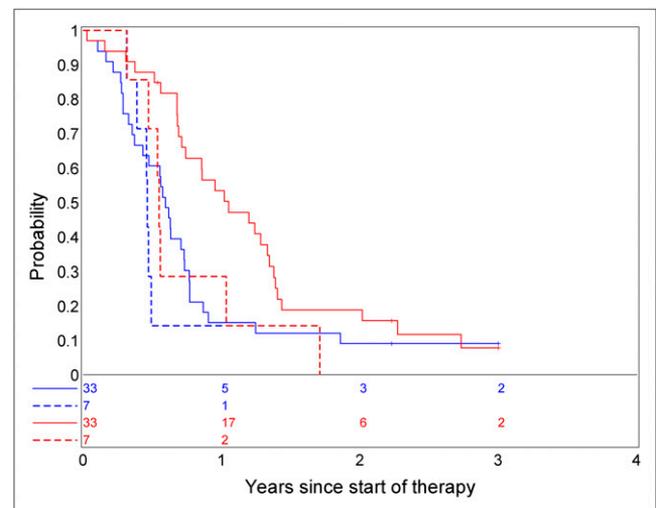

FIGURE 3. Association of intensity of BSG ^{18}F -FDG uptake with PFS (blue lines) and OS (red lines). Dashed lines represent patients with ^{18}F -FDG uptake in tumor similar to or greater than gray matter and solid lines represent others. There was no association between intensity of BSG ^{18}F -FDG uptake, PFS ($P = 0.36$), or OS ($P = 0.48$).

TABLE 2

One-Year PFS and OS by Uniformity of ¹⁸F-FDG Uptake

Baseline uniformity (percentage of tumor with ¹⁸ F-FDG uptake)	n	1-y PFS ± SE	1-y OS ± SE
<25%	16	21.7% ± 7.9%	54.9% ± 10.2%
25%–50%	7		
51%–75%	4	5.9% ± 4.0%	41.2% ± 11.2%
76%–100%	13		

Patients with more than 50% ¹⁸F-FDG uptake in tumor were compared with the others (Fig. 4).

dence that uniformity of ¹⁸F-FDG uptake was associated with the tumor diffusion ratio (Fig. 6). Specifically, the diffusion ratio was lower on average for higher levels of uniformity ($P = 0.025$). There was also some evidence that for higher ¹⁸F-FDG uptake, enhancement was more likely to be observed in the tumor (Table 5; Exact Cochran–Armitage trend test, $P = 0.032$). When only those tumors that had enhancement at baseline were considered, there was no association with ¹⁸F-FDG uptake (linear-to-linear association test, $P = 0.40$).

DISCUSSION

Clinical trials of children with newly diagnosed BSGs have been designed in the PBTC to investigate combinations of radiation therapy with investigational chemotherapeutic agents. In particular, trials PBTC-007 and PBTC-014 were designed to study the efficacy of concurrent radiation therapy with the molecularly targeted agents gefitinib and tipifarnib, respectively. Gefitinib is a selective inhibitor of epidermal

growth factor receptor, a protein that may be overexpressed in neoplastic disease, leading to the activation of the Ras signal transduction cascade and uncontrolled cell proliferation. Tipifarnib is a farnesyltransferase inhibitor that may also affect the Ras signal transduction cascade and therefore cell proliferation.

MRI is often diagnostic in BSG, anatomically defining tumor extent, and serially used to assess response and status during and after therapy. However, precise tumor metabolic evaluation on standard MR images is limited. Several studies in adults have suggested that functional imaging with ¹⁸F-FDG PET complements anatomic MRI in the evaluation of brain tumors by identifying metabolically active disease. DiChiro et al. suggested that the intensity of ¹⁸F-FDG uptake was associated with the malignant tumor grade (17) and that intensely ¹⁸F-FDG-avid disease reflected high-grade disease and decreased patient survival (18). Results have varied regarding the association between ¹⁸F-FDG uptake intensity and prognosis. De Witte et al. concluded that in adults with a low-grade glioma, increased tracer uptake suggested a poor survival (28). This group later showed that in adults with a high-grade glioma, ¹⁸F-FDG uptake was not an independent predictor for prognosis (29). The results of adult studies may not be applicable to the pediatric population. Ultimately, PET appears to provide a helpful noninvasive tool for the evaluation of brain tumor metabolic activity (19,30–32).

Recently, studies have suggested that PET may be useful for the evaluation of children with BSGs. Kwon et al. reported ¹⁸F-FDG PET uptake in 12 children, with the suggestion that hypermetabolic tumors were more likely to reflect a glioblastoma, as opposed to little or no ¹⁸F-FDG uptake, which was more likely to reflect anaplastic astrocytomas or low-grade astrocytomas (21). Pirotte et al. reported 20 children with newly diagnosed BSG, all of whom had

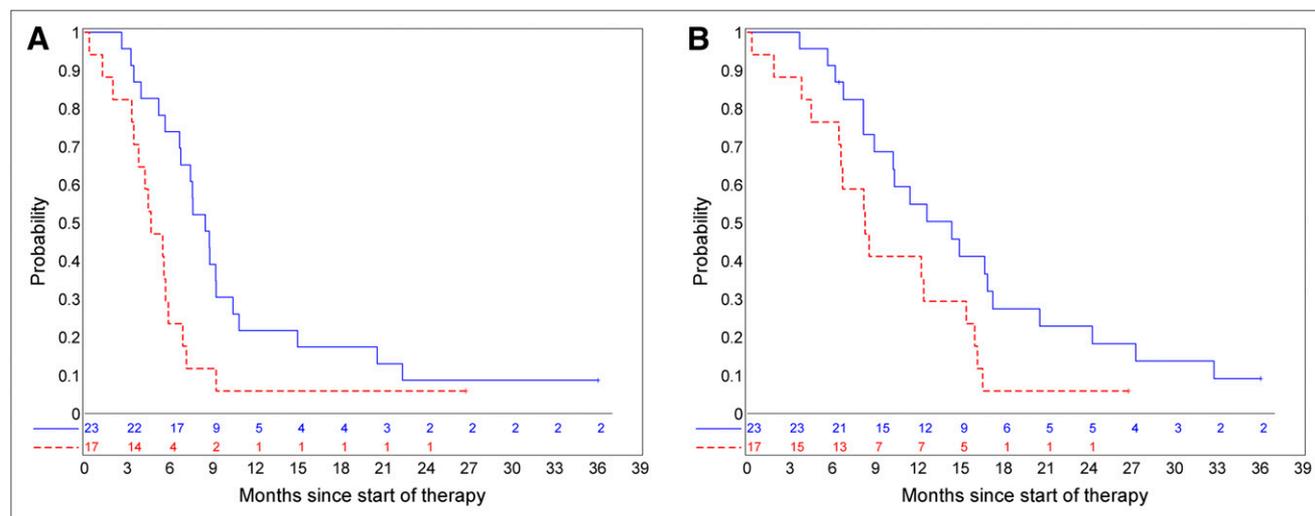

FIGURE 4. Association of uniformity of BSG ¹⁸F-FDG uptake with PFS (A) ($P = 0.031$) and OS (B) (0.086), suggesting that patients with less than 50% of tumor with ¹⁸F-FDG uptake have more favorable PFS. ¹⁸F-FDG uptake greater than 50% of tumor is red line; ¹⁸F-FDG uptake 50% or less is blue line.

TABLE 3
Comparison of ¹⁸F-FDG Uptake with Uniformity

Baseline uniformity (percentage of tumor with ¹⁸ F-FDG uptake)	Baseline ¹⁸ F-FDG uptake					All patients
	No ¹⁸ F-FDG uptake	~White matter	>White matter but <gray matter	~Gray matter	>Gray matter	
<25%	6	1	8	1	—	16
25%–50%	—	2	4	—	1	7
51%–75%	—	1	3	—	—	4
76%–100%	—	—	8	—	5	13
All patients	6	4	23	1	6	40

Linear-linear association test suggests positive linear relationship ($P = 0.0003$).

PET-guided stereotactic biopsy, indicating that PET guidance improved the diagnostic yield of stereotactic biopsy sampling and that PET data might carry prognostic value (22). All tumors with high ¹⁸F-FDG uptake were malignant and associated with a shorter survival time than tumors with absent or moderate ¹⁸F-FDG uptake (22). Williams et al. suggested that 3D maximum and mean tumor ¹⁸F-FDG uptake were associated with PFS in pediatric supratentorial anaplastic astrocytomas when using 3D PET analysis techniques (24).

In our evaluation, there was no evidence of association between the intensity of ¹⁸F-FDG uptake and PFS or OS, when evaluated objectively (Fig. 3). Less than 20% of children survived progression-free 12 mo into the trial, and less than 20% were alive at 24 mo (Fig. 2). The OS was slightly lower for children with intense ¹⁸F-FDG uptake (Fig. 3). The techniques used showed evidence of an association between 2D continuous PET variables and subjective measures of intensity or uniformity of ¹⁸F-FDG uptake.

There was a suggestion that in tumors with metabolic activity in greater than 50% of the tumor volume, PFS and OS showed an apparent inferiority (Fig. 4). In addition,

both higher maximum tumor-to-gray matter ratios and higher mean tumor-to-gray matter ratios appeared to be associated with decreased survival (Table 4). This may mean that more intense tracer uptake in the tumor than in normal gray matter suggests decreased survival. A larger study is needed to prospectively verify this hypothesis.

We compared MRI and PET and found that BSG ¹⁸F-FDG uniformity was associated with tumor diffusion ratio values (Fig. 6). Specifically, when the diffusion value was lower, the uniformity of ¹⁸F-FDG uptake was higher, suggesting that increased tumor cellularity likely represents a greater number of viable tumor cells and higher ¹⁸F-FDG uptake throughout the tumor. Indeed, data reported by Palumbo et al. on 15 adults with metastatic brain lesions suggested that hypercellular tumors may have increased impedance to water diffusion, resulting in low ADC and high ¹⁸F-FDG uptake (33). Holodny et al. reported 21 adults with pathologically proven glial tumors of the brain and found that ADC maps appear to provide unique information that may be analogous to ¹⁸F-FDG PET, with increased ¹⁸F-FDG uptake corresponding to lower ADC values (34).

TABLE 4
Cox Proportional Hazards Models Results for Associations of Continuous PET Variables with PFS and OS

Variable of interest	Survival type	<i>n</i>	No. of events	<i>P</i>	Hazard ratio	
Tumor-to-gray matter ratio	Mean	PFS	34	31	0.068	5.68
		OS	34	30	0.005	30.55
	Maximum	PFS	34	31	0.097	3.28
		OS	34	30	0.0034	11.67
Tumor-to-white matter ratio	Mean	PFS	34	31	0.27	1.62
		OS	34	30	0.056	2.49
	Maximum	PFS	34	31	0.15	1.64
		OS	34	30	0.023	2.28
Tumor-to-brain ratio	Mean	PFS	34	31	0.12	4.22
		OS	34	30	0.014	15.64
	Maximum	PFS	34	31	0.13	4.21
		OS	34	30	0.009	16.1

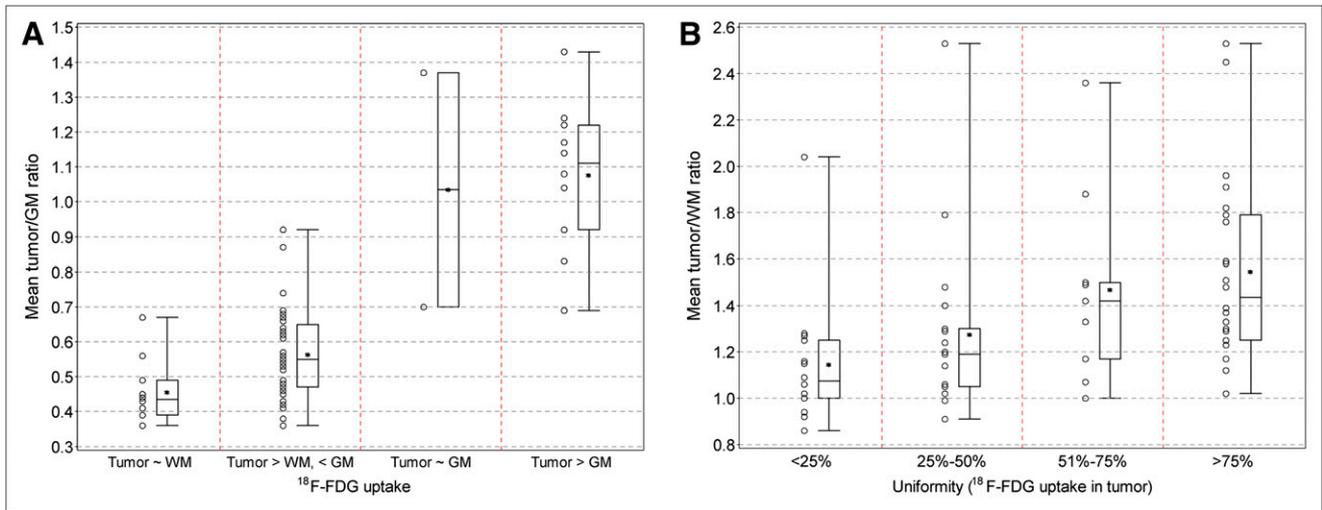

FIGURE 5. Association of 2D continuous PET variables and intensity (A) or uniformity (B) of BSG ^{18}F -FDG uptake. There was some evidence of association between 2D continuous PET variables and intensity or uniformity of BSG ^{18}F -FDG uptake ($P \leq 0.05$). GM = gray matter; WM = white matter.

Only a few diffuse intrinsic BSGs had intense ^{18}F -FDG uptake. Without a biopsy, the histologic milieu in children with a diffuse intrinsic BSG is unknown. However, these tumors at baseline often have increased diffusion likely reflecting a combination of tumor cellularity and vasogenic edema (35). In this study, the association between uniformity of ^{18}F -FDG uptake and diffusion suggests that those tumors with lower ^{18}F -FDG uptake have lower tumor cellularity at baseline.

Tumor size and perfusion were not associated with baseline ^{18}F -FDG uptake or uniformity. However, there was a suggestion that with higher ^{18}F -FDG uptake, tumor enhancement is more likely (Table 5), which may reflect more aggressive disease because most BSGs do not enhance (36).

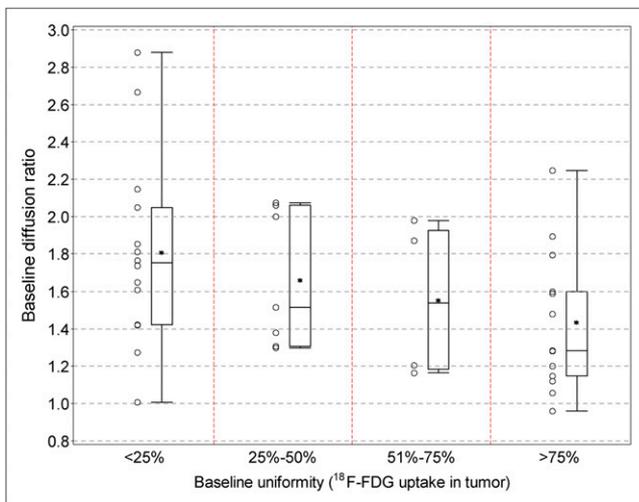

FIGURE 6. Association of uniformity of BSG ^{18}F -FDG uptake with tumor diffusion ratio. There is some evidence that as uniformity of BSG ^{18}F -FDG uptake increases, apparent diffusion coefficient decreases ($P = 0.025$), suggesting increasing cellularity in tumor corresponding to ^{18}F -FDG uptake.

The principal limitation of this study is the sample size. Only 40 subjects within the 2 protocol studies received baseline ^{18}F -FDG PET, making it difficult to draw significant inferences from this evaluation; the reported cohort is, however, larger than the cohorts in other published studies (21,22). All children in this study had poor survival. Consequently, small differences in survival reflected by changes in intensity or uniformity of ^{18}F -FDG uptake may have been difficult to appreciate statistically. Without biopsy, it is unknown whether these tumors represent a molecularly and pathologically heterogeneous group, which could also affect results. Future studies correlating PET with postmortem tissue sampling may be helpful but may be limited by possible changes in the tumor over time during treatment. Evaluation of a larger patient population is needed to establish the statistical significance of the parameters we have studied. Subsequent studies should also evaluate the relative difference between baseline and follow-up PET scans in the clinical evaluation of children with these brain tumors. Future studies may also investigate the use of PET radiopharmaceuticals besides ^{18}F -FDG, including ^{11}C -labeled methionine, ^{18}F F-3,4-dihydroxyphenylalanine, ^{18}F -labeled choline, and ^{18}F -fluorothymidine, which may theoretically provide better sensitivity for cellular proliferation.

CONCLUSION

Most children with BSG demonstrate tumor ^{18}F -FDG uptake that is less than uptake by the normal gray matter. Survival is poor, irrespective of the intensity of BSG ^{18}F -FDG uptake; there is no association between intensity of ^{18}F -FDG uptake, PFS, or OS. Our data suggest that intense tracer uptake may be seen in association with more uniform tracer uptake spread throughout the tumor and that intense tracer uptake in the tumor, compared with uptake in the normal gray matter, suggests decreased survival. When ^{18}F -FDG uptake is seen in at least half the tumor, PFS

TABLE 5
Comparison of Baseline PET BSG ¹⁸F-FDG Uptake with Tumor Enhancement on MRI

Tumor enhancement	Baseline ¹⁸ F-FDG uptake				
	<White matter ~White matter	>White matter but <gray matter [‡]	~Gray matter	>Gray matter	
Baseline tumor, gadolinium-negative	3	2	9	—	—
Baseline tumor, gadolinium-positive	3	2	11	1	6

and OS are subjectively shorter than when ¹⁸F-FDG is taken up in only a small portion of tumor.

Comparing MRI with PET, increased uniformity of ¹⁸F-FDG avidity may be associated with increased tumor cellularity. Further evaluation with more patients is needed to establish statistically significant associations that can provide prognostic information for clinical management.

ACKNOWLEDGMENTS

We acknowledge the other-site PET physicians, including Drs. Randall Hawkins (University of California, San Francisco), James Mountz (Children's Hospital of Pittsburgh), Satoshi Minoshima (Seattle Children's Hospital), David Earl-Graef (Children's National), Stewart Spies (Children's Memorial), and John Butman (National Institutes of Health). We acknowledge Cynthia Dubé for manuscript preparation. This work was supported in part by NIH grant U01 CA81457 for the Pediatric Brain Tumor Consortium (PBTC), the Pediatric Brain Tumor Consortium Foundation (PBTFCF), the Pediatric Brain Tumor Foundation of the United States (PBTFCF), and American Lebanese Syrian Associated Charities.

REFERENCES

- Farwell J, Dohrmann G, Flannery J. Central nervous system tumors in children. *Cancer*. 1977;40:3123–3132.
- Donaldson S, Laningham F, Fisher P. Advances toward and understanding of brainstem gliomas. *J Clin Oncol*. 2006;24:1266–1272.
- Freeman C, Farmer JP. Pediatric brain stem gliomas: a review. *Int J Radiat Oncol Biol Phys*. 1998;40:265–271.
- Castillo M. Intracranial tumor. In: *Neuroradiology*. New York, NY: Lippincott Williams & Wilkins; 2002:134–136.
- Jadvar H, Connolly L, Fahey F, Shulkin B. PET and PET/CT in pediatric oncology. *Semin Nucl Med*. 2007;37:316–331.
- Pirotte B, Acerbi F, Lubansu A, Goldman S, Brotchi J, Levivier M. PET imaging in the surgical management of pediatric brain tumors. *Childs Nerv Syst*. 2007;23:739–751.
- Patil S, Lorezo B, Lise B. Nuclear medicine in pediatric neurology and neurosurgery: epilepsy and brain tumors. *Semin Nucl Med*. 2007;37:357–381.
- Frazier JL, Lee J, Thomale UW, Noggle JC, Cohen KJ, Jallo GI. Treatment of diffuse intrinsic brainstem gliomas: failed approaches and future strategies. *J Neurosurg Pediatr*. 2009;3:259–269.
- Leblond P, Vinchon M, Bernier-Chastagner V, Chastagner P. Diffuse intrinsic brain stem glioma in children: current treatment and future directions. *Arch Pediatr*. 2010;17:159–165.
- Hargrave D, Bartels U, Bouffet E. Diffuse brainstem glioma in children: critical review of clinical trials. *Lancet Oncol*. 2006;7:241–248.
- Laigle-Donadey F, Doz F, Delattre JY. Brainstem gliomas in children and adults. *Curr Opin Oncol*. 2008;20:662–667.
- Piette C, Deprez M, Born J, et al. Management of diffuse glioma in children: a retrospective study of 27 cases and review of literature. *Acta Neurol Belg*. 2008;108:35–43.
- Jennings MT, Freeman ML, Murray MJ. Strategies in the treatment of diffuse pontine gliomas: the therapeutic role of hyperfractionated radiotherapy and chemotherapy. *J Neurooncol*. 1996;28:207–222.

- Massimino M, Spreafico F, Biassoni V, et al. Diffuse pontine gliomas in children: changing strategies, changing results? A mono-institutional 20-year experience. *J Neurooncol*. 2008;87:355–361.
- Treves ST, Chugani HT, Bourgeois BFD. Central nervous system. In: Treves ST, ed. *Pediatric Nuclear Medicine/PET*. 3rd ed. New York, NY: Springer; 2007:30–31.
- Bruggers C, Friedman H, Fuller G, et al. Comparison of serial PET and MRI scans in a pediatric patient with a brainstem glioma. *Med Pediatr Oncol*. 1993; 21:301–306.
- DiChiro G, DeLaPaz RL, Brooks RA, et al. Glucose utilization of cerebral gliomas measured by (¹⁸F) fluorodeoxyglucose and positron emission tomography. *Neurology*. 1982;32:1323–1329.
- Patronas NJ, Di Chiro G, Kufra C, et al. Prediction of survival in glioma patients by means of positron emission tomography. *J Neurosurg*. 1985;62:816–822.
- Padma MV, Said S, Jacobs M, et al. Prediction of pathology and survival by ¹⁸F-FDG PET in gliomas. *J Neurooncol*. 2003;64:227–237.
- Delbeke D, Meyerowitz C, Lapidus RL, et al. Optimal cutoff levels of F-18 fluorodeoxyglucose uptake in the differentiation of low-grade from high-grade brain tumors with PET. *Radiology*. 1995;195:47–52.
- Kwon J, Kim I, Cheon J, et al. Paediatric brainstem gliomas: MRI, ¹⁸F-FDG-PET and histological grading correlation. *Pediatr Radiol*. 2006;36:959–964.
- Pirotte B, Lubansu A, Massager N, Wikler D, Goldman S, Levivier M. Results of positron emission tomography guidance and reassessment of the utility of and indications for stereotactic biopsy in children with infiltrative brainstem tumors. *J Neurosurg*. 2007;107(5 suppl):392–399.
- Utraiainen M, Metsahonkala L, Salmi T, et al. Metabolic characterization of childhood brain tumors comparison of ¹⁸F-fluorodeoxyglucose and ¹¹C-methionine positron emission tomography. *Cancer*. 2002;95:1376–1386.
- Williams G, Fahey F, Treves ST, et al. Exploratory evaluation of two-dimensional and three-dimensional methods of ¹⁸F-FDG PET quantification in pediatric anaplastic astrocytoma: a report from the Pediatric Brain Tumor Consortium (PBTC). *Eur J Nucl Med Mol Imaging*. 2008;35:1651–1658.
- Poussaint TY, Philips PC, Vajapeyam S, et al. The Neuroimaging Center of the Pediatric Brain Tumor Consortium-collaborative neuroimaging in pediatric brain tumor research: a work in progress. *AJNR*. 2007;28:603–607.
- Fahey FH, Kinahan PE, Doot RK, Kocak M, Thurston H, Poussaint TY. Variability in PET quantitation within a multicenter consortium. *Med Phys*. 2010;37:3660–3666.
- West J, Fitzpatrick JM, Wang MY, et al. Comparison and evaluation of retrospective intermodality brain imaging registration techniques. *J Comput Assist Tomogr*. 1997;21:554–566.
- De Witte O, Levivier M, Violon P, et al. Prognostic value positron emission tomography with (¹⁸F) fluoro-2-deoxy-D-glucose in the low-grade glioma. *Neurosurgery*. 1996;39:470–476.
- De Witte O, Lefranc F, Levivier M, Salmon I, Brotchi J, Goldman S. ¹⁸F-FDG-PET as a prognostic factor in high-grade astrocytoma. *J Neurooncol*. 2000;49:157–163.
- Pirotte B, Goldman S, Massager N, et al. Comparison of ¹⁸F-¹⁸F-FDG and ¹¹C-methionine for PET-guided stereotactic brain biopsy of gliomas. *J Nucl Med*. 2004;45:1293–1298.
- Yamaguchi S, Terasaka S, Kobayashi H, et al. Indolent dorsal midbrain tumor: new findings based on positron emission tomography. *J Neurosurg Pediatr*. 2009;3:270–275.
- Basu S, Alavi A. Molecular imaging (PET) of brain tumors. *Neuroimaging Clin N Am*. 2009;19:625–646.
- Palumbo B, Angotti F, Marano G. Relationship between PET-¹⁸F-FDG and MRI apparent diffusion coefficients in brain tumors. *Q J Nucl Med Mol Imaging*. 2009;53:17–22.
- Holodny A, Makeyev S, Beattie J, Raid S, Blasberg R. Apparent diffusion coefficient of glial neoplasms: correlation with fluorodeoxyglucose-positron-emission tomography and gadolinium-enhanced MR imaging. *AJNR*. 2010;31:1042–1048.
- Chen HJ, Panigrahy A, Dhall G, Finlay JL, Nelson MD, Bluml S. Apparent diffusion and fractional anisotropy of diffuse intrinsic brain stem gliomas. *AJNR*. 2010;31:1–2.
- Fischbein N, Prados M, Wara W, Russo C, Edwards M, Barkovich A. Radiologic classification of brain stem tumors: correlation of magnetic resonance imaging appearance with clinical outcome. *Pediatr Neurosurg*. 1996;24:9–23.