# Usefulness of <sup>123</sup>I-MIBG Scintigraphy in the Evaluation of Patients with Known or Suspected Primary or Metastatic Pheochromocytoma or Paraganglioma: Results from a Prospective Multicenter Trial

Gregory A. Wiseman<sup>1</sup>, Karel Pacak<sup>2</sup>, Mary S. O'Dorisio<sup>3</sup>, Donald R. Neumann<sup>4</sup>, Alan D. Waxman<sup>5</sup>, David A. Mankoff<sup>6</sup>, Sherif I. Heiba<sup>7</sup>, Aldo N. Serafini<sup>8</sup>, Sabah S. Tumeh<sup>9</sup>, Natalie Khutoryansky<sup>10</sup>, and Arnold F. Jacobson<sup>10</sup>

<sup>1</sup>Department of Nuclear Medicine, Mayo Clinic, Rochester, Minnesota; <sup>2</sup>Reproductive and Adult Endocrinology Program, National Institute of Child Health and Development, National Institutes of Health, Bethesda, Maryland; <sup>3</sup>Department of Pediatrics, University of Iowa, Iowa City, Iowa; <sup>4</sup>Department of Nuclear Medicine, Cleveland Clinic, Cleveland, Ohio; <sup>5</sup>Department of Nuclear Medicine, Cedars-Sinai Medical Center, Los Angeles, California; <sup>6</sup>Department of Radiology, University of Washington, Seattle, Washington; <sup>7</sup>Department of Nuclear Medicine, Mount Sinai Medical Center, New York, New York; <sup>8</sup>Department of Nuclear Medicine, University of Miami, Miami, Florida; <sup>9</sup>Department of Radiology, Piedmont Hospital, Atlanta, Georgia; and <sup>10</sup>Research and Development, GE Healthcare, Princeton, New Jersey

Although <sup>123</sup>I-MIBG has been in clinical use for the imaging of pheochromocytoma for many years, a large multicenter evaluation of this agent has never been performed. The present study was designed to provide a prospective confirmation of the performance of <sup>123</sup>I-MIBG scintigraphy for the evaluation of patients with known or suspected primary or metastatic pheochromocytoma or paraganglioma. Methods: A total of 81 patients with a prior history of primary or metastatic pheochromocytoma or paraganglioma and 69 with suspected pheochromocytoma or paraganglioma based on symptoms of catecholamine excess, CT or MRI findings, or elevated catecholamine or metanephrine levels underwent whole-body planar and selected SPECT 24 h after the administration of <sup>123</sup>I-MIBG. Images were independently interpreted by 3 masked readers, with consensus requiring agreement of at least 2 readers. Final diagnoses were based on histopathology, correlative imaging, catecholamine or metanephrine measurements, and clinical follow-up. Results: Among 140 patients with definitive diagnoses (91, disease present; 49, disease absent), <sup>123</sup>I-MIBG planar scintigraphy had a sensitivity and specificity of 82%. For patients evaluated for suspected disease, sensitivity and specificity were 88% and 84%, respectively. For the subpopulations of adrenal (pheochromocytoma) and extraadrenal (paraganglioma) tumors, sensitivities were 88% and 67%, respectively. The addition of SPECT increased reader confidence but minimally affected sensitivity and specificity. Conclusion: This prospective study demonstrated a sensitivity of 82%-88% and specificity of 82%-84% for <sup>123</sup>I-MIBG imaging used in the diagnostic assessment of primary or metastatic pheochromocytoma or paraganglioma.

Received Oct. 1, 2008; revision accepted May 21, 2009.

For correspondence or reprints contact: Arnold F. Jacobson, GE Healthcare Medical Diagnostics, 101 Carnegie Center, Princeton, NJ 08540.

E-mail: arnold.jacobson@ge.com

Key Words: <sup>123</sup>I-MIBG; scintigraphy; pheochromocytoma; paraganglioma; neuroendocrine tumors

J Nucl Med 2009; 50:1448–1454 DOI: 10.2967/jnumed.108.058701

Uptake and retention of the norepinephrine analog metaiodobenzylguanidine (MIBG) or iobenguane are mediated primarily by the plasma membrane norepinephrine transporter system located on sympathetic neurons, ganglia, or chromaffin cells (1,2) and intracellular vesicular mono-amine transporters (3). On the basis of this mechanism of uptake, MIBG has proven useful for the scintigraphic imaging of tumors that arise from the embryonologic precursors of the sympathetic nervous system, particularly the neural crest cells (4,5). About 85% of pheochromocytomas arise in the chromaffin cells of the adrenal medulla, with the remainder, extraadrenal tumors commonly defined as paragangliomas, arising in chromaffin cells mainly along the aorta in the abdomen, pelvis, chest, and neck (6).

During the past 25 y, both <sup>123</sup>I-MIBG and <sup>131</sup>I-MIBG have been extensively used in research and clinical imaging of pheochromocytoma, even though in the United States before September 2008, only <sup>131</sup>I-MIBG was approved by the Food and Drug Administration (FDA) as a diagnostic imaging agent. <sup>123</sup>I-MIBG has nevertheless been available for clinical use for many years, both at sites with Investigational New Drug applications and in locations where the product could be obtained from radiopharmacies that

COPYRIGHT © 2009 by the Society of Nuclear Medicine, Inc.

compounded and supplied it for individual patient use. Most publications on MIBG imaging of pheochromocytoma, typically involving small numbers of patients and retrospective reviews of single-center experiences, have reported both sensitivity and specificity between 80% and 100% (7–16).

The objective of the present trial was to document the efficacy of <sup>123</sup>I-MIBG scintigraphy for confirming or excluding the diagnosis of pheochromocytoma. The trial was performed in support of a submission of a new drug application to the FDA, a process essential to making diagnostic imaging agents manufactured to regulatory standards generally available to patients and the medical community. For the purposes of the trial, paraganglioma was considered as extraadrenal pheochromocytoma and was included in the primary analysis. In this article, data are also presented for pheochromocytoma and paraganglioma separately.

## MATERIALS AND METHODS

#### **Patient Selection**

This was an open-label, phase 3 scintigraphy study performed at 12 centers in the United States and 6 centers in Europe. Subjects were enrolled between August 2005 and September 2006. The primary inclusion criterion was a clinical indication for <sup>123</sup>I-MIBG imaging to evaluate for the presence, extent, or status of pheochromocytoma, and each center attempted to recruit as many of the patients referred for such examinations as possible. Primary exclusion criteria were history of renal insufficiency (serum creatinine level > 3.0 mg/dL [265  $\mu$ mol/L]) and inability to be withdrawn from medications known to interfere with <sup>123</sup>I-MIBG uptake, primarily inhibitors of norepinephrine transporter systemdependent uptake such as antidepressants and labetalol and sympathomimetic drugs (4). The protocol was approved by the local ethical committees or Institutional Review Boards, and all patients provided written informed consent before performance of any study procedures.

# **Imaging Procedures**

After the administration of thyroid blockade (potassium perchlorate, potassium iodide, potassium iodate, or Lugol solution), all patients received 370 MBq (10 mCi) of <sup>123</sup>I-MIBG (AdreView; GE Healthcare). At 24 h ( $\pm$ 6 h) after administration, total-body planar imaging (anterior and posterior whole-body or multiple overlapping spot images extending from the head to below the knees) was performed, followed by SPECT of the thorax or abdomen/pelvis (*17*). The imaging parameters (camera, collimator, and image matrix) used were as per standard clinical practice at the investigational center.

## **Image Interpretation**

The 3 readers were experienced nuclear imagers who were unaware of all clinical data and were not affiliated with any of the investigational centers. All reviews were performed independently and included an assessment of image quality (diagnostic or nondiagnostic) and of presence or absence of pheochromocytoma on a patient level.

For each patient, the reader reviewed all planar images first and recorded whether the findings were consistent with active tumor. SPECT images were then presented and the procedure was repeated. The reader then recorded whether the SPECT images had clarified the location or etiology of an abnormality seen on the planar images and had provided additional diagnostic value above that of the planar images alone.

On the basis of the independent results for each reader, a derived consensus regarding the presence or absence of pheochromocytoma (agreement of at least 2 readers) was obtained for the planar and planar + SPECT interpretations.

# Standard of Truth

In this study, the presence or absence of tumor reflected the disease status of the patient on the day of <sup>123</sup>I-MIBG injection. For patients with a history of previously diagnosed and treated pheochromocytoma or paraganglioma, categorization of tumor as present required current evidence of active disease.

The presence or absence of tumor was established in 1 of 2 ways. The primary standard of truth was histology results from biopsy or surgical specimens. The secondary standard involved the combination of data from available histology (e.g., posttherapy biopsy or surgery), results of recent imaging procedures (CT, MRI, scintigraphy [bone, octreotide, <sup>18</sup>F-FDG PET, <sup>131</sup>I-MIBG]), blood and urine catecholamine and metabolite measurements, and clinical follow-up. Patients with data judged insufficient to establish the diagnosis (usually because of equivocal imaging or biochemistry results and incomplete follow-up) were classified as indeterminate and removed from the efficacy analysis.

#### **Statistical Analysis**

Both the imaging (derived reader consensus) and standard-oftruth data were analyzed on a patient level for sensitivity and specificity, defined as follows:

| Sensitivity =   |
|---|
| Number of patients with true-positive <sup>123</sup> I-MIBG assessments |
| Number of patients with tumor present                                   |
| Specificity =   |
| Number of patients with true-negative <sup>123</sup> I-MIBG assessments |
| Number of patients with tumor absent                                    |

Secondary analyses were performed on the readers' assessments of the incremental value of SPECT and to determine the sensitivity and specificity of <sup>123</sup>I-MIBG imaging in the subsets of patients with a prior history of disease and those with suspected disease at study entry (no prior histopathologic confirmation of or treatment for pheochromocytoma or paraganglioma).

 $\kappa$ -coefficients were calculated for each pair of independent masked reviewers using SAS software (SAS Institute) (18).  $\kappa$ -values greater than 0.60 were considered to represent good agreement between readers (19).

#### RESULTS

A total of 157 patients consented to participate in the study, but 6 withdrew consent (because of scheduling or other conflicts) and 1 was withdrawn because of the continued use of the sympathomimetic albuterol. The demographic information for the 150 study patients who received <sup>123</sup>I-MIBG is summarized in Table 1.

| <b>TABLE 1.</b> Demographic Patients | Characteristics of Study |
|--------------------------------------|--------------------------|
| Patient characteristic               | n                        |
| Age (y)<br>Mean ± SD<br>Range        | 49.2 ± 14.7<br>17–88     |
| Sex<br>Male<br>Female                | 62 (41%)<br>88 (59%)     |

At study entry, 79 patients (53%) had a prior histologic diagnosis of pheochromocytoma (including 23 with paragangliomas), and 2 patients (1 paraganglioma) had previously undergone treatment empirically based on imaging findings and highly elevated catecholamine levels. Of these 81 patients, 15 (19%) had reported a history of at least 1 previous MIBG scintigraphy examination.

All readers judged the planar <sup>123</sup>I-MIBG images diagnostic in all 150 patients. For the 149 patients who underwent SPECT, the SPECT images were judged diagnostic by all 3 readers in 121 patients (81%) and by 2 readers in 16 patients (11%). SPECT images for 12 patients (8%) were judged nondiagnostic by at least 2 readers, and these patients were not included in the <sup>123</sup>I-MIBG SPECT data analyses.

The presence of pheochromocytoma was confirmed in 91 patients and was excluded in 49 patients; final diagnosis was indeterminate in 10 patients. The evaluable efficacy population of 140 patients included 79 with a prior history of pheochromocytoma or paraganglioma and 61 with suspected disease. Of the 91 patients with the presence of tumor, this diagnosis was established on the basis of definitive histology in 45 (49%) and recent imaging and catecholamine (or catecholamine metabolite) results in 46 (51%). In the 49 patients in whom tumor was not present, the diagnosis was based on histology in 10 (19%) and imaging, catecholamine determinations, and clinical follow-up in 39 (81%). Eight patients with indeterminate results had suspected disease based on elevated catecholamine determinations or abnormal imaging findings but inadequate follow-up data to confirm a diagnosis. The other 2 patients with indeterminate results had previously treated paraganglioma and no tissue confirmation of the etiology of new imaging findings suspected of reflecting recurrent disease.

The <sup>123</sup>I-MIBG planar imaging results are summarized in Table 2. Overall, sensitivity and specificity were both 82%. Sensitivity was similar for the subpopulations with suspected and known prior disease (88% vs. 81%) and was similar for those with known prior and suspected adrenal pheochromocytoma (87% vs. 90%). Among those with known prior disease, the sensitivity of <sup>123</sup>I-MIBG planar imaging was lower for those with paraganglioma (67% vs. 87% for pheochromocytoma). The higher sensitivity in pheochromocytoma patients, compared with paraganglioma patients, was also seen in the subgroup with confirmed metastatic disease. Specificity was lower in patients with known prior disease than in those with suspected disease (75% vs. 82%, respectively).

Of the 140 patients with a standard-of-truth diagnosis, 130 had consensus diagnostic SPECT examinations for inclusion in the analyses. The results for the planar + SPECT interpretations in these patients are summarized in Table 3. Compared with the planar interpretations, the addition of SPECT resulted in small improvements in sensitivity in the total population and most subgroups. Specificity was slightly decreased in the same populations.

For most patients for whom there was disagreement between scan interpretations and final diagnoses, it was not possible to establish an explanation for the discrepancies. Among the patients with negative image interpretations, 5 had treated but persistent metastatic disease and 5 had small or atypical paragangliomas. Four patients with positive image interpretations had adrenal adenoma or hyperplasia but no evidence of pheochromocytoma on subsequent surgeries. Examples of study images are presented in Figures 1 and 2 and Supplemental Figures 1 and 2 (supplemental materials are available online only at http:// jnm.snmjournals.org).

Concordance among the masked readers was good, with the  $\kappa$ -statistic greater than 0.60 (range, 0.65–0.71) among each pair of readers. With regard to the contribution of SPECT among the 3 readers, the study clarified the location of findings on planar images in 35%-41% of patients and provided additional diagnostic value in 33%-36% of studies examined.

# DISCUSSION

After the first reports of MIBG (labeled with <sup>131</sup>I) results in pheochromocytoma in 1981 (20,21), similar descriptions of experience using <sup>123</sup>I-MIBG appeared within the next few years (7,22,23). The value of the new MIBG imaging tool for diagnosis and follow-up of pheochromocytoma was such that clinicians in both Europe and the United States quickly began to incorporate the procedure into their clinical practices, even though prospective controlled trials had not been performed. Although the present study is the largest prospective validation of the performance characteristics of <sup>123</sup>I-MIBG imaging in pheochromocytoma and paraganglioma of which we are aware, these results arrive long after most clinical decision-makers concluded that the method was efficacious based on published data and individual experience (5).

Sensitivities for detecting primary pheochromocytoma using  $^{123}$ I-MIBG and  $^{131}$ I-MIBG have almost always been reported as greater than 80% (7–16). In the largest published experience using  $^{123}$ I-MIBG (315 patients), Miskulin et al. (24) reported a sensitivity of 98% in 48 patients with confirmed pheochromocytoma but did not provide details on the results for the 267 patients who presumably were ruled out for the disease. Similar high-

| TABLE 2. <sup>123</sup> I-MIB | G Planar Imaging Results in 1 | 40 Patients with Diag | gnostic Images and S | Standard-of-Truth Diagnoses |
|-------------------------------|-------------------------------|-----------------------|----------------------|-----------------------------|
|-------------------------------|-------------------------------|-----------------------|----------------------|-----------------------------|

|   |                 | Tumor present    |                  | Tumor absent     |                  |                 |                 |
|---|-----------------|------------------|------------------|------------------|------------------|-----------------|-----------------|
| Patient category                            | No. of patients | Scan<br>positive | Scan<br>negative | Scan<br>positive | Scan<br>negative | Sensitivity (%) | Specificity (%) |
| Prior known                                 |                 |                  |                  |                  |                  |                 |                 |
| Pheochromocytoma*                           | 57              | 40               | 6                | 3                | 8                | 87              | 73              |
| Paraganglioma*                              | 22              | 14               | 7                | 0                | 1                | 67              | 100             |
| Disease total*                              | 79              | 54               | 13               | 3                | 9                | 81              | 75              |
| Suspected                                   |                 |                  |                  |                  |                  |                 |                 |
| Pheochromocytoma/paraganglioma <sup>†</sup> | 61              | 21               | 3                | 6                | 31               | 88‡             | 84              |
| Total                                       | 140             | 75               | 16               | 9                | 40               | 82              | 82              |
| Metastatic disease subpopulation§           |                 |                  |                  |                  |                  |                 |                 |
| Pheochromocytoma                            | 27              | 25               | 2                | —                |                  | 93              | —               |
| Paraganglioma                               | 14              | 10               | 4                | _                | _                | 71              | _               |
| Total                                       | 41              | 35               | 6                | —                | —                | 85              | —               |

\*Prior histologic diagnosis (n = 77) or previously treated based on imaging and catecholamine findings (n = 2).

<sup>†</sup>No disease confirmation before study with <sup>123</sup>I-MIBG.

<sup>+</sup>For 21 patients with pheochromocytoma, sensitivity was 90%; for 3 patients with paraganglioma, sensitivity was 67%.

<sup>§</sup>Metastatic disease standard-of-truth diagnosis based on histopathology and imaging results (exclusive of study <sup>123</sup>I-MIBG imaging).

sensitivity values were presented in reports by Mozley et al. (88%) (11), Mannelli et al. (90%) (25), and Van Der Horst-Schrivers et al. (92%) (16). Larger clinical experiences with <sup>131</sup>I-MIBG have yielded comparable findings (8,26,27). High specificity has been the rule in most published MIBG data (8,12,14), but this often reflected inclusion of many low-likelihood patients who might not have been scanned if adequate measurements of plasma metanephrines had been available to rule out disease (6). Although selection bias may have exaggerated the apparent performance of both <sup>131</sup>I-MIBG and <sup>123</sup>I-MIBG imaging in various publications, most clinicians accept the reliability of the information provided by this scintigraphic method (6,28).

In the present prospective trial, sensitivity was 82% for the total population and 88% for those with suspected disease, the latter result being the most concordant with published experiences and the least likely to have been affected by patient selection bias. Sensitivity of <sup>123</sup>I-MIBG imaging for identification of adrenal pheochromocytoma was somewhat higher than for extraadrenal paraganglioma, consistent with prior reports for the latter pathology (29,30). The somewhat lower-than-expected specificity likely reflects effects of 2 attributes of the trial design: the readers interpreted abdominal planar and SPECT images without anatomic information and previous surgical history (increasing the potential for false-positive interpretations), and

# **TABLE 3.** <sup>123</sup>I-MIBG Planar + SPECT Results in 130 Patients with Diagnostic SPECT Images and Standard-of-Truth Diagnoses

|   |                 | Tumor present    |                  | Tumor absent     |                  |                 |                 |
|---|-----------------|------------------|------------------|------------------|------------------|-----------------|-----------------|
| Patient category  | No.<br>patients | Scan<br>positive | Scan<br>negative | Scan<br>positive | Scan<br>negative | Sensitivity (%) | Specificity (%) |
| Prior known…<br>Pheochromocytoma*<br>Paraganglioma*<br>Total*                               | 53<br>21<br>74  | 38<br>15<br>53   | 5<br>5<br>10     | 3<br>0<br>3      | 7<br>1<br>8      | 88<br>75<br>84  | 70<br>100<br>73 |
| Suspected<br>Pheochromocytoma/paraganglioma <sup>†</sup><br>Total                           | 56<br>130       | 21<br>74         | 2                | 8<br>11          | 25<br>33         | 91‡<br>86       | 76<br>75        |
| Metastatic disease subpopulation <sup>§</sup><br>Pheochromocytoma<br>Paraganglioma<br>Total | 26<br>14<br>40  | 24<br>9<br>33    | 2<br>5<br>7      | <br>             |                  | 92<br>64<br>83  |                 |

\*Prior histologic diagnosis (n = 72) or previously treated based on imaging and catecholamine findings (n = 2).

<sup>†</sup>No disease confirmation before study with <sup>123</sup>I-MIBG.

<sup>+</sup>For 20 patients with pheochromocytoma, sensitivity was 90%; for 3 patients with paraganglioma, sensitivity was 100%. <sup>§</sup>Metastatic disease standard-of-truth diagnosis based on histopathology and imaging results (exclusive of study <sup>123</sup>I-MIBG imaging).

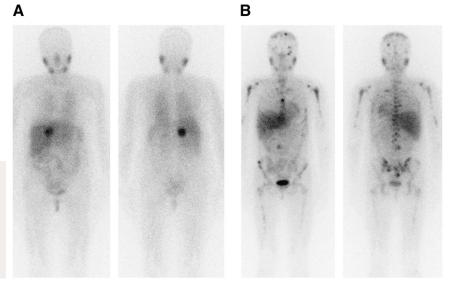

FIGURE 1. (A) Anterior (left) and posterior (right) whole-body images of 51-yold woman with right adrenal tumor on CT, confirmed as pheochromocytoma at surgery. (B) Anterior (left) and posterior (right) whole-body images of 28-y-old woman with paraganglioma metastatic to bone.

the study included few low-likelihood patients (limiting the number of true-negative patients). SPECT had only a small effect on reader performance, producing a slight increase in sensitivity (82%-86%) and a small drop in specificity (82% to 75\%). The limited impact of SPECT in part reflects the good performance of planar imaging for patient-based (rather than lesion-based) diagnosis of pheochromocytoma and the challenges of judging the significance of adrenal asymmetry without anatomic and clinical information. Although SPECT increased reader confidence, this imaging only changed the consensus interpretation for 10 patients (7%).

This study has several limitations. The sample size was smaller than in many prospective phase 3 imaging trials, and the masked reading procedures did not reflect standard multimodality interpretation commonly used in clinical practice. Interpretation of scintigraphic images in isolation also eliminated any potential impact of SPECT/CT, which recent experience suggests can improve the diagnostic accuracy of <sup>123</sup>I-MIBG imaging (*31,32*). Although every effort was made to recruit all eligible patients, the possibility of selection and ascertainment bias (e.g., known prior disease status or results of past MIBG imaging used as a basis for recruiting or not recruiting a patient) cannot be excluded. Potential relationships between <sup>123</sup>I-MIBG imaging results and genetic abnormalities associated with pheochromocytoma could not be explored because the trial did not include the collection of relevant historical and histopathology data. Finally, because the collection of plasma normetanephrine results was neither an element of the protocol nor a standard procedure at many centers, it was not possible to assess the complementary value of this parameter in conjunction with <sup>123</sup>I-MIBG imaging (*6*).

#### CONCLUSION

This prospective multicenter clinical trial confirmed the performance characteristics of <sup>123</sup>I-MIBG scintigraphic

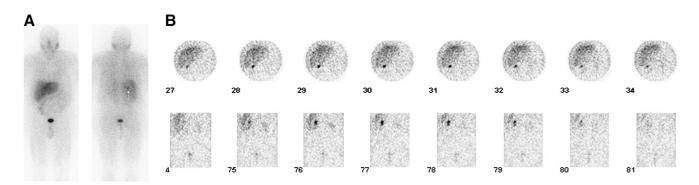

**FIGURE 2.** (A) Anterior (left) and posterior (right) whole-body <sup>123</sup>I-MIBG images of 59-y-old man with remote history of neck paraganglioma excised at age 25. As part of routine follow-up, abdominal CT scan was acquired and showed no abnormalities. Increased uptake in right upper abdomen is apparent on posterior <sup>123</sup>I-MIBG image (arrow). (B) Selected axial and coronal SPECT images demonstrate discrete increased uptake corresponding to abdominal finding on planar images. All 3 readers identified this uptake as in right adrenal gland, uptake that presumably reflected asymmetry in otherwise normal gland. Knowledge of history and CT findings might have altered readers' conclusion that uptake was pathologic.

imaging in a contemporary population of patients referred for assessment of known prior or suspected pheochromocytoma and paraganglioma, with sensitivities of 87%-90% for the former and 67%-100% for the latter. Specificity ranged from 70% to 84%. As these results were achieved with fully masked image interpretation, it is likely that sensitivity greater than 90% and specificity between 80% and 90% would be achieved for interpretations performed in combination with correlative anatomic data.

# ACKNOWLEDGMENTS

The contributions of Dr. William Manger and Dr. Barry Shulkin in the review of clinical data; John Lombard in the development of the study protocol; Diane McCaul, Susie Keohane, and Kelly O'Hern in the implementation and operations of the study; and Sylvia Jackson in the coordination and management of the study data are gratefully acknowledged. This study was performed by GE Healthcare, including funding for all investigational procedures and image and data analyses. The following investigators and institutions enrolled subjects in this multicenter study, listed in order of number of subjects enrolled (highest first):

Gregory Wiseman, Mayo Clinic Rochester, MN

Karel Pacak, MD, Reproductive and Adult Endocrinology Program, NICHD, NIH, Bethesda, MD

Mary O'Dorisio, University of Iowa, Iowa City, IA Donald Neumann, Cleveland Clinic, Cleveland, OH

Alan Waxman, Cedars Sinai Medical Center, Los Angeles, CA

David Mankoff, University of Washington, Seattle, WA Italo Zanzi, North Shore University Hospital, Long Island, NY

Christopher Palestro, Long Island Jewish Hospital, New Hyde Park, NY

Vittoria Rufini, Policlinico Gemelli Rome, Italy

Leszek Krolicki Centralny Szpital Kliniczny Akademii Medycznej w warszawie, Warsaw, Poland

Emilio Bombardieri, Istituto Nazionale per lo Studio e la Cura dei Tumori, Milan, Italy

Val Lewington, Royal Marsden Hospital, Sutton, Surrey, U.K.

J.C. Alonso Farto, Hospital Universitario Gregorio Maranon, Madrid, Spain

Raghuveer Halkar, Emory University Hospital, Atlanta, Georgia

Mark Tulchinsky, Milton S. Hershey Medical Center, Hershey PA

James Mountz, University of Pittsburgh Medical Center, Pittsburgh, PA

Alan Perkins, Queens Medical Center, Nottingham, U.K. Jerold Wallis, Washington University, St. Louis, MO

# REFERENCES

- Guilloteau D, Chalon S, Baulieu JL, et al. Comparison of MIBG and monoamines uptake mechanisms: pharmacological animal and blood platelets studies. *Eur J Nucl Med.* 1988;14:341–344.
- Kolby L, Bernhardt P, Levin-Jakobsen AM, et al. Uptake of meta-iodobenzylguanidine in neuroendocrine tumours is mediated by vesicular monoamine transporters. *Br J Cancer*. 2003;89:1383–1388.
- Rufini V, Calcagni ML, Baum RP. Imaging of neuroendocrine tumors. Semin Nucl Med. 2006;36:228–247.
- Avram AM, Fig LM, Gross MD. Adrenal gland scintigraphy. Semin Nucl Med. 2006;36:212–227.
- Manger WM. An overview of pheochromocytoma: history, current concepts, vagaries, and diagnostic challenges. Ann N Y Acad Sci. 2006;1073:1–20.
- Lynn MD, Shapiro B, Sisson JC, et al. Pheochromocytoma and the normal adrenal medulla: improved visualization with I-123 MIBG scintigraphy. *Radiology*. 1985; 155:789–792.
- Shapiro B, Copp JE, Sisson JC, Eyre PL, Wallis J, Beierwaltes WH. Iodine-131 metaiodobenzylguanidine for the locating of suspected pheochromocytoma: experience in 400 cases. J Nucl Med. 1985;26:576–585.
- Bomanji J, Bouloux PM, Levison DA, et al. Observations on the function of normal adrenomedullary tissue in patients with phaeochromocytomas and other paragangliomas. *Eur J Nucl Med.* 1987;13:86–89.
- Favia G, Lumachi F, Polistina F, D'Amico DF. Pheochromocytoma, a rare cause of hypertension: long-term follow-up of 55 surgically treated patients. *World J* Surg. 1998;22:689–693.
- Mozley PD, Kim CK, Mohsin J, Jatlow A, Gosfield E, Alavi A. The efficacy of iodine-123-MIBG as a screening test for pheochromocytoma. *J Nucl Med.* 1994; 35:1138–1144.
- Elgazzar AH, Gelfand MJ, Washburn LC, et al. I-123 MIBG scintigraphy in adults: a report of clinical experience. *Clin Nucl Med.* 1995;20:147–152.
- Furuta N, Kiyota H, Yoshigoe F, Hasegawa N, Ohishi Y. Diagnosis of pheochromocytoma using <sup>123</sup>I- compared with <sup>131</sup>I-metaiodobenzylguanidine scintigraphy. *Int J Urol.* 1999;6:119–124.
- Rufini V, Troncone L, Valentini AL, Danza FM. A comparison of scintigraphy with radioiodinated MIBG and CT in localizing pheochromocytomas [in Italian]. *Radiol Med (Torino)*. 1988;76:466–470.
- van der Harst E, de Herder WW, Bruining HA, et al. <sup>123</sup>I metaiodobenzylguanidine and <sup>111</sup>In octreotide uptake in benign and malignant pheochromocytomas. *J Clin Endocrinol Metab.* 2001;86:685–693.
- Van Der Horst-Schrivers AN, Jager PL, Boezen HM, Schouten JP, Kema IP, Links TP. Iodine-123 metaiodobenzylguanidine scintigraphy in localising phaeochromocytomas: experience and meta-analysis. *Anticancer Res.* 2006;26: 1599–1604.
- Bombardieri E, Aktolun C, Baum R, et al. <sup>131</sup>I/<sup>123</sup>I-metaiodobenzylguanidine (MIBG) scintigraphy: procedure guidelines for tumour imaging. *Eur J Nucl Med.* 2003;30:BP132–BP139.
- 18. SAS Institute, Inc. SAS/STAT User's Guide 8. Cary, NC: SAS Institute; 1999.
- Landis JR, Koch GG. The measurement of observer agreement for categorical data. *Biometrics*. 1977;33:159–174.
- Wieland DM, Brown LE, Tobes MC, et al. Imaging the primate adrenal medulla with [<sup>123</sup>I] and [<sup>131</sup>I] meta-iodobenzylguanidine: concise communication. *J Nucl Med.* 1981;22:358–364.
- Valk TW, Frager MS, Gross MD, et al. Spectrum of pheochromocytoma in multiple endocrine neoplasia: a scintigraphic portrayal using <sup>131</sup>I-metaiodobenzylguanidine. Ann Intern Med. 1981;94:762–767.
- Lynn MD, Shapiro B, Sisson JC, et al. Portrayal of pheochromocytoma and normal human adrenal medulla by m-<sup>123</sup>I-iodobenzylguanidine: concise communication. J Nucl Med. 1984;25:436–440.
- Charbonnel B, Coornaert S, Tellier JL, Peltier P, Chatal JF. Localization of pheochromocytomas by scintigraphy with meta-iodobenzyl guanidine: comparison with computed x-ray tomography. *Presse Med.* 1984;13:863–866.
- Miskulin J, Shulkin BL, Doherty GM, Sisson JC, Burney RE, Gauger PG. Is preoperative iodine 123 meta-iodobenzylguanidine scintigraphy routinely necessary before initial adrenalectomy for pheochromocytoma? *Surgery*. 2003;134:918–922.
- Mannelli M, Ianni L, Cilotti A, et al. Pheochromocytoma in Italy: a multicentric retrospective study. *Eur J Endocrinol*. 1999;141:619–624.
- Chatal JF, Charbonnel B. Comparison of iodobenzylguanidine imaging with computed tomography in locating pheochromocytoma. *J Clin Endocrinol Metab.* 1985;61:769–772.
- 27. Jalil ND, Pattou FN, Combemale F, et al. Effectiveness and limits of preoperative imaging studies for the localisation of pheochromocytomas and paragangliomas: a review of 282 cases. French Association of Surgery (AFC), and The French Association of Endocrine Surgeons (AFCE). *Eur J Surg.* 1998;164:23–28.
- Lenders JW, Eisenhofer G, Mannelli M, Pacak K. Phaeochromocytoma. *Lancet*. 2005;366:665–675.

Sisson JC, Wieland DM. Radiolabeled meta-iodobenzylguanidine: pharmacology and clinical studies. Am J Physiol Imaging. 1986;1:96–103.

- Virotta G, Medolago G, Zappone C, et al. Meta-<sup>123</sup>I-iodobenzylguanidine single photon emission computed tomography in chemodectomas. *Q J Nucl Med.* 1995; 39:9–12.
- Timmers HJ, Kozupa A, Chen CC, et al. Superiority of fluorodeoxyglucose positron emission tomography to other functional imaging techniques in the evaluation of metastatic SDHB-associated pheochromocytoma and paraganglioma. J Clin Oncol. 2007;25:2262–2269.
- Franzius C, Hermann K, Weckesser M, et al. Whole-body PET/CT with <sup>11</sup>Cmeta-hydroxyephedrine in tumors of the sympathetic nervous system: feasibility study and comparison with <sup>123</sup>I-MIBG SPECT/CT. *J Nucl Med.* 2006;47:1635– 1642.
- Rozovsky K, Koplewitz BZ, Krausz Y, et al. Added value of SPECT/CT for correlation of MIBG scintigraphy and diagnostic CT in neuroblastoma and pheochromocytoma. *AJR*. 2008;190:1085–1090.