THIS MONTH IN

SPECT/CT in bone and joint infection: Filippi and Schillaci evaluate the usefulness of hybrid SPECT/CT with ^{99m}Tc-HMPAO–labeled leukocytes in functional anatomic mapping in patients with suspected bone infection and suspected orthopedic implant infection. Page 1908

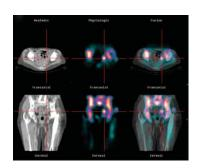

Reversing coronary endothelial dysfunction: Morita and colleagues use ¹⁵O-water PET quantitative measurements of myocardial blood flow to assess the effect of smoking cessation on coronary vasomotor response in a group of young adults. Page 1914

Hypoxia and angiogenesis in NSCLC: Cherk and colleagues investigate aspects of angiogenesis and hypoxia in the biologic characteristics of newly diagnosed non-small cell lung cancer using ¹⁸F-MISO and ¹⁸F-FDG PET. ... Page 1921

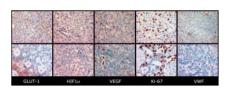

Personalizing ¹⁸⁶Re-HEDP therapy: Syed and colleagues examine the safety and efficacy of ¹⁸⁶Re-HEDP as an adjuvant to external-beam radiotherapy in the treatment of patients with osteosarcoma and emphasize the importance of individualized dose estimation and escalation techniques. Page 1927

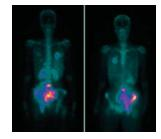

Osteoporosis redux: Lentle and Worsley provide an educational overview of postmenopausal osteoporosis, including its evolving definition, diagnostic approaches, changing conceptualizations of osteopenia and osteoporosis, and wide-ranging personal and social consequences. Page 1945

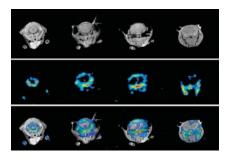

¹³¹I dosimetry and lung metastases: Song and colleagues describe MCNP, a Monte Carlo electron and photon transport code, and 3D imaging–based absorbed dose calculation in patient-specific dosimetry for treatment planning in thyroid cancer with diffuse lung metastases. Page 1985

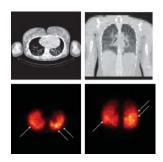

^{99m}Tc scintigraphy for angiogenesis imaging: Jung and colleagues explore the 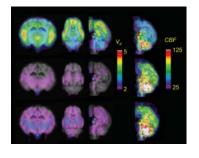

Radioimaging amyloid burden: Wall and colleagues report on a novel strategy using a radiolabeled fibril-reactive murine monoclonal antibody as an amyloid-specific imaging agent and describe the pharmacokinetics, biodistribution, and specific targeting capabilities of this approach. ... *Page 2016* **Targeting receptors in insulinomas:** Wild and colleagues report on a tumor model for glucagon-like peptide-1 receptor targeting and on a novel radiolabeled DTPA conjugate with potential in imaging, therapy, and intraoperative tumor localization. Page 2025

Imaging tumor topoisomerase II: Wei and colleagues investigate the relationship between the in vitro and in vivo behavior of novel ⁶⁴Cu-thiosemicarbazone complexes and the expression of topoisomerase II, an essential enzyme in DNA replication and a widely used target for anticancer therapies. Page 2034

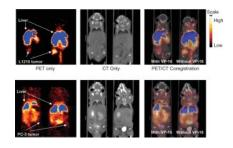

Bifunctional radiopharmaceutical: Ogawa and colleagues discuss the development and initial investigation of a ^{99m}Tc-chelate-conjugated bisphosphonate with high affin-

PET imaging of VEGFR expression: Cai and colleagues report on ⁶⁴Cu-labeled vascular endothelial growth factor PET imaging of receptor expression in a rat model and discuss the potential for imaging tumor angiogenesis and guiding antiangiogenic therapies. Page 2048

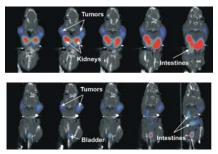

ON THE COVER

The coregistered PET and CT images at top were obtained with a threshold of 10% maximum intensity for PET, and the PET/CT image at bottom was obtained through isosurface rendering of PET data with a threshold of at least 60% maximum intensity. Animals receiving the test antibody showed confinement of radioactivity principally to a dorsal area corresponding to the amyloidoma, with negligible amounts in the blood pool. In contrast, animals receiving the control antibody showed negligible uptake in the blood pool or in the amyloid.

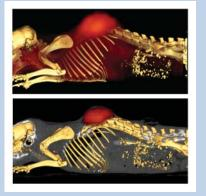

SEE PAGE 2023