^{99m}Tc-Sestamibi and ¹³¹I Whole-Body Scintigraphy and Initial Serum Thyroglobulin in the Management of Differentiated Thyroid Carcinoma

David Chee Eng Ng, Felix X. Sundram, and Ang Ee Sin

Department of Nuclear Medicine, Singapore General Hospital, Singapore

99mTc-sestamibi whole-body scanning has been used in the postoperative assessment of differentiated thyroid carcinoma together with ¹³¹I whole-body scanning and serum thyroglobulin (Tg) estimation. This study compared 99mTc-sestamibi wholebody scanning with 131 whole-body scanning in the context of initial serum Tg levels of patients after total or near-total thyroidectomy who were taken off thyroxine suppression therapy and who had no 131 ablation before surgery. Methods: A prospective study of 360 patients was undertaken. 99mTc-sestamibi wholebody scintigraphy was performed at least 5 wk after thyroidectomy and was followed by 131 whole-body scanning. The patients had no thyroxine suppression for 5 wk, and Tg was measured thereafter. Radiologic studies (chest radiography, CT, MRI, sonography, and bone scanning) and histopathologic examinations were performed to clarify the presence of metastases with positive uptake on either 99mTc-sestamibi scans or 131I wholebody scans. Positive scans were defined as those with the presence of thyroid remnants, lymph node disease, or metastases. Results: Two hundred fifty-nine (71.9%) of the 360 patients had initial serum Tg levels < 30 ng/mL (group 1), whereas 101 (28.1%) had initial serum Tg levels ≥ 30 ng/mL (group 2). Of the 259 group 1 patients, 82 had positive 99mTc-sestamibi scans and 113 had positive ¹³¹I scans; 71.7% of patients with positive ¹³¹I scans also had positive 99mTc-sestamibi scans, and 98.8% of patients with positive 99mTc-sestamibi scans also had positive 131l scans. Of the 101 group 2 patients, 81 had positive 99mTcsestamibi scans and 97 had positive 131 I scans; 83.5% of patients with positive 131 scans also had positive 99mTc-sestamibi scans, and all patients with positive 99mTc-sestamibi scans also had positive ¹³¹I scans. Of those with initial serum Tg levels ≥ 30 ng/mL (group 2), 27.2% had thyroid remnants and 68.8% had lymph node disease or metastases. 1311 scanning detects more thyroid remnants and lung metastases than does 99mTc-sestamibi scanning. Conclusion: Our findings suggest that, compared with ¹³¹I scanning, ^{99m}Tc-sestamibi scanning is less sensitive in detecting thyroid remnants and lung metastases but appears to be more useful in the detection of lymph node disease before initial 131 I treatment.

Key Words: thyroid cancer; radioiodine; whole-body scintigra-

J Nucl Med 2000; 41:631-635

Received Mar. 3, 1999; revision accepted Aug. 4, 1999.
For correspondence or reprints contact: David Chee Eng Ng, MD, Department of Nuclear Medicine, Block 2 Basement 1, Singapore General Hospital, Outram Rd., Singapore 169608.

Latients with well-differentiated thyroid cancer are followed up after thyroidectomy by serial serum thyroglobulin (Tg) estimation and ¹³¹I whole-body scanning. The use of ¹³¹I requires the suspension of thyroxine (L-3,5,3',5'-tetraiodothyronine) therapy for 4–6 wk (in the case in which synthetic thyroid-stimulating hormone [TSH] is not readily available), a higher radiation exposure, a longer scanning procedure, and poorer image quality. Thus, there has been interest in the use of ⁹⁹mTc-sestamibi in the follow-up assessment of thyroid cancer metastases.

^{99m}Tc-sestamibi is a myocardial perfusion imaging agent. Studies have shown that this lipophilic cationic agent localizes largely within the mitochondria (1). It has been reported to localize in lung carcinoma (2), thyroid carcinoma (3), and osteogenic sarcoma (4). ^{99m}Tc-sestamibi has been used, like ²⁰¹Tl, to localize parathyroid tumors (5) and thyroid cancer metastases.

In this article, we report on the follow-up of patients with near-total or total thyroidectomy for thyroid carcinoma who had radioiodine whole-body scanning, 99mTc-sestamibi whole-body scanning, and serum Tg estimation. Other studies included sonography, radiography, CT, MRI, and bone scanning when clinically indicated. Radiologic studies (radiography, CT, and MRI) and histopathologic examinations were performed whenever necessary to clarify the presence of metastases with positive uptake on 99mTc-sestamibi scans or 131I whole-body scans.

MATERIALS AND METHODS

Since 1990, ^{99m}Tc-sestimibi whole-body scanning was performed on patients referred to our department for the diagnosis or treatment of thyroid cancer. All patients with well-differentiated thyroid cancer had ^{99m}Tc-sestamibi scintigraphy performed 1 wk before ¹³¹I whole-body scanning. The patients had stopped thyroxine replacement for about 5 wk before ¹³¹I scanning. All thyroidectomies were done at least 5 wk before ^{99m}Tc-sestamibi whole-body scanning.

On arrival in the department, before any scanning procedure was initiated, a blood sample was taken from each patient for measurement of serum Tg, anti-Tg antibody, serum free thyroxine, and TSH. Tg was assayed using the immunoradiometric assay (double-antibody competitive radioimmunoassay; RSR Ltd., Cardiff, UK) with a functional assay sensitivity of 2 ng/mL Tg and a normal

range of up to 50 ng/mL in regular blood donors. The anti-Tg antibody levels give an indication of the reliability of the assay results (6,7). The anti-Tg antibody assay is based on ¹²⁵I-labeled autoantigens (RSR). In this study, for patients who recently underwent surgery, we used a Tg level of 30 ng/mL (on the basis of our previous experience with 300 patients) to discriminate those with remnant thyroid tissue from those with nodal or metastatic disease.

Patients were injected intravenously with 555 MBq (15 mCi) 99m Tc-sestamibi (Cardiolite; Dupont Pharmaceuticals Co., Billerica, MA). Whole-body scans and spot views were obtained 20–30 min later. Scanning was done on a dual-head γ camera (ADAC Laboratories, Milpitas, CA) with a low-energy, high-resolution, parallel-hole collimator.

The following week, the patients were given ¹³¹I (185-370 MBq for diagnostic scans, 1110 MBq for low-risk outpatient ablative therapy, and 3,700-11,100 MBq for patients with known metastases). Whole-body scans and spot views were obtained 72 h later using a y camera equipped with a high-energy, general-purpose collimator. Patients who were given >1110 MBq ¹³¹I were admitted for isolation and were discharged only when it was confirmed that whole-body retention of ¹³¹I was below the regulatory limit. All patients were given instructions regarding avoidance of iodine-rich foodstuffs and medications for 3 d before the 131I dose and up to 3 d afterward. Follow-up of the patients included clinical history and physical examination, chest radiography, and, when indicated, sonography of the neck, bone scanning, MRI, and CT of organ systems. Serum free thyroxine, TSH, Tg, and anti-Tg antibody levels were also measured during follow-ups. All patients had elevated TSH and low serum free thyroxine before ¹³¹I studies were performed.

RESULTS

This study included 368 patients (105 males, 263 females; age range, 11–83 y; mean age, 47.2 y). Follow-up of these patients ranged from 1 to 8 y. Of the 368 post-total thyroidectomy or near-total thyroidectomy patients, only 360 had both ¹³¹I whole-body scanning and ^{99m}Tc-sestamibi scanning done. Two hundred eighty-seven (79.7%) of the 360 patients had papillary carcinoma, and the other 73 had follicular carcinoma (20.3%).

The patients were categorized into 2 groups for analysis: those with levels of initial serum Tg < 30 ng/mL (group 1; n = 259) and those with initial serum $Tg \ge 30 \text{ ng/mL}$ (group 2; n = 101). Twenty-five percent (90/360) of all patients had anti-Tg antibodies above the normal range (i.e., >0.3 U/mL). The 99mTc-sestamibi whole-body scans were broadly classified into normal and abnormal scans as were the 131I whole-body scans. Normal or negative scans are those that reveal no thyroid remnants, lymph node disease, or metastases. Scans were otherwise classified as abnormal or positive. Foci of uptake in the thyroid bed were generally considered as thyroid remnants, although the possibility of abnormal tissue could not be totally excluded, whereas uptake elsewhere in the neck was considered lymph node disease. Clinical examination and other imaging modalities were used to confirm lymph node metastases.

The results are tabulated in 2 contingency tables (Tables

TABLE 1Patients with Serum Tg Level <30 ng/mL

¹³¹ I whole-body findings	99mTc-sestamibi findings		
	Normal	Abnormal	Total
Normal	145	1	146
Abnormal	32	81	113
Total	177	82	259

1 and 2). Table 3 indicates the findings according to organ sites. Figures 1-3 are the corresponding ¹³¹I and ^{99m}Tc-sestamibi whole-body scintigraphic findings in 3 patients.

Of the 259 group 1 patients, 82 had positive ^{99m}Tc-sestamibi scans and 113 had positive ¹³¹I scans; 71.7% of patients with positive ¹³¹I scans also had positive ^{99m}Tc-sestamibi scans, and 98.8% of patients with positive ^{99m}Tc-sestamibi scans also had positive ¹³¹I scans. Of the 101 group 2 patients, 81 had positive ^{99m}Tc-sestamibi scans and 97 had positive ¹³¹I scans; 83.5% of patients with positive ¹³¹I scans also had positive ^{99m}Tc-sestamibi scans, and all positive ^{99m}Tc-sestamibi scans were also positive ¹³¹I scans.

Of those with initial serum Tg \geq 30 ng/mL (group 2), 27.2% had scan evidence of thyroid remnants and 68.8% had lymph node disease or metastases. Table 3 shows that ¹³¹I scanning detects more thyroid remnants and lung metastases than does ^{99m}Tc-sestamibi scanning.

DISCUSSION

Nemec et al. (8) found that thyroid cancer scintigraphy using ^{99m}Tc-sestamibi has a very high sensitivity and specificity in detecting bone and lung metastases. Our study is a larger follow-up study (n = 360) after a previous study on a small number of patients (n = 31) showed ^{99m}Tc-sestamibi scanning to have sensitivity comparable with ¹³¹I whole-body scanning (9). In this larger series of patients, it appears that ¹³¹I whole-body scintigraphy detects more abnormalities than does ^{99m}Tc-sestamibi whole-body scintigraphy. Considering both groups of patients, ^{99m}Tc-sestamibi scans concur with 71.7%–83.5% of abnormal ¹³¹I scans, whereas 98.8%–100% of abnormal ^{99m}Tc-sestamibi scans will also be abnormal on ¹³¹I scans.

Among the 32 patients who had negative ^{99m}Tc-sestamibi results but had positive results on the ¹³¹I whole-body scans, 29 patients had residual thyroid remnants, 2 had bone metastases, and 1 had lung metastases.

TABLE 2Patients with Serum Tg Level ≥30 ng/mL

¹³¹ I whole-body findings	^{99m} Tc-sestamibi findings		
	Normal	Abnormal	Total
Normal	4	0	4
Abnormal	16	81	97
Total	20	81	101

TABLE 3
Comparison of ¹³¹I and ^{99m}Tc-Sestamibi Whole-Body
Scanning

Scan interpretation	¹³¹ I whole-body scans		^{99m} Tc-sestamibi whole-body scans	
	n	%	n	%
No abnormality	150	41.7	197	54.7
Residual thyroid tissue	142	39.4	90	25.0
Lymph nodes	35	9.7	37	10.3
Lungs	36	10.0	23	6.4
Bones	17	4.7	17	4.7
Indeterminate uptakes*	1	0.3	7	1.9

^{*}Indeterminate uptakes refers to generally faint uptakes of equivocal significance.

Initial Tg levels determined after total thyroidectomy or near-total thyroidectomy with patients off thyroxine and before 131 I administration for therapy or scanning showed that 71.9% (259/360) of patients had initial levels < 30 ng/mL (group 1) and, conversely, 28.1% (101/360) had initial levels \geq 30 ng/mL (group 2). Ozata et al. (10) reported that in patients who had total or near-total thyroidectomy and 131 I ablation and were monitored for up to 18 y, only 10.5% (6/57 patients) (off thyroxine) had Tg levels > 10 ng/mL. Comparison with our findings suggests that with 131 I ablation and long-term thyroxine suppression, the level of Tg (when off thyroxine) tends to fall.

Considering patients with thyroid remnants, lymph node disease, or metastases detected on either ^{131}I or ^{99m}Tc -sestamibi scans, initial Tg levels were elevated at ≥ 30 ng/mL in 46.0% (97/211) and were < 30 ng/mL in 54.0% (114/211). In patients whose scans were negative for thyroid remnants, lymph node disease, or metastases, only 2.7% (4/149) had an initial serum Tg ≥ 30 ng/mL

Conversely, in patients with initial Tg levels < 30 ng/mL, 44.0% (114/259) had scan evidence (using ¹³¹I or ^{99m}Tc-sestamibi) of thyroid remnants, lymph node disease, or metastases. Of these 114 patients with abnormal ¹³¹I scans, 92% of the abnormalities were associated with thyroid remnants, whereas the remaining 8% were associated with nodal disease or distant metastases.

Filesi et al. (11) reported that, in their series of patients, 66.7% of patients with metastases had their first Tg levels > 60 ng/mL. Our findings are somewhat lower: 46% of patients with thyroid remnants or metastases had elevated initial serum Tg levels \geq 30 ng/mL. They also reported that the first ¹³¹I whole-body scan detected metastases in 47.8% of patients with Tg values of <60 ng/mL. We found that 44.0% of patients with Tg levels < 30 ng/mL have scan evidence of thyroid remnants, lymph node disease, or metastases. However, although they found that 61.3% of patients with the first whole-body scan negative for metastases had Tg levels > 60 ng/mL, we found that only 2.7% of scan-negative subjects had initial serum Tg levels \geq 30

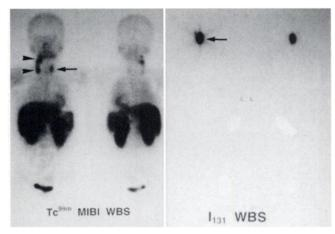

FIGURE 1. Images show that lymph node disease (arrowheads) is more evident on ^{99m}Tc-sestamibi scan than on ¹³¹I scan. This finding may be attributed to preferential uptake by left thyroid remnant (arrows). MIBI = 2-methoxyisobutyl isonitrile; WBS = whole-body scan.

ng/mL. This finding may be associated with the possibility that, in their study, 61.3% included those with thyroid remnants.

Lubin et al. (12) showed that all their patients who were scan-positive on ¹³¹I had a Tg value of >10 ng/mL. Our results suggest that if the cutoff Tg level of 30 ng/mL were used, approximately half of all patients with positive scans for thyroid remnants, lymph node disease, or metastases would have initial serum Tg levels < 30 ng/mL.

As Schlumberger and Baudin (13) and others reported (14–17), in 80% of patients with Tg levels >40 ng/mL after L-thyroxine withdrawal, an 131 I whole-body scan performed with 3700 MBq revealed uptake in the thyroid bed or lymph nodes or at distant sites. We found that 96% (97/101) of patients with initial serum Tg levels \geq 30 ng/mL (without thyroxine) had scan evidence of thyroid remnants, lymph

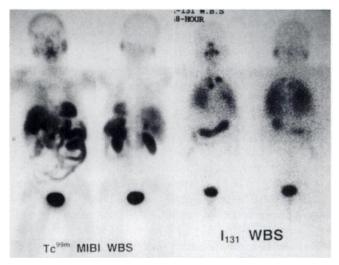

FIGURE 2. Images show lung uptake and superior mediastinal uptake on ¹³¹I scan but no definite uptake on ^{99m}Tc-sestamibi scan. MIBI = 2-methoxyisobutyI isonitrile; WBS = whole-body scan.

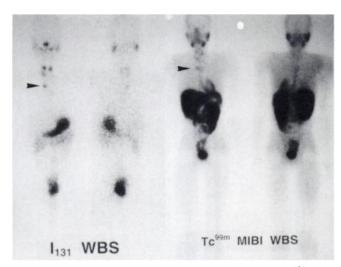

FIGURE 3. Images show correspondence between ¹³¹I and ^{99m}Tc-sestamibi scans, although ¹³¹I scan shows thyroid remnants and upper mediastinal disease (arrowheads) more clearly than does ^{99m}Tc-sestamibi scan. MIBI = 2-methoxyisobutyl isonitrile; WBS = whole-body scan.

nodes, or distant metastases. Further analysis showed that of this 96%, 27.2% had only residual thyroid tissue affected and 68.8% had lymph node disease and metastases (with or without concomitant thyroid residue).

Our observation during follow-up is that the level of serum Tg rises, on average, approximately 8 times when patients are off thyroxine than when they are on thyroxine suppression (TSH levels below normal and generally <0.1 mU/L or not detected). Eight (8/360) of these patients had surgery for hyperthyroidism. With a mean follow-up of 3 y, the thyroid peroxidase antibody levels before and after radioiodine therapy were still high (mean, 10.8 U/mL; normal, <0.3 U/mL).

Some divergence of opinion exists regarding the sensitivity of ^{99m}Tc-sestamibi scintigraphy in comparison with ¹³¹I scintigraphy. Dadparvar et al. (18) found a poor sensitivity (36%) but a high specificity (89%) for ^{99m}Tc-sestamibi scanning compared with ¹³¹I whole-body scanning. Other studies have noted comparable sensitivity of ^{99m}Tc-sestamibi and ^{99m}Tc-tetrofosmin whole-body scintigraphy compared with ¹³¹I (19–21).

Our results also concur with the findings of others that ¹³¹I is more sensitive in delineating residual thyroid tissue and lung metastases. Miyamoto et al. (22) reported that ¹³¹I whole-body scanning detected lung metastases in more patients than did ^{99m}Tc-sestamibi (85% compared with 75%), although ^{99m}Tc-sestamibi detected lymph node metastases in more patients than did ¹³¹I (100% compared with 41.7%).

One possible confounding factor in our study is the presence of anti-Tg antibody in 25% of our patients. This may affect the reliability of the serum Tg results and also reduces its clinical usefulness in follow-up and management. If ¹³¹I therapy had been given previously, which is not

the case with this study, the issue of radioresistance might be a confounding factor.

CONCLUSION

The level of 30 ng/mL for serum Tg was established on the basis of our previous experience. However, further studies should evaluate the issue of the discriminatory power of various levels of serum Tg in different contexts. Our findings suggest that, compared with ¹³¹I scanning, ^{99m}Tc-sestamibi scanning is less sensitive in detecting thyroid remnants and lung metastases but it appears to be more useful in detecting lymph node disease before initial ¹³¹I treatment.

ACKNOWLEDGMENT

The authors thank Woodrow Elias and Soma Somanesan for assisting in data retrieval and analysis.

REFERENCES

- Carvalho PA, Chiu ML, Kronauge JF, et al. Subcellular distribution and analysis
 of technetium-99m MIBI in isolated perfused rat hearts. J Nucl Med. 1992;33:1516

 1523
- Hassan IM, Sahweil A, Constantinides C, et al. Uptake and kinetics of Tc99m-hexakis 2-methjoxyisobutyl isonitrile in benign and malignant lesions in the lungs. Clin Nucl Med. 1989;14:333-340.
- Muller S, Guth-Tougelides B, Creutzig H. Imaging of malignant tumours with Tc99m-MIBI SPECT [abstract]. J Nucl Med. 1987; 28:562.
- Caner B, Kitapci M, Aras T, Erbengi G, Ugur O, Bekdik C. Increased accumulation of hexakis (2-methoxyisobutylisonitrile)technetium(I) in osteosarcoma and its metastatic lymph nodes. J Nucl Med. 1991;32:1977-1978.
- Coakley AJ, Rettle AG, Weils CP, O'Doherty MJ, Collins REC. 99mTc sestamibi: a new agent for parathyroid imaging. Nucl Med Commun. 1989;10:791–794.
- Van Herle AJ, Uller RP, Matthews NI, Brown J. Radioimmunoassay for measurement of thyroglobulin in human serum. J Clin Invest. 1973;52:1320– 1327.
- Mariotti S, Barbesino G, Caturegli P, et al. Assay of thyroglobulin in serum with thyroglobulin autoantibodies: an unobtainable goal? J Clin Endocrinol Metab. 1995;80:468-472.
- Nemec J, Nyvitova O, Blazek T, et al. Positive thyroid cancer scintigraphy using technetium-99m methoxyisobutylisonitrile. Eur J Nucl Med. 1996;23:69–71.
- Sundram FX, Goh ASW, Ang ES. Role of technetium-99m sestamibi in localisation of thyroid cancer metastases. Ann Acad Med Singapore. 1993; 22:557-559
- Ozata M, Suzuki S, Miyamoto T, Liu RT, Fierro-Renoy F, Degroot LJ. Serum thyroglobulin in the follow-up of patients with treated differentiated thyroid cancer. J Clin Endocrinol Metab. 1994:79:98-105.
- Filesi M, Signore A, Ventroni G, Melacrinis FF, Ronga G. Role of initial iodine-131 whole-body scan and serum thyroglobulin in differentiated thyroid carcinoma metastases. J Nucl Med. 1998;39:1542-1546.
- Lubin E, Mechlis-Frish S, Zatz S, et al. Serum thyroglobulin and iodine-131
 whole-body scan in the diagnosis and assessment of treatment for metastatic
 differentiated thyroid carcinoma. J Nucl Med. 1994;35:257-262.
- Schlumberger M, Baudin E. Serum thyroglobulin determination in the follow-up of patients with differentiated thyroid carcinoma. Eur J Endocrin. 1998;138:249– 252
- Pacini F, Lippi F, Formica N, et al. Therapeutic doses of iodine-131 reveal undiagnosed metastases in patients with detectable serum thyroglobulin levels. J Nucl Med. 1987:28:1888-1891.
- Schlumberger M, Arcangioli O, Piekarski JD, Tubiana M, Parmentier C. Detection and treatment of lung metastases of differentiated thyroid carcinoma in patients with normal chest x-rays. J Nucl Med. 1988;29:1790-1794.
- Pineda JD, Lee T, Am K, Reynolds JC, Robbins J. Iodine-131 therapy for thyroid cancer patients with elevated thyroglobulin and negative diagnostic scan. J Clin Endocrin Metab. 1995;80:1488-1492.
- Schlumberger MJ. Papillary and follicular thyroid carcinoma. N Engl J Med. 1998;338:297–306.

- Dadparvar S, Chevres A, Tulchinsky M, Krishna-Badrinath L, Khan AS, Sizofski WJ. Clinical utility of technetium-99m methoxisobutylisonitrile imaging in differentiated thyroid carcinoma: comparison with thallium-201 and iodine-131 scintigraphy and serum thyroglobulin quantitation. Eur J Nucl Med. 1995;22:1330–1338.
- Unal S, Menda Y, Adalet I, et al. Thallium-201, technetium-99m-tetrofosmin and iodine-131 in detecting differentiated thyroid carcinoma metastases. J Nucl Med. 1998;39:1897-1902.
- Klain M, Maurea S, Lastoria S, et al. Technetium-99m-tetrofosmin imaging of differentiated mixed thyroid cancer. J Nucl Med. 1995;36:2248-2251.
- Lind P, Gallowitsch HJ, Langsteger W, et al. Technetium-99m-tetrofosmin whole-body scintigraphy in the follow-up of differentiated thyroid carcinoma. J Nucl Med. 1997;38:348-352.
- Miyamoto S, Kasagi K, Misaki T, Alam MS, Konishi J. Evaluation of technetium-99m-MIBI scintigraphy in metastatic differentiated thyroid carcinoma. J Nucl Med. 1997;38:352-356.