RAO to 45° LPO arc is used for the 180° acquisition. There are obvious differences between 180° and 360° images in the right-posterior region of the phantom patient. These simulation and experimental phantom results are consistent with those reported from a clinical study which compared filtered 180° and 360° images using ^{99m}Tc-sestamibi and found no significant difference between 180° and 360° images with respect to either the diagnostic accuracy or defect contrast (18).

ACKNOWLEDGMENTS

This work was partially supported by the Public Health Grants #CA50539 and #CA39463 and by American Heart Association Grant-in-Aid #93010880. This work also was supported during the tenure of an Established Investigatorship from the American Heart Association for Dr. Hasegawa. The contents of this work are solely the responsibility of its authors and do not necessarily represent the official views of the Public Health Service or the American Heart Association.

REFERENCES

- Coleman RE, Jaszczak RJ, Cobb FR. Comparison of 180° and 360° data collection in thallium-201 imaging using SPECT. J Nucl Med 1982;23:655-660.
- Eisner RL, Nowak DJ, Pettigrew R, Fajman W. Fundamentals of 180° acquisition and reconstruction in SPECT imaging. J Nucl Med 1986;27:1717–1728.
- Go RT, MacIntyre WJ, Houser TS, et al. Clinical evaluation of 360° and 180° data sampling techniques for transaxial SPECT thallium-201 myocardial perfusion imaging. J Nucl Med 1985;26:695-706.
- Hoffman EJ. 180° compared with 360° sampling in SPECT [Editorial]. J Nucl Med 1982;23:745-746.
- 5. Knesaurek K, King MA, Glick SJ, Penney BC. Investigation of causes of geometric

- distortion in 180° and 360° angular sampling in SPECT. J Nucl Med 1989;30:1666-1675.
- Tamaki N, Mukai T, Ishii Y, et al. Comparative study of thallium emission myocardial tomography with 180° and 360° data collection. J Nucl Med 1982;23: 661-666.
- Nuyts J, Dupont P, Van den Maegdenbergh V, et al. A study of heart-liver artifact in emission tomography. J Nucl Med 1995;36:133-139.
- LaCroix KJ, Tsui BMW, Hasegawa BH. Comparison of 180° and 360° reconstruction with non-uniform attenuation compensation for ²⁰¹Tl SPECT. IEEE Trans Nucl Sci 1995;42:1276-1281.
- Lange K, Carson R. EM reconstruction algorithms for emission and transmission tomography. J Comput Assist Tomogr 1984;8:306-316.
- Shepp LA, Vardi Y. Maximum likelihood reconstruction for emission tomography. IEEE Trans Med Imaging 1985;MI-1:113-122.
- Tsui BMW, Terry JA, Gullberg GT. Evaluation of cardiac cone-beam single photon emission computed tomography using observer performance experiments and receiver operating characteristic analysis. *Invest Radiol* 1993;28:1101-1112.
- Bradley-Moore PR, Lebowitz E, Greene MW, Atkins HL, Ansari AN. Thallium-201 for medical use. II: biological behavior. J Nucl Med 1975;16:156-160.
- Harrison R, Vannoy S, Haynor D, et al. Preliminary experience with the photon history generator module of a public-domain simulation system for emission tomography. In: L. Klaisner, ed. *IEEE Nuclear Science Symposium and Medical Imaging Conference*. San Francisco; IEEE: 1993;2:1154-1158.
- Meikle S, Dahlbom M, Cherry S. Attenuation correction using count-limited transmission data in positron emission tomography. J Nucl Med 1993;34:143– 150.
- Tsui BMW, Zhao X, Lalush D, et al. Pitfalls of attenuation compensation and their remedies in cardiac SPECT [Abstract]. J Nucl Med 1994;35(suppl):115P.
- Li J, Tsui BMW, Welch A, Frey EC, Gullberg GT. Energy window optimization in simultaneous technetium-99m TCT and thallium-201 SPECT data acquisition. *IEEE Trans Nucl Sci* 1995;42:1207-1213.
- Wilson D. Noise and resolution properties of filtered backprojection and ML-EM reconstructed SPECT images [PhD dissertation]. Chapel Hill, NC; The University of North Carolina at Chapel Hill; 1994.
- Ficaro EP, Pitt SR, Wawrzynski PE, Rose PA, Corbett, JR. Diagnostic accuracy of 180° and 360° reconstructions for uncorrected and attenuation corrected Tc-99m cardiac SPECT [Abstract]. J Nucl Med 1996;37(suppl):81P.

Erratum

Due to a printer error, Figures 1A and 2A in the article, "Diagnosis of Recurrent Glioma with SPECT and Iodine-123-α-Methyl Tyrosine" by Kuwert et al. (*J Nucl Med* 1998;39:23–27) were reversed. The images are reprinted correctly below.

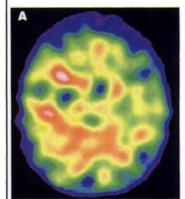

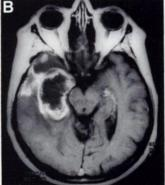

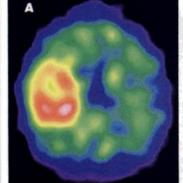

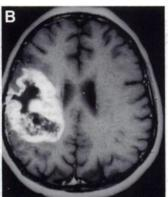

FIGURE 1. Minor IMT uptake in the contrast-enhancing rim of a postsurgical defect (A; transaxial) presented together with the corresponding postgadolinium T1-weighted MRI scan (B) in a patient without clinical deterioration during 13 mo of follow-up after surgery for a glioma IV (Patient 7; IMT uptake ratio = 1.49). The SPECT image is calibrated to its own maximum, with white and red indicating the highest values.

FIGURE 2. Marked IMT uptake in the contrast-enhancing rim of a postsurgical defect (A; transaxial) presented together with the corresponding T1-weighted postgadolinium MRI scan (B) in a patient with recurrence of a glioma IV (Patient 24; IMT uptake ratio = 2.24).