The Journal of Nuclear Medicine

JINM

Volume 38, Number 10 • October 1997



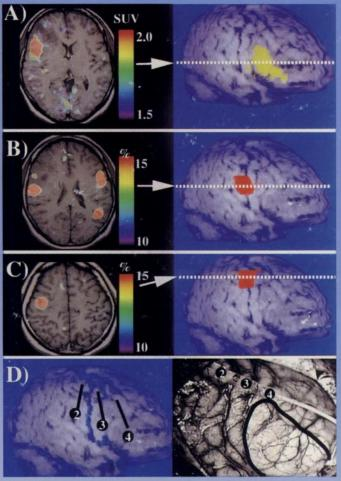

Correlation between original axial image and three-dimensional cortical surface images (A,B,C) and correspondence between three-dimensional surface image and intraoperative photo (D) in a 30-yr-old woman with right frontal lobe astrocytoma. See pages 1563-1568.



The Official Publication of the Society of Nuclear Medicine, Inc.