Erratum

Due to a production error, the bottom panels in Figures 1 and 2 in "Reversible Cerebral Perfusion Abnormalities Associated with Cyclosporine Therapy in Orthotopic Liver Transplantation" by Lorberboym et al. (March 1996, pages 467–469) were transposed. The corrected images are printed below.

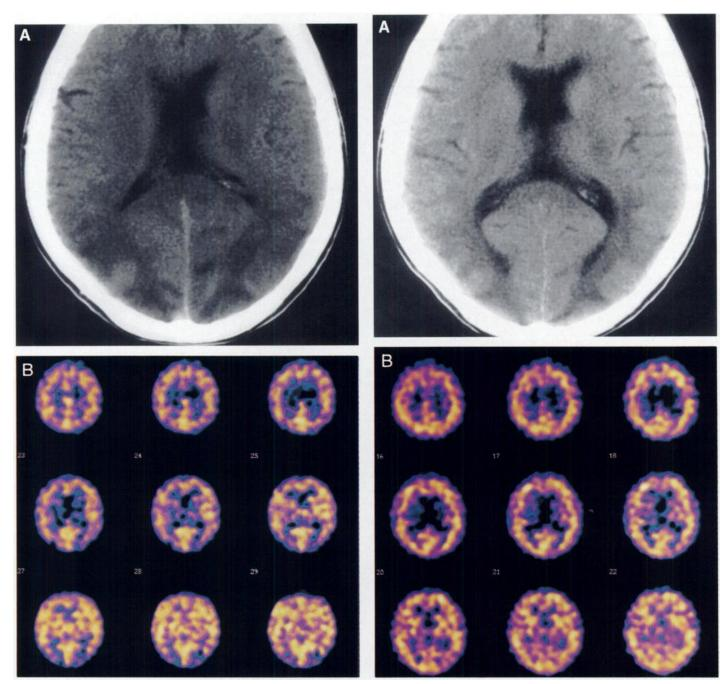

FIGURE 1. (A) Noncontrast CT shows symmetrical low density in the white matter of the parieto-occipital regions bilaterally. (B) Representative transaxial slices from the initial ⁹⁹TC-HMPAO SPECT performed 4 days later show moderately and symmetrically reduced perfusion to both parieto-occipital lobes.

FIGURE 2. (A) Noncontrast CT performed 2 wk later reveals only minimal resolution of white matter abnormality in parieto-occipital area. (B) Representative transaxial slices from the follow-up ^{99m}Tc-HMPAO study show almost complete resolution of the previous abnormalities with only mildly reduced perfusion in the left occipital lobe.