The Journal of Nuclear Medicine

JNM

Volume 37, Number 5 • May 1996

Nuclear Cardiology 1996

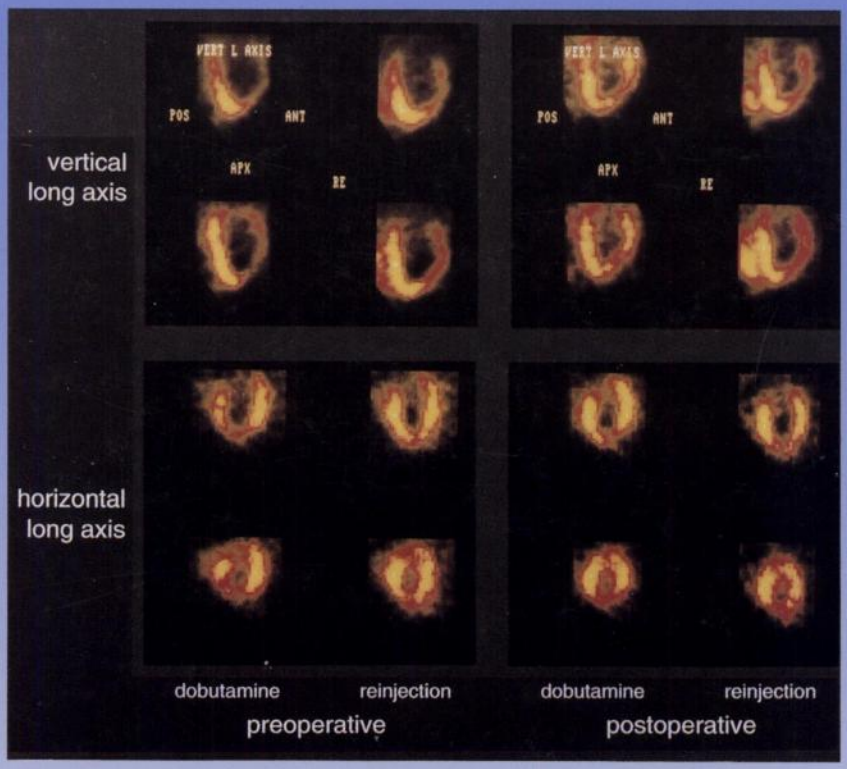

Dobutamine and reinjection ^{201}Tl SPECT images of the long-axis slices show a partially reversible apical defect in the preoperative scan which was absent in the postoperative scan. See pages 748-751.

The Official Publication of
the Society of Nuclear Medicine, Inc.