

---

The Journal of Nuclear Medicine

---

# JNMI

---

Volume 37, Number 2 • February 1996

---



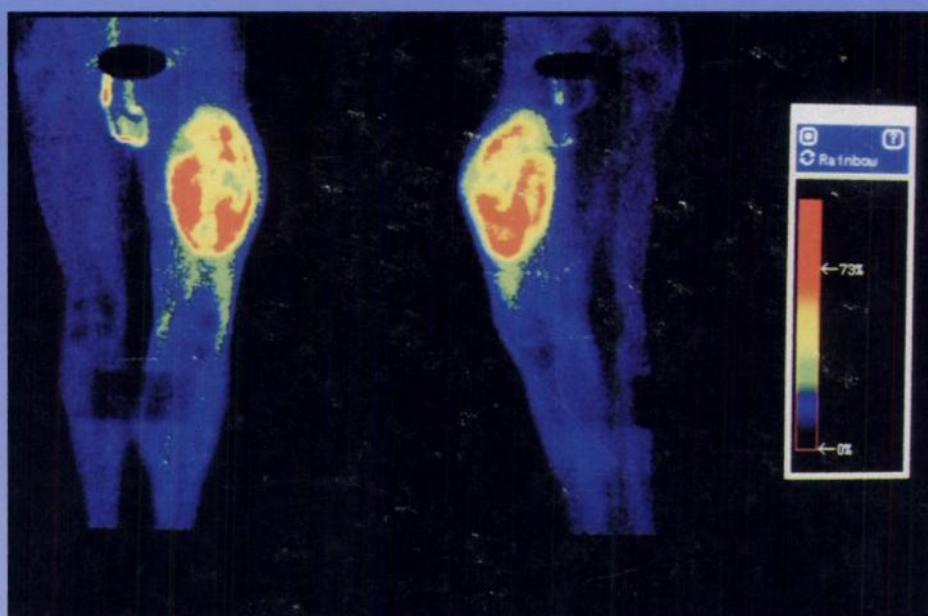

Inhomogenous [ $^{18}\text{F}$ ]-FDG uptake in a high-grade fibrosarcoma of the left thigh. See pages 257-261.



The Official Publication of  
the Society of Nuclear Medicine, Inc.

---