## The Journal of Nuclear Medicine

## JINI

Volume 36, Number 9 • September 1995



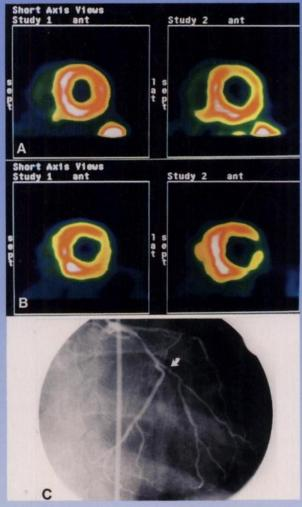

Dipyridamole-82Rb PET imaging at 1 and 3 months postangioplasty and coronary angiogram in a patient with clinical restenosis. See pages 1553-1560.



The Official Publication of the Society of Nuclear Medicine, Inc.