The Journal of Nuclear Medicine

JNMI

Volume 36, Number 8 • August 1995



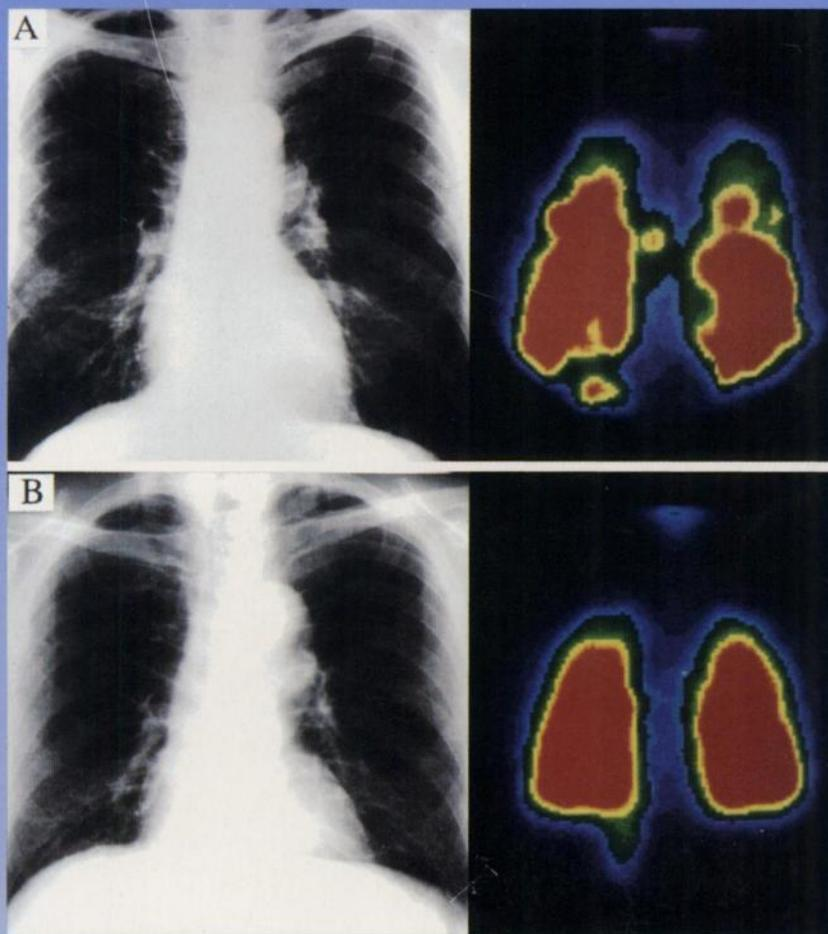

Chest roentgenogram and aerosol inhalation cine-scintigraphy in a 65-yr-old man with diffuse panbronchiolitis before (A) and after (B) low-dose, long-term erythromycin therapy. See pages 1355-1362.



The Official Publication of
the Society of Nuclear Medicine, Inc.
