

JNM



Official Publication of
the Society of Nuclear Medicine

SNM NEWSLINE

- 14N Society Sues NRC Over Radiopharmacy Rule**
Deborah Kotz
- 16N Nuclear Medicine Researchers Scale to New Heights**
- 18N Government Relations Update: Reimbursement Proposals Aim to Put More Money in Physicians' Pockets**
Sandra K. Bilko and Robert Wilbur
- 22N News Briefs: Nuclear Scans Reduce Costs; New Company Heads Washington Office; Men are from Mars, Women from Venus; DOE Panel Seeks to Shrink Labs**

COMMENTARY

- 359 Cerebral Perfusion Imaging Tracers for SPECT: Which One to Choose?**
J.L. Moretti, M. Caglar and P. Weinmann

HUMAN STUDIES

- 364 Lung Scan Evaluation of Thrombolytic Therapy for Pulmonary Embolism**
J. Anthony Parker, David E. Drum, Michael L. Feldstein and Samuel Z. Goldhaber
- 369 Editorial: Defining a Role for Thrombolytic Therapy in the Management of Pulmonary Embolism**
Harold I. Palevsky, Abass Alavi and Bruce W. Zukerberg
- 371 Measurement of Regional Pulmonary Blood Flow with PET**
Daniel P. Schuster, James D. Kaplan, Karen Gauvain, Michael J. Welch and Joanne Markham
- 378 Assessment of Disease Severity in Parkinsonism with Fluorine-18-Fluorodeoxyglucose and PET**
David Eidelberg, James R. Moeller, Tatsuya Ishikawa, Vijay Dhawan, Phoebe Spetsieris, Thomas Chaly, William Robeson, J. Robert Dahl and Donald Margouleff
- 384 Regional Analysis of D2 Dopamine Receptors in Parkinson's Disease Using SPECT and Iodine-123-Iodobenzamide**
Stephen E. Nadeau, Margaret W. Couch, C. Lindsay Devane and Shailendra S. Shukla

- 394 Technetium-99m-HMPAO SPECT Cerebral Blood Flow Study in Children with Craniosynostosis**
Amita Sen, Pankaj Dougal, Ajit Kumar Padhy, Anish Bhattacharya, Rakesh Kumar, Chandrasekhar Bal, Minu Bajpai, Madhu Bharadwaj, Dilip Kumar Mitra and Amar Kumar Basu
- 399 Crossed Cerebellar Diaschisis: Analysis of Iodine-123-IMP SPECT Imaging**
Leo G. Flores II, Shigemi Futami, Hiroaki Hoshi, Shigeki Nagamachi, Takashi Ohnishi, Seishi Jinnouchi and Katsushi Watanabe
- 403 Somatostatin Receptor Scintigraphy in Central Nervous System Tumors: Role of Blood-Brain Barrier Permeability**
Andreas R. Haldemann, Helmuth Rösler, Alain Barth, Beatrice Waser, Livia Geiger, Nelson Godoy, Regula V. Markwalder, Rolf W. Seiler, Michael Sulzer and Jean-Claude Reubi
- 411 In Vivo Protein Synthesis Rate Determination in Primary or Recurrent Brain Tumors Using L-[1-¹⁴C]-Tyrosine and PET**
A.T.M. Willemsen, A. van Waarde, A.M.J. Paans, J. Pruim, G. Luurtsema, K.G. Go and W. Vaalburg
- 420 Radiolabeled Chimeric Anti-CEA Monoclonal Antibody Compared with the Original Mouse Monoclonal Antibody for Surgically Treated Colorectal Carcinoma**
Franz Buchegger, Jean-Pierre Mach, André Pèlerin, Michel Gillet, Charles-André Vogel, Thierry Buclin, Jean-Etienne Ryser, Bernard Delaloye and Angelika Bischof Delaloye
- 430 Comparison of Complete Versus Fragmented Technetium-99m-Labeled Anti-CEA Monoclonal Antibodies for Immunoscintigraphy in Colorectal Cancer**
Thomas M. Behr, Wolfgang S. Becker, Hans-J. Bair, Michael W. Klein, Christine M. Stühler, Klaus P. Cidlinsky, Christian W. Wittekind, Johannes R. Scheele and Friedrich G. Wolf
- 442 Iodine-131 Therapy of Hyperthyroidism in Pediatric Patients**
James D. Clark, Michael J. Gelfand and Abdelhamid H. Elgazzar
- 446 Gallium-67 Scintigraphy in Lymphoma with Bone Involvement**
Rachel Bar-Shalom, Ora Israel, Ron Epelbaum, Nissim Haim, Myriam Ben-Arush, Menachem Ben-Shachar, Michelle Levirov, Diana Gaitini, Simona Ben-Haim, Eliat Even-Sapir, Gerald M. Kolodny and Dov Front
- 451 Esophageal Hypomotility in Primary and Secondary Raynaud's Phenomenon: Comparison of Esophageal Scintigraphy with Manometry**
Abraham J. Limburg, Henk Beekhuis, Andries J. Smit, Cees G.M. Kallenberg, Do A. Piers and Jan H. Kleibeuker
- 456 Myocardial Glucose Metabolism in Noninsulin-Dependent Diabetes Mellitus Patients Evaluated by FDG-PET**
Tohru Ohtake, Ikuo Yokoyama, Toshiaki Watanabe, Toshimitsu Momose, Takashi Serezawa, Junichi Nishikawa and Yasuhiro Sasaki

CASE REPORTS

464 Osseous and Central Nervous System Sarcoidosis: Scintigraphic and Radiographic Findings

Diane C. Sweeney and James C. Roberson

467 Scintigraphic Pitfalls in Giant Parathyroid Glands

Anton Staudenherz, Dikran Telfeyan, Erich Steiner, Bruno Niederle, Thomas Leitha and Kurt Kletter

470 Reversible Hypoperfusion of the Cerebral Cortex in Normal-Pressure Hydrocephalus on Technetium-99m-HMPAO Brain SPECT Images After Shunt Surgery

Wei-Jen Shih and Erol Tasdemiroglu

474 Absent Uptake on Hepatobiliary Scintigraphy in Hepatic Lobar Infarction from Portal Vein Occlusion in Cholangiocarcinoma

Lane F. Donnelly, Hiroshi Nishiyama and Michael Milstein

LABORATORY STUDIES

476 Myocardial Technetium-99m-Teboroxime Uptake during Adenosine-Induced Hyperemia in Dogs with Either a Critical or Mild Coronary Stenosis: Comparison to Thallium-201 and Regional Blood Flow

David K. Glover, Mirta Ruiz, Elizabeth E. Bergmann, Juris P. Simanis, William H. Smith, Denny D. Watson and George A. Beller

484 Methionine Uptake by Tumor Tissue: A Microautoradiographic Comparison with FDG

Roko Kubota, Kazuo Kubota, Susumu Yamada, Maso Tada, Toshihiro Takahashi, Ren Iwata and Nobuaki Tamahashi

493 High-Resolution PET in Cats: Application of a Clinical Camera to Experimental Studies

W.-D. Heiss, K. Wienhard, R. Graf, J. Löttgen, U. Pietrzyk and R. Wagner

499 Frozen Section Microautoradiography in the Study of Radionuclide Targeting: Application to Indium-111-Oxine-Labeled Leukocytes

Matthew R.B. Puncher and Philip J. Blower

METHODOLOGY

506 Attenuation Correction in Cardiac SPECT without a Transmission Measurement

Jerold W. Wallis, Tom R. Miller and Paul Koppel

513 Gallium-67 Complexes as Radioactive Markers to Assess Gastric and Colonic Transit

Johan C. Bellen, Barry E. Chatterton, Stan Penglis and Chris Tsopelas

518 Quantitative Double-Tracer Autoradiography with Tritium and Carbon-14 Using Imaging Plates: Application to Myocardial Metabolic Studies in Rats

Yuriko Yamane, Nobumasa Ishide, Yutaka Kagaya, Daiya Takeyama, Nobuyuki Shiba, Masanobu Chida, Yohei Sekiguchi, Tetsuji Nozaki, Tatsuo Ido and Kunio Shirato

FIRST IMPRESSIONS

A 37-yr-old woman was referred for a bone scan to diagnose bilateral knee pain. What is your diagnosis?
For acquisition information, turn to page 393.



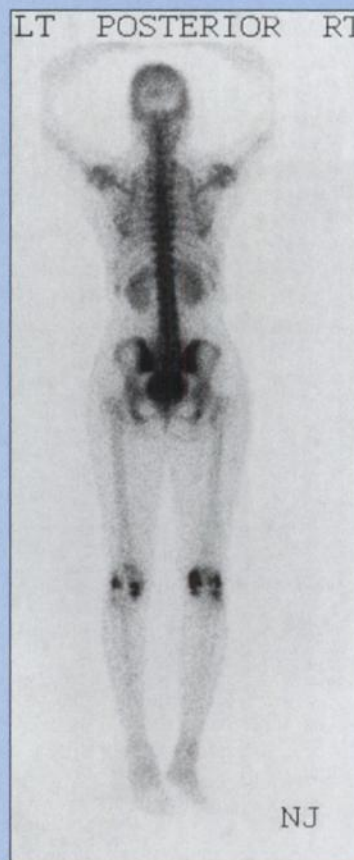

525 Simplified Multidose Preparation of Iodine-123- β -CIT: A Marker for Dopamine Transporters

Yolanda Zea-Ponce, Ronald M. Baldwin, Marc Laruelle, Shaoyin Wang, John L. Neumeyer and Robert B. Innis

DEPARTMENTS

530 New Products

32A Calendar

35A Classified Advertising

36A JNM Direct Response