
The Journal of Nuclear Medicine

JNM

Volume 35, Number 8 • August 1994



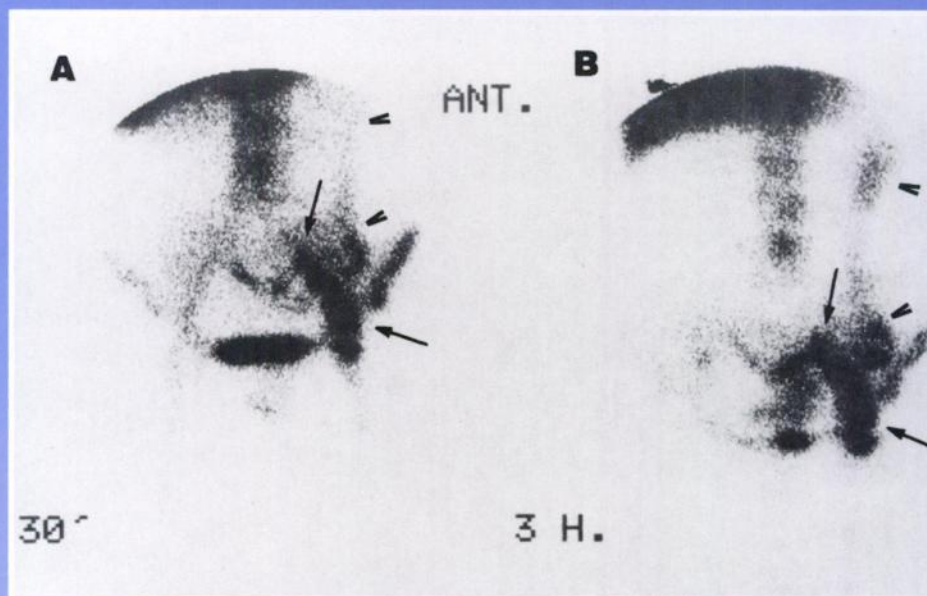

Static images of an infected aorto bifemoral graft and ischemic colitis at 30 min (A) and 3 hr (B) using ^{99m}Tc -HMPAO-labeled leukocytes. See pages 1303-1307.



The Official Publication of
The Society of Nuclear Medicine, Inc.
