

---

The Journal of Nuclear Medicine

---

# JNM

---

Volume 35, Number 6 • June 1994

---



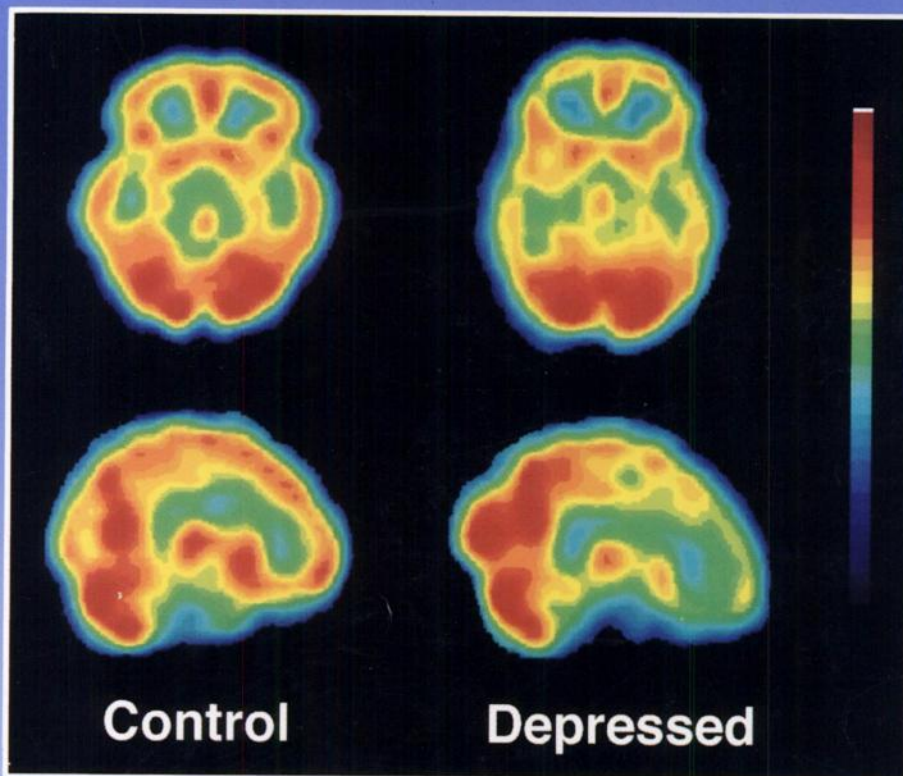

Axial (upper images) and sagittal (lower images) views of  $^{99m}\text{Tc}$ -HMPAO SPECT images from a depressed patient and an age-matched, sex-matched, nondepressed control. See pages 929-934.



---

The Official Publication of  
The Society of Nuclear Medicine, Inc.

---