

JNM



Official Publication of
The Society of Nuclear Medicine

SNM NEWSLINE

- 9N Heart of the Matter**
Stanley J. Goldsmith, MD
- 10N Health Care Reform, Restructuring Predominate at Mid-Winter Meeting**
- 11N Guidelines for Developing Guidelines**
- 15N About the Cover**
- 17N An Update on Radiopharmaceuticals for Myocardial Perfusion Imaging**
E. Gordon DePuey, MD
- 20N New Instrumentation for Cardiovascular Nuclear Medicine**
James R. Galt, PhD

HUMAN STUDIES

- 535 Biokinetics of Thallium-201 in Normal Subjects: Comparison Between Adenosine, Dipyridamole, Dobutamine and Exercise**
Jaetae Lee, Shung C. Chae, Kyubo Lee, Jaekyeong Heo and Abdulmassih S. Iskandrian
- 542 Comparative Feasibility of Separate or Simultaneous Rest Thallium-201/Stress Technetium-99m-Sestamibi Dual-Isotope Myocardial Perfusion SPECT**
Hosen Kiat, Guido Germano, John Friedman, Kenneth Van Train, Gerrard Silagan, Fan Ping Wong, Jamshid Maddahi and Daniel Berman
- 549 Sequential Dual-Isotope SPECT Imaging with Thallium-201 and Technetium-99m-Sestamibi**
Jaekyeong Heo, Ira Wolmer, Jeffrey Kegel and Abdulmassih S. Iskandrian
- 556 Prognostic Value of Normal Technetium-99m-Sestamibi Cardiac Imaging**
Kenneth A. Brown, Eric Altland and Michaelanne Rowen
- 558 Effects of Time Discrepancies Between Input and Myocardial Time-Activity Curves on Estimates of Regional Myocardial Perfusion with PET**
Pilar Herrero, Judy J. Hartman, Martha J. Senneff and Steven R. Bergmann
- 567 Editorial: Whither Water?**
Stephen L. Bacharach and Richard E. Carson
- 569 Significance of Defect Severity in Technetium-99m-MIBI SPECT at Rest to Assess Myocardial Viability: Comparison with Fluorine-18-FDG PET**
Carsten Althoefer, Juergen vom Dahl, Maik Biedermann, Rainer Uebis, Ilja Beilin, Florence Sheehan, Peter Hanrath and Udalrich Buell

- 575 Clinical Utility of Technetium-99m-Teboroxime Myocardial Washout Imaging**

Milena J. Henzlova and Josef Machac

- 580 Comparison of Technetium-99m-Q3 and Thallium-201 for Detection of Coronary Artery Disease**

Myron C. Gerson, Jennifer Lukes, Edward Deutsch, Danuta Biniakiewicz, Lee C. Washburn, Abdelhamid H. Elgazzar, R.C. Elder and Richard A. Walsh

- 587 Technetium-99m-Tetrofosmin Myocardial Imaging: A Comparison with Thallium-201 and Angiography**

Pierre Rigo, Brigitte Leclercq, Roland Itti, Avijit Lahiri and Simon Braat

- 594 Myocardial Tomography Using Technetium-99m-Tetrofosmin to Evaluate Coronary Artery Disease**
Nagara Tamaki, Norio Takahashi, Masahide Kawamoto, Tatsuo Torizuka, Eiji Tadamura, Yoshiharu Yonekura, Kazumi Okuda, Ryuji Nohara, Shigetake Sasayama and Junji Konishi

MULTICENTER TRIALS

- 601 A Multicenter Trial on Interobserver and Intraobserver Reproducibility of Segmental Scoring of Thallium-201 Planar Myocardial Imaging Before and After Reinjection**
Marco Brambilla, Eugenio Inglese, Giorgio Cannizzaro, Maurizio Dondi, Roberto Sara, Francesco Arrigo and Gian Luigi Tarolo on behalf of the Italian Group of Nuclear Cardiology
- 609 Multicenter Trial Validation for Quantitative Analysis of Same-Day Rest-Stress Technetium-99m-Sestamibi Myocardial Tomograms**
Kenneth F. Van Train, Ernest V. Garcia, Jamshid Maddahi, Joseph Areeda, C. David Cooke, Hosen Kiat, Gerrard Silagan, Russell Folks, John Friedman, Lisa Matzer, Guido Germano, Tim Bateman, Jack Ziffer, E. Gordon DePuey, Darlene Fink-Bennett, Karen Cloninger and Daniel S. Berman

CASE REPORTS

- 619 Significant Gastric Reflux of Technetium-99m-MIBI in SPECT Myocardial Imaging**
Gordon W. Middleton and John H. Williams
- 621 Improved Detection of Viable Myocardium with Thallium-201 Reinjection in Chronic Coronary Artery Disease: Comparison with Technetium-99m-MIBI Imaging**
Simone Maurea, Alberto Cuocolo, Emanuele Nicolai and Marco Salvatore
- 625 Extended Acquisition for Minimizing Attenuation Artifact in SPECT Cardiac Perfusion Imaging**
Timothy M. Bateman, Vladimir V. Kolobrodov, Aleksey P. Vasin and James H. O'Keefe, Jr.

LABORATORY STUDIES

- 628 Receptor Imaging with Atrial Natriuretic Peptide Part 1: High Specific Activity Iodine-123-Atrial Natriuretic Peptide**
Raymond Lambert, Roland Willenbrock, Johanne Tremblay, Gary Bavaria, Yves Langlois, Keith Hogan, Daniel Tartaglia, Richard J. Flanagan and Pavel Hamet

638 Defects on SPECT Perfusion Images Can Occur Due to Abnormal Segmental Contraction

Robert L. Eisner, L. Susan Schmarkey, Sharon E. Martin, Daniel Carey, Marquis A. Worthy, Tsann H. Chu, Steven F. Horowitz and Randolph E. Patterson

644 A Count-Based Radionuclide Method for Volume Quantitation Using Conjugate Imaging and an External Reference Source: Theoretical Consideration and Phantom Study

Chi-Kwan Yen, Aileen D. Lim and Robert J. Lull

652 Comparison of Americium-241 and Technetium-99m as Transmission Sources for Attenuation Correction of Thallium-201 SPECT Imaging of the Heart

Edward P. Ficaro, Jeffrey A. Fessler, W. Leslie Rogers and Markus Schwaiger

664 Technetium-99m-Tetrofosmin to Assess Myocardial Blood Flow: Experimental Validation in an Intact Canine Model of Ischemia

Albert J. Sinusas, QingXin Shi, Mitchell T. Saltzberg, Peter Vitols, Diwaker Jain, Frans J.Th. Wackers and Barry L. Zaret

SPECIAL CONTRIBUTION

672 Guest Editorial: Cardiovascular Nuclear Medicine: State-of-the-Art

Jamshid Maddahi

I. The Role of Nuclear Techniques for Detection and Evaluation of Coronary Artery Disease (CAD)

674 Myocardial Perfusion Imaging with Thallium-201

George A. Beller

683 Myocardial Perfusion Imaging with Technetium-99m-Sestamibi: Comparative Analysis of Available Imaging Protocols

Daniel S. Berman, Hosen S. Kiat, Kenneth F. Van Train, Guido Germano, Jamshid Maddahi and John D. Friedman

689 Myocardial Perfusion Imaging with Technetium-99m-Teboroxime

Lynne L. Johnson

693 Myocardial Perfusion Imaging with PET

Markus Schwaiger

699 How to Detect and Avoid Myocardial Perfusion SPECT Artifacts

E. Gordon DePuey, III

II. The Role of Radionuclide Techniques in Evaluation of Prognosis in CAD

703 The Role of Stress Redistribution Thallium-201 Myocardial Perfusion Imaging in Evaluating Coronary Artery Disease and Perioperative Risk

Kenneth A. Brown

707 Role of Thallium-201 and PET Imaging in Evaluation of Myocardial Viability and Management of Patients with Coronary Artery Disease and Left Ventricular Dysfunction

Jamshid Maddahi, Heinrich Schelbert, Richard Brunken and Marcelo Di Carli

FIRST IMPRESSIONS

A 71-year old woman with atypical chest pain. For acquisition information, turn to page 637.



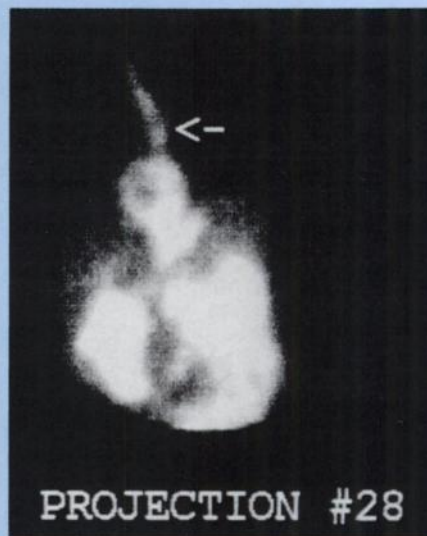

716 Dobutamine Myocardial Perfusion Imaging

Mario S. Verani

721 The Role of Radionuclide Ventriculography in the Assessment of Prognosis in Patients with CAD

Steven C. Port

III. Exercise Versus Pharmacologic Stress in Conjunction with Myocardial Perfusion

726 Exercise Myocardial Perfusion Imaging

Frans J.Th. Wackers

730 Dipyridamole Myocardial Perfusion Imaging

Jeffrey A. Leppo

734 Adenosine Myocardial Perfusion Imaging

Abdulmassih S. Iskandrian

737 Exercise and Pharmacologic Stress Testing for Prognosis After Acute Myocardial Infarction

Mario S. Verani

COMMENTARY

740 The Role of Clinical Data in Interpretation of Perfusion Images

Michael Simons, J. Anthony Parker, James E. Udelson and Ernesto V. Gervino

DEPARTMENTS

742 Calendar

33A Classified Advertising

35A JNM Direct Response