

JNM



Official Publication of
The Society of Nuclear Medicine

SNM NEWSLINE

- 9N** Amid Uncertainty, DOE Molybdenum Plan Advances Slowly
J. Rojas-Burke
- 10N** Competing for DOE Research Dollars
- 12N** GAO Scrutinizing Federal Isotope Supply Effort
- 15N** News Briefs: Companies Clash over Technicare Technology; Thwarting Attacks on Animal Research; Scientific Exhibit Prizes; Charting the Impact of Medicare Reform

HUMAN STUDIES

- 181** The Scintigraphic Appearance of Alzheimer's Disease: A Prospective Study Using Technetium-99m-HMPAO SPECT
B. Leonard Holman, Keith A. Johnson, Basem Gerada, Paulo A. Carvalho, and Andrew Satin
- 186** Comparison of Same-Day Protocols Using Technetium-99m-Sestamibi Myocardial Imaging
Jaekyeong Heo, Jeffrey Kegel, Abdulmassih S. Iskandrian, Virginia Cave, and Basil B. Iskandrian
- 192** Is [^{11}C]Putrescine Useful as a Brain Tumor Marker?
Emile M. Hiesiger, Joanna S. Fowler, Jean Logan, Jonathan D. Brodie, Robert R. MacGregor, David R. Christman, and Alfred P. Wolf
- 200** Editorial: Carbon-11-Putrescine: Back to the Drawing Board
D.A. Rottenberg
- 202** Prognostic Significance of Late Imaging Results in Technetium-99m-Labeled Red Blood Cell Gastrointestinal Bleeding Studies with Early Negative Images
Arnold F. Jacobson and Manuel D. Cerqueira

LABORATORY STUDIES

- 208** Detection of Abnormal Cardiac Adrenergic Neuron Activity in Adriamycin-Induced Cardiomyopathy with Iodine-125-Metalodobenzylguanidine
Shigetoshi Wakasugi, Akira Wada, Yoshihisa Hasegawa, Shunichi Nakano, and Nobuhiko Shibata
- 215** Editorial: Adriamycin, Congestive Cardiomyopathy, and Metalodobenzylguanidine
Arnold Strashun

- 223** Myocardial Distribution of Indium-111-Antimyosin Fab and Technetium-99m-Sestamibi in Experimental Nontransmural Infarction
Andreas J. Morguet, Dieter L. Munz, Hermann H. Klein, Sibylle Pich, Anne Conrady, Klaus Nebandahl, Heinrich Kruezer, and Dieter Enrich
- 229** Editorial: Transmural Uptake of Perfusion Tracers and Infarct-Specific Tracers
Lynne L. Johnson
- 231** Radiolocalization of Neuroblastoma Xenografts with Chimeric Antibody chCE7
I. Novak-Hofer, H.P. Amstutz, A. Haldemann, K. Blaser, J. J. Morgenthaler, P. Bläuenstein, P.A. Schubiger
- 237** Contrast Material Iodides: Potential Effects on Radioactive Iodine Thyroid Uptake
Andrew J. Laurie, Sandra G. Lyon, and Elliott C. Lasser
- 239** Ratio of Hepatic Arterial-to-Portal Venous Blood Flow—Validation of Radionuclide Techniques in an Animal Model
M.K. O'Connor, R.F. Krom, E.G. Carton, L. Sanchez-Urdazpal, J.E. Juni, D.M. Ferguson, and R.F. Wiesner

CASE REPORTS

- 246** Cerebral Blood Flow Imaging with Technetium-99m-HMPAO SPECT in a Patient with Chronic Subdural Hematoma: Relationship with Neuropsychological Test
Yoshinari Isaka, Masatoshi Imaizumi, Yoshihito Itoi, Keichi Ashida, and Kunio Horibe
- 248** Editorial: The Current Role of SPECT in Imaging Subdural Hematoma
James Provenzale
- 251** Myocardial Perfusion at Fatal Infarction: Location and Size of Scintigraphic Defects
K. Hvid-Jacobsen, J.T. Möller, E. Kjølner, S.L. Nielsen, U. Engel, S. Duus, I.L. Kanstrup, P.F. Jensen, J. Carlsen, and K. Skagen
- 254** Spread of Infectious Complications of Odontogenic Abscess Detected by Technetium-99m-HMPAO-Labeled WBC Scan of Occult Sepsis of the Intensive Care Unit
Chai-Hung Kao and Shyn-Jen Wang
- 256** False-Negative Morphine-Augmented Cholescintigraphy: A Case of Subacute Gallbladder Perforation
Dwight M. Achong, Joel S. Newman, and Elizabeth Oates
- 258** Large Focal Defect on Liver/Spleen Scan Caused by Fatty Liver and Masquerading as Neoplasm
Nanda Khedkar, Benjamin Pestika, Howard Rosenblate, and Charles Martinez
- 260** Embolization of Hepatic Arteriovenous Malformations Using Radiolabeled and Nonradiolabeled Polyvinyl Alcohol Sponge in a Patient with Hereditary Hemorrhagic Telangiectasia: Case Report
John H. Whiting, Jr., Kathryn A. Morton, Frederick L. Datz, Gregory G. Patch, Franklin J. Miller, Jr.
- 263** Renal Artery Stenosis in En-Bloc Pediatric Renal Transplant: Demonstration by Captopril-Enhanced Renal Scintigraphy
Ba D. Nguyen and Mustafa H. Adatepe

266 Segmental Branch Renal Artery Stenosis Diagnosed with Captopril Renography

Rohit Katial and Harvey A. Ziessman

CLINICOPATHOLOGIC CONFERENCES

269 Osteoid Osteoma: The Role of Radionuclide Bone Imaging, Conventional Radiography and Computed Tomography in Its Management

Tanya Bilchik, Sydney Heyman, Alan Siegel, and Abass Alavi

METHODOLOGY

272 Application of Artificial Neural Network to Computer-Aided Diagnosis of Coronary Artery Disease in Myocardial SPECT Bull's-Eye Images

Hiroshi Fujita, Tetsuro Katafuchi, Toshiisa Uehara, and Tsunehiko Nishimura

277 Absorbed Dose Calculations for Rapidly Growing Tumors

Roger W. Howell, Venkat R. Narra, and Dandamudi V. Rao

282 Radionuclide Hysterosalpingography with Technetium-99m-Pertechnetate: Application and Radiation Dose to the Ovaries

Kuang Tao A. Yang, Jung-Hsiang Chiang, Biau-Shione Chen, Chi-Hao Liang, Shing Fang Lee, and Sheuh-Chun Liao

287 Spatial Low Frequency Pattern Analysis in Positron Emission Tomography: A Study Between Normals and Schizophrenics

Alejandro V. Levy, Francisco Gomez-Mont, Nora D. Volkow, Juan F. Corona, Jonathan D. Brodie, and Robert Cancro

CONTINUING EDUCATION

296 Don't Confuse Me with Ethics: I Already Know What's Right

Andrew Taylor, Jr.

EDITORIAL

312 The Scintigraphic Appearance of Alzheimer's Disease: A Prospective Study Using Technetium-99m-HMPAO SPECT

Kenneth Davis

DEPARTMENTS

304 Letters to the Editor

23A Calendar

29A Classified Advertising

33A New Products

36A Index to Advertisers

FIRST IMPRESSIONS

A 56-yr-old woman with low back pain.
For acquisition information, please turn to page 303.



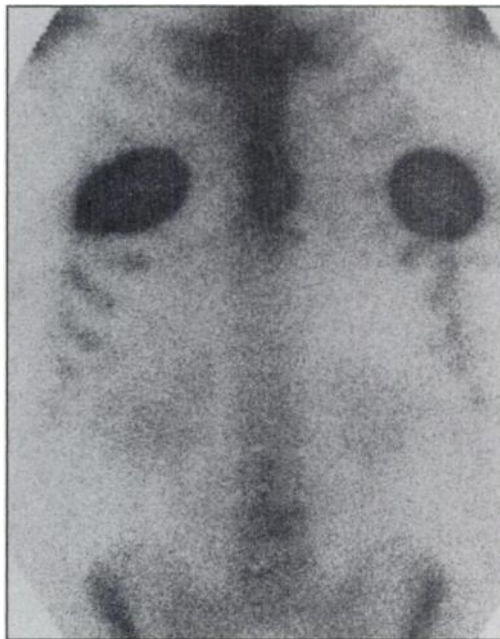

^{99m}Tc-MDP