Localization of Recurrent Medullary Thyroid Carcinoma with Technetium-99m-MethoxyisobutyInitrile Scintigraphy: A Case Report

C. Martin O'Driscoll, Fionnuala Baker, Michael J. Casey, and George J. Duffy

Department of Nuclear Medicine, St. Vincent's Hospital, Dublin, Ireland

This case report demonstrates the successful localization of metastatic medullary thyroid carcinoma with ^{99m}Tc-labeled methoxyisobutyInitrile (MIBI). Disease recurrence was initially localized using ²⁰¹Tl and by immunoscintigraphy with ¹¹¹In-labeled anti-carcinoembryonic antigen (anti-CEA) antibody fragments. Scintigraphy with ^{99m}Tc-MIBI yielded higher target-to-background ratios than ²⁰¹Tl or ¹¹¹In-anti-CEA. Technetium-99m-MIBI may be a useful agent in the localization of recurrent medullary thyroid carcinoma.

J Nucl Med 1991; 32:2281-2283

edullary thyroid carcinoma (MTC) is a relatively uncommon tumor derived from the parafollicular C-cells of the thyroid. These cells, which are neuroectodermal in origin are not involved in thyroid hormone synthesis, but secrete the hypocalcaemic hormone calcitonin. MTC accounts for 2%-12% of thyroid malignancies with an annual incidence of 35-60 new cases per million population (1). It may occur in sporadic or less commonly familial forms, when it may form part of a multiple endocrine neoplasia (MEN) syndrome. Radioimmunoassays for serum calcitonin and carcinoembryonic antigen (CEA) are used for early detection of disease recurrence, but localization of metastatic tissue can be difficult. Thallium-201 has been used to localize MTC metastases (2) and as the myocardial perfusion agent methoxyisobutylnitrile (MIBI) (Cardiolite, Du Pont, N. Billerica, MA) has some biologic properties similar to ²⁰¹Tl, we therefore postulated that ^{99m}Tc-MIBI might also localize MTC metastases. This case report details our initial patient study.

CASE REPORT

A 46-yr-old female with MTC diagnosed in 1988, underwent total thyroidectomy and modified block dissection of right cervical nodes. Twenty-one of 58 (36%) nodal specimens were histologically positive for tumor. Postoperatively, a small thyroid remnant was identified by [^{99m}Tc]pertechnate scanning and treated with an ablative dose of ¹³¹I. Serum CEA and calcitonin levels, which were elevated preoperatively, returned to the normal range after surgery. Postoperative surveillance was performed by clinical examination and serum CEA at 6-mo intervals. Serum CEA levels began to rise in early 1990 and serum calcitonin levels were also elevated. Repeated physical examination did not detect a site of recurrence.

A whole-body scintiscan was performed at 2 and 24 hr following intravenous injection of 74 MBq ¹²³I-metaiodobenzylguanidine (MIBG), but failed to detect metastases. Total-body scintigraphy started 30 min postinjection of 74 MBq ²⁰¹Tl-chloride revealed intense focal uptake anterolaterally in the left side of the root of the neck (Fig. 1A). Immunoscintigraphy was performed 96 hr postinjection of 1 mg anti-CEA F(ab')₂ fragment labeled with 120 MBq ¹¹¹In. Abnormal antibody uptake was once more seen in the lower left neck anterolaterally (Fig. 1B).

Informed consent was obtained prior to intravenous injection of 370 MBq 99mTc-MIBI. Anterior, posterior, and lateral planar images were obtained, starting at 30 min and SPECT images, starting 4 hr postinjection. A discrete "hot" lesion was seen in an area identical to that identified with ²⁰¹Tl and ¹¹¹In-anti-CEA scanning (Fig. 1C). SPECT also was performed 4 hr postinjection of ^{99m}Tc-MIBI. Two discreet "hot" lesions were seen, one lying superficially and a second immediately deep to the first (Fig. 1D). All imaging was performed on a GE 400 AC Starport gamma camera interfaced to an MDS A² nuclear medicine computer. Indium-111-anti-CEA scanning was performed with a mediumenergy collimator, otherwise a low-energy general-purpose collimator was used. Target-to-background (T:B) ratios were calculated using the average count rate per pixel in a region of interest including the tumor divided by the average count rate per pixel for a region in adjacent structures. The interval between scans was 3 wk in all cases. Technetium-99m-MIBI scanning was performed three days preoperation. Subsequently, non-contrast computed x-ray tomography of the neck was performed at 8-mm intervals from first cervical vertebra to first thoracic vertebra inclusive. Metastases were not detected.

At operation, a 2-cm diameter node was identified behind the sterno mastoid muscle. Frozen section examination confirmed that >90% of the node had been replaced by tumor. A modified neck dissection identified another node 1.4 cm in diameter lying

Received March 12, 1991; revision accepted July 22, 1991.

For reprints contact: George J. Duffy, MD, FRCPI, Nuclear Medicine Department, St. Vincent's Hospital, Elm Park, Dublin 4, Ireland.

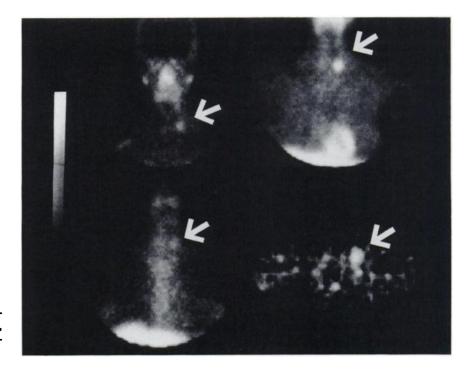

FIGURE 1. Anterior planar images obtained with ²⁰¹TI (A), ¹¹¹In-anti-CEA (B), ^{99m}Tc-MIBI (C), and SPECT transaxial image with ^{99m}Tc-MIBI (D).

deep to the internal jugular vein, which on histologic examination was completely replaced by tumor. Repeat planar scanning of the neck with ^{99m}Tc-MIBI and ²⁰¹Tl on postoperative Days 7 and 10, respectively, did not demonstrate residual abnormal accumulation.

DISCUSSION

Diagnosis and follow-up of MTC are facilitated by sensitive radioimmunoassays for CEA and calcitonin. Despite an aggressive histologic appearance the tumor may progress slowly and local recurrences, when identified, can be effectively dealt with surgically. Localization of tumor recurrence, however, is often difficult.

A variety of agents have been reported to be useful for MTC imaging, including MIBG, ²⁰¹Tl, ^{99m}Tc (pentavalent) dimercaptosuccinic acid and radiolabeled monoclonal whole antibodies or fragments (2).

While the binding of radiolabeled anti-CEA antibody to CEA surface antigens on tumors is highly specific, the quality of the scinti-images obtained depends on a number of additional factors, including tumor size, vascularity, capillary permeability, density of CEA surface antigens, tumor retention time of antibody/antigen complexes, as well as the many factors affecting background radioactivity.

Antibody fragments were used in this case since they have been reported to give better tumor penetration and faster blood-pool clearance resulting in improved T:B ratios (2). Successful imaging of MTC has been reported to be seen most often in patients with elevated serum CEA; tumors > 10 cm³; and when using SPECT imaging (2).

Thallium-201 chloride behaves as a potassium analogue and has been reported to accumulate in highly active cellular tissues which are well vascularized. In myocardial cells the accumulation of 201 Tl-chloride has been shown to occur both by active transport, using two Na/K ATPase binding sites, and by passive diffusion along concentration gradients (3). Since all metabolically active cells have Na/ K ATPase transmembrane transport systems it is likely that these uptake pathways are also present in tumor cells.

Although 99m Tc-MIBI has been observed to accumulate in some neoplastic lesions, including lung (4,5), thyroid (6) and brain (7) tumors, the precise mechanism of tumor localization is still unclear.

Intracellular accumulation of MIBI is promoted by negative transmembrane potentials and it has been proposed that malignant cells, by virtue of their increased metabolic rate, maintain greater negative mitochondrial and transmembrane potentials, thus enhancing intracellular accumulation of 99m Tc-MIBI (8).

In this patient, serum CEA and calcitonin levels indicated relapse. Thallium-201 and ¹¹¹In-anti-CEA scintigraphy both localized tumor in the lower left neck anterolaterally. Planar ^{99m}Tc-MIBI imaging also localized the tu-

TABLE 1 Target-to-Background Ratios		
¹¹¹ In-anti-CEA	1.32	
²⁰¹ TI	1.67	
^{99m} Tc-MIBI		
Planar at 30 min	2.26	
SPECT at 4 hr	1.30	

mor at the same site, but with a higher T:B ratio (Table 1). It is unclear why ^{99m}Tc-MIBI should give a higher T:B ratio than ²⁰¹Tl. Perhaps the partly lipophilic nature of the ^{99m}Tc-MIBI complex permits easier transmembrane passage than the hydrated ionic structure of the thallous cation.

Planar imaging with 99m Tc-MIBI failed to detect the 1.4 cm diameter node, a sensitivity similar to that reported for planar imaging with 201 Tl (9). The SPECT study provided more precise anatomical detail, as has previously been reported for 201 Tl imaging (9), and identified a lesion not seen on planar imaging, despite the unexpected decrease in T:B ratio that was observed between the time of planar imaging (30 min) and the time of SPECT imaging (4 hr), (Table 1). This rapid drop in T:B ratio suggests that MIBI retention in tumors may be quite different from the retention seen in myocardial cells.

Technetium-99m-MIBI combines the practical advantages of a kit-based ^{99m}Tc radiopharmaceutical with good T:B ratios and same-day imaging. This case suggests that it may be considered as an alternative radiopharmaceutical in the search for recurrent MTC.

ACKNOWLEDGMENT

We thank Professor Niall O'Higgins, FRCSI for referring the patient.

REFERENCES

- Young JL Jr., Percy CL, Asire AJ, Eds: Surveillance, epidemiology and end results: incidence and mortality data 1973-1977. Bethesda, MD: National Cancer Institute Monograph, 57 (NIH Publication No.). 1981; 81-2330.
- Hoefnagle CA, Delprat CC, Zanin D, Van der Schoot JB. New radionuclide tracers for the diagnosis and therapy of medullary thyroid carcinoma. *Clin Nucl Med* 1988;3:159-165.
- Strauss HW, Pitt B. Thallium-201 as a myocardial imaging agent. Semin Nucl Med 1977;7:49-58.
- Gassub UN, Sahweil A, Constantinides C et al. Uptake and kinetics of Tc-99m hexakis 2-methoxy isobutyl nitrile in benign and malignant lesions in the lungs. *Clin Nucl Med* 1989;14:333-340.
- Muller SP, Reiners C, Paas M et al. Technetium-99m MIBI and TI-201 uptake in bronchial carcinoma [Abstract]. J Nucl Med 1989;30:845.
- Muller ST, Guth-Tougelides B, Creutzig H. Imaging of malignant tumors with Tc-99m MIBI SPECT [Abstract]. J Nucl Med 1987;28:562.
- O'Tuama LA, Packard AB, Treves CE. SPECT imaging of pediatric brain tumor with hexakis (methoxyisobutylisonitrile) technetium (I). J Nucl Med 1990;31:2040-2041.
- Piwnica-Worms D, Holman BL. Noncardiac applications of hexakis-(alkylisonitrile) technetium-99m complexes. J Nucl Med 1990;31:1166-1167.
- Charkes ND, Vitti RA, Brooks K. Thallium-201 SPECT increases detectability of thyroid cancer metastases. J Nucl Med 1990;31:147-53.