- surviving by mosaicism. Clin Genet 1986; 29:321-324.
- Foster CM, Ross JL, Skawker T, et al. Absence of pubertal gonadotropin secretion in girls with McCune-Albright syndrome. J Clin Endocrinol Metab 1984; 58:1161-1165.
- Harris WH, Dudley HR, Barry RJ. The natural history of fibrous dysplasia: an orthopaedic, pathological, and roentgenographic study. J Bone Joint Surg 1962; 44-A:207-233.
- Johns WD, Gupta SM, Kayani N. Scintigraphic evaluation of polyostotic fibrous dysplasia. Clin Nucl Med 1987; 12:627– 631.
- Edeburn G, Mortensson W. Value of bone scan in the Mc-Cune-Albright syndrome. Acta Radiol Diag (Stockh) 1986; 27:719-721.
- Machida K, Makita K, Nishikawa J, Ohtake T, Iio M. Scintigraphic manifestation of fibrous dysplasia. Clin Nucl Med 1986; 11:426-429.

- Fitzer PM. Radionuclide angiography, brain and bone imaging in craniofacial fibrous dysplasia (CFD): case report. J Nucl Med 1977; 18:709-712.
- Johns WD, Gupta SM, Kayani N. Scintigraphic evaluation of polyostotic fibrous dysplasia. Clin Nucl Med 1986; 12:627– 631
- Lee PA, Van Dop C, Migeon CA. McCune-Albright syndrome: long-term follow-up. JAMA 1986; 256:2980-2984.
- 16. Tanner J. Growth at adolescence. Oxford: Blackwell: 1978:28.
- Van Horn P. Fibrous dysplasia: a clinical pathologic study of orthopedic surgical cases. Mayo Clin Proc 1963; 38:175-189.
- Kaplan FS, Fallon MD, Boden SO, Schmidt R, Senior M, Haddad JG. Estrogen receptors in bone in a patient with polyostotic fibrous dysplasia (McCune-Albright syndrome). N Engl J Med 1988; 319:421-425.

(continued from page 5A)

FIRST IMPRESSIONS

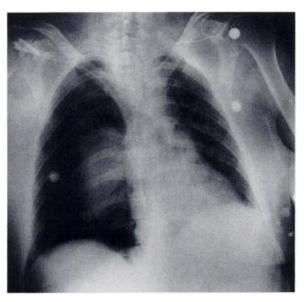

ACQUISITION INFORMATION:

A 57-yr-old female with multiple medical problems was admitted to the MICU with fever of unknown origin and hypotension. A ¹¹¹In-labeled leukocyte scan was performed to localize a septic source. The WBC scan demonstrates a relative photopenic defect of the lateral right lung field extending from base to apex. Immediately medial to this defect is an area of increased activity. A CXR performed 24 hr prior to this study was unremarkable.

A supine AP CXR, performed immediately after the WBC study demonstrated a right tension pneumothorax. A right subclavian central line had been placed 36 hr prior to study.

TRACER:

Indium-111-labeled autologous WBC

ROUTE OF ADMINISTRATION:

Intravenous injection

TIME AFTER INJECTION:

24 hr

INSTRUMENTATION:

Siemens Body Scan

CONTRIBUTORS:

J.K. St. George, J.D. Slavin Jr., P.B. Hoffer

INSTITUTION:

Yale-New Haven Hospital, New Haven, CT