clonal antibody 96.5. *Cancer Res* 1985; 45:2376-2381.

21. Abdel-Nabi HH, Schwartz AN, Higano CS, Wechter DG, Unger MW. Colorectal carcinoma: detection with indium-111 anticarcinoembryonic-antigen monoclonal antibody ZCE-025. *Radiology* 1987; 164:617-621.
22. Carrasquillo JA, Mulshine JL, Bunn PA Jr, et al. Indium-111-T101 monoclonal antibody is superior to iodine-131 T101 in imaging of cutaneous T-cell lymphoma. *J Nucl Med* 1987; 28:281-287.
23. Halpern SE, Hagan PL, Garver PR, et al. Stability, characterization, and kinetics of ¹¹¹In-labeled monoclonal antitumor antibodies in normal animals and nude mouse-human tumor models. *Cancer Res* 1983; 43:5347-5355.
24. Ritz J, Pesando JM, McConarty JN, Schlossman SF. Modulation of human acute lymphoblastic leukemia antigen induced by monoclonal antibody in vitro. *J Immunol* 1980; 125:1506-1514.
25. Pesando JM, Ritz J, Lazarus H, Tomaselli KJ, Schlossman SF. Fate of a common acute lymphoblastic leukemia antigen during modulation by monoclonal antibody. *J Immunol* 1981; 126:540-544.
26. Pesando JM, Tomaselli KJ, Lazarus H, Schlossman SF. Distribution and modulation of a human leukemia-associated antigen (CALLA). *J Immunol* 1983; 131:2038-2045.



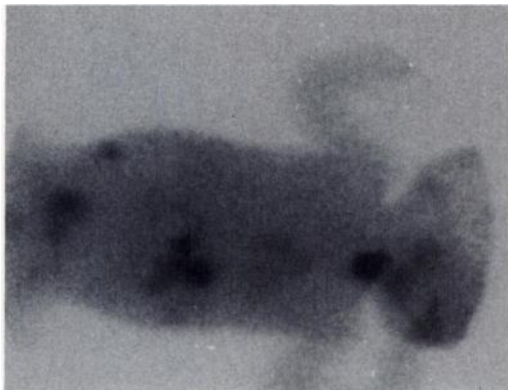

15 min



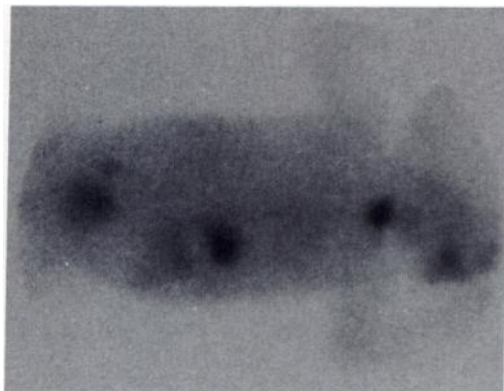

25 min

FIRST IMPRESSIONS

PURPOSE:

Patient with recidive short-time rectal bleeding was given 50 mBq [^{99m}Tc]pertechnetate intravenously. Scintigrams were registered at 5- and then at 10-min intervals. Activity was found in the stomach and, simultaneously, in a well-defined round form in the lower right abdominal region. Increased uptake of the tracer in the right lower abdominal region gave some indication of Meckel's diverticulum. The patient was subject to surgery and Meckel's diverticulum was proven histologically.

TRACER:

[^{99m}Tc]pertechnetate

ROUTE OF ADMINISTRATION:

Intravenously

TIME AFTER INJECTION:

5, 10, 15, and 25 min postinjection

INSTRUMENTATION:

Gamma camera

CONTRIBUTORS:

Bob Dugal, MD, PhD and Hans-Jacob Nerdrum, MD

INSTITUTION:

Department of Clinical Chemistry, Sentralhospital, Akershus, Norway.