# Thallium-201 Scintigraphy in Bone Sarcoma: Comparison with Gallium-67 and Technetium-MDP in the Evaluation of Chemotherapeutic Response

Lalitha Ramanna, Alan Waxman, Geoff Binney, Steven Waxman, Joseph Mirra, and Gerald Rosen

Department of Nuclear Medicine, Cedars-Sinai Medical Center, Los Angeles, California, Department of Pathology, UCLA Center for the Health Sciences, Los Angeles, California, and Cedars-Sinai Comprehensive Cancer Center, Los Angeles, California

This study attempts to characterize thallium-201 (<sup>201</sup>Tl) uptake in patients with bone and soft-tissue sarcoma and to compare these findings with gallium-67 (<sup>67</sup>Ga) and bone scintigraphy with emphasis on evaluating tumor viability before and after chemotherapy. Thirty-eight patients with surgically-proven sarcomas were evaluated. All patients had gallium and thallium studies. Nineteen patients underwent pre- and post-chemotherapy thallium and evaluation. Seven patients also had technetium-99m-MDP (99mTc-MDP) bone scintigraphy comparisons. Pathologic changes pre- and postchemotherapy were graded on the basis of %tumor necrosis as defined histologically. Scintigraphic comparisons demonstrated a high degree of correlation with <sup>201</sup>Tl and poor correlation with <sup>99m</sup>Tc-MDP. Thallium-201 was superior to <sup>99m</sup>Tc-MDP and <sup>67</sup>Ga in predicting tumor response to chemotherapy as determined by %tumor necrosis determined histologically. Gallium was superior to Tc-MDP in predicting response to chemotherapy. However, both <sup>67</sup>Ga and <sup>99m</sup>Tc-MDP appear to be affected by factors other than tumor activity.

J Nucl Med 1990; 31:567-572

he imaging evaluation of bone sarcomas have included bone and gallium scintigraphy as well as radiographic studies, including plain x-rays, computerized tomography (CT), magnetic resonance imaging (MRI) studies, and angiography. Bone scintigraphy is exquisitely sensitive for detection of primary bone tumors as well as osseous involvement by contiguous spread of soft-tissue sarcoma or metastasis (1). However, bone imaging, in general, is not helpful in accurately defining the extent of the tumor and in assessing response to treatment because osseous uptake is reflected by both blood flow as well as healing response (2-4). Although the gallium scan has some potential (5-7), it is not consistently accurate in defining the extent of bone lesion and in assessing treatment response. Because of its bone-seeking property, gallium imaging may reflect healing and, therefore, is not ideal in assessing response to therapy. CT and MRI have not been shown to be superior in defining the anatomic extent of lesions and are often not sensitive indicators of response to therapy.

Thallium-201 (<sup>201</sup>Tl) has been shown to have affinity for a variety of neoplastic processes (8-22), including bone and soft-tissue sarcomas. Recently, <sup>201</sup>Tl has been demonstrated to have the potential of more accurately reflecting viable tumor burden (23-25). The purpose of the current study is to evaluate <sup>201</sup>Tl in characterizing tumors of the osseous structures and to determine whether it accurately reflects tumor burden and response to therapy.

#### MATERIALS AND METHODS

#### **Patient Population**

The study encompasses 38 patients with a variety of sarcomas of the bone (Table 1). Nineteen patients from this group underwent pre- and postchemotherapy <sup>201</sup>Tl and gallium-67 (<sup>67</sup>Ga) studies. Seven patients also had pre- and posttherapy bone scans.

The time sequence of initial biopsy, baseline <sup>201</sup>Tl and <sup>67</sup>Ga scans, initiation of chemotherapy, follow-up scans, and final tumor resection is outlined in Figure 1.

#### **Response to Therapy**

Clinical response to chemotherapy was assessed by an oncologist (GR), which included a subjective evaluation of pain and swelling of the affected area. The results were classified as improvement, no change, or worsening. Biochemical response was measured by serum alkaline phosphatase levels taken before and after chemotherapy. Percent change was calculated for each pair of determinations. Histological tumor response was determined by comparing the pre-treatment

Received Nov. 23, 1988; revision accepted Dec. 8, 1989.

For reprints contact: Lalitha Ramanna, MD, Department of Nuclear Medicine, Cedars-Sinai Medical Center, 8700 Beverly Blvd., Los Angeles, CA 90048.

TABLE 1									
Histologic Types of Bone and Soft-Tissue Sarcomas									

Osteogenic sarcoma	18
Ewing's sarcoma	6
Chondroblastic osteosarcoma	1
Differentiated chondrosarcoma	1
Malignant fibrous histiocytoma (MFH)	5
Malignant schwannoma	2
Myosarcoma	1
Myosarcoma, spindle cell sarcoma	1
Leiomyosarcoma	2
Recurrent Angiosarcoma	1
Total cases	38

biopsy specimen to a postchemotherapy surgical specimen. The percent tumor necrosis was determined by a pathologist (JM) examining the slides of the resected specimens. Tumor necrosis of 95% or greater was considered as significant improvement. Values <95% were considered as nonsignificant partial responses. The percent of tumor necrosis was determined for each patient.

#### **Imaging Techniques**

Radioisotope imaging sequences included a total-body scan beginning 5 min following an intravenous (i.v.) administration of 3 mCi of <sup>201</sup>Tl with a scanning Anger camera at a speed of 10 cm/min. A large field rectangular camera with a <sup>3</sup>/<sub>8</sub>-in. sodium iodide crystal was used in all cases. The <sup>201</sup>Tl imaging study was immediately followed by a total-body bone imaging study using 20 mCi of technetium-99m-MDP (<sup>99m</sup>Tc-MDP). The patient was then injected with 8 mCi of <sup>67</sup>Ga-citrate and a total-body gallium study was performed 48–72 hr postinjection.

Low-energy high-resolution collimators were used for thallium and technetium studies with medium-energy collimation used for gallium examination. High resolution spot views were obtained in all studies to include regions of interest.

#### **Image Analysis**

The thallium, gallium, and bone images were visually evaluated by two blinded independent observers (LR, AW). Thallium activity in the tumor was graded on a scale of 0-4, with 0 = background activity, 1+ = equivocal increase, 2+ = definite activity, but less than heart, 3+ = definite activity equal to heart, 4+ activity in tumor greater than heart. Gallium activity was graded on a scale of 0-4, with 0 = background activity, 1+ = equivocal activity, 2+ = activity in tumor, but less than sternum, 3+ equal to sternum and 4+greater than sternum. The <sup>99m</sup>Tc-MDP bone scan was rated relative to the contralateral site within the skeletal system.

## **FIGURE 1**

Time-sequence diagram of patients undergoing chemotherapy for sarcoma of bone. The initial biopsy precedes the base-line thallium and gallium study by 7–10 days. Chemotherapy is then started and follow-up scans are obtained 6–8 wk later. Surgery is generally done within 1 wk of the final followup scans with the patients still on chemotherapy. Zero equals no increase, 1 + = equivocal, 2 + = mild increase, 3 + = moderate increase, and 4 + = major increase.

In patients undergoing pre- and post-therapy comparative studies, all images were visually rated as improved, unchanged or worse. Image response was then correlated with clinical and tissue response to therapy.

### RESULTS

All 38 patients with sarcoma had positive <sup>201</sup>Tl and <sup>67</sup>Ga studies. Bone scans also were positive in all patients with primary bone tumors.

Comparison of pre- and postchemotherapeutic thallium, gallium, bone scans, clinical observation, biochemical studies, and pathology including tumor type and percent necrosis is summarized in Table 2.

Figure 2 compares the percent tumor necrosis histologically with changes in the scintigraphic studies. Of the eight patients demonstrating a >95% tumor necrosis histologically, seven patients demonstrated improvement on the thallium study, while only four patients demonstrated improvement on gallium. Conversely, in the >95% necrosis group, one patient demonstrated worsening on thallium, two patients demonstrated worsening on gallium, and two patients demonstrated no change with gallium. Of interest were two patients with >95% tumor necrosis who demonstrated no change on the bone scan. There were no cases studied with either thallium, gallium, or Tc-MDP that demonstrated improvement with <95% tumor necrosis.

#### **Biochemical Markers**

Figure 3 is a correlation of percent tumor necrosis with change in alkaline phosphatase following chemotherapy. There is no statistically significant correlation noted, indicating the alkaline phosphatase to be a poor indicator of tumor response to chemotherapy.

### **Clinical Correlation**

Clinical evaluation including subjective improvements in pain and swelling correlated poorly with percent tumor necrosis, with many patients demonstrating reductions in pain and swelling with tumor necrosis well below the 95% tumor necrosis level.

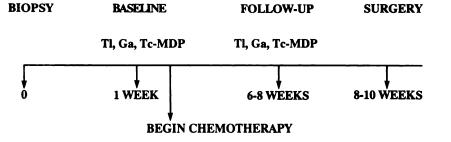

TABLE 2	
Comparison of Scintigraphic, Clinical, and Biochemical Studies with Tumor Necrosis Following Chemother	rapy

No.	Patient	Age/ Sex	Diagnosis	Tumor site	Change in scans			Clinical evaluation		Chemical ALK PO	_ %
					<sup>201</sup> TI	<sup>67</sup> Ga	99mTC-MDP	Pain	Swelling	units/litre (% change)	Tumor necrosis
1	A.T.	16/M	OS	Right distal femur	Improved	Improved	_	Decreased	Decreased	598-225 (62)	100
2	B.K.	16/F	OS	Left prox. tibia	No change	No change	_	Decreased	No change	-	90
3	B.R.	44/M	OS	Left knee	Improved	No change	No change	Decreased	Decreased	114–89 (28)	98
4	С.В.	15/M	OS	Left distal femur	Worse	Worse	_ <sup>•</sup>	Decreased	Decreased	239-139 (42)	95
5	G.D.	16/M	OS	Left distal femur	Worse	Worse	No change	Decreased	No change		80
6	P.M.	16/M	OS	Right distal femur	No change	No change	No change	Decreased	Decreased	161–152 (6)	35
7	S.J.	15/M	OS	Left distal femur	No change	No change	_	Decreased	No change	_	80
8	S.D.	17/M	OS	Left distal femur	Worse	Worse	_	Decreased	No change	_	70
9	W.J.	13/F	OS	Right distal femur	Worse	Worse	_	Decreased	No change	2255-421 (81)	60
10	B.G.	18/M	OS	Right distal femur	Improved	Improved	_	Decreased	Decreased	_ ` `	95
11	A.A.	11/F	OS	Left distal femur	Improved	Improved	Improved	Decreased	Decreased	208-169 (19)	100
12	D.K.	16/F	OS	Left humerus	Improved	Worse	No change	Decreased	No change	372-269 (28)	>98
13	B.R.	13/M	OS	Left prox. femur	No change	Worse	_	Increased	No change	424-121 (71)	60-80
14	A.L.	23/F	ES	Left hip	Improved	No change	_	Decreased	No change		>95
15	H.M.	22/M	ES	Right scapula	No change		SI. worse	Decreased	No change	_	60
16	S.S.	34/M	ES	Left S.I. joint	No change	No change	_	No change	No change		70
17	S.B.	19/M	ES	Left hemipelvis	Worse	Worse	No change	No change	Size	79–91 (15)	70
18	K.L.	44/M	MFH	Right distal femur	Improved	Improved	_	Decreased	Decreased	_	100
19	R.H.	53/M	MFH	Left prox. femur	No change	Worse	—	Decreased	Decreased	_	70

OS = osteogenic sarcoma; ES = Ewing's sarcoma; MFH = malignant fibrous histiocytoma; and ALK PO<sub>4</sub> normal range = <108 units/litre.

#### **Illustrative Cases**

Figure 4 is a comparison of the thallium, gallium, and bone scan in a 16-yr-old male with an osteogenic sarcoma of the right distal femur. The thallium study shows a peripheral area of marked increase surrounding an area of reduced activity. Most bone sarcomas demonstrate maximum cell activity peripherally with reduction of activity centrally (26). The gallium study performed 48 hr following the thallium study demonstrates a significant accumulation in the distal portion of the right femur with no obvious area of reduced activity centrally. The bone scan performed 48 hr prior to the thallium examination shows an intense focus of increased activity involving the entire distal femur with increased activity also demonstrated in the proximal tibia. The findings on the bone scan in general were more extensive than abnormalities seen with thallium or gallium.

Figure 5 is an example of a 16-yr-old male with osteogenic sarcoma of the left distal femur. Figure 5A demonstrates intense activity on the thallium, gallium, and bone examinations. Figure 5B demonstrates complete resolution with thallium, mild abnormality with <sup>67</sup>Ga, and moderate abnormality on bone scintigraphy. The bone scan again overestimates the extent of tumor, with increased activity noted in the left proximal tibia. At surgery, the patient was demonstrated to have a

localized tumor within the femur and no extension to the tibia.

Figure 6 shows a 12-yr-old female patient with an osteoblastic osteogenic sarcoma of the left upper humerus. Significant reduction in thallium activity following chemotherapy is noted. The thallium scans were concordant with a markedly improved clinical picture and a tumor necrosis of >98%. The gallium scan demonstrates worsening of the humeral abnormality possibly related to bone healing. Increased humeral activity may also be related to the redistribution of gallium following the chemotherapy, with a significant decrease of gallium noted in the liver when compared to the prechemotherapy study. The bone scan remained unchanged.

## DISCUSSION

Advances in chemotherapy for bone and soft-tissue sarcomas have greatly improved patient survival in recent years (27,28). Improved results have been reported in patients in whom postoperative chemotherapy is selected based upon the histologic response of tumor to preoperative chemotherapy. Patient evaluation during preoperative chemotherapy traditionally includes clinical assessment, biochemical markers such as serum alkaline phosphatase levels, diagnostic radiology including CT, MRI and angiography as well as

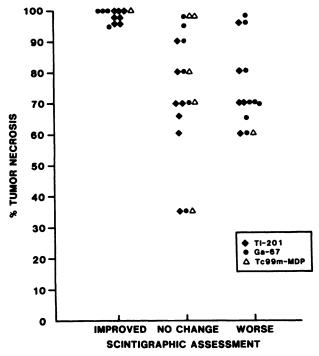

**FIGURE 2** 

Comparison of %tumor necrosis determined histologically with scintigraphic studies performed pre- and postchemotherapy. Thallium-201 correlated best with the presence or absence of significant tumor necrosis as defined by >95% tumor necrosis. The poorest correlation was with the <sup>99m</sup>Tc-MDP bone studies while <sup>67</sup>Ga was intermediate.

radionuclide imaging. Many investigators have reported the clinical utility of bone scintigraphy in following patients postchemotherapy (29-32). Our study does not support the use of bone scintigraphy as an accurate measure of therapeutic response. Bone scintigraphy gave an accurate correlation with clinical and pathologic response in only one of seven cases in our series. It is postulated that the bone scan reflects a healing response in these patients similar to the reported "flare phenomenon" following chemotherapy in a variety of

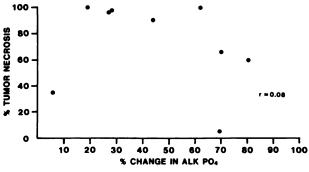

**FIGURE 3** 

Correlation of %tumor necrosis with percent change in alkaline phosphatase following chemotherapy. No statistically significant correlation between the %tumor necrosis and alkaline phosphatase change was noted.

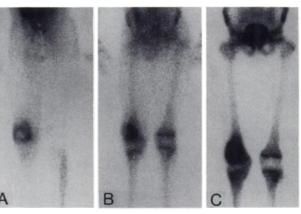



Comparison of  $^{201}$ Tl (A),  $^{67}$ Ga (B), and bone scintigraphy (C) in a 16-yr-old male with osteogenic sarcoma of the right distal femur. Findings on the bone scan done with  $^{99m}$ Tc-MDP generally were more extensive than abnormalities noted on the thallium or gallium study. In several cases of bone sarcoma, a rim of increased activity surrounding a central area of reduced uptake was noted on the thallium study while gallium and  $^{99m}$ Tc-MDP bone studies demonstrated the entire area to be active.

metastatic tumors to the osseous system (4,33-35). In many patients, the bone scan appeared to overestimate the extent of disease probably on the basis of increased blood flow to the affected extremity.

Gallium imaging had a better correlation than bone scintigraphy, but was not ideal possibly because of its bone seeking properties, also most likely reflecting healing response in many cases and showing extended uptake similar to the bone imaging studies.

Thallium-201 is a readily available potassium analog and can be used with standard Anger camera instrumentation. Since it does not accumulate in the underlying osseous structures, the scintigraphic findings do not appear to reflect bone healing and, therefore, represents viable tumor mass. The tumor detection is probably dependent upon a combination of blood flow, tumor mass, and cellular viability. Thallium scintigraphy is logistically superior to bone and gallium scintigraphy in that it requires a single patient visit in which imaging is started immediately after injection. The overall examination requires less than one hour for a routine study. The radiation levels to total body and critical organs are acceptably low (36).

The discordant patterns between thallium, gallium, and bone scintigraphy also may be partially explained on the basis of the natural growth pattern of bone sarcomas. The bone sarcomas appear to grow radially with an active tumor front present peripherally as the tumor grows and a central area of reduced cellular activity accompanied often by a poor blood supply and some tumor necrosis (26). This most likely explains the "doughnut" appearance of thallium scintigraphy in many of the patients with rapidly growing bone sarco-

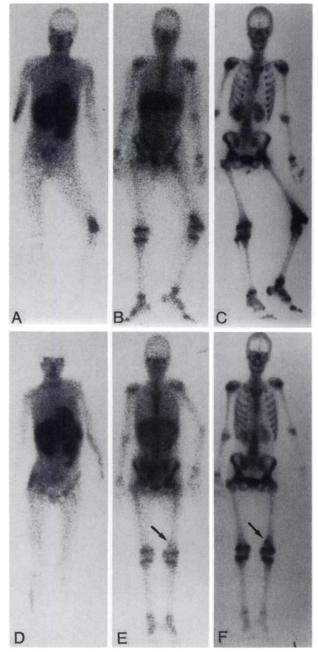

#### **FIGURE 5**

A 16-yr-old male with osteogenic sarcoma of the left distal femur. (A) A pre-chemotherapy study demonstrating intense uptake on the <sup>201</sup>TI-201 (A), <sup>67</sup>Ga (B), and <sup>99m</sup>Tc-MDP (C) studies. (B) Post-chemotherapy studies demonstrating significant improvement. The patient had a 98% tumor necrosis rating. The <sup>201</sup>TI-201 (D) shows complete resolution of the prior findings. Gallium-67 (E) demonstrates slight residual while the <sup>99m</sup>Tc-MDP (F) demonstrates the distal femur to still be considerably active. These findings were felt to reflect significant healing of bone in this region.

mas. The bone scan does not appear to directly assess cellular activity of tumor, but rather looks at a combination of bone blood flow and available receptors within the bony matrix. Gallium is an intermediate material which is taken up by tumor cells as well as healing bone.

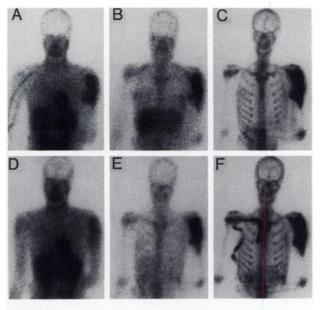



A 12-yr-old patient with osteoblastic osteogenic sarcoma of the left upper humerus. The patient demonstrated a tumor necrosis rating of >98% and had significant reduction in pain and swelling following chemotherapy. Pre- and post-thallium demonstrated a significant reduction (A and D), while the gallium scan became somewhat worse (B and E). The bone scan (C and F) remained unchanged.

Thallium-201 is a sensitive radiopharmaceutical for detection of bone sarcoma and appears to be an accurate test for evaluating the response to specific therapeutic regimens. Correlation with significant (>95%) tumor necrosis was extremely high with <sup>201</sup>Tl as compared to Tc-MDP. Gallium-67 correlation with tumor necrosis was also superior to Tc-MDP, but less reliable than <sup>201</sup>Tl.

## ACKNOWLEDGMENTS

This study was supported in part by E.I. Du Pont De Nemours & Co., (Grant-CG-87010).

The authors wish to thank Joyce Jemison and Kathy Wenzel for invaluable secretarial help in the preparation of this manuscript.

## REFERENCES

- Enneking WG, Chew FC, Springfield DS, Hudson TM, Spanier SS. The role of radionuclide bone-scanning in determining the resectability of soft-tissue sarcomas. J Bone Joint Surg 1981; 63A(2):249-257.
- Gennant HK, Bautavich GJ, Singh M, et al. Bone seeking radionuclides: an in vivo study of factors affecting skeletal uptake. *Radiology* 1974; 113:373.
- Siegel BA, Donovan RL, Alerson PO, et al. Skeletal uptake of <sup>99m</sup>Tc-diphosphonate in relation to local bone blood flow. *Radiology* 1976; 120:121.
- Pollen JJ, Witztum KF, Asburn WL. The flare phenomenon on radionuclide bone scan in metastatic prostate cancer. *AJR* 1984; 142:773–776.
- 5. Simon MA, Kirchner PT. Scintigraphic evaluation of primary

tumors. J Bone Joint Surg 1980; 62A(5):758-764.

- Yeh SDJ, Rosen G, Caparros B, Benua RS. Semiquantitative gallium scintigraphy in patients with osteogenic sarcoma. *Clin Nucl Med* 1984; 9:175–183.
- Kirchner PT, Simon MA. The clinical value of bone and gallium scintigraphy for soft-tissue sarcomas of the extremities. J Bone Joint Surg 1984; 66A(3):319-327.
- 8. Cox PH, Belfer AJ, van der Pompe WB. Thallium-201 chloride uptake in tumours, a possible complication in heart scintigraphy. Br J Radiol 1976; 49:767-768.
- 9. Tonami N and Hisada K. Clinical experience of tumor imaging with Tl-Chloride. *Clin Nucl Med* 1977; 2:75-81.
- Salvatore M, Carratu L, Porta E. Thallium-201 as a positive indicator for lung neoplasms: Preliminary experiments. *Radiology* 1976; 121:487–488.
- Basara BE, Wallner RJ, Hakki AH, Iskandrian AS. Extracardiac accumulation of thallium-201 in pulmonary carcinoma. *Am J Cardiol* 1984; 53:358–359.
- Togawa T, Satoh T, Hoshi K, Haneda K, Yonemoto H, Kimura K. 201-Tl to 67-GA uptake ratio as an indicator for predicting tumour doubling time in human pulmonary neoplasms. *Br J Cancer* 1986; 53:557-560.
- Hoefnagel CA, Delprat CC, Marcuse HR, de Vijlder JJM. Role of thallium-201 total-body scintigraphy in follow-up of thyroid carcinoma. J Nucl Med 1986; 27:1854–1857.
- El-Gazzar AH, Sahweil A, Abdel-Rahim SM, et al. Experience with thallium-201 imaging in head and neck cancer. *Clin Nucl Med* 1988; 13:286-289.
- Hoefnagel CA, Delprat CC, Zanin D, van der Schoot JB. New radionuclide tracers for the diagnosis and therapy of medullary thyroid carcinoma. *Clin Nucl Med* 1988; 13:159–165.
- Linde R, Basso L. Hodgkin's disease with hypercalcemia detected by thallium-201 scintigraphy. J Nucl Med 1987; 28:112-115.
- 17. Eisenberg B, Velchik MG, DeVries DF. Thallium-201 chloride uptake in a lung tumor during a routine stress thallium examination. *Clin Nucl Med* 1988; 13:214–215.
- Klier S, Heo J, Iskandrian AS. Massive extracardiac thallium accumulation in pulmonary carcinoma [Letter]. *Clin Nucl Med* 1988; 93:672.
- Kida T, Hujita Y, Munaka S, Sasaki M, Inque J. Malignant hemangioendothelioma demonstrated by thallium imaging. *Clin Nucl Med* 1987; 12:886-887.
- Ramanna L, Waxman AD, Brachman MB, Tanasescu DE, Braunstein G. Tl-201 (Tl) and I-131 discordance in patients with differentiated thyroid CA (DTC): is there a rationale for Tl thyroglobulin (Tg) screening? J Nucl Med 1988; 29:753.
- Terui S, Oyamada H, Nishikawa K, Beppu Y, Fukama H. Tl-201 chloride scintigraphy for bone tumors and soft part

sarcomas. J Nucl Med 1984; 25:P114.

- Schweil AM. An evaluation of thallium-201 as a tumor imaging agent. PhD thesis, Glasgow University, 1988.
- 23. Ramanna L, Waxman AD, Waxman S, et al. TI-201 (TI) scintigraphy in bone and soft-tissue sarcoma: evaluation of tumor mass and viability. *J Nucl Med* 1988; 29:854.
- Kaplan WD, Takvorian T, Morris JH, Rumbaugh CL, Connolly BT, Atkins HL. Thallium-201 brain tumor imaging: a comparative study with pathologic correlation. J Nucl Med 1987; 28:47-52.
- Mount JM, Stafford-Schuck K, McKeever PE, Taren JH, Beierwaltes WH. Thallium-201 tumor/cardiac ratio estimation of residual astrocytoma. J Neurosurg 1988; 68:705-709.
- Mirra JM. Osseous soft-tissue tumors. In: Mirra JM, ed. Bone tumors: clinical radiologic, and pathologic correlations, volume 2. Philadelphia: Lea & Febiger; 1989:1544-1586.
- Rosen G, Caparros G, Nirenberg A, et al. Ewing's sarcoma: a ten-year experience with adjuvant chemotherapy. *Cancer* 1981; 47:2204-2213.
- Rosen G, Caparros B, Huvos AG, et al. Preoperative chemotherapy for osteogenic sarcoma: selection of postoperative adjuvant chemotherapy based upon the response of the primary tumor to preoperative chemotherapy. *Cancer* 1982; 49:1221-1230.
- 29. Hortobagyi GN, Libshitz HI, Seabold JE. Osseous metastases of breast cancer. *Cancer* 1984; 53:577–582.
- Waxman AD, McKee D, Siesem JK, Singer FR. Gallium scanning in Paget's disease of bone. AJR 1980; 134:303-306.
- McNeil BJ. Rationale for the use of bone scans in selected metastatic and primary bone tumors. Semin in Nucl Med 1978; 8:336-345.
- McKillip JH, Etcubanas E, Goris ML. The indications for and limitations of bone scintigraphy in osteogenic sarcoma: a review of 55 patients. *Cancer* 1981; 48:1133-1138.
- Chaudary MA, Maisey MN, Shaw PJ, Rubens RD, Hayward JL. Sequential bone scans and chest radiographs in the postoperative management of early breast cancer. Br J Surg 1983; 70:517-518.
- 34. Levenson RM, Sauerbrunn BJ, Bates HR, Newman RD, Eddy JL. Ihde DC. Comparative value of bone scintigraphy and radiography in monitoring tumor response in systemically treated prostatic carcinoma. *Radiology* 1983; 146:513– 518.
- Rossleigh MA, Lovegrove FTA, Reynolds PM, Byrne MJ. Serial bone scans in the assessment of response to therapy in advanced breast carcinoma. *Clin Nucl Med* 1982; 7:397–402.
- Akins HL, Budinger TF, Lebowitz E, et al. Thallium-201 for medical use. Part 3: human distribution and physical imaging properties. J Nucl Med 1977; 18:133-140.