

Volume 31, Number 2
February 1990



SNM NEWSLINE

FDA Approves Three Imaging Agents and Considers Two Other Agents and the Gastric Emptying Petition
Sarah M. Tilyou 13A

Current Applications of Computers in Nuclear Medicine
Palash R. Ghosh 20A

Chart of Government Agencies and Congressional Committees Involved in Nuclear Medicine
..... 26A

News Briefs:

Medical Malpractice Data Bank; EPA Tightens Radionuclide Emissions Regulations; Legislation on Dual Regulation of Licensees Pending; HHS Approves Exceptions to Anti-Kickback Statute; Summit on Manpower Moves Ahead 28A

HUMAN STUDIES

Skeletal Assessment in Neuroblastoma—The Pitfalls of Iodine-123-MIBG Scans
I. Gordon, A.M. Peters, A. Gutman, S. Moronoy, C. Dicks-Mireaux, and Jon Pritchard 129

Editorial:

The Controversy About the Nuclear Medicine Investigation of Neuroblastoma
David L. Gilday and Mark Greenberg 135

Indium-111 Antimyosin Antibody Imaging for Detecting Different Stages of Myocardial Infarction: Comparison with Technetium-99m Pyrophosphate Imaging
Nagara Tamaki, Takehiko Yamada, Akira Matsumori, Akira Yoshida, Toru Funita, Hiroshi Ohtani, Yuji Watanabe, Yoshiharu Yonekura, Keigo Endo, Junji Konishi, Chuiichi Kawai 136

Editorial:

“Hot Spot” Imaging Agents for Acute Myocardial Infarction
Elias H. Borvinick 143

Thallium-201 SPECT Increases Detectability of Thyroid Cancer Metastases
N. David Charkes, Richard A. Vitti, and Kevin Brooks 147

Assessment of the Splanchnic Vascular Capacity and Capacitance Using Quantitative Equilibrium Blood-Pool Scintigraphy
Vincent J.B. Robinson, Otto A. Smiseth, Nairne W. Scott-Douglas, Eldon R. Smith, John V. Tyberg, and Dante E. Manyari 154

Editorial:

Importance of Scintigraphic Measurements of Human Splanchnic Blood Volume
Loring B. Rowell 160

Metabolic Fate of [¹³N]Ammonia in Human and Canine Blood
Karen C. Rosenspire, Markus Schwaiger, Thomas J. Mangner, Gary D. Hutchins, Anthony Sutorik, and David E. Kuhl 163

Pediatric Solid Tumors: Evaluation by Gallium-67 SPECT Studies
Monica A. Rossleigh, I. Provan C. Murray, Douglas W.J. Mackey, Kerry A. Bargwanna, and Vimala V. Nayanar 168

A New Method for Noninvasive Quantitation of Segmental Myocardial Wall Thickening Using Technetium-99m 2-Methoxy-isobutyl-isonitrile Scintigraphy—Results in Normal Subjects
Claudio Marcassa, Paolo Marzullo, Oberdan Parodi, Gianmario Smabuceti, and Antonio L'Abbate 173

LABORATORY STUDIES

Experimental Test-Object Study of Electronically Collimated SPECT
Manbir Singh and R. Ricardo Brechner 178

Labeling of Human Clots In Vitro with an Active-Site Mutant of t-PA
Edward T.A. Fry, David L. Mack, Juan C. Monge, Joseph J. Billadello, and Burton E. Sobel 187

Sex-Dependent Differences in N-(3-[¹⁸F]Fluoropropyl)-N-Nordiprenorphine Biodistribution and Metabolism
Paul L. Chessis, Landis K. Griffith, Carla J. Mathias, and Michael J. Welch 192

Immunoreactivity Affects the Biodistribution and Tumor Targeting of Radiolabeled Anti-P97 Fab Fragment
Kunihiko Yokoyama, James C. Reynolds, Chang H. Paik, Virendar K. Sood, Patrick J. Maloney, Steven M. Larson, and Richard C. Reba 202

FIRST IMPRESSIONS

Diagnosis? 239



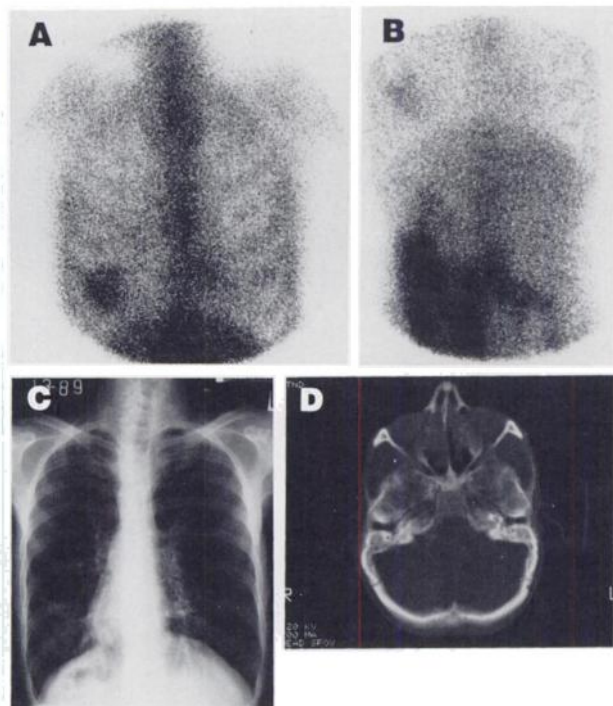

(A-C) Gallium imaging (anterior views) of the chest and abdomen. (D) CT scan of the brain.

Use of Isothiocyanatobenzyl DTPA Derivatized Monoclonal Antimyosin Fab for Enhanced In Vivo Target Localization

Ban An Khaw, Otto Gansow, Martin W. Brechbiel, and Naseem Nossiff 211

Metabolism of Indium Chelates Attached to Monoclonal Antibody: Minimal Transchelation of Indium from Benzyl-EDTA Chelate In Vivo

Shrikant V. Deshpande, Ramaswamy Subramanian, Michael J. McCall, Sally J. DeNardo, Gerald L. DeNardo, and Claude F. Meares 218

CLINICAL PATHOLOGIC CONFERENCE

Evaluation of Residual Myocardial Viability in a Patient with Acute Myocardial Infarction

Tsunehiro Yasuda, Pierluigi Pieri, and Stephen A. Abraham 225

CASE REPORTS

Indium-111 Antimyosin Images Compared with Triphenyl Tetrazolium Chloride Staining in a Patient Six Days after Myocardial Infarction

Diwakar Jain, John C. Crawley, Avijit Lahiri, and Edward B. Raferty 231

Bone Scintigraphy in Calcific Discitis of Childhood

Ebrahim S. Delpassand, Bruce J. Barron, and John M. Gundzik 234

Hepatic Uptake of Technetium-99m in a Fetus

Conor Maguire, Steven Florence, John E. Powe, Pamela L. Zabel, and Albert A. Driedger 237

Increased Accumulation of h-isopropyl-(I-123)p-Iodoamphetamine in Bronchial Carcinoid Tumor

Sadahiko Nishizawa, Toshiaki Higa, Yasumasa Kuroda, Akira Sano, Masao Murakami, and Yutaka Takahashi 240

TECHNICAL NOTE

Endoxin Testing with Limulus Amoebocyte Lysate in a Radiopharmaceutical Containing Chelated Metallic Radionuclides and Chelating Agents

M.K. Dewanjee, S.C. Chowdhury, T. Herold, A.N. Serafini, and G.N. Sfakianakis 243

DEPARTMENTS

Letters to the Editor

Penile Blood Flow by Xenon-133 Washout
Javier Villanueva-Meyer 246

Reply

Halcott T. Haden, P. Gary Katz, Thomas Mulligan, and Nathan D. Zasler 246

Scintigraphic Cholecystokinin-Induced Bile Reflux Named as Krishnamurty-Bobba Sign

Harinder Singh Brar 248

Reply

Hisao Itoh 248

Book Reviews 250

Information for Authors 33A

Index to Advertisers 35A

Calendar 36A

Classified Advertising 42A

New Products 49A