Clinical Imaging with Indium-111 Leukocytes: Uptake in Bowel Infarction

H. W. Gray, I. Cuthbert, and J. R. Richards*

Royal Infirmary and West of Scotland Health Boards, Glasgow, Scotland

Leukocytes labeled with indium-111 accumulated in an area of small-bowel infarction, mimicking a paracolic abscess. Evidence of subacute bowel obstruction should alert the nuclear medicine physician to the former possibility.

J Nucl Med 22: 701-702, 1981

Whole-body scintigraphy following injection of autologous In-111 leukocytes is now established as a valuable clinical tool for detection of occult abscess formation (1-5). Several pitfalls of the technique have emerged recently (3,8). We describe a patient with an abnormal intra-abdominal collection of indium who did not have an abscess but a length of infarcted small bowel.

CASE REPORT

Four weeks after elective cholecystectomy, a 55-year-old man was readmitted with constant anorexia, central abdominal pain, nausea, and vomiting. On physical examination there was no fever, he had dullness to percussion and crepitations at the right base, diffuse abdominal tenderness was present, and weight loss of 14 pounds was noted. Laboratory data included a white-cell count of 30,000/cu mm, a chest radiograph that showed right middleand lower-lobe consolidation, a scout film of the abdomen that revealed some fluid levels, and a normal ultrasound of abdomen. Indium-111 leukocyte scintigraphy at 24 hr was performed 6 days after admission and showed a focal collection of indium in the left iliac fossa (Fig. 1).

At laparotomy, a 75-cm length of infarcted small bowel was found in the left iliac fossa. The bowel was black in areas and was twisted on an axis, with attachment to the site of the previous gallbladder excision. There was a granular peritonitis throughout the lower abdominal cavity but no collection of pus or fluid. Side-to-side jejuno-ileal anastomosis was performed.

Microscopy of the surgical specimen showed mucosal necrosis in the black areas, with intense polymorph infiltration of the mucosa and submucosa. The opportunity to measure the indium content of the resected specimen was lost.

After convalescence, the patient was discharged well.

DISCUSSION

Scintigraphy with In-111 leukocytes is a sensitive and relatively specific clinical test for detecting localized infection (1-4). The

* Present address: Hairmyres Hospital, East Kilbride, Lanarkshire, Scotland.

Received Dec. 19, 1980; revision accepted March 26, 1981.

For reprints contact: H. W. Gray, MD, Dept. of Nuclear Medicine, Royal Infirmary, Castle St., Glasgow G4 OSF Scotland. physiological homing function of the polymorph (5) results in a net flux of labeled cells into the abscess, with higher abscess-totissue ratios than are possible with gallium (6). Also important are the lack of normal colonic activity (7) or uptake in tumors (9), both of which occur with gallium.

Polymorphs will also accumulate in the inflammatory response to tissue infarction. Workers have demonstrated positive imaging of canine myocardial infarction (10) and ischemic canine bowel infarction (11) with labeled leukocytes, but apart from the reported uptake of In-111 leukocytes in a cerebral infarction (8), the technique has been of no value in human series to date (3). Without verification by in vitro counting of the resected specimen, evidence

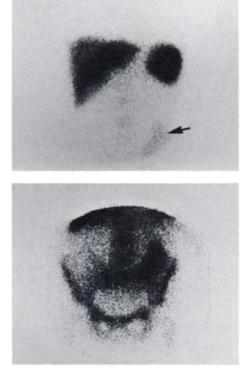

FIG. 1. Indium-111 leukocytes in bowel infarction: upper and lower abdominal images showing abnormal uptake in left iliac fossa.

that labeled leukocytes accumulated in the infarcted bowel is provided by the identical position of the affected bowel and scintigraphic abnormality and the exclusion at laparotomy of a focal collection of pus or fluid. By contrast, diffuse bowel uptake has been reported after multiple enemata, in the presence of vasculitis, and in ischemic bowel without infarction (8), but differentiation from a focal lesion can usually be made.

In conclusion, accumulation of labeled leukocytes in bowel infarction illustrates the nonspecificity of the inflammatory response. Since the diagnosis must not be delayed, we suggest that laboratory data indicating a degree of subacute intestinal obstruction should alert the nuclear medicine physician to the possibility of infarction rather than abscess.

REFERENCES

- 1. SEGAL AW, ARNOT RN, THAKUR ML, et al: Indium-111 labelled leucocytes for localisation of abscesses. *Lancet* 2: 1056-1058, 1976
- 2. THAKUR ML, LAVENDER JP, ARNOT RN, et al: Indium-111, labeled autologous leukocytes in man. J Nucl Med 18: 1014-1021, 1977
- MCDOUGALL IR, BAUMERT JE, LANTIERI RL: Evaluation of ¹¹¹In-leucocyte whole body scanning. *Am J Roentgenol* 133: 849-854, 1979
- 4. COLEMAN RE, BLACK RE, WELCH DM, et al: Indium-111

labeled leukocytes in the evaluation of suspected abdominal abscesses. *Am J Surg* 139: 99-104, 1980

- 5. ZAKHIREH B, THAKUR ML, MALECH HL, et al: Indium-111-labeled human polymorphonuclear leukocytes: viability, random migration, chemotaxis, bactericidal capacity, and ultrastructure. J Nucl Med 20: 741-747, 1979
- THAKUR ML, COLEMAN RE, WELCH MJ: Indium-111labeled leukocytes for the localization of abscesses; preparation, analysis, tissue distribution, and comparison with gallium-67 citrate in dogs. J Lab Clin Med 89: 217-228, 1977
- 7. PECHMAN R, TETALMAN M, ANTONMATTEI S, et al: Diagnostic significance of persistent colonic gallium activity: scintigraphic patterns. *Radiology* 128: 691-695, 1978
- COLEMAN RE, WELCH D: Possible pitfalls with clinical imaging of indium-111 leukocytes: concise communication. J Nucl Med 21: 122-125, 1980
- 9. SEABOLD JE, VOTAW ML, KEYES JW, et al: Gallium citrate Ga 67 scanning. Clinical usefulness in lymphoma patients. Arch Intern Med 136: 1370-1374, 1976
- WEISS ES, AHMED SA, THAKUR ML, et al: Imaging of the inflammatory response in ischemic canine myocardium with ¹¹¹indium-labeled leucocytes. Am J Cardiol 40: 195-199, 1977
- BARDFELD PA, BOLEY SJ, SAMMARTANO R, et al: Scintigraphic diagnosis of ischemic intestine with technetium-99m sulfur colloid-labeled leukocytes. *Radiology* 124: 439-443, 1977

CALL FOR APPLICANTS Journal of Nuclear Medicine Technology EDITOR

The Publications Committee of the Technologist Secion, Society of Nuclear Medicine, is beginning the process of recruiting, interviewing, and selecting a new Editor for the *Journal of Nuclear Medicine Technology*.

Technologist Section members are urged to take this opportunity to influence the Journal's direction. The editorship of the Journal is a three-year committment to a very demanding but immensely rewarding position. The current JNMT Editor, Patricia Weigand, is serving the second year of her second three-year term; Technologist Section Bylaws limit the JNMT Editor to no more than two three-year terms.

If you are interested in applying for the editorship of the *JNMT*, please send the following information to Vince Cherico, Chairman, Publications Committee: a copy of your curriculum vitae with particular emphasis on your Technologist Section involvement, a listing of your publications (as primary author only), a listing of papers you have presented (include whether they were on the national, chapter, or local level). Note any awards or recognition you have received from the Technologist Section.

Also provide information on what, if any, previous publishing experience you have, in nuclear medicine or related areas; state your access to office facilities and secretarial assistance; provide a letter of support from your immediate superior, which refers to your availability during working hours and your access to office support, and office supplies and equipment.

Describe in 200 words or more how you view the position of the *JNMT* Editor. If you feel that the quality of the *JNMT* can be improved, please expound. Finally, state your reasons for applying for this position.

This information must be submitted by December 31, 1981 to:

Vince Cherico, CNMT 4 Market St. Foxboro, MA 02035