
Adjuvant Intraarterial Injection of ^{131}I -Labeled Lipiodol After Resection of Hepatocellular Carcinoma: Progress Report of a Case-Control Study with a 5-Year Minimal Follow-up

Eveline Boucher¹, Guillaume Bouguen¹, Etienne Garin², Anne Guillygomarch³, Karim Boudjema⁴, and Jean-Luc Raoul¹

¹Département d'Oncologie Médicale, Centre Eugène Marquis, Rennes, France; ²Département d'Imagerie Médicale, Centre Eugène Marquis, Rennes, France; ³Service Des Maladies du Foie, CHRU Pontchaillou, Rennes, France; and ⁴Département de Chirurgie Viscérale et de Transplantation Hépatique, CHRU Pontchaillou, Rennes, France

Recurrences after resection of hepatocellular carcinoma are frequent. A single postoperative injection of ^{131}I -labeled lipiodol in the hepatic artery was shown in 1999 by Lau and colleagues to be an effective adjuvant treatment, and those results were strengthened by our experience with a case-control study, reported in 2003. The goal of this paper is to update the 2003 results for a minimal follow-up of 5 y. **Methods:** Between January 1999 and September 2001, 38 patients were given an adjuvant postoperative intraarterial injection of ^{131}I -lipiodol and were matched (for Okuda group and tumor size) with 38 patients who had undergone resection between January 1997 and January 1999 without postoperative treatment. The 2 groups were similar. **Results:** There were 28 recurrences in the control group and 22 in the ^{131}I -lipiodol group (not statistically significant), and the mean time of recurrence was 21 and 26.5 mo, respectively, after surgery (statistically significant). The number of recurrences was lower in the first 2 y in the ^{131}I -lipiodol group (statistically significant). Disease-free survival was better ($P < 0.03$) in the ^{131}I -lipiodol group than in the control group (2-, 3-, and 5-y rates [$\pm 95\%$ confidence interval] of $77\% \pm 7\%$, $63\% \pm 8\%$, and $42\% \pm 8.5\%$, respectively, for the ^{131}I -lipiodol group vs. $47\% \pm 8\%$, $34\% \pm 8\%$, and $27\% \pm 8\%$, respectively, for the control group). Overall survival did not differ between the 2 groups ($P = 0.09$), even though there was a trend toward better survival in the ^{131}I -lipiodol group (2-, 3-, and 5-y rates of $76\% \pm 7\%$, $68\% \pm 7.5\%$, and $51\% \pm 9\%$, respectively, vs. $68\% \pm 7.5\%$, $53\% \pm 8\%$, and $39\% \pm 8\%$, respectively, in the control group). **Conclusion:** With a longer follow-up, the results of this retrospective case-control study still favor a single postoperative injection of ^{131}I -lipiodol. These retrospective findings point out the need for a large-scale, prospective, randomized study.

Key Words: primary liver cancer; surgery; adjuvant treatment; internal radiotherapy; ^{131}I -labeled lipiodol

J Nucl Med 2008; 49:362–366

DOI: 10.2967/jnumed.107.044750

The recurrence rate after potentially curative treatments in patients with hepatocellular carcinoma (HCC) is about 40%–60% at 2 y and 80% at 5 y (1–5). Intrahepatic recurrence can represent either de novo tumor formation in a cirrhotic liver or intrahepatic metastasis of a clonally identical neoplasm. HCC is well suited to treatment with locoregional therapy, because the disease tends to stay within the liver until advanced. The treatment of choice in this setting is local. Among the few positive randomized, controlled trials in HCC therapy (6–8), a small study demonstrated the efficacy of a single postoperative intraarterial injection of ^{131}I -labeled lipiodol (7). This treatment (1,850 MBq of ^{131}I -lipiodol) decreased the recurrence rate and improved overall and recurrence-free survival. After the publication of that series, we decided in 1999 to propose this treatment for patients undergoing complete surgical resection for HCC. In 2003, we reported our results in a case-control study comparing the outcome in 2 populations treated surgically, matched for tumor size and Okuda class, and differing only by the postoperative treatment (8). Surveillance was proposed for patients treated from January 1997 to January 1999, and those treated from January 1999 to September 2001 received a single postoperative injection of ^{131}I -lipiodol (2.4 GBq) between the eighth and 12th postoperative weeks. In that study, we found an improved recurrence-free and overall survival, but the mean follow-up was short (15 mo in the treated group). We report here our final results for a minimal follow-up of 5 y in all patients.

Received Jun. 28, 2007; revision accepted Sep. 10, 2007.
For correspondence contact: Eveline Boucher, MD, Centre Eugène Marquis, CS 44229–35062 Rennes Cedex, France.
E-mail: boucher@rennes.fnclcc.fr
COPYRIGHT © 2008 by the Society of Nuclear Medicine, Inc.

MATERIALS AND METHODS

The study setup was reported previously (8–11). Briefly, 38 patients with a good clinical status (World Health Organization score of 0 or 1) who had undergone a curative surgical resection (negative histologic margins and no residual lesion on intraoperative ultrasound) of histologically proven HCC between January 1999 and September 2001 and who had no contraindication (lower limb arteritis or respiratory failure) for the intraarterial hepatic injection of ^{131}I -lipiodol received a single postoperative injection (2,400 MBq [60 mCi] of Lipiodol; CIS bio international) into the proper hepatic artery. Each patient was then isolated in a protected room for 7 d. Adjuvant therapy was given between the eighth and 12th postoperative weeks. A previous ^{131}I -lipiodol distribution study had revealed that ^{131}I -lipiodol concentrated mainly in the liver and the lungs, with a liver-to-liver + lung activity ratio of greater than 75% for all 3 groups of patients. ^{131}I -Lipiodol distribution was homogeneous in normal livers and heterogeneous in cirrhotic livers. ^{131}I -Lipiodol concentrated in the tumor with a tumor-to-nontumor activity ratio of 4.3 ± 3.6 for HCC. Consequently, $^{99\text{m}}\text{Tc}$ -macroaggregated albumin scanning was not required to evaluate shunting into the lungs and gastrointestinal system and to assess gastroduodenal embolization before this arterial procedure. Before discharge, CT and γ -camera imaging were performed on the seventh day after injection to, respectively, search for small tumor formations and evaluate selective or nonselective hepatic and pulmonary ^{131}I -lipiodol retention. A standard follow-up scheme was applied (consultation every 3 mo for physical examination, α -fetoprotein assay, and abdominal ultrasound or CT). The patients and their primary care physicians were contacted during September 2006 to collect exact follow-up data; the minimum follow-up for the treated group was thus 5 y.

These 38 patients were matched 1/1 for tumor size (± 2 cm) and Okuda class (12) (class by class) with 38 patients who had undergone curative surgery for HCC between January 1997 and January 1999, a period during which no adjuvant treatment was proposed. These matched controls were also free of lower-limb arteritis and respiratory failure. The general and tumor characteristics of patients are summarized in Table 1.

The classic definition of tumor recurrence was retained: either development of a hepatic tumor that was larger than 2 cm, hyper-

vascularized, and eventually associated with clear elevation of serum α -fetoprotein levels (>250 ng/mL) or development of an extrahepatic tumor highly suggestive of metastasis. No histologic proof was required.

The 2 groups were comparable in clinical, biologic, and histologic data and had identical Cancer Liver Italian Program scores (13).

The χ^2 test and Student *t* test were used for statistical analysis, with the Fisher exact test applied for small sample sizes. Kaplan–Meier survival curves were plotted and compared with the log-rank test. Survival was defined as starting from the date of surgery, and disease-free survival was defined as the time between surgery and diagnosis of recurrence; results are expressed along with the 95% confidence interval.

RESULTS

The patients tolerated the ^{131}I -lipiodol injections easily. There were no early complications and, during more than 5 y of follow-up, none of the patients presented with late complications attributable to radiation. Specifically, none showed severe lung disease.

During the follow-up period, there were 28 recurrences in the control group and 22 in the ^{131}I -lipiodol group (not statistically significant). These recurrences occurred, respectively, a mean of 21 and 26.5 mo after surgery (statistically significant). The number of recurrences was lower (statistically significant) within the first 2 y in the treated group: 15 patients in the control group versus 7 patients in the ^{131}I -lipiodol group experienced recurrence during this period (Fig. 1). The disease-free survival curves were different between the 2 groups ($P < 0.03$) (Fig. 2). Two-, 3-, and 5-y disease-free survival ($\pm 95\%$ confidence interval) was $76.9\% \pm 7.4\%$, $62.6\% \pm 7.9\%$, and $41.7\% \pm 8.5\%$, respectively, in the ^{131}I -lipiodol adjuvant therapy group, versus $47.4\% \pm 8.4\%$, $34.4\% \pm 8.2\%$, and $27.1\% \pm 7.9\%$, respectively, in the control group without adjuvant therapy. Overall survival curves were not significantly different between the 2 groups despite a trend toward a benefit from adjuvant therapy ($P = 0.09$) (Fig. 3). Two-, 3-, and 5-y survival was $76.3\% \pm 6.9\%$,

TABLE 1
General and Tumor Characteristics of Patients

Characteristic	^{131}I -Lipiodol	Surgery
Sex (M/F)	37/1	36/2
Mean age \pm SD (y)	64 ± 7.9	65.4 ± 7.0
Child score (no cirrhosis/A/B)	9/27/2	15/21/2
Cancer Liver Italian Program score (0/1/2/3)	33/3/0/2	24/9/5/0
Mean tumor size \pm SD (mm)	49.7 ± 28	58.9 ± 31
Performance status (World Health Organization class 0/1)	15/23	9/29
Number of tumors (1/2/3/ >3)	31/5/0/2	32/1/3/2
Surgery (minor/major resection)	30/8	29/9
Pathology		
Differentiation (good/intermediate/poor)	33/5/0	29/8/1
Encapsulation (yes/no)	21/17	23/15
Vascular involvement	14	21
Thrombosis of a portal branch	2	0
Microscopic involvement	12	21

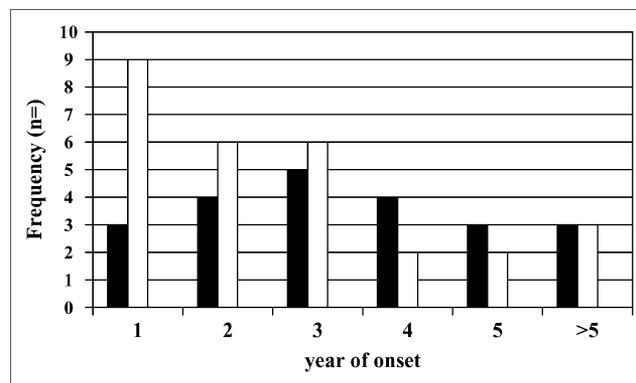

FIGURE 1. Frequency and date of onset (years) of recurrences in control group ($n = 28$ [white bars]) and in ^{131}I -lipiodol group ($n = 28$ [black bars]).

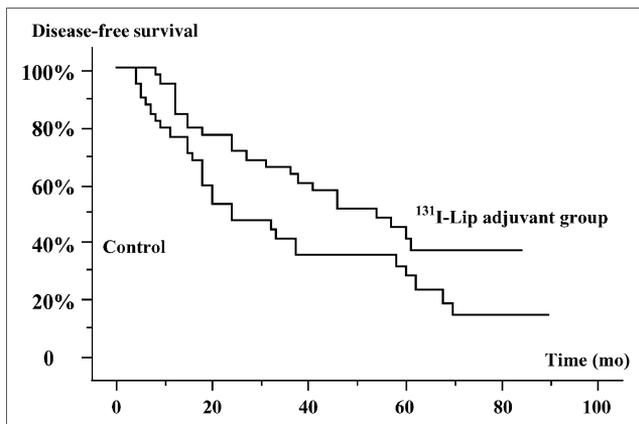

FIGURE 2. Disease-free survival by postoperative adjuvant treatment ($P < 0.03$). Lip = lipiodol.

68.4% \pm 7.5%, and 50.9% \pm 8.7%, respectively, in the ^{131}I -lipiodol adjuvant therapy group and 68.4% \pm 7.5%, 52.6% \pm 8.1%, and 38.9% \pm 8.2%, respectively, in the control group.

Patient outcome is summarized in Table 2. There were 20 deaths in the ^{131}I -lipiodol group, 14 due to tumor recurrence and 6 to other causes (1 to hepatic insufficiency without tumor recurrence, 3 to cardiac failure, and 2 to other types of cancer). Half the patients were not given specific treatment for recurrence because they had multiple foci or poor liver function. In the control group, 27 patients died, 21 due to tumor recurrence and 6 to other causes (5 to liver failure or other types of cancer and 1 to suicide).

DISCUSSION

The recurrence rate after surgical resection of HCC is high, even when strict indications (very early or early Barcelona Clinic Liver Cancer stage; limiting of surgical indications to 1 small nodule in patients with good hepatic function, no hyperbilirubinemia, and normal portal pressure) are used. Currently, some preoperative procedures could increase the future remnant liver volume, and surgeons are more prone to treat large HCC tumors even in cases of cirrhosis with portal hypertension, despite a higher risk of margin invasion or of

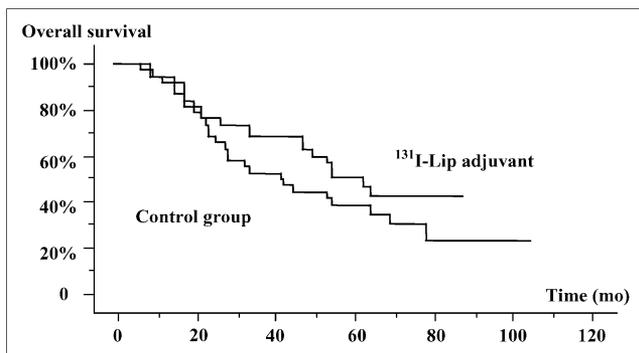

FIGURE 3. Overall survival of patients receiving a single ^{131}I -lipiodol postoperative injection or surgery alone (not statistically significant). Lip = lipiodol.

TABLE 2
Patient Outcome

Characteristic	Surgery + ^{131}I -lipiodol	Surgery
Number of deaths (<i>n</i>)	20	27
Cause of death (<i>n</i>)		
Cancer progression	14	21
Liver failure	1	2
Other	5	4
Number of recurrences (<i>n</i>)	22	28
Site of recurrence (<i>n</i>)		
Intrahepatic	20	27
Metastasis	2	1
Treatment for recurrence (<i>n</i>)		
Chemotherapy	4 (dead)	1 (dead)
^{131}I -Lipiodol	3 (2 alive)	5 (dead)
Irradiation	1 (dead)	0
TACE	1 (dead)	2 (dead)
Radiofrequency	2 (alive)	3 (dead)
Surgery	1 (alive)	2 (1 alive)
Best supportive care	10 (dead)	15 (dead)

recurrence. Thus, there is clearly room for postoperative adjuvant treatment. These recurrences could be real recurrences corresponding to intrahepatic metastasis of the removed cancer, usually occurring within the first 2 y and close to the surgical margin, or second cancers caused by the natural course of the underlying cirrhosis, with an annual incidence depending on its etiology. Among cirrhotic patients free of previous HCC, the 5-y cumulative incidence of HCC is 30% in hepatitis C virus-related cirrhosis in Japan, 17% in hepatitis C virus-related cirrhosis in Europe and the United States, 15% in hepatitis B virus-related cirrhosis in Taiwan and Singapore, 10% in hepatitis B virus-related cirrhosis in Europe, and 21% in hereditary hemochromatosis (14,15). Some adjuvant treatments seem to decrease the risk of real recurrences, whereas some others decrease the risk of de novo cancer. These latter treatments include acyclic retinoids and interferon (5,6). In a recent paper, Mazzaferro et al. demonstrated the prevention of late tumor recurrences in hepatitis C virus patients receiving chemopreventive interferon (5). Treatment with retinoids gave the same results and prevented second HCC tumors after surgical resection or radiofrequency therapy (6). Systemic chemotherapy, contrary to what is observed in some other digestive cancers, did not decrease this risk (16–18). Early recurrences due to the removed cancer could be prevented by treatments delivered in the hepatic artery (19); in this setting, chemoembolization seems of interest (20).

The hepatic artery can be used to transport treatment to the HCC while sparing tumor-free hepatic tissue because the hepatic artery is the sole blood supply to the tumor. The balance in blood supply from the portal vein and hepatic artery makes the difference between a regenerative nodule and HCC. ^{131}I -Lipiodol has been used with success to treat unresectable HCC (21). The hypothesis in adjuvant treatment is that ^{131}I -lipiodol emits γ -radiation with a mean penetration of 4

mm, potentially delivering a sufficient dose of radiation to the remnant liver and eradicating microscopic lesions. The intraarterial injection of radiolabeled lipiodol early (within 2–3 mo) after resection is well tolerated and was shown to be efficient in a small, randomized controlled study comparing the postoperative injection of ^{131}I -lipiodol with surveillance (7). A single postoperative injection of 1,850 MBq of ^{131}I -lipiodol decreased the recurrence rate and improved overall and disease-free survival. After learning of these results, we proposed treating our patients with ^{131}I -lipiodol. Our retrospective case-control study was based on these results (8). Our treatment protocol was slightly different, in that the therapeutic activity was higher (2,400 MBq) than in the Hong Kong trial (1,850 MBq) and was delivered slightly later (8–12 wk after resection instead of 6–8 wk). We used a higher dose for practical reasons, because ^{131}I -lipiodol is available in France only as 2,400-MBq vials and because even after repeated injections in a palliative setting we never observed hepatic toxicity. This dose corresponded to a higher radiation dose to the remnant liver (5,000–5,500 cGy vs. 4,500 cGy) but was, as expected, well tolerated. We preferred delivering the treatment slightly later than did Lau et al. to avoid surgical side effects during the radioprotective period and to avoid impairing the healing process.

Our conclusions are still in favor of this adjuvant treatment. Disease-free survival was significantly longer in patients given adjuvant treatment, apparently because of more delayed (mean of 21 vs. 26.5 mo) and less frequent (7 vs. 15) recurrence. When considering the timing of these recurrences, one can see that the number of real recurrences was lower in patients given adjuvant treatment whereas the frequency of second cancers remained unchanged. In this retrospective analysis, 2 patients who exhibited a small zone of ^{131}I -lipiodol retention (<15 mm) on the CT scan obtained 7 d after ^{131}I -lipiodol injection were not considered to have recurrences (Fig. 4), and subsequent recurrence was not observed (were they cured by this injection?!). The overall survival curves were not significantly different between the 2 treatment groups despite a one-third improvement in 5-y survival (39% vs. 27%). This lack of statistical significance could be related to the small size of this series, to a potential bias in patient selection caused by lack of randomization, or to eradication of preexisting microscopic tumor foci by ^{131}I -lipiodol—

an event that might significantly improve survival but might not prevent de novo tumor formation arising from the underlying liver disease. At least, ^{131}I -lipiodol treatment did not appear to induce any undue mortality from liver failure. The use of ^{188}Re would probably be a better way to deliver this internal radiation therapy (21–23), because this radionuclide has a higher-energy β -emission, a wider cytotoxic range, and a shorter physical half-life, limiting radiation protection problems to a few hours. Unfortunately, despite this shorter half-life, at least 1 case of lung toxicity with ^{188}Re -4-hexadecyl-1-2,9,9-tetramethyl-4,7-diaza-1,10-decanethiol and lipiodol has occurred, as described in a recent paper from Lambert et al. (22). In that patient, the absorbed lung doses were, respectively, 4.6 and 5.8 Gy, far from the usual toxic doses. Another option for selective internal radiation therapy could be the use of intrahepatic arterial administration of ^{90}Y -microspheres, perhaps after simulation using $^{99\text{m}}\text{Tc}$ -macroalbumin aggregates. This option gives an objective response in more than 20% of patients and appears to be well tolerated (24).

CONCLUSION

This retrospective final analysis of matched patients is in line with the results of the princeps study demonstrating promise for the postoperative arterial injection of ^{131}I -lipiodol after resection of HCC. These results point out the need for solid evidence confirming the results presented by Lau et al. (7); a randomized controlled trial to confirm the benefit of ^{131}I -lipiodol adjuvant therapy is ongoing.

REFERENCES

- Parfitt JR, Marotta P, Alghamdi M, et al. Recurrent hepatocellular carcinoma after transplantation: use of a pathological score on explanted livers to predict recurrence. *Liver Transpl.* 2007;13:543–551.
- Shah SA, Cleary SP, Wei AC, et al. Recurrence after liver resection for hepatocellular carcinoma: risk factors, treatment, and outcomes. *Surgery.* 2007;141:330–339.
- Tanaka S, Noguchi N, Ochiai T, et al. Outcomes and recurrence of initially resectable hepatocellular carcinoma meeting Milan criteria: rationale for partial hepatectomy as first strategy. *J Am Coll Surg.* 2007;204:1–6.
- Ohmoto K, Yoshioka N, Tomiyama Y, et al. Thermal ablation therapy for hepatocellular carcinoma: comparison between radiofrequency ablation and percutaneous microwave coagulation therapy. *Hepatogastroenterology.* 2006;53:651–654.
- Mazzaferro V, Romito R, Schiavo M, et al. Prevention of hepatocellular carcinoma recurrence with alpha-interferon after liver resection in HCV cirrhosis. *Hepatology.* 2006;44:1543–1554.
- Muto Y, Moriwaki H, Ninomiya M, et al. Prevention of second primary tumors by an acyclic retinoid, polyprenoic acid, in patients with hepatocellular carcinoma. Hepatoma Prevention Study group. *N Engl J Med.* 1996;334:1561–1567.
- Lau WY, Leung TW, Ho SK, et al. Adjuvant intra-arterial iodine-131-labelled lipiodol for resectable hepatocellular carcinoma: a prospective randomised trial. *Lancet.* 1999;353:797–801.
- Boucher E, Corbinais S, Rolland Y, et al. Adjuvant intra-arterial injection of iodine-131-labeled lipiodol after resection of hepatocellular carcinoma. *Hepatology.* 2003;38:1237–1241.
- Raoul JL, Guyader D, Bretagne JF, et al. Randomized controlled trial for hepatocellular carcinoma with portal vein thrombosis: intra-arterial iodine-131-iodized oil versus chemoembolisation. *J Nucl Med.* 1994;35:1782–1787.
- Guidelines for ^{131}I -ethiodised oil (Lipiodol) therapy. *Eur J Nucl Med Mol Imaging.* 2003;30:BP20–BP22.
- Lambert B, Van de Wiele C. Treatment of hepatocellular carcinoma by means of radiopharmaceuticals. *Eur J Nucl Med Mol Imaging.* 2005;32:980–989.

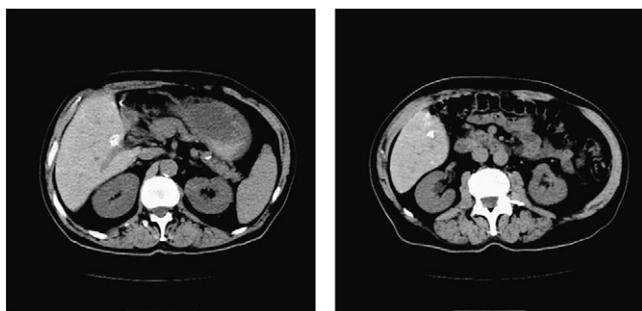

FIGURE 4. CT scans of 2 patients showing slight ^{131}I -lipiodol retention 7 d after ^{131}I -lipiodol injection.

12. Okuda K, Ohtsuki T, Obata H, et al. Natural history of hepatocellular carcinoma and prognosis in relation to treatment: study of 850 patients. *Cancer*. 1985;56:918–928.
13. Prospective validation of CLIP score: a new prognostic system for patients with cirrhosis and hepatocellular carcinoma. The Cancer of the Liver Italian Program (CLIP) Investigators. *Hepatology*. 2000;31:840–845.
14. Tan CK, Law NM, Ng HS, Machin D. Simple clinical prognostic model for hepatocellular carcinoma in developing countries and its validation. *J Clin Oncol*. 2003;21:2294–2298.
15. Fattovich G, Stroffolini T, Zagni I, Donato F. Hepatocellular carcinoma in cirrhosis: incidence and risk factors. *Gastroenterology*. 2004;127(suppl):S35–S50.
16. Bernal E, Montero JL, Delgado M, et al. Adjuvant chemotherapy for prevention of recurrence of invasive hepatocellular carcinoma after orthotopic liver transplantation. *Transplant Proc*. 2006;38:2495–2498.
17. Hasegawa K, Takayama T, Ijichi M, et al. Uracil-tegafur as an adjuvant for hepatocellular carcinoma: a randomized trial. *Hepatology*. 2006;44:891–895.
18. Soderdahl G, Backman L, Isoniemi H, et al. A prospective, randomized, multi-centre trial of systemic adjuvant chemotherapy versus no additional treatment in liver transplantation for hepatocellular carcinoma. *Transpl Int*. 2006;19:288–294.
19. Chau GY, Lui WY, Tsay SH, Chao Y, King KL, Wu CW. Postresectional adjuvant intraportal chemotherapy in patients with hepatocellular carcinoma: a case-control study. *Ann Surg Oncol*. 2006;13:1329–1337.
20. Marelli L, Stigliano R, Triantos C, et al. Treatment outcomes for hepatocellular carcinoma using chemoembolization in combination with other therapies. *Cancer Treat Rev*. 2006;32:594–606.
21. Boucher E, Garin E, Guyligomarc'h A, Olivié D, Boudjema K, Raoul JL. Intra-arterial injection of iodine-131-labeled lipiodol for treatment of hepatocellular carcinoma. *Radiother Oncol*. 2007;82:76–82.
22. Lambert B, Bacher K, Defreyne L, et al. ¹⁸⁸Re-HDD/lipiodol therapy for hepatocellular carcinoma: an activity escalation study. *Eur J Nucl Med Mol Imaging*. 2006;33:344–352.
23. Sundram F, Chau TC, Onkhuudai P, Bernal P, Padhy AK. Preliminary results of transarterial rhenium-188 HDD lipiodol in the treatment of inoperable primary hepatocellular carcinoma. *Eur J Nucl Med Mol Imaging*. 2004;31:250–257.
24. Dancy JE, Shepherd FA, Paul K, et al. Treatment of nonresectable hepatocellular carcinoma with intrahepatic ⁹⁰Y-microspheres. *J Nucl Med*. 2000;41:1673–1681.