Role of Nuclear Medicine in the Management of Cutaneous Malignant Melanoma*

Tarik Z. Belhocine¹, Andrew M. Scott², Einat Even-Sapir³, Jean-Luc Urbain¹, and Richard Essner⁴

¹Department of Diagnostic Radiology and Nuclear Medicine, St. Joseph's Hospital, London, Ontario, Canada; ²Centre for PET and Ludwig Institute for Cancer Research, Austin Hospital, Heidelberg, Victoria, Australia; ³Department of Nuclear Medicine, Tel Aviv Sourasky Medical Center, Sackler School of Medicine, Tel Aviv University, Tel Aviv, Israel; and ⁴Department of Surgical Oncology, John Wayne Cancer Institute, Santa Monica, California

Malignant melanoma of the skin is one of the most lethal cancers. The disease may spread either locally or regionally and to distant sites through predictable or unpredictable metastatic pathways. Accurate staging and restaging of disease are required for appropriate treatment decision making. Routine protocols based on clinical examinations and traditional radiologic evaluations are not cost-effective for the detection of systemic disease. In the last decade, nuclear medicine techniques, such as lymphoscintigraphy-directed lymphatic mapping and sentinel lymphadenectomy and ¹⁸F-FDG PET, have played key roles in nodal and distant staging of melanoma. More recently, anatomicfunctional imaging has been improved with the development of integrated PET/CT devices or combined SPECT/CT systems. ¹⁸F-FDG-sensitive intraoperative probes have been specifically designed to detect small nodal and visceral metastases from melanoma and may become important tools for the cancer surgeon. In this article, we review the role of nuclear medicine in the assessment of malignant melanoma.

Key Words: LM/SL; SPECT/CT; ¹⁸F-FDG PET; PET/CT; ¹⁸F-FDGsensitive probe

J Nucl Med 2006; 47:957-967

Cutaneous malignant melanoma (CMM) is one of the most deadly cancers (1). Although the disease accounts for only about 4% of skin cancer–related cases, it is responsible for about 79% of skin cancer deaths. In the United States, the incidence of CMM is on the rise, and the disease-related mortality rate has dramatically increased by 50% since 1973 (2).

Early diagnosis of this highly malignant skin cancer, along with accurate staging of disease extent, is therefore essential for appropriate treatment decision making and, in turn, may give patients with melanoma the best chances of prolonged survival (3-5). From this perspective, several key variables have been identified in the natural history of CMM; these include Breslow thickness, Clark level, ulceration, tumor location, growth pattern, histological subtype, patient age and sex, and tumor status of regional lymph nodes (6). Among these clinical and pathological parameters, the histological and oncogenic status of the first node(s) draining the primary tumor, also called sentinel lymph node(s) (SLN), was found to be the most powerful prognostic factor in early-stage melanoma patients (7,8). Logically, the American Joint Committee on Cancer (AJCC) recently incorporated the histological status of SLN into its latest staging system for CMM, as shown in Tables 1 and 2 (9).

In addition to the propensity of melanoma tumor cells to progress in an orderly fashion from the primary tumor to the regional lymph nodes, the importance of hematogenous factors that may be the cause of extranodal metastases early in the course of disease also should be considered (10-12). Local and distant lesions from the primary site may be discovered in patients with no regional lymph node disease (13). Routine protocols, including physical examination and conventional imaging techniques, such as chest radiography, ultrasonography, CT, and MRI, are of limited value for identifying systemic melanoma, especially in asymptomatic patients with metastatic SLNs (14). A highly sensitive whole-body imaging procedure, such as PET with 18 F-FDG as a marker of malignancy, is needed for the proper staging and restaging of high-risk melanomas (15).

In today's clinical practice, PET/CT scanners allow for the simultaneous assessment of both metabolic and anatomic characteristics of the primary tumor and its potential local, regional, and distant extension (*16*). Similarly, more accurate localization of SLNs before surgery is achievable with the new hybrid SPECT/CT systems (*17*). In translational research, ¹⁸F-FDG–sensitive intraoperative probes are being designed specifically to optimize the detection of melanoma tumor sites in vivo (*18*).

In this continuing education article, we review the clinical contribution of current nuclear medicine technologies to the

Received Dec. 28, 2005; revision accepted Apr. 20, 2006.

For correspondence or reprints contact: Tarik Z. Belhocine, MD, PhD, Department of Diagnostic Radiology and Nuclear Medicine, St. Joseph's Hospital-Lawson Health Sciences Center, 268 Grosvenor St., London, Ontario 6NA 4V2, Canada.

E-mail: tarikbelhocine@yahoo.fr

^{*}NOTE: FOR CE CREDIT, YOU CAN ACCESS THIS ACTIVITY THROUGH THE SNM WEB SITE (http://www.snm.org/ce_online) THROUGH JUNE 2007.

TABLE 1 TNM Staging System for CMM

Т	Ν	М
T1: ≤1 mm	N1: 1 metastatic node	M1a: distant skin, subcutaneous tissue, or nodal metastases
T2: 1.01–2.00 mm	N2: 2 or 3 metastatic nodes	M1b: lung metastases
T3: 2.01–4.00 mm	N3: ≥4 metastatic nodes, matted metastatic nodes, or satellite or in-transit metastases	M1c: all other visceral metastases, any distant metastases
T4: >4.0 mm		
Ta: without ulceration	Na: micrometastases detected by LM/SL	M1a: LDH normal
Tb: with ulceration For T1 tumors: a or level II or III	Nb: macrometastases	M1b: LDH normal
b or level IV or V	Nc: satellite or in-transit metastases without metastatic nodes	M1c: either LDH normal or any distar metastases with elevated LDH

optimal management of CMM. To this end, we have defined several learning objectives to best address the topic.

PATTERNS OF DISSEMINATION

Understanding the patterns of dissemination of CMM is essential for defining the most effective imaging work-up schedule (10,11). In the natural course of CMM, 3 different metastatic pathways have been well identified; these include local extension via satellite metastases (metastatic nodules within 2 cm from the primary site) or in-transit metastases (metastatic lymphatic drainage between the primary site and the first regional lymph node basin), regional extension to regional lymph nodes, and distant extension to visceral and nonvisceral organs. Patterns of dissemination are shown in Figure 1.

Regardless of the depth of the primary tumor, most patients who have melanoma classified as AJCC clinical stage I or II (or any T N0 M0) at the time of diagnosis will ultimately develop regional lymph node metastases as the first presentation of disease spread (10). In a few patients, nodal disease may occur without simultaneous distant metastases; this subset of patients is the most likely to benefit from lymphatic mapping and sentinel lymphadenectomy (LM/SL), complete lymphadenectomy, or adjuvant immunotherapy (7,8).

AJCC stage		Clinical stage		Р	athological stage	
0	Tis	N0	MO	Tis	NO	M0
IA	T1a	NO	MO	T1a	NO	M0
IB	T1b T2a	N0 N0	M0 M0	T1b T2a	N0 N0	M0 M0
IIA	T2b T3a	N0 N0	M0 M0	T2b T3a	N0 N0	M0 M0
IIB	T3b T4a	N0 N0	M0 M0	T3b T4a	N0 N0	M0 M0
IIC	T4b	NO	M0	T4b	NO	M0
Ш	T4b	NO	M0			
IIIA	Any T	N1, N2, N3	M0	T1-T4a	N1a or N2a	M0
IIIB				T1–T4a T1–T4a or T4b	N1a or N2a N1b or N2b N2c	M0
IIIC				T1–T4b T1–T4b Any T	N1b N2b N3	M0
IV	Any T	Any N	Any M1	Any T	Any N	Any M ⁻

TABLE 2AJCC Staging System for CMM

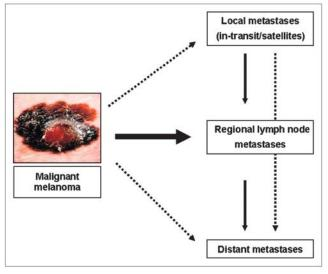

FIGURE 1. According to orderly progression of malignant melanoma, main pathway for tumor spread involves regional lymph nodes draining primary tumor. Melanoma tumor cells may skip first nodal station, resulting in either local (satellite or in-transit) metastases or distant metastases.

Most patients with lymph node metastases develop extranodal disease, such as satellite or in-transit metastases or distant metastases (11). Recent data highlighted the simultaneous occurrence of satellite or in-transit metastases and distant metastases with nodal metastases, suggesting that the hematogenous spread and lymphatic spread pathways may occur concomitantly (11–13). On the basis of clinical and radiologic findings, distant metastases from CMM may affect all organs at variable frequencies: skin (13%–38%), distant lymph nodes (5%–34%), lungs (18%–36%), pleura (3%), liver (14%–20%), central nervous system (2%– 20%), bone (4%–17%), gastrointestinal tract (1%–8%), heart (<1%), pancreas (3%), adrenal glands (1%–11%), kidneys (<1%), and thyroid gland (<1%). Rates of metastases are much higher in autopsy studies (11,13,19–25). Sites and rates of distant metastases from CMM are reported in Figure 2.

Early Stages of Disease: AJCC Stages I and II

LM/SL. In early-stage melanoma (AJCC stage I or II), LM/SL has become the standard of care for the staging of regional lymph nodes (26). The functional routes of lymphatic drainage revealed by LM/SL may contradict Sappey anatomic guidelines (27,28). Hence, in patients with localized CMM, LM/SL enables surgeons to assess the histological status of regional lymph node basins through predictable and unpredictable SLNs.

Compelling evidence from the literature indicates that LM/SL is the procedure of choice for the detection of occult regional lymph nodes metastases, particularly in patients presenting with an intermediate Breslow thickness (1–4 mm) (7,8). Typically, the LM/SL technique includes preoperative lymphoscintigraphy with dynamic sequences and static views and then intraoperative detection with a blue dye or a hand-held γ -probe (26,29,30).

Preoperative lymphoscintigraphy is the first step in the lymphatic mapping procedure and is considered a "road map" guiding the surgeon, especially for localizing unpredictable lymphatic drainage patterns (27–29). Ideally, the lymphoscintigraphy report should include the following information:

- Identification of all draining hot nodes, because not all hot nodes are SLNs, and the SLN is not necessarily the hottest node (*31*).
- Identification of all drainage basins. Multiple hot nodes that belong to a single basin should be differentiated from multiple hot nodes that belong to separate basins and need to be identified at surgery and examined (*32,33*).
- Identification of unpredictable SLNs, including intransit lymph nodes (i.e., lymph nodes located between

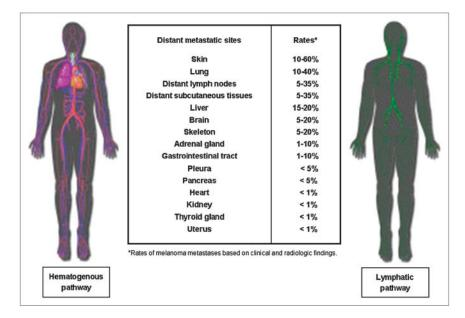

FIGURE 2. Tumor dissemination in CMM involves both lymphatic and hematogenous pathways. During course of disease, any organ may be affected, including skin and subcutaneous, nodal, and visceral sites.

the primary tumor site and a drainage basin) and aberrant lymph nodes (i.e., lymph nodes located outside a standard drainage basin). The incidence of metastatic in-transit or aberrant nodes in melanoma has been reported to vary between 14% and 22% (34). The highest incidence of in-transit SLNs occurs in posterior trunk melanoma, most often at the triangular intermuscular space lateral to the scapula, followed by melanoma in the anterior trunk, the head and neck, the upper limbs, and the lower limbs (27,28,33,35).

• Confirmation of true nodal versus nonnodal sites of uptake, such as skin folds, radiopharmaceutical contamination, and lymphangioma, which are common causes of false-positive results on conventional planar images (*36*). This confirmation relies on various technical factors, including the choice of radiocolloids, the appropriate mode of injection, the performance of early dynamic acquisition and of multiprojection planar imaging of all potential drainage basins, and the use of body-outlining methods to facilitate the topographic localization of scintigraphy findings. The latter can be achieved with a radioactive source (i.e., a hand-held point source, a ⁵⁷Co flood source for simultaneous transmission imaging) or a coregistration using the scintigraphy and CT data (*29,30,35*).

LM/SL and SPECT/CT. The recent introduction of hybrid systems consisting of CT (low dose or diagnostic) and a γ -camera combined in a single gantry enables transmission (CT) and emission (SPECT) procedures to be performed during the same study, with automatic fusion of images from both modalities. External or internal landmarks are not needed for hybrid SPECT/CT imaging. The radiation dose added to the scintigraphic procedure when low-dose CT is performed ranges from 1.3 mGy at the center to 5 mGy at the surface of the body. However, it may reach 20 mGy when fully diagnostic CT is performed (*17,36*).

SPECT/CT acquisition is performed after dynamic and static planar images are obtained. SPECT is performed first, and then low-dose CT is performed. With a hybrid system, the quality of SPECT images is improved by the use of CT maps for attenuation correction. The anatomic localization of lesions is more accurate, as it is determined by the 3-dimensional data of SPECT and by the anatomic details of CT (Fig. 3). Images of the relevant fused SPECT/CT slices in the 3 planes are given to the surgeon before surgery. The technical details for a SPECT/CT protocol in patients who have melanoma and are undergoing LM/SL are provided in Table 3.

The clinical information added by SPECT/CT may be valuable when one is reporting lymphoscintigraphy findings in the 4 categories mentioned earlier, particularly in patients with melanoma of body parts with complex lymphatic drainage systems, such as the head and neck and the posterior trunk (35,37). For instance, SPECT/CT was shown to identify hot nodes missed on planar images, including nodes invaded by metastases in 43% cases of

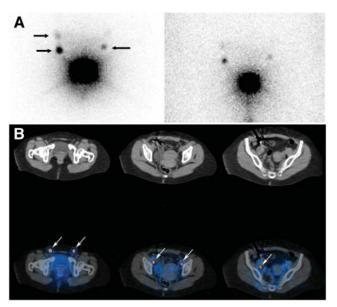

FIGURE 3. (A) On preoperative lymphoscintigraphy images, planar views with (right) and without (left) ⁵⁷Co flood revealed 3 hot nodes in both inguinal regions (arrows). (B) On SPECT/CT images, 5 hot nodes (from left to right) were found to be bilateral superficial and deep inguinal node basins and right external iliac pelvic node (arrows).

primary melanoma located in the head and neck or trunk region. These SLNs identified by SPECT/CT were nodes hidden by injection site scattered radiation, deeply located nodes, or in-transit nodes. Multiple drainage basins were clearly identified in 50% of patients with trunk melanoma and in 33% patients with head and neck malignancy.

TABLE 3 SPECT/CT Protocol for LM/SL in CMM

SPECT/CT data	Acquisition parameters
Emission (SPECT)	Acquisition mode = SPECT, mode L FOV = 180° anterior or posterior (depending on melanoma site) Matrix size = 128×128 Rotation angle = 3° angle step Time frame = $20-25$ s/frame Reconstruction method = FBP (Metz filter) or OSEM Attenuation correction method = CT maps
Transmission (CT)	Acquisition mode = low-dose CT* Voltage = 140 kVp Current = 2.5 mA Beam filter = 0.5 mm FOV ^{\dagger} = half-scan acquisition over 220° Time slice = 16 s/transaxial slice

^{*}Parameters listed are for a commercially available low-dose CT system.

[†]Full FOV consisting of 40 slices is completed in 10 min. FOV = field of view; FBP = filtered backprojection; OSEM =

ordered-subsets expectation maximization.

Overall, the use of SPECT/CT for SLN detection is still in its infancy. However, the initial results are promising for the better surgical management of melanoma. This anatomic–functional technique enables more accurate nodal staging and has the potential for reducing morbidity from primary melanomas of the trunk and the head and neck. Further multicenter studies aimed at evaluating the added value of SPECT/CT for LM/SL will help provide more experience in this new field of investigation.

Whole-Body ¹⁸F-FDG PET. Cumulative data from 11 referenced series including 610 patients with early-stage melanoma showed that whole-body ¹⁸F-FDG PET had a low mean sensitivity of 17.3% (0%-40%) for detecting SLN metastases (38-48). Literature data are summarized in Table 4. In line with these clinical data, a simulation study confirmed that current PET devices with a spatial resolution of about 4-6 mm have sensitivities of less than 50% for the detection of SLN metastases from melanoma (49). Previous data showed that the sensitivity of ¹⁸F-FDG PET varied significantly with the sizes of lymph node metastases (50). PET sensitivity was only 23% for lymph nodes of less than 5 mm and increased to 83% and 100% for lymph nodes of 6-10 mm and of greater than 10 mm, respectively. More recent data showed that the mean aggregated SLN tumor volume was 4.3 mm³ (0.07-523 mm³), whereas the mean volume identified by mid-end PET scanners was about 65 mm^3 for a spatial resolution approaching 4 mm (51). Accordingly, the minimal threshold to reach 90% sensitivity with ¹⁸F-FDG PET was estimated to be 78 mm³. Below this tumor volume (i.e., <78 mm³), PET sensitivity dropped to 14% (52). Therefore, regardless of PET protocols and equipment, metabolic imaging is inaccurate for the detection of small nodal metastases from melanoma, which are most often only 1-2 mm in size.

LM/SL and Whole-Body ¹⁸*F-FDG PET.* In view of the complex metastatic behavior of CMM, the occurrence of metastases bypassing the first regional nodal basin should be considered even in early stages of disease (6,53). In a retrospective series of 13 patients who had melanoma and

who underwent both LM/SL and whole-body ¹⁸F-FDG PET within 4 mo, Quan et al. reported 38% discordant findings at initial staging (5/13 patients) (54). Among them, 2 patients with negative LM/SL had distant metastases detected by ¹⁸F-FDG PET, whereas 2 patients with SLN metastases had negative ¹⁸F-FDG PET. In 1 patient with no SLN identified, PET detected metastases (54). Similarly, Vereecken et al. recently emphasized the importance of extensive initial staging for intermediate or high-risk melanomas (Breslow thickness of ≥ 1 mm, regression, and ulceration) (47). In their series including 43 patients, extensive staging based on LM/SL and CT allowed early treatment in 12 patients (28%). Although the role of ¹⁸F-FDG PET alone was essentially limited to the detection of SLN metastases, newly integrated whole-body ¹⁸F-FDG PET/CT may prove to be clinically more cost-effective for a selected category of early-stage melanomas. Further studies are necessary to identify patients who have early-stage melanoma, who have negative LM/SL results but who are at a higher risk of distant disease, and who may best benefit from the staging capabilities of whole-body ¹⁸F-FDG PET (PET/CT). Molecular biology techniques and genetic profiling with reverse transcription-polymerase chain reaction and DNA signatures should help identify phenotypes responsible for disease progression from the primary tumor to SLNs and distant sites (54-57).

Overall, in the initial work-up of patients with AJCC stage I or II melanoma, LM/SL combined with SPECT/CT remains the procedure of choice for regional nodal staging, instead of whole-body ¹⁸F-FDG PET, because these patients have a low risk of distant metastases even with occult regional nodal disease. In particular clinical circumstances, such as when the pretest likelihood of distant metastases is no longer negligible, as in higher-risk melanomas (i.e., melanomas of the trunk and upper arms and those with a Breslow thickness of >4 mm, ulceration, and a high mitotic rate), one may reasonably consider the potential utility of whole-body ¹⁸F-FDG PET (or, better yet, PET/CT) in addition to LM/SL.

 TABLE 4

 ¹⁸F-FDG PET Versus LM/SL for Detection of Regional Lymph Node Metastases from Melanoma

Authors	Year	No. of patients (total = 610)	Mean Breslow thickness (AJCC stage)	PET sensitivity (%)*	Reference
Wagner et al.	1999	70	>1 mm (I, II, or III)	16.7	38
Acland et al.	2001	50	2.41 mm	0.0	39
Kokoska et al.	2001	18	>1 mm (I or II)	40.0	40
Belhocine et al.	2002	21	1.54 mm (I or II)	14	41
Havenga et al.	2003	55	>1 mm (l or II)	15.4	42
Longo et al.	2003	25	>1 mm (l or II)	22	43
Schafer et al.	2003	40	2.07 mm (I or II)	0.0	44
Hafner et al.	2004	100	>1 mm (l or II)	8	45
Fink et al.	2004	48	>1 mm (I or II)	13.0	46
Vereecken et al.	2005	39	1.84 mm (I or II)	40	47
Wagner et al.	2005	144	2.8 mm (I or II)	21.0	48

Advanced Stages of Disease: AJCC Stages III and IV

Conventional Staging. Malignant melanoma of the skin can spread widely and unpredictably throughout the body. Median survival after the appearance of distant metastases is approximately 6 mo (6). Patients with AJCC stage III or IV melanoma, including those with clinically identified metastases that have been surgically resected, are at high risk for recurrent disease. Accurate staging is therefore important to determine the usefulness of potentially curative surgery or radiation therapy in patients with recurrent disease. Guidelines for the clinical and radiologic follow-up of these patients are sparse (4). Most often, follow-up regimens are tailored to each patient on the basis of the sites involved and the completeness of surgery.

The value of a comprehensive clinical history and physical examination should not be underestimated for the detection of recurrent disease. In routine practice, these "low-tech tools" provide the foundation for all other diagnostic studies, including measurement of the levels of serum lactate dehydrogenase, serum S-100 protein, and C-reactive protein, chest radiography, and chest CT combined with CT of the abdomen and pelvis, to completely assess the chest, mediastinum, abdomen, and pelvis for recurrent disease (58-62). Nonetheless, conventional staging investigations (ultrasonography, CT of the chest, CT of the abdomen, and brain MRI, with or without bone scanning) have limited sensitivity and specificity for the detection of melanoma metastases, particularly in asymptomatic patients (14,63,64). In studies of patients with stage II-IV melanoma, these routine imaging techniques have a sensitivity of 57%-81% and a specificity of 45%-87% for single melanoma lesions (65-67). In a further study of 347 patients with clinical stage III melanoma, CT scans identified twice as many false-positive as true-positive melanoma lesions (68).

Whole-Body ¹⁸F-FDG PET. Whole-body ¹⁸F-FDG PET is the newest addition to the armamentarium of the clinician searching for metastatic disease. PET has been proven to be superior to standard diagnostic procedures for the detection of distant metastases. In studies and meta-analyses reported in the literature, the sensitivity, specificity, and accuracy of ¹⁸F-FDG PET for detecting recurrent melanoma ranged from 70% to 100% (15,65–67,69–73). Accordingly, ¹⁸F-FDG PET was found to be particularly sensitive and specific for detecting soft-tissue and lymph nodes metastases that could not be assessed by clinical examination and that were not demonstrated by CT. ¹⁸F-FDG PET also was shown to detect disease up to 6 mo earlier than conventional techniques (15,66,74). In studies directly comparing ¹⁸F-FDG PET with conventional imaging in patients with recurrent melanoma, ¹⁸F-FDG PET showed superior accuracy for detecting both local-regional and distant metastases (Fig. 4) (69,70). Most lesions missed by ¹⁸F-FDG PET are typically less than 1 cm in diameter and are mainly pulmonary and hepatic or located in the brain (75). The vast majority of these false-negative results can be detected by CT or MRI for brain metastases. As such, whole-body ¹⁸F-FDG PET should complement rather

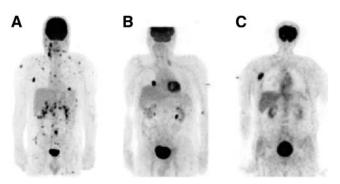

FIGURE 4. (A) A 45-y-old-man with history of melanoma of right neck presented with palpable lymph nodes in right neck. ¹⁸F-FDG PET showed extensive metastatic disease. (B) A 73-y-old-man with history of melanoma of left scalp presented with undetermined lung nodule in right lower lobe. ¹⁸F-FDG PET scan showed single metastasis in right lung; lesion was suitable for resection. (C) A 61-y-old-man with history of melanoma on back presented with posterior neck lesion. ¹⁸F-FDG PET scan showed only right axillary mass and no other sites of metastatic disease.

than replace CT or MRI in patients with suspected recurrent disease. Most lesions missed by CT are located in the abdomen, suggesting that ¹⁸F-FDG PET can especially assist in staging for this region. ¹⁸F-FDG PET also has been compared with other staging techniques for metastatic melanoma. In a series of 121 patients with metastatic melanoma, in which ¹⁸F-FDG PET was compared with ⁶⁷Ga scintigraphy, PET was more accurate and provided incremental and clinically important information in 10% of patients and did so at a lower cost (*76*). ¹⁸F-FDG PET is therefore the principal staging technique for the assessment of recurrent melanoma, usually in conjunction with CT of the thorax for pulmonary lesions and MRI of the brain for possible brain metastases.

Unsuspected additional primary tumors also may be detected by use of ¹⁸F-FDG PET in the follow-up of patients with metastatic melanoma. In a series of 92 patients with primarily AJCC stage IV melanoma, 7 new primary tumors were detected by ¹⁸F-FDG PET, emphasizing the importance of considering differential diagnoses and obtaining a tissue diagnosis, particularly at the time of the first relapse (*70*).

Information on the direct impact of ¹⁸F-FDG PET on the clinical management of melanoma strongly supports its role in the assessment of potential recurrent disease. In the majority of cases, whole-body ¹⁸F-FDG PET alters the decision to perform surgery for recurrent disease. Surgery can be curative for stage III disease and is the only therapy that influences survival in patients with stage IV disease (77). Up to one quarter of patients with metastatic disease are candidates for potentially curative surgical resection, and 20% of patients for whom curative resection is achieved become long-term survivors (78). Retrospective studies of patients with predominantly stage III and IV disease suggested that ¹⁸F-FDG PET results influenced disease management for 22%–49% of patients (67,69,79,80). In 2 prospective studies, ¹⁸F-FDG PET results changed disease management 15% of the time in a series of

95 patients with stage III disease and contributed to a change in therapy 40% of the time in a series of 58 patients with suspected recurrent melanoma (*81,82*). In a recent study of patients with primarily AJCC stage IV disease, the impact of ¹⁸F-FDG PET scans on disease management was well documented in 40 of 126 patients (32%), particularly in assisting in the selection of patients for surgery (*70*). However, ¹⁸F-FDG PET can miss small-volume disease or micrometastatic disease, as evidenced by some false-negative ¹⁸F-FDG PET studies and by the number of patients who relapsed soon after surgery. Therefore, ¹⁸F-FDG PET can help to guide the appropriate use of surgery in this patient population but may not guarantee a long-term favorable outcome after surgery.

Whole-body ¹⁸F-FDG PET also may play a useful role in the monitoring of metastatic melanoma. This role may be particularly relevant in patients who have unresectable regional or distant metastatic disease and who are included in immunotherapy or chemotherapy protocols. At this stage of advanced disease, chemotherapy has never been shown to provide an overall survival benefit, although it induces occasional transient disease regression. Immunotherapy has been shown to have more notable effects, with durable responses being achieved with high-dose interleukin 2 and interferon. These results led to the approval of the former for the treatment of metastatic disease and to the evaluation of the latter as an adjuvant therapy (83). However, the apparent inability of any agent tested to improve overall survival in patients with melanoma urgently supports the need for alternative therapies. As reported for other tumor types, ¹⁸F-FDG PET has been shown to accurately detect early metabolic responses to conventional and experimental therapies in patients with metastatic melanoma (Fig. 4). The timely incorporation of whole-body ¹⁸F-FDG PET into clinical trial protocols may help to improve the efficacy of treatment regimens, including dosage and scheduling optimization (84).

Whole-Body ¹⁸F-FDG PET/CT. The development of combined PET/CT scanners has dramatically changed the approach to PET image interpretation. The seamless integration of anatomic (CT) and metabolic (PET) images allows for the more accurate determination of abnormal sites and their clinical relevance (85,86). The superior accuracy of PET/CT over that of PET in the assessment of metastatic melanoma has already been reported (16,87). PET/CT has a significant impact on the interpretation of suspected metastatic lesions (Fig. 5). Also, the false-negative

and false-positive rates of ¹⁸F-FDG PET can be reduced through the use of PET/CT, particularly by providing clarity for normal ¹⁸F-FDG uptake variants (*88–91*). In a recent study including 250 patients with melanoma (AJCC stages I–IV), PET/CT was found to be significantly more accurate than PET alone and CT alone for the staging of visceral and nonvisceral metastases. Noteworthy was that the CT portion of PET/CT was particularly helpful for the detection of lung metastases, which are often missed by PET alone. These data also showed an incremental treatment impact of PET/CT in the settings of restaging and therapy control in patients with melanoma (*92*). Figure 6 shows the added value of PET/CT for differentiating physiologic from pathologic ¹⁸F-FDG uptake patterns.

The precise anatomic localization of sites of abnormal ¹⁸F-FDG uptake enables the identification of patients who are suitable for surgery as well as the localization of isolated metastases (Fig. 7) (16,71,88). PET/CT is also helpful for the staging of unusual sites of primary melanoma, such as ocular melanoma and vaginal melanoma (93-95). In addition, PET/CT can identify incidental metastatic melanoma in patients with other malignancies, although this is an unusual finding (90).

PET/CT has been shown to play a potential role in patients undergoing clinical trials for new therapeutics. Further assessment of this technology, including the ability to integrate PET/CT data in therapy planning, is important for the management of melanoma in the future. Table 5 summarizes the added value of PET/CT for the management of malignant melanoma.

In an effort to standardize the acquisition procedure for integrated PET/CT scanners, a joint working group involving the American College of Radiology, the Society of Nuclear Medicine, and the Society of Computed Body Tomography and Magnetic Resonance recently recommended the inclusion of images of both upper and lower extremities for patients with malignant melanomas that involve the extremities and images of the head for patients with known or suspected scalp involvement (96).

¹⁸*F*-*FDG*–*Sensitive Probe.* The role of surgery in recurrent or metastatic cancer is being redefined. With the advance of tools of early diagnosis and improvements in systemic therapy, metastasectomy and cytoreductive surgical techniques in selected cases are considered viable management options. Retrospective data suggested improved survival in patients who had stage IV melanoma

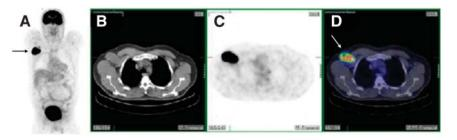

FIGURE 5. A 70 y-old-man with history of malignant melanoma presented with right axillary lymph node enlargement. (A) Coronal ¹⁸F-FDG PET scan showed right axillary disease (arrow). (B) CT scan. (C) Transaxial ¹⁸F-FDG PET scan. (D) Coregistered PET/CT images showed uptake of ¹⁸F-FDG in right axillary lymph node (arrow).

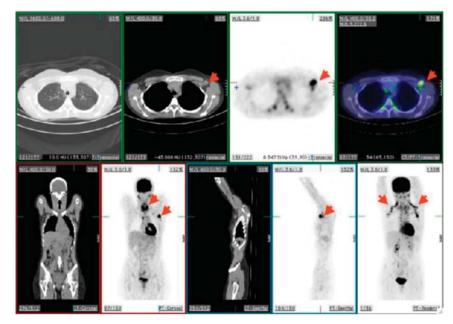

FIGURE 6. A 25-y-old-woman with left axillary melanoma on biopsy was referred for PET/CT scan. ¹⁸F-FDG PET scans showed ¹⁸F-FDG uptake in left axillary node (arrow). Uptake in neck and costovertebral regions was consistent with physiologic muscle and fat uptake (arrow). Thyroid uptake also was noted and was consistent with mild inflammatory change only (arrow). Patient was classified as having AJCC stage IIIB disease.

and who underwent complete resection of limited metastatic disease followed by immunotherapy (97).

In the era of ¹⁸F-FDG PET and increasingly of PET/CT, many clinical studies have attested to the sensitivity and accuracy of metabolic imaging for the evaluation of malignant melanoma (*15*,65–67,69–73,92). The photons that are released during the annihilation process and that are detected for imaging also can be captured by a hand-held probe designed to process high-energy photons. A hand-held ¹⁸F-FDG–sensitive intraoperative probe can be a valuable adjunct for the surgical localization of PET-positive tumors (*98*).

A pilot study performed at the John Wayne Cancer Institute showed the feasibility of a hand-held ¹⁸F-FDG–sensitive intraoperative probe in metastatic or recurrent melanoma (*18*). All patients selected for PET probe–guided diagnostic exploratory surgery had a positive ¹⁸F-FDG PET scan, which revealed abnormal focal uptake during a comprehensive workup without any prior cancer diagnosis. The PET probe detected all ¹⁸F-FDG PET–positive lesions. The smallest detectable lesion was 0.5 cm. In addition, the PET probe was instrumental in the localization of lesions that were not seen on the preoperative imaging study (retroperitoneal foci) or not immediately apparent at surgical exploration, particularly in a previously explored field (neck, axilla, and abdomen). The probe also was helpful for detecting nonpalpable lesions (neck, axilla, lungs, and soft tissue). Reports from other centers also highlighted the potential of an intraoperative PET probe for the detection of occult recurrent melanoma after ¹⁸F-FDG PET or PET/CT (*99,100*).

At present, ¹⁸F-FDG imaging represents the standard for functional and biologic imaging in oncology. However, areas of physiologic ¹⁸F-FDG uptake have been shown to considerably limit the detection efficacy of an intraoperative PET probe. New PET radiopharmaceuticals, particularly fluorinated agents, may yield better in situ tumor-to-background ratio profiles than ¹⁸F-FDG for a given lesion. For instance, Cobben et al. reported the early results of ¹⁸F-fluoro-Lthymidine (¹⁸F-FLT) imaging in patients with melanoma (*101*). Unlike ¹⁸F-FDG, ¹⁸F-FLT does not accumulate in the brain. This specific pattern of uptake would make ¹⁸F-FLT a better PET probe agent for explorations of the head and neck. The same agent, however, would be a poor choice for explorations of hepatic lesions because of the high physiologic background related to ¹⁸F-FLT metabolism.

In summary, a PET probe with further refinements in design and technical performance might prove to be a

FIGURE 7. A 45-y-old-woman with metastatic melanoma was referred for evaluation of paraaortic lymph nodes. (A) Whole-body PET in rotating view showed focal area of ¹⁸F-FDG uptake in right upper abdomen (arrow); this uptake was confirmed on transaxial slices from CT scan (B) and

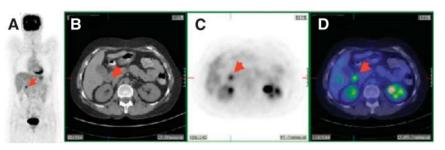

PET scan (C). (D) Fused PET/CT images localized ¹⁸F-FDG–avid foci in second part of duodenum, consistent with metastatic deposit (arrows). No abnormality of paraaortic lymph nodes was observed.

TABLE 5

Added Value of Integrated PET/CT for Management of CMM

Advantage of integrated PET/C	CT Clinical indications
Reduction of scanning duration with CT transmission Identification of normal and benign ¹⁸ F-FDG uptake patterns Anatomic localization of ¹⁸ F-FDG-avid metastatic disease Identification of non- ¹⁸ F-FDG-avid metastatic sites with concurrent CT scan	Initial Staging* Treatment decision making: Selection of patients suitable for surgery Guidance of surgical procedures Guidance of radiation therapy Evaluation of tumor response to therapy Restaging† Follow-up surveillance Selection of melanoma patients for clinical trials evaluating new therapeutic protocols

*Staging of distant nodal and visceral metastases in patients with AJCC stage III or IV melanoma.

 $^{\rm t}{\rm D}{\rm etection}$ or exclusion of local-regional or distant recurrences or both.

useful tool in the surgical management of recurrent or metastatic disease (100). The surgical indications of a PET probe will be individually determined on the basis of tumor and patient characteristics as well as the patterns of biodistribution of the selected PET radiopharmaceuticals. Until now, the clinical benefit of metastasectomy in melanoma or other cancer types has not been substantiated by controlled studies. The real clinical value of a PET probe can be supported only if such benefit can be demonstrated in clinical trials. Table 6 summarizes the role of nuclear medicine procedures in the management of CMM.

CONCLUSION

CMM is one of the most aggressive cancers. The coexistence of various metastatic pathways based on lymphangiogenesis and angiogenesis requires a comprehensive assessment of disease before and after treatment.

Nuclear medicine–based techniques, such as LM/SL, ¹⁸F-FDG PET and, more recently, anatomic–functional imaging with hybrid devices, such as PET/CT and SPECT/CT, play a pivotal role in the overall management of CMM. To this end, each procedure should be performed by taking into account the natural course of the disease. A large body of evidence has already shown the utility of LM/SL in early stages of disease (AJCC stages I and II), whereas ¹⁸F-FDG PET is preferably indicated in advanced stages of disease (AJCC stages III and IV). In addition, metabolic imaging with ¹⁸F-FDG has been proven to be the technique of choice for the posttherapy monitoring of patients with melanoma.

The recent introduction of combined PET/CT devices will significantly improve the diagnostic accuracy of metabolic imaging in the evaluation of patients with melanoma. Initial data also have highlighted the added value of hybrid SPECT/CT for the more accurate localization of SLNs with LM/SL, particularly in patients with head and neck melanomas and trunk melanomas. Along with optimized intraoperative ¹⁸F-sensitive probes, these technological improvements may open new avenues for image-guided therapy as well as radio-guided surgery.

Additional prospective studies to assess the performance of LM/SL plus ¹⁸F-FDG PET (PET/CT) in various categories of patients with different pretest likelihoods of metastases based on clinical, pathological, and molecular criteria need to be performed. Multicenter studies will determine the added value of SPECT/CT in patients undergoing LM/SL. Last but not least, cost-effective studies aimed at assessing the clinical

Clinical indications	First-line imaging procedures	Comments
nitial staging		
AJCC stage I or II	LM/SL	SPECT/CT is recommended in head and neck melanomas and in posterior trunk melanomas ¹⁸ F-FDG PET (or PET/CT) may be indicated
AJCC stage III or IV	Whole-body PET or, better, whole-body PET/CT [†]	eventually in high-risk melanomas* ¹⁸ F-FDG PET alone should be complemented by
AJCC stage in or iv	whole body i Er or, better, whole body i Error	thoracic CT
		¹⁸ F-FDG PET (or PET/CT) should be complemented by brain MRI
Restaging	Whole-body PET or, better, PET/CT ^{\dagger}	¹⁸ F-FDG PET alone should be complemented by thoracic CT
		¹⁸ F-FDG PET (or PET/CT) should be complemented by brain MRI

 TABLE 6

 Nuclear Medicine Platform for Management of Malignant Melanoma

*Breslow thickness of \geq 4 mm, ulceration, high mitotic rate, and melanomas of trunk and upper arms.

[†]Inclusion of images of both upper and lower extremities is recommended for patients with malignant melanomas that involve extremities, and inclusion of images of head is recommended for patients with known or suspected scalp involvement (96).

added value of ¹⁸F-FDG PET (PET/CT) in the follow-up surveillance of patients with melanoma are urgently needed to provide clinicians with a valuable imaging algorithm.

REFERENCES

- Hallberg Ö, Johansson O. Malignant melanoma of the skin: not a sunshine story! Med Sci Monit. 2004;10:336–340.
- American Cancer Society. ACS key statistics 2006. How many people get melanoma skin cancer? Available at: http://www.cancer.org/docroot/stt/stt_0.asp. Accessed April 24, 2006.
- Balch CM, Soong SJ, Atkins MB, et al. An evidence-based staging system for cutaneous melanoma. CA Cancer J Clin. 2004;54:131–149.
- Jost LM. ESMO minimum clinical recommendations for diagnosis, treatment and follow-up of cutaneous malignant melanoma. *Ann Oncol.* 2003;14:1012– 1013.
- Kirkwood JM, Strawderman MH, Ernstoff MS, Smith TJ, Borden EC, Blum RH. Interferon alfa-2b adjuvant therapy of high-risk resected cutaneous melanoma: the Eastern Cooperative Oncology Group Trial EST 1684. J Clin Oncol. 1996;14:7–17.
- Balch CM, Soong SJ, Gershenwald JE, et al. Prognostic factors analysis of 17,600 melanoma patients: validation of the American Joint Committee on Cancer melanoma staging system. J Clin Oncol. 2001;19:3622–3634.
- Morton DL, Thompson JF, Essner R, et al. Validation of the accuracy of intraoperative lymphatic mapping and sentinel lymphadenectomy for earlystage melanoma: a multicenter trial—Multicenter Selective Lymphadenectomy Trial Group. Ann Surg. 1999;230:453–463.
- Gershenwald JE, Thompson W, Mansfield PF, et al. Multi-institutional melanoma lymphatic mapping experience: the prognostic value of sentinel lymph node status in 612 stage I or II melanoma patients. *J Clin Oncol.* 1999;17:976–983.
- Balch CM, Buzaid AC, Soong S, et al. Final version of the American Joint Committee on Cancer Staging System for Cutaneous Melanoma. J Clin Oncol. 2001;19:3635–3648.
- Reintgen D, Cruse CW, Wells K, et al. The orderly progression of melanoma nodal metastases. Ann Surg. 1994;220:759–767.
- Meier F, Will S, Ellwanger U, et al. Metastatic pathways and time courses in the orderly progression of cutaneous melanoma. Br J Dermatol. 2002;147:62–70.
- Skobe M, Hamberg LM, Hawighorst T, et al. Concurrent induction of lymphangiogenesis, angiogenesis, and macrophage recruitment by vascular endothelial growth factor-C in melanoma. *Am J Pathol.* 2001;159:893–903.
- Leiter U, Meier F, Schittek B, Garbe C. The natural course of cutaneous melanoma. J Surg Oncol. 2004;86:172–178.
- Miranda EP, Gertner M, Wall J, et al. Routine imaging of asymptomatic melanoma patients with metastases to sentinel lymph nodes rarely identifies systemic disease. *Arch Surg.* 2004;139:831–837.
- Schwimmer J, Essner R, Patel A, et al. A review of the literature for wholebody FDG PET in the management of patients with melanoma. *Q J Nucl Med.* 2000;44:153–167.
- Schöder H, Larson SM, Yeung HW. PET/CT in oncology: integration into clinical management of lymphoma, melanoma, and gastrointestinal malignancies. J Nucl Med. 2004;45(suppl 1):72S–81S.
- Schillaci O. Hybrid SPECT/CT: a new era for SPECT imaging? Eur J Nucl Med Mol Imaging. 2005;32:521–524.
- Essner R, Hsueh EC, Haigh PI, Glass EC, Huynh Y, Daghighian F. Application of an [¹⁸F]fluorodeoxyglucose-sensitive probe for the intraoperative detection of malignancy. *J Surg Res.* 2001;96:120–126.
- Feun LG, Gutterman J, Burgess MA, et al. The natural history of resectable metastatic melanoma (stage IVA melanoma). *Cancer.* 1982;50:1656–1663.
- Balch CM, Soong SJ, Murad TM, Smith JW, Maddox WA, Durant JA. A multifactorial analysis of melanoma: prognostic factors in 200 melanoma patients with distant metastases (stage III). J Clin Oncol. 1983;1:126–134.
- Allen PJ, Coit DG. The surgical management of metastatic melanoma. Ann Surg Oncol. 2002;9:762–770.
- Ihde JK, Coit DG. Melanoma metastatic to stomach, small bowel, or colon. Am J Surg. 1991;162:208–211.
- Manola J, Atkins M, Ibrahim J, Kirkwood J. Prognostic factors in metastatic melanoma: a pooled analysis of Eastern Cooperative Oncology Group trials. *J Clin Oncol.* 2000;18:3782–3793.
- Cuesta Alcala JA, Caballero Martinez MC, Ripa Saldias L, et al. Therapeutic approach in adrenal melanoma: review of the literature. *Arch Esp Urol.* 2001; 54:685–690.

- Gibbs P, Cebon JS, Calafiore P, Robinson WA. Cardiac metastases from malignant melanoma. *Cancer*. 1999;85:78–84.
- Cochran AJ, Balda BR, Starz H, et al. The Augsburg Consensus: techniques of lymphatic mapping, sentinel lymphadenectomy, and completion lymphadenectomy in cutaneous malignancies. *Cancer*. 2000;89:236–241.
- Statius Muller MG, Hennipman FA, van Leeuwen PA, Pijpers R, Vuylsteke RJ, Meijer S. Unpredictability of lymphatic drainage patterns in melanoma patients. *Eur J Nucl Med Mol Imaging*. 2002;29:255–261.
- Uren RF, Howman-Giles R, Thompson JF. Patterns of lymphatic drainage from the skin in patients with melanoma. J Nucl Med. 2003;44:570–582.
- Mariani G, Gipponi M, Moresco L, et al. Radioguided sentinel lymph node biopsy in malignant cutaneous melanoma. J Nucl Med. 2002;43:811–827.
- Alazraki N, Glass EC, Castronovo F, Olmos RA, Podoloff D. Procedure guideline for lymphoscintigraphy and the use of intraoperative gamma probe for sentinel lymph node localization in melanoma of intermediate thickness 1.0. *J Nucl Med.* 2002;43:1414–1418.
- Camp ER, Cendan JC, Feezor R, Lind DS, Wilkinson E, Copeland EM. The hottest sentinel lymph node is not always the positive node. *Am J Surg.* 2004; 70:475–478.
- Intenzo CM, Kim SM, Patel JI, Lin HC, Kairys JC. Lymphoscintigraphy in cutaneous melanoma: a total body atlas of sentinel node mapping. *Radio-graphics*. 2002;22:491–502.
- Caprio MG, Carbone G, Bracigliano A, et al. Sentinel lymph node detection by lymphoscintigraphy in malignant melanoma. *Tumori*. 2002;88:S43–S45.
- Vidal-Sicart S, Pons F, Fuertes S, et al. Is the identification of in-transit sentinel lymph nodes in malignant melanoma patients really necessary? *Eur J Nucl Med Mol Imaging*. 2004;31:945–949.
- Even-Sapir E, Lerman H, Lievshitz G, et al. Lymphoscintigraphy for sentinel node mapping using a hybrid SPECT/CT system. J Nucl Med. 2003;44:1413– 1420.
- Keidar Z, Israel O, Krausz Y. SPECT/CT in tumor imaging: technical aspects and clinical applications. *Semin Nucl Med.* 2003;33:205–218.
- Mar MV, Miller SA, Kim EE. Improved localization of lymphatic drainage and sentinel node with SPECT/CT hybrid imaging of head/neck lymphoscintigraphy [abstract]. J Nucl Med. 2005;46(suppl 2):500P.
- Wagner JD, Schauwecker D, Davidson D, et al. Prospective study of fluorodeoxyglucose-positron emission tomography imaging of lymph node basins in melanoma patients undergoing sentinel node biopsy. J Clin Oncol. 1999;17:1508–1515.
- Acland KM, Healy C, Calonje E, et al. Comparison of positron emission tomography scanning and sentinel node biopsy in the detection of micrometastases of primary cutaneous malignant melanoma. J Clin Oncol. 2001;19:2674–2678.
- Kokoska MS, Olson G, Kelemen PR, et al. The use of lymphoscintigraphy and PET in the management of head and neck melanoma. *Otolaryngol Head Neck* Surg. 2001;125:213–220.
- Belhocine T, Pierard G, De Labrassinne M, Lahaye T, Rigo P. Staging of regional nodes in AJCC stage I and II melanoma: ¹⁸FDG PET imaging versus sentinel node detection. *Oncologist*. 2002;7:271–278.
- Havenga K, Cobben DC, Oyen WJ, et al. Fluorodeoxyglucose-positron emission tomography and sentinel lymph node biopsy in staging primary cutaneous melanoma. *Eur J Surg Oncol.* 2003;29:662–664.
- Longo MI, Lazaro P, Bueno C, Carreras JL, Montz R. Fluorodeoxyglucosepositron emission tomography imaging versus sentinel node biopsy in the primary staging of melanoma patients. *Dermatol Surg.* 2003;29:245–248.
- 44. Schafer A, Herbst RA, Beiteke U, et al. Sentinel lymph node excision (SLNE) and positron emission tomography in the staging of stage I-II melanoma patients. *Hautarzt*. 2003;54:440–447.
- Hafner J, Schmid MH, Kempf W, et al. Baseline staging in cutaneous malignant melanoma. Br J Dermatol. 2004;150:677–686.
- 46. Fink AM, Holle-Robatsch S, Herzog N, et al. Positron emission tomography is not useful in detecting metastasis in the sentinel lymph node in patients with primary malignant melanoma stage I and II. *Melanoma Res.* 2004;14:141–145.
- Vereecken P, Laporte M, Petein M, Steels E, Heenen M. Evaluation of extensive initial staging procedure in intermediate/high-risk melanoma patients. *J Eur Acad Dermatol Venereol.* 2005;19:66–73.
- Wagner JD, Schauwecker D, Davidson D, et al. Inefficacy of F-18 fluorodeoxy-D-glucose-positron emission tomography scans for initial evaluation in earlystage cutaneous melanoma. *Cancer.* 2005;104:570–579.
- Mijnhout GS, Hoekstra OS, van Lingen A, et al. How morphometric analysis of metastatic load predicts the (un)usefulness of PET scanning: the case of lymph node staging in melanoma. J Clin Pathol. 2003;56:283–286.
- Crippa F, Leutner M, Belli F, et al. Which kinds of lymph node metastases can FDG PET detect? A clinical study in melanoma. J Nucl Med. 2000;41:1491– 1494.

- Wagner JD, Davidson D, Coleman JJ III, et al. Lymph node tumor volumes in patients undergoing sentinel lymph node biopsy for cutaneous melanoma. *Ann* Surg Oncol. 1999;6:398–404.
- Wagner JD, Schauwecker DS, Davidson D, Wenck S, Jung SH, Hutchins G. FDG-PET sensitivity for melanoma lymph node metastases is dependent on tumor volume. J Surg Oncol. 2001;77:237–242.
- Nagore E, Oliver V, Botella-Estrada R, Moreno-Picot S, Insa A, Fortea JM. Prognostic factors in localized invasive cutaneous melanoma: high value of mitotic rate, vascular invasion and microscopic satellitosis. *Melanoma Res.* 2005;15:169–177.
- Quan VW, Iagaru A, Conti PS. Sentinel lymph node imaging and ¹⁸F-FDG PET in the staging of melanoma [abstract]. J Nucl Med. 2005;46(suppl 2):240P.
- Shivers SC, Wang X, Li W, et al. Molecular staging of malignant melanoma: correlation with clinical outcome. JAMA. 1998;280:1410–1415.
- Bostick PJ, Morton DL, Turner RR, et al. Prognostic significance of occult metastases detected by sentinel lymphadenectomy and reverse transcriptase-polymerase chain reaction in early-stage melanoma patients. J Clin Oncol. 1999;17:3238–3244.
- Nambiar S, Mirmohammadsadegh A, Doroudi R, et al. Signaling networks in cutaneous melanoma metastasis identified by complementary DNA microarrays. Arch Dermatol. 2005;141:165–173.
- Finck SJ, Giuliano AE, Morton DL. LDH and melanoma. Cancer. 1983;51: 840–843.
- Krahn G, Kaskel P, Sander S, et al. S100 beta is a more reliable tumor marker in peripheral blood for patients with newly occurred melanoma metastases compared with MIA, albumin and lactate-dehydrogenase. *Anticancer Res.* 2001;21:1311–1316.
- Smit LH, Korse CM, Hart AA, et al. Normal values of serum S-100B predict prolonged survival for stage IV melanoma patients. *Eur J Cancer.* 2005;41: 386–392.
- Deichmann M, Kahle B, Moser K, Wacker J, Wust K. Diagnosing melanoma patients entering American Joint Committee on Cancer stage IV, C-reactive protein in serum is superior to lactate dehydrogenase. *Br J Cancer*. 2004;91: 699–702.
- Garbe C, Paul A, Kahler-Späth H, et al. Prospective evaluation of a follow-up schedule in cutaneous melanoma patients: recommendations for an effective follow-up strategy. *J Clin Oncol.* 2003;21:520–529.
- Hofmann U, Szedlak M, Rittgen W, Jung EG, Schadendorf D. Primary staging and follow-up in melanoma patients: monocenter evaluation of methods, costs and patient survival. *Br J Cancer.* 2002;87:151–157.
- Weiss M, Loprinzi CL, Creagan ET, Dalton RJ, Novotny P, O'Fallon JR. Utility of follow-up tests for detecting recurrent disease in patients with malignant melanomas. JAMA. 1995;274:1703–1705.
- 65. Rinne D, Baum RP, Hor G, Kaufmann R. Primary staging and follow-up of high risk melanoma patients with whole-body ¹⁸F-fluorodeoxyglucose positron emission tomography: results of a prospective study of 100 patients. *Cancer*. 1998;82:1664–1671.
- Holder WD Jr, White RL Jr, Zuger JH, Easton EJ Jr, Greene FL. Effectiveness of positron emission tomography for the detection of melanoma metastases. *Ann Surg*, 1998;227:764–771.
- Stas M, Stroobans S, Dupont P, et al. 18-FDG PET scan in the staging of recurrent melanoma: additional value and therapeutic impact. *Melanoma Res.* 2002;12:479–490.
- Kuvshinoff BW, Kurtz C, Coit DG. Computed tomography in evaluation of patients with stage III melanoma. Ann Surg Oncol. 1997;4:252–258.
- Fuster D, Chiang S, Johnson G, Schuchter LM, Zhuang H, Alavi A. Is ¹⁸F-FDG PET more accurate than standard diagnostic procedures in the detection of suspected recurrent melanoma? *J Nucl Med.* 2004;45:1323–1327.
- Harris MT, Berlangieri SU, Cebon JS, Davis ID, Scott AM. Impact of 2-deoxy-2[F-18]fluoro-D-glucose positron emission tomography on the management of patients with advanced melanoma. *Mol Imaging Biol.* 2005;23:1–5.
- Mijnhout GS, Hoekstra OS, van Tulder MW, Teule GJ, Deville WL. Systematic review of the diagnostic accuracy of ¹⁸F-FDG PET in melanoma patients. *Cancer.* 2001;91:1530–1542.
- Finkelstein SE, Carrasquillo JA, Hoffman JM, et al. A prospective analysis of positron emission tomography and conventional imaging for detection of stage IV metastatic melanoma in patients undergoing metastasectomy. *Ann Surg Oncol.* 2004;11:731–738.
- Swetter SM, Carroll LA, Johnson DL, Segall GM. Positron emission tomography is superior to computed tomography for metastatic detection in melanoma patients. *Ann Surg Oncol.* 2002;9:646–653.
- Eigtved A, Andersson AP, Karin Dahlstrøm K, et al. Use of fluorine-18 fluorodeoxyglucose positron emission tomography in the detection of silent metastases from malignant melanoma. *Eur J Nucl Med.* 2000;27:70–75.
- Larcos G, Maisey MN. FDG-PET screening for cerebral metastases in patients with suspected malignancy. *Nucl Med Commun.* 1996;17:197–198.

- Kalff V, Hicks RJ, Ware RE, Greer B, Binns DS, Hogg A. Evaluation of highrisk melanoma: comparison of [¹⁸F]FDG PET and high-dose ⁶⁷Ga SPET. *Eur J Nucl Med Mol Imaging*. 2002;29:506–515.
- Brand C, Ellwanger U, Stroebel W, et al. Prolonged survival of 2 years or longer for patients with disseminated melanoma: an analysis of related prognostic factors. *Cancer*. 1997;70:2345–2353.
- Meyer T, Merkel S, Goehl J, Hohenberger W. Surgical therapy for distant metastases of malignant melanoma. *Cancer.* 2000;89:1983–1991.
- Damian D, Fulham M, Thompson E, Thompson J. Positron emission tomography in the detection and management of metastatic melanoma. *Melanoma Res.* 1996;6:325–329.
- Gulec SA, Faries MB, Lee CC, et al. The role of fluorine-18 deoxyglucose positron emission tomography in the management of patients with metastatic melanoma: impact on surgical decision making. *Clin Nucl Med.* 2003;28: 961–965.
- Tyler DS, Onaitis M, Kherani A, et al. Positron emission tomography scanning in malignant melanoma. *Cancer.* 2000;89:1019–1025.
- Mijnhout G, Comans E, Raijmaikers P, et al. Reproducibility and clinical value of ¹⁸F-fluorodeoxyglucose positron emission tomography in recurrent melanoma. *Nucl Med Commun.* 2002;23:475–491.
- Brown CK, Kirkwood JM. Medical management of melanoma. Surg Clin North Am. 2003;83:283–322.
- Scott AM, Lee F-T, Hopkins W, et al. Specific targeting, biodistribution and lack of immunogenicity of chimeric anti-GD3 monoclonal antibody KM871 in patients with metastatic melanoma: results of a phase I trial. J Clin Oncol. 2001;19:3976–3987.
- Beyer T, Townsend DW, Brun T, et al. A combined PET/CT scanner for clinical oncology. J Nucl Med. 2000;41:1369–1379.
- Townsend DW, Carney JP, Yap JT, Hall NC. PET/CT today and tomorrow. J Nucl Med. 2004;45(suppl 1):4S–14S.
- Lardinois D, Weder W, Hany TF, et al. Staging of non-small-cell lung cancer with integrated positron-emission tomography and computed tomography. *N Engl J Med.* 2003;348:2500–2507.
- Macapinlac HA. FDG PET and PET/CT imaging in lymphoma and melanoma. Cancer J. 2004;10:262–270.
- Ishimori T, Patel PV, Wahl RL. Detection of unexpected additional primary malignancies with PET/CT. J Nucl Med. 2005;46:752–757.
- Kamel EM, Thumshirn M, Truninger K, et al. Significance of incidental ¹⁸F-FDG accumulations in the gastrointestinal tract in PET/CT: correlation with endoscopic and histopathologic results. *J Nucl Med.* 2004;45:1804–1810.
- Kumar R, Mavi A, Bural G, Alavi A. Fluorodeoxyglucose-PET in the management of malignant melanoma. *Radiol Clin North Am.* 2005;43:23–33.
- Reinhardt MJ, Alexius YJ, Huber A, et al. Diagnostic performances of wholebody dual modality ¹⁸F-FDG PET/CT imaging for N- and M-staging of malignant melanoma: experience with 250 consecutive patients. *J Clin Oncol.* 2006;24:1178–1187.
- Freudenberg LS, Schueler AO, Beyer T, et al. Whole-body fluorine-18 fluordeoxyglucose positron emission tomography/computed tomography (FDG-PET/CT) in staging of advanced uveal melanoma. *Surv Ophthalmol.* 2004;49:537–540.
- Finger PT, Kurli M, Reddy S, Tena S, Pavlick AC. Whole-body PET/CT for initial staging of choroidal melanoma. Br J Ophthalmol. 2005;89:1270–1274.
- Oudoux A, Rousseau T, Bridji B, Resche I, Rousseau C. Interest of F-18 fluorodeoxyglucose positron emission tomography in the evaluation of vaginal malignant melanoma. *Gynecol Oncol.* 2004;95:765–768.
- 96. Coleman RE, Delbeke D, Guiberteau MJ, et al. Concurrent PET/CT with an integrated imaging system: intersociety dialogue from the Joint Working Group of the American College of Radiology, the Society of Nuclear Medicine, and the Society of Computed Body Tomography and Magnetic Resonance. J Nucl Med. 2005;46:1225–1239.
- Hsueh EC, Essner R, Foshag LJ, et al. Prolonged survival after complete resection of disseminated melanoma and active immunotherapy with a therapeutic cancer vaccine. J Clin Oncol. 2002;20:4549–4554.
- Essner R, Daghighian F, Giuliano AE. Advances in FDG PET probes in surgical oncology. *Cancer J.* 2002;8:100–108.
- Carrera D, Fernandez A, Estrada J, Martin-Comin J, Gamez C. Detection of occult malignant melanoma by ¹⁸F-FDG-PET-CT and gamma probe. *Rev Esp Med Nucl.* 2005;24:410–413.
- Franc BL, Mari C, Johnson D, Leong SP. The role of a positron- and highenergy gamma photon probe in intraoperative localization of recurrent melanoma. *Clin Nucl Med.* 2005;30:787–791.
- 101. Cobben DC, Jager PL, Elsinga PH, Maas B, Suurmeijer AJ, Hoekstra HJ. 3'-¹⁸F-Fluoro-3'-deoxy-L-thymidine: a new tracer for staging metastatic melanoma? J Nucl Med. 2003;44:1927–1932.