# Cerebral Blood Flow and Glucose Metabolism Measurements in a Patient Surviving One Year After Carbon Monoxide Intoxication

Eku Shimosegawa, Jun Hatazawa, Ken Nagata, Toshio Okudera, Atsushi Inugami, Toshihide Ogawa, Hideaki Fujita, Hiroshi Itoh, Iwao Kanno, and Kazuo Uemura

Department of Radiology and Nuclear Medicine and Department of Neurology, Research Institute of Brain and Blood Vessels-Akita, Akita, Japan

A 29-yr-old woman was studied for 1 yr after acute carbon monoxide intoxication following an attempted suicide by inhalation of automobile exhaust fumes. The patient demonstrated impaired responsiveness to stimuli without any specific neurological deficits for 1 yr after carbon monoxide intoxication. Repeated brain magnetic resonance imaging consistently displayed only bilateral globus pallidus lesions, but no lesions in either deep white matter or cerebral cortex. Positron emission tomography measurements of regional cerebral blood flow, and glucose utilization rate were made in this patient at 6 mo and 1 yr following carbon monoxide intoxication. Impairment of both blood flow and glucose metabolism were found not only in the basal ganglia but also in morphologically normal frontal cortex. The decrease in glucose utilization in the frontal cortex was greater than that in the basal ganglia. During the period of 6 mo to 1 yr, blood flow and glucose metabolism in the basal ganglia recovered to the normal range. In the frontal cortex, however, blood flow and glucose metabolism remained approximately 20% lower than the normal mean values. This prolonged dysfunction in the frontal cortex may therefore be responsible for the impaired responsiveness of the subject.

## J Nucl Med 1992; 33:1696-1698

Carbon monoxide (CO) intoxication produces profound anemic hypoxia due to its 250 fold higher affinity for the ferrous haem of hemoglobin than oxygen (1-3). Survivors of acute CO intoxication often suffer from impaired responsiveness to stimuli, pyramidal and extrapyramidal deficits and other focal neurological disturbances (4). Bilateral lesions of the globus pallidus and hemispheric deep white matter are frequently observed on both computed tomographic (CT) and magnetic resonance (MR) images (4-6). The abnormalities in perfusion and metabolism in the brains of survivors of acute CO intoxication, however, have not been documented. In this report, repeated measurements with positron emission tomography (PET) of regional cerebral blood flow (rCBF) and glucose metabolism in a patient at 6 mo and 1 yr following acute CO intoxication are presented.

## CASE REPORT

## **Materials and Method**

Regional CBF measurement was performed following a H2<sup>15</sup>O bolus injection (30 mCi) into the cubital vein (7) using a HEAD-TOME IV (Shimadzu Co, Kyoto) positron emission tomograph, which has an effective resolution of 7 mm (8). Arterial blood sampling to estimate the arterial input function of the radiotracer into the brain was done by continuous withdrawal through a beta scintillation detector. After allowing for the decay of <sup>15</sup>O in the brain, 8 mCi of <sup>18</sup>F-2-fluoro-2-deoxy-D-glucose (FDG) were administered. Sequential PET scanning was started at the beginning of administration, after which fourteen 2-min scans followed by five 4-min scans were obtained. Manual arterial plasma samples were collected (every 15 sec during the first 2 min, every 30 sec for the following 3 min and then at increasing times) to define the input function. Rate constants defined by Sokoloff's model (9) were calculated from the dynamic images (10). Regional cerebral glucose utilization (rCMRGlu) was then estimated by employing the extension of the Sokoloff's equation (11) and using the calculated [18F]FDG rate constants and a lumped constant of 0.52 (12). All emission data were corrected for tissue attenuation using transmission data measured by a <sup>68</sup>Ge-<sup>68</sup>Ga external ring source.

MR scans were obtained using a 0.5 tesla superconductive MR system (SMT-50X, Shimadzu, Kyoto) with a quadrature head coil. All images were taken in the axial projection, parallel to the anterior commisure-posterior commisure (AC-PC) line, and were 6 mm thick covering a 25-cm field of view. The pulse sequence was 500/35/4 (TR/TE/excitations) by the gradient echo method for the T1-weighted image and 3000/35,90/1 by the double-spin echo method for the proton density-weighted and T2-weighted images.

The PET and MR studies were performed at 6 mo and 1 yr after CO intoxication, and the same scanning protocols were employed each time.

#### Case

A 29-yr-old woman was admitted following inhalation of automobile exhaust fumes in a suicide attempt. Although her

Received Dec. 24, 1991; revision accepted Apr. 21, 1992.

For reprints contact: Eku Shimosegawa, MD, Department of Radiology and Nuclear Medicine, 6-10 Senshu-Kubota Machi, Akita 010, Japan.

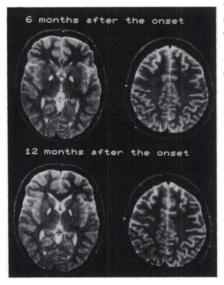

FIGURE 1. T2weighted axial MR images obtained at 45 (upper left) and 80 mm (upper right) above and parallel to orbitomeatal line at 6 mo after CO exposure. High intensity in the bilateral globus pallidus was evident. No detectable deep white matter demyelination was found. At 12 mo after CO intoxication, there were no remarkable changes in corresponding MR images (lower left and lower right).

arterial carboxy hemoglobin concentration was not measured, she was diagnosed as suffering from CO intoxication circumstantially. On admission, she showed symptoms of impaired responsiveness, but showed no focal neurological deficits. Systemic arterial blood pressure, electrocardiographic and hematological examinations were normal. Although she was under psychiatric therapy, antidepressant therapy and hyperbaric oxygen therapy for 5 mo after the suicide attempt, her low spontaneity and slow responsiveness did not change during that period.

Brain MR at 6 mo after the intoxication indicated symmetrical high intensity only in the bilateral globus pallidus on the T2weighted image. No signal changes in deep white matter, cortical gray matter or the hippocampus were seen. The repeat MR study at 12 mo after the intoxication showed no remarkable changes (Fig. 1).

Regional CBF and glucose utilization rates in the serial PET studies are summarized in Table 1. Mean values from nine agematched normals (one female, eight males) obtained using the same PET protocol are also listed in Table 1. The first PET examination revealed 41% and 32% decreases in rCBF in the basal ganglia, including the globus pallidus and frontal cortex, respectively, compared to normal mean. In the follow-up study, blood flow in the basal ganglia recovered to a value 10% lower than the normal, but frontal cortex blood flow was still 20% lower than the normal value. Glucose utilization rates in the frontal cortex were most severely decreased among brain structures in the repeated examination although morphological lesions were detected only in the globus pallidus and not in the frontal cortex. No decrease in rCBF or rCMRGlu was evident in centrum

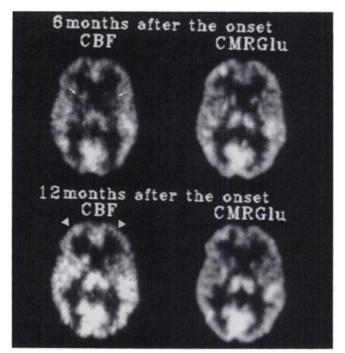

FIGURE 2. PET rCBF and rCMRGlu images corresponding to MR images at 6 mo (upper raw) and 12 mo (bottom raw) after CO intoxication. Decreased CBF in the bilateral basal ganglia at 6 mo (small arrow) recovered to normal range at 12 mo after intoxication. The most severe decline in rCBF was found in bilateral frontal cortex at 12 mo after CO exposure (arrow head). Temporal and occipital cortex as well as thalamus showed no significant changes during this period (left column). Hypometabolism of glucose was found predominantly in bilateral basal ganglia and frontal cortex. In the follow-up study, no significant changes of rCMRGlu were evident. Glucose utilization in the frontal cortex was still 22% lower than the normal mean.

semiovale in the repeat PET study. Figure 2 illustrates rCBF and rCMRGlu images obtained at 6 and 12 mo after CO intoxication.

# DISCUSSION

After exposure to CO, various levels of impaired consciousness and subsequent slow responsiveness to stimuli are characteristics of CO encephalopathy. Many patients suffer from longstanding neuropsychiatric deficits and occasionally relapse to severe mental deterioration and fatal coma (4). Neuropathologic studies have revealed that lesions in the globus pallidus and deep white matter are

 TABLE 1

 Values of rCBF and rCMRGlu at 6 and 12 Months After Carbon Monoxide Intoxication

	CBF (ml/100 ml/min)			CMRGlu (mg/100 ml/min)		
	Normal	6 mo	12 mo	Normal	6 mo	12 mo
Cortex mean	52.2 ± 9.9	40.6	50.4	6.19 ± 0.65	5.68	5.81
Frontal cortex	48.6 ± 8.0	33.1	39.1	6.40 ± 0.70	4.50	5.02
Basal ganglia	59.3 ± 12.9	35.0	53.7	$6.20 \pm 0.61$	5.09	5.46
Centrum semiovale	$26.4 \pm 5.3$	23.4	24.3	$3.22 \pm 0.28$	3.14	2.63

frequently found in an autopsied brain of CO encephalopathy (1). With the use of CT (5) and, more recently, MRI (6), these morphological changes are well documented. In particular, MRI detected lesions in the spongy cerebral cortex, necrotic lesions in the hippocampus and globus pallidus, as well as demyelination in white matter (6).

To date, only a preliminary study of rCMRGlu in six survivors of CO intoxication has been reported (13). Global cortical hypometabolism of glucose utilization with a 15%-30% decrease was reported. This case also showed regional decreases in rCBF and rCMRGlu, predominantly in the frontal cortex. Although the pathogenesis of CO encephalopathy is not clearly established, flow-metabolism disturbances detected in the PET measurements definitely extended beyond the morphological lesions observed in the MR images. Prolonged slow response and impaired spontaneity observed in the present case might be induced by dysfunction of the frontal cortex. The measurement of flow and metabolism in patients with various severities of CO encephalopathy may provide prognostic information as well as improve the understanding of CO encephalopathy.

# ACKNOWLEDGMENTS

We thank our staff for their generous help in completing this work. The present study was supported by grant 2A-10 from the National Center of Neurology and Psychiatry and a grant for cardiovascular diseases (2A-2) from the Ministry of Health and Welfare.

# REFERENCES

- Brierly JB, Graham DI. Hypoxia and vascular disorders of the central nervous system. In: Hume AJ, Corsellis JAN, Duchen LW, eds. Greenfield's neuropathology. New York: John Wiley & Sons; 1984.
- Ginsberg MD, Myers RE. Experimental carbon monoxide encephalopathy in the primate. I. Physiologic and metabolic aspects. Arch Neurol 1974; 30:202-208.
- Ginsberg MD, Myers RE, McDonagh BF. Experimental carbon monoxide encephalopathy. II. Clinical aspects, neuropathology, and physiological correlation. Arch Neurol 1974;30:209-216.
- Garland H, Pearce J. Neurological complications of carbon monoxide poisoning. Q J Med 1967;36:445-455.
- Kim KS, Weinberg PE, Suh JH, Ho SU. Acute carbon monoxide poisoning: computed tomography of the brain. AJNR 1980;1:399–402.
- Horowitz AL, Kaplan R, Sarpel G. Carbon monoxide toxicity: MR imaging in the brain. *Radiology* 1987;162:787-788.
- Kanno I, Iida H, Miura S, et al. A system for cerebral blood flow measurement using an H<sub>2</sub><sup>15</sup>O autoradiographic method and positron emission tomography. J Cereb Blood Flow Metab 1987;7:143-153.
- lida H, Miura S, Kanno I, et al. Design and evaluation of HEADTOME IV, a whole body positron emission tomograph. *IEEE Trans Nucl Sci* 1989;36:1006-1010.
- Sokoloff L, Reivich M, Kennedy C, et al. The [<sup>14</sup>C]deoxyglucose method for the measurement of local cerebral glucose utilization: theory, procedure, and normal values in the conscious and anesthetized albino rat. J Neurochem 1977;28:897-916.
- Sasaki H, Kanno I, Murakami M, Shishido F, Uemura K. Tomographic mapping of kinetic rate constants in the fluorodeoxyglucose model using dynamic positron emission tomography. J Cereb Blood Flow Metab 1986; 6:447-454.
- Phelps ME, Huang SC, Hoffman EJ, et al. Tomographic measurement of local cerebral glucose metabolic rate in humans with (F-18)2-fluoro-2deoxy-D-glucose: validation of method. Ann Neurol 1979;6:371-388.
- Reivich M, Alavi A, Wolf A, et al. Glucose metabolic rate kinetic model parameter determination in humans: the lumped constants and rate constants for [18F]fluorodeoxyglucose and [11C]deoxyglucose. J Cereb Blood Flow Metab 1985;5:179-192.
- Tahara T, Ichiya Y, Kuwabara Y, et al. Decrease in regional glucose metabolism in patients with carbon monoxide poisoning [Abstract]. J Nucl Med 1990;36:802.