Simultaneous Dual Isotope Studies in the Diagnosis of Infection

M. H. Malik

Department of Nuclear Medicine, Pasqua Hospital; and University of Saskatchewan (Regina), Saskatchewan, Canada

A simultaneous dual isotope technique incorporating computer subtraction for the diagnosis of bone, joint, or soft-tissue infection using [⁶⁷Ga]citrate and [^{99m}Tc]MDP or sulfur colloid is described. Comparison of this technique with visual congruence or noncongruence of the two radionuclide images in 41 patients shows that the two techniques have identical sensitivity (93%) and specificity (92%) but the computer technique gave additional information in 17% of all cases (44% of abnormals) concerning the anatomic location of the infective focus which aided in the subsequent surgical management of the patient.

J Nucl Med 26:722-725, 1985

andmaker, Leonards, and Giammona originally suggested the use of the gallium-67 (67 Ga) scan as an adjunct to the bone scan in the diagnosis of osteomyelitis and joint infection (1,2). Since then there have been numerous reports in the sequential use of these scans in the diagnosis of bone, joint, and soft-tissue infection (3-6). Simultaneous dual isotope studies with varying subtraction techniques have been used in the past for eliminating liver activity in pancreas scans by subtracting the gold-198 (198Au) photopeak from that of selenium-75 (⁷⁵Se) (7), for differentiating malignant from benign hepatic lesions using ⁶⁷Ga and [^{99m}Tc]sulfur colloid (8) and in the detection of Hodgkin's disease and lymphoma by using ⁶⁷Ga and one or more of liver, bone, or lung scanning ^{99m}Tc agents (9). However, the experience in the detection of infection appears to be limited with only sporadic reports in the literature (10,11) and, more recently, the work of Ravekamp et al. who reported their experience in the use of indium-111-labeled leukocytes with [99mTc]colloid subtraction technique in the diagnosis of upper abdominal infection (12).

An increased 67 Ga activity may occur in many conditions other than infection, Rosenthal et al. (4) advocated the use of noncongruence or congruence in the distribution pattern of [99m Tc]pyrophosphate and 67 Ga as a way of distinguishing infection from noninfection, respectively, with a recent caveat that this method may not be useful in differentiating infective from noninfective hypertrophic pseudo-arthritis (13).

The purpose of the present work was to see if there was any improvement in (a) sensitivity and specificity using the simultaneous dual isotope study with a computer subtraction technique as compared to visual comparison of the 67 Ga and 99m Tc images for congruence or noncongruence, and (b) anatomic location of the infective abnormality in order to guide further diagnostic studies or surgical exploration, as suggested by Dahawan et al. (11).

MATERIALS AND METHODS

Forty-one consecutive hospital inpatients, 17 females and 24 males of 4 to 78 yr of age (mean age 50 yr) in whom there was clinical suspicion of infection were studied. In 32 patients the suspect sites were bone, joint, and adjacent soft tissue and in nine there was a suspicion of abdominal sepsis. In none of the patients had a definite diagnosis been made on clinical, laboratory, radiologic, or ultrasound findings.

Simultaneous ⁶⁷Ga and ^{99m}Tc images of the region of interest (ROI) were obtained in multiple projections at ~48 and 2 hr following the i.v. injection of ⁶⁷Ga citrate and [⁹⁹Tc] MDP, respectively, or 48 hr and 10 min following the i.v. injection of the ⁶⁷Ga and [^{99m}Tc] sulfur colloid, respectively. Adults received 4 mCi of [⁶⁷Ga]citrate and 2 mCi of [^{99m}Tc]sulfur colloid or 5 mCi of [^{99m}Tc]MDP. Children were given appropriately lesser doses depending on body weight.

A parallel-hole, medium-energy collimator was used. The pulse height analyzer was set at 140 keV for ^{99m}Tc

Received Aug. 3, 1984; revision accepted Mar. 28, 1985.

For reprints contact: M. H. Malik, LRCS(I), FRCP, Dept. of Nuclear Medicine, Pasqua Hospital, Saskatchewan, Canada S4T 7K1.

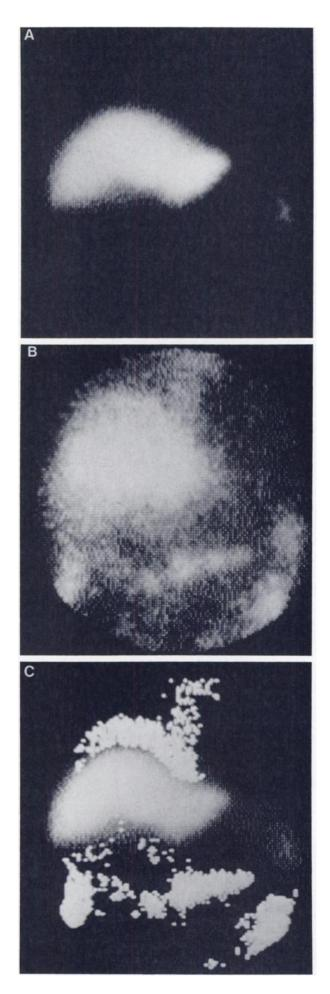

 TABLE 1

 Sensitivity, Specificity, and Predictive Value

	D†+	D
T*+	14	2
т-	1	24

Sensitivity P(T+/D+) = 14/15 (93%)Specificity P(T-/D-) = 24/26 (92%)Positive Predictive Value P(D+/T+) = 14/16 (87%)Negative Predictive Value P(D-/T-) = 24/26 (96%)

* T: Dual isotope study.

[†] D: Final diagnosis.

with a 20% symmetric window and 185 keV for 67 Ga with a 15% symmetric window and total of 1.5 to 2 million counts were obtained using gamma cameracomputer imaging system.* The ratio of 99m Tc to 67 Ga counts ranged from 5:1 to 20:1.

Data processing and analysis was done by displaying the ⁶⁷Ga and ^{99m}Tc images in a dual buffer display and noting if any abnormality was present in either of the images and if so, whether this was visually congruent or noncongruent. The ⁶⁷Ga image was typically normalized using the ROI method by determining the ratio of the ^{99m}Tc to ⁶⁷Ga counts in the contralateral region to the site of abnormality in paired structures or a part of an organ where no obvious visual abnormality was seen in unpaired structures. No attempt was made to correct the down-scatter in the ^{99m}Tc image. The ^{99m}Tc image was then subtracted from the normalized ⁶⁷Ga image and a note made of whether there was any excess of ⁶⁷Ga in the ROI and the location of this abnormality. Finally, using either two different color tables or the gray scale for the ^{99m}Tc image and a color table in the black and white mode for the normalized ⁶⁷Ga minus ^{99m}Tc image, the two images were overlayed so as to show excess ⁶⁷Ga in relationship to the ^{99m}Tc image. This was done with the hope that utilization of the better resolution of the 99mTc image would allow a relatively more accurate anatomic location of the ⁶⁷Ga abnormality.

RESULTS

Positive dual isotope studies

Of the 41 patients studied 16 (39%) showed both

FIGURE 1

77-yr-old male, postcholecystectomy, and closure of duodenal fistula with technically unsatisfactory ultrasound examination. Anterior upper abdomen view: Noncongruent A: [^{99m}Tc]sulfur colloid and B: ⁶⁷Ga image. C: Normalized ⁶⁷Ga-^{99m}Tc subtraction image with overlay of [^{99m}Tc]sulfur colloid liver image shows large collection of ⁶⁷Ga consistent with right subphrenic abscess confirmed at surgery ity as well as excess 67 Ga in the subtracted image indicating active infection. In 13 of these patients the diagnosis of infection was confirmed at surgery or needle aspiration. In one patient there was spontaneous drainage of subhepatic abscess by way of a previous surgery incision. In two patients the final diagnosis was noninfective synovitis confirmed in one case at surgery and in one case by trial of antiinflammatory agents with successful resolution of the symptoms.

Negative dual isotope studies

In 25 patients (61%) there was congruence of the ⁶⁷Ga and ^{99m}Tc images as well as absence of any excess ⁶⁷Ga in the subtracted image. In 24 patients the final diagnosis was absent infection, confirmed in seven cases by surgery or needle aspiration and in 17 cases by clinical follow-up of at least 2 mo duration. In one patient a pyogenic granuloma was found at surgery.

The sensitivity and specificity (Table 1) of the visual and computer subtraction technique was the same at 93 and 92%, respectively, as was the predictive value of the positive and negative test at 87 and 96%, respectively, for a disease prevalence of 34%; but in seven out of 16 patients (44%) in whom there was noncongruence of the 67 Ga and 99m Tc study visually, the computer subtraction image either allowed the diagnosis of infection to be made with greater confidence (Fig. 1) or indicated the exact location of the infection (Figs. 2 and 3) which was not apparent on visual examination of the 67 Ga and 99m Tc images alone, and which played a significant role in the subsequent management of the patient.

DISCUSSION

Although the overall accuracy of the simultaneous dual isotope study with computer subtraction was found to be similar to visual inspection of the ⁶⁷Ga and [^{99m}Tc]MDP sulfur colloid imaged (92%), the former technique gave substantial additional information in 44% of the patients in whom visually noncongruent abnormality was found or in 17% of the total number of patients studied. This moderate gain is considered sufficient to continue using the study in patients in whom a probable noncongruent abnormality is seen but either its exact significance or its location is uncertain.

The relatively high specificity found in the present study is considered related to the fact that only hospital inpatients who, in the main, were relatively seriously ill

FIGURE 2

50-yr-old female with acrylic left skull plate due to previous bone infection following cerebral aneurysectomy presented with pyrexia and soft fluctuant swelling superficial to the plate. CT examination of skull technically not feasible. Anterior skull view: Congruent A: [^{99m}Tc]MDP and B: ⁶⁷Ga images. C: Normalized ⁶⁷Ga-^{99m}Tc subtraction image with overlay of [^{99m}Tc]MDP image shows excess ⁶⁷Ga both superficial and deep to plate, pus in these regions confirmed at subsequent surgery

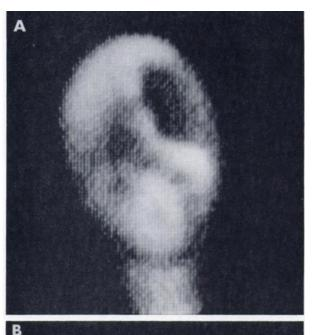

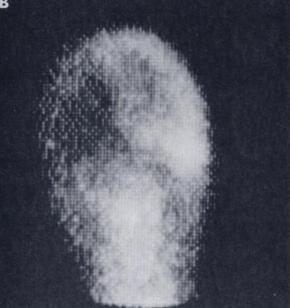

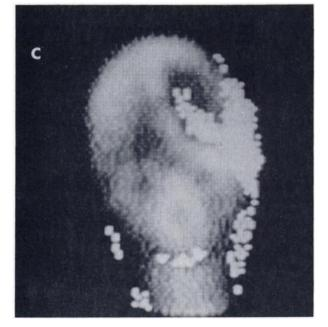

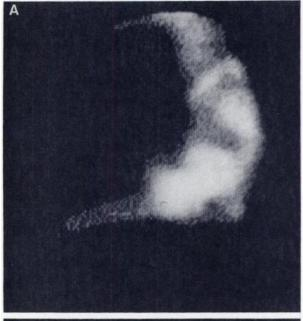

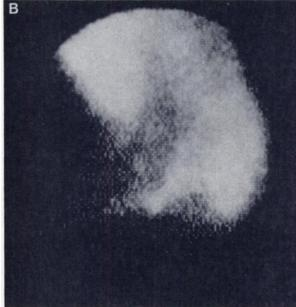

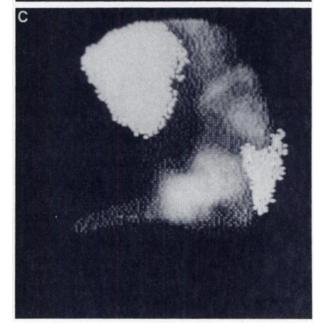

and in whom there was a high clinical pretest probability of infection were included, as well as the use of clinical follow-up with its associated uncertainty in the designation of true negative in 17 out of 25 dual isotope studies.

FOOTNOTE

* General Electric 400 Maxicamera, Digital Equipment Corporation GAMMA-11 computer system.

REFERENCES

- 1. Handmaker H, Leonards S: The bone scan in inflammatory osseous disease. Semin Nucl Med 6:95-105, 1976
- Handmaker H, Gammona S: The "hot joint"—increased diagnostic accuracy using combined ^{99m}Tcphosphate and ⁶⁷Ga citrate imaging in pediatrics. J Nucl Med 17:554, 1976
- Lisbona R, Rosenthall L: Observation on the sequential use of ^{99m}Tc-phosphate complex and ⁶⁷Ga imaging in osteomyelitis, cellulitis and septic arthritis. *Radiology* 123:123-129, 1977
- Rosenthall L, Lisbona R, Hernandez M, et al: ^{99m}Tc-PP and ⁶⁷Ga imaging following insertion of orthopedic devices. *Radiology* 133:717–721, 1979
- 5. Reing M, Richin P, Kenmore P: Differential bone scanning in the elevation of painful total joint replacement. J Bone Joint Surg 61A:933-936, 1979
- Shafer RB, Marlette JM, Browne GA, et al: The role of Tc-99m phosphate complexes and gallium-67 in the diagnosis of management of maxillofacial disease: Concise communication. J Nucl Med 22:8-11, 1981
- Kaplan E, Ben-Porath M, Fink S, et al: Elimination of liver interference from selenomethionine pancreas scan. J Nucl Med 7:807-816, 1966
- Buraggi GL, Laurini R, Rodari A, et al: Double tracer scintigraphy with ⁶⁷Ga-citrate and ^{99m}Tc-sulfur colloid in the diagnosis of hepatic tumors. J Nucl Med 17:369– 373, 1976
- Krolikiewicz H, Maruyamay Y, Deland FH, et al: ⁶⁷Gasubtraction scanning in Hodgkin's disease and lymphomas. Oncology 34:179-184, 1977
- Beihn RM, Damron JR, Hafner T: Subtraction techniques for the detection of subphrenic abscess using ⁶⁷Ga and ^{99m}Tc. J Nucl Med 15:371-373, 1974
- Dhawan VM, Sziklas JJ, Spencer RP, et al: Computerized dual tracer subtraction scanning with gallium-67 citrate in inflammatory disease. J Nucl Med 19:1297– 1300, 1978
- Rovekamp MH, Van Royan AE, Reinders-Folmar SCC, et al: Diagnostic of upper abdominal infections by In-111 labelled leukocytes with Tc-99m colloid subtraction technique. J Nucl Med 24:212-216, 1983
- Hadjipavlov A, Lisbona R, Rosenthall L: Difficulty in diagnosing infected hypertrophic pseudoarthritis by radionuclide imaging. *Clin Nucl Med* 8:45-49, 1983

FIGURE 3

13-yr-old paraplegic male with large decubitus sacral ulcer unresponsive to treatment including appropriate antibiotics. Left lateral pelvis: Noncongruent A: ^{99m}Tc and B: ⁶⁷Ga images. C: Normalized ⁶⁷Ga-^{99m}Tc subtraction image with overlay of [^{99m}Tc]MDP image shows excess of ⁶⁷Ga both superficial and within sacrum indicating bone infection, confirmed at subsequent surgery and by culture from sacral bone chip