10. Brown DW: Combined lung-liver radioisotope scan in the diagnosis of subdiaphragmatic abscess. Amer J Surg 109: 521-525, 1965

11. Brown DW: Lung-liver radioisotope scans in the diagnosis of subdiagmatic abscess. JAMA 197: 728-730, 1966

## Congenital Intrarenal Arteriovenous Fistula Diagnosed by Radionuclide Study

The first case of intrarenal arteriovenous fistula was described by Sir John Hunter over 200 years ago, and its detailed description was reported by Varela in 1928 (1). Today, with the increasing use of contrast arteriography and radiotracer studies in the evaluation of renal disease, such anomalies are detected more frequently (3,4). We report a patient in whom an intrarenal vascular anomaly was suspected on the basis of an abnormal Tc-99m DTPA renal perfusion study. The condition was later confirmed by arteriography and surgery.

A 49-year-old hypertensive white woman was referred to the Nuclear Medicine Department for a radionuclide renogram. Her blood pressure at that time ranged from 180/100 to 210/110 mm Hg. Physical examination was essentially unremarkable except for the finding of a bruit over the left flank. There was no history of trauma; renal functions and urinalysis were normal. She also had a normal hypertensive i.v. pyelogram (Fig. 1, bottom left) and nephrotomogram.

The radionuclide renogram was done in two parts, the first consisting of a renal perfusion study. The patient was properly hydrated and 10 mCi of technetium-99m DTPA were administered as a bolus. Rapid-sequence images were obtained at 2-sec intervals in the posterior projection. Immediately following the perfusion study, 200 µCi [181] iodohippurate were injected intravenously. Cumulative images were obtained at 2-min intervals in the posterior projection for a total of 20 min. The perfusion study demonstrated early increased accumulation of Tc-99m DTPA in the lower pole of the left kidney in the arterial phase (Fig. 1, top row). The perfusion of the right kidney and the [181] hippuran renograms of both kidneys were normal. A diagnosis of arteriovenous fistula was entertained. Subsequent contrast renal arteriography confirmed the presence of a large intrarenal arteriovenous fistula (Fig. 1, bottom right). At surgery, a large arteriovenous fistula was discovered and the patient underwent a left partial nephrectomy. The postoperative course was uneventful, her blood pressure returning to normal (110/76-120/82 mm Hg).

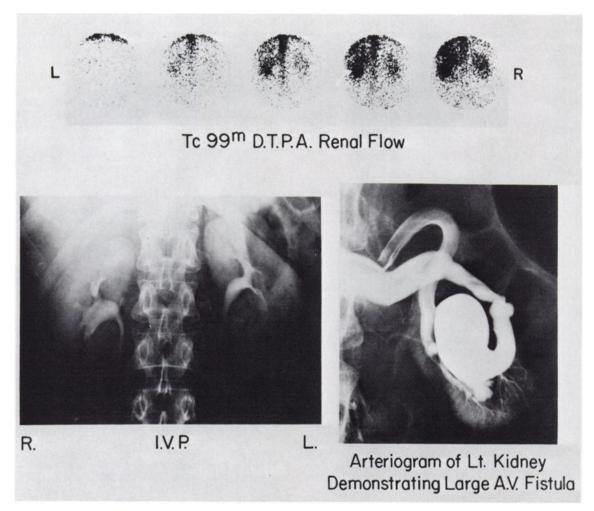

FIG. 1. Top row: Tc-99m DTPA renal perfusion study in posterior projection at 2-sec intervals. Note early appearance of increased activity in arterial phase over lower pole of left kidney (see arrow). Bottom, left: Normal hypertensive intravenous pyelogram. (Bottom, right: Left renal arteriogram demonstrating arteriovenous fistula.

Approximately 5% of the hypertensive population have renovascular diseases that can be corrected surgically. Most renovascular hypertension is due to renal-artery stenosis or fibromuscular hyperplasia (2). Intrarenal arteriovenous fistulae are a rare cause of hypertension, and of the two types, acquired and congenital, the former is more common. These are usually due to trauma, renal surgery, postpercutaneous or open renal biopsy, infection, rupture of aneurysm, neoplastic erosion of blood vessel, polycystic kidney disease, fibromuscular hyperplasia, and severe arteriosclerosis (5,6). A review of the literature uncovers only two cases of the acquired type of arteriovenous fistula that were detected by radionuclide studies.

In the present patient an intrarenal vascular fistula was suspected on the basis of abnormally early increased radio-activity in the lower pole of the left kidney in the arterial phase of a renal perfusion study. Vascular tumor such as hypernephroma was considered an unlikely diagnosis based on the normal [1st] hippuran renogram, i.v. pyelogram, and nephrotomogram. Although i.v. pyelography is sensitive to abnormal renal anatomy, vascular abnormalities are better delineated by radiotracer techniques, as illustrated by this case. Definitive diagnosis, however, can be made only by contrast arteriography and/or surgery.

RAJASHRI S. MANOLI JAGMEET S. SOIN Medical College of Wisconsin Milwaukee, Wisconsin

#### REFERENCES

- 1. VARELA ME: Aneurysm arteriovenoso delos vasos renales y asistolia consecutiva. Rev Med Latino Amer 14: 3244-3266, 1928
- 2. Vertes V, Grauel JA, Goldblatt H: Renal arteriography, separate renal-function studies and renal biopsy in human hypertension. Selection of patients for surgical treatment. New England J Med 270: 656-659, 1964
- 3. MAXWELL MH, LUPU AN, TAPLIN GV: Radioisotope renogram in renal arterial hypertension. J Urology 100: 376-383, 1968
- 4. SHTASEL P: Renal isotope angiography as a screening procedure for renal artery hypertension. J Nucl Med 14: 451-452, 1973 (Abst)
- 5. BOIJSEN E, KOHLER R: Renal arteriovenous fistulae. Acta Radiol 57: 433-435, 1962
- CURRIE JCM, THOMAS ML, PINNIGEL JL: Congenital intrarenal arteriovenous fistula. Brit J Surg 51: 40-44, 1964
- 7. SLOTKIN EA, MADSEN PO: Complications of renal biopsy: Incidence in 5000 reported cases. J Urol 87: 13-15, 1962

# Toward Shorter-lived Radiopharmaceuticals for Perfusion Lung Scans

For 15 years the perfusion lung scan has greatly facilitated the diagnosis of pulmonary embolism. When a lung scan is normal, pulmonary embolism is virtually ruled out as the cause of acute chest pain or shortness of breath. Although there has been no estimate of the savings to these patients through avoidance of pulmonary angiography, they must be large in both dollars and morbidity. However, considerable difficulty is encountered in the interpretation of lung scans of patients with similar symptoms in the presence of obstructive lung disease or congestive heart failure. A normal chest roentgenogram and characteristic perfusion abnormality can

be useful but may not be sufficient to make the definitive diagnosis. This diagnostic enigma is resolved to a large extent by an additional ventilation lung scan with radioactive inert gas or aerosol. An abnormal perfusion lung scan in the presence of a normal ventilation study is virtually diagnostic of pulmonary embolism, whereas in the presence of an abnormal matching ventilation scan, the diagnosis is very unlikely.

Until radioactive inert gases or aerosols with better physical characteristics than Xe-133 (1) are widely available, considerable operational problems remain. Should one perform a ventilation study routinely before the perfusion lung scan, at greater cost for the former procedure, or wait several hours until the injected perfusion agent has decayed sufficiently, at the loss of the benefit of a speedy diagnosis? Alternatively, a large dose of Xe-133 (20-30 mCi) may be used for a ventilation study immediately after the perfusion scan to maximize the signal-to-noise ratio between Xe-133 and the usual Tc-99m radionuclide. Another option should receive serious consideration: the use of a perfusion radiopharmaceutical with shorter half-life, so that a smaller dose of Xe-133 may be used for ventilation immediately after a perfusion lung scan. This approach not only maintains a good signal-to-noise ratio in the immediate ventilation study but may also effect savings in cost and radiation dose. In fact, the optimal half-time for a radiopharmaceutical was shown long ago to be equal to the natural logarithm of 2 times the duration of the measurement (2). To apply this principle to the current instrumentation, the half-time of the perfusion radiopharmaceutical should be in the range of 0.5-1 hr. The preparation of such perfusion tracers is technically feasible. Indeed, at least one commercially available kit preparation yields a Tc-99m-labeled MAA with the desired biologic half-time.

DONALD E. TOW

West Roxbury Veterans Administration Hospital and Harvard Medical School Boston, Massachusetts

#### REFERENCES

- 1. ATKINS HL, SUSSKIND H, KLOPPER JF, et al: A clinical comparison of Xe-127 and Xe-133 for ventilation study. J Nucl Med 18: 653-659, 1977
- 2. WAGNER HN, EMMONS H: Characteristics of an ideal radiopharmaceutical. In Radioactive Pharmaceuticals, Andrews GA, Knisely RM, Wagner HN, eds, Symposium series 6. CONF-6511, Springfield, Va., National Bureau of Standards, 1966, pp 1-32

### Enigma of the "Hyperfunctioning" Thyroid Carcinoma Resolved?

It is generally agreed that the presence of a nodule showing greater concentration than surrounding thyroid tissue (hyperfunctioning) on radioiodine scintiscan virtually eliminates concern about possible thyroid carcinoma. In a series of 2,736 patients with solitary nodules, Psarras et al. (1) found no carcinoma in hot nodules. Nevertheless, scattered reports of carcinoma in hyperfunctioning thyroid nodules appear in the medical literature. Most such reports actually describe association of thyroid carcinoma with benign adenoma, with the carcinoma shown to be in a hypofunctioning area with two nodules palpable, or in an area of low concentration within an otherwise hyperfunctioning nodule, or