CLINICAL EVALUATION OF ⁶⁷Ga-CITRATE SCANNING

T. Higasi and Y. Nakayama

Kanagawa Dental College, Yokosuka, Japan

A. Murata, K. Nakamura, M. Sugiyama, T. Kawaguchi, and S. Suzuki

Yokohama Keiyu Hospital, Yokohama, Japan

In 1969 Edwards and Hayes noted on a skeletal scintiscan the accumulation of 67 Ga-citrate in the neck lymph nodes of a patient with Hodgkin's disease (1). Since then 67 Ga-citrate has been shown to accumulate sufficiently in a variety of tumors to allow for their visualization (2-8). The actual mechanism of uptake of 67 Ga-citrate by the tumor tissue is still unknown although some postulates based on animal experiments have been proposed (9,10).

This paper describes our experience in the visualization of the distribution of ⁶⁷Ga-citrate in 149 patients with a variety of neoplasms and inflammatory lesions.

Diagnosis	No. of case	Scintigram		
		(+)	(±)	(—)
Lung cancer (primary)	19	18	0	1
Lung cancer (metastatic)	10	5	3	2
Lung cancer (post-irradiation)	6	2	0	- 4
Pulmonary tuberculosis (active)	10	5	5	0
Pulmonary tuberculosis (inactive)	15	0	1	- 14
Bacterial pneumonia	7	2	3	2
Virus pneumonia	4	1	0	3
Lung abscess	1	1	0	0
Sarcoidosis	2	2	0	0
Silicosis	2	2	0	0
Breast cancer	16	8	2	6
Benign mammary tumor	19	1	1	17
Maxillary cancer	8	8	0	0
Esophagus cancer	4	1	0	3
Stomach cancer	4	0	1	3
Colon cancer	6	2	0	- 4
Hepatoma (primary)	2	1	1	0
Hepatoma (metastatic)	2	1	0	1
Pancreas cancer	4	0	2	2
Thyroid cancer	4	1	0	3
Osteosarcoma	2	2	0	0
Malignant lymphoma	2	2	0	0
Benign tumor of submandibular aland	2	0	0	2
Phlegmonous appendicitis	1	ĩ	ŏ	ō
Sialoadenitis	i i		ŏ	ŏ
Ameloblastoma	1	ō	ŏ	ĩ

MATERIALS AND METHOD

Gallium-67 decays by electron capture with a half-life of 78 hr, yielding no beta rays. The gammaray energies are 93, 184, 296, and 388 keV, respectively. The moderate energies of the 184- and 296-keV gamma rays are suitable for use with a commercially available scanner or with a scintillation camera. The ⁶⁷Ga used in this investigation was supplied by the Philips-Duphar Cyclotron and Isotope Laboratory.

About 1.5–2.0 mCi of carrier-free ⁶⁷Ga-citrate was administered to the patients after mixing it with 200 mg of sodium-citrate. Forty-eight hours after administration, a scintigram was taken with a To-shiba universal scintillation scanner (3×2 -in. crystal) attached to a 19-hole honeycomb collimator with a focal length of 15 cm.

The ⁶⁷Ga-citrate was administered to 149 patients whose lesions were a variety of benign, malignant, and inflammatory lesions of the lung, mammary gland, stomach, esophagus, colon, pancreas, liver, maxillary sinus, salivary gland, and thyroid gland.

RESULTS

Results are shown in Table 1.

Lung. All except one of the 19 primary lung cancer cases showed a positive scan. In the one case the size of the tumor in the resected specimen was 2.0 \times 1.5 cm and showed a nodular adenocarcinoma histologically. The smallest pulmonary cancerous lesion detected by scintigram was 2.0 \times 1.7 cm in size. It was also a nodular adenocarcinoma. Analysis of ten metastatic pulmonary cases (three mammary cancers, two thyroidal cancers, one pancreatic cancer, three maxillary cancers, and one rectal cancer) revealed that the metastatic lung cancers showed

Received Aug. 27, 1970; revision accepted Oct. 14, 1971. For reprints contact: T. Higasi, Dept. of Radiology, Kanagawa Dental College, 82 Inacka-cho, Yokosuka, Japan.



FIG. 1. Case 1. Pulmonary carcinoma. Chest x-ray shows mass extending from right hilar region with atelectasis of right lower lobe. Scintigram taken 48 hr after administration of 2.0 mCi of "Ga-citrate reveals considerable uptake corresponding to shadow in chest x-ray (indicated by arrow). Location and size of tumor are more easily detectable on "Ga-citrate scan than on chest x-ray.

a lower uptake of 67 Ga-citrate than did the primary lung cancers. On histologic examination, although the number of analyzed cases was small, there was a greater uptake of 67 Ga in seven cases of undifferentiated carcinoma than in three cases of squamous cell carcinoma and three cases of adenocarcinoma. Occasionally location and size of tumor were more easily detectable on the 67 Ga-citrate scan than on chest x-ray (Fig. 1). It is of interest that pulmonary carcinomas with a positive scan became negative when effectively treated with 60 Co radiation (Figs. 2 and 3).

Active pulmonary inflammations, such as tuberculosis, pneumonia, lung abscess, and pleurisy, also showed positive scans. However, after treatment the scan became negative (Fig. 4). In the cases of sarcoidosis and silicosis, positive scans were obtained when the lesions were thought to be in a proliferative stage (Fig. 5). Representative Cases 1 to 6 are shown in Figs. 1–5, respectively. **Mammary gland.** Six negative scans were obtained among the 16 cases of breast cancer. All the T_1 cases (using TNM classification) were negative. Three out of 12 cases of T_2 were negative. Therefore the minimal detectable size in breast cancer was approximately 2 cm in diam. In the analysis of nine papillary and seven scirrhous adenocarcinoma, histological studies demonstrated no relationship between the types of cancer and the scintigram.

There was one false positive case among 19 cases of benign tumors, including six fibroadenomas and 13 cystic tumors. This case was accompanied by inflammation. Representative Cases 7 and 8 are shown in Fig. 6.

Maxillary sinus. All eight cases of cancer of the maxillary sinus showed strongly positive scans. Representative Cases 9 and 10 are shown in Fig. 7.

Other organs. It was rather difficult to obtain positive scintigrams in cases of cancer of stomach, esophagus, intestine, and pancreas. Among the four cases of stomach cancer, three cases were negative and one case was inconclusive. In the resected specimens of those stomach cancers showing a negative scan, the radioactivity of ⁶⁷Ga was 2.0–3.2 times greater than that of the unaffected surrounding stomach tissue. Two out of six cases of colon carcinoma were positive. The bladder and bowels had to be evacuated prior to the performance of the abdominal scans. One out of two primary hepatomas was positive. One out of two metastatic hepatoma cases was also positive.

The liver defect seen on the ¹⁹⁸Au-colloid scan corresponded to the area of increased uptake of the ⁶⁷Ga scan. All three cases with papillary adenocarcinoma of thyroid gland were negative while one case

FIG. 2. Case 2. Pulmonary carcinoma. Chest x-ray (A) shows nodular shadow in right lower lobe (indicated by arrow). Scintigram taken 48 hr after administration of 2.0 mCi of "Ga-citrate reveals positive scan corresponding to shadow on chest x-ray. Postoperative chest x-ray (B) and "Ga scintigram (B) were obtained 6 months after operation. Scintigram reveals questionable lesion in right hilar region (indicated by arrow). Chest x-ray (C) and "Ga scintigram (C) were taken 1 month later. Scintigram revealed definite lesion in right hilar region. Chest x-ray (D) and "Ga scintigram (D) obtained after "Co irradiation. Uptake of "Ga in tumor of right hilar region is diminished after radiotherapy.

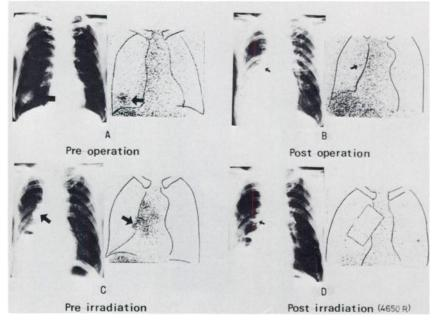

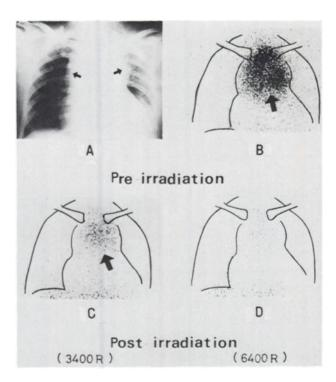

FIG. 3. Case 3. Malignant thymoma. Chest x-ray (A) shows widened mediastinum. Gallium-67 scintigram (B) reveals hot area corresponding to shadow on chest x-ray. Gallium-67 scintigrams (C and D) were taken during and after ⁶⁰Co radiotherapy. Uptake of ⁶⁷Ga-citrate decreased in proportion to radiation dose.

with undifferentiated carcinoma was positive. Although the number of analyzed cases was small, as far as the benign tumors were concerned, the two cases of mixed tumors of the submaxillary gland and the ameloblastoma of mandible were negative.

In the inflammatory group all cases of chronic sialoadenitis as well as the one case of phlegmonous appendicitis were positive. Representative Case 11 is shown in Fig. 8.

DISCUSSION

Our previous experiments using microautoradiograms revealed that ⁶⁷Ga-citrate was taken up by the tumor cell (3). Hayes and others reported similar results (9). However, the mechanism of uptake of ⁶⁷Ga-citrate into the tumor cells is still unknown. Edwards and Hayes (4) felt some substance with an affinity for gallium must be present in higher concentration in the tumor tissue than in other tissues. From the result of our recent experiments, we would like to postulate that uptake is more likely due to differences in the permeability of tumor cell membrane from that of the normal one. Thus after injecting stable gallium-citrate into Ehrlich tumor-bearing mice, the tumor cells were examined by high-resolution electron microscopy. The injected gallium was noted to be associated with the electron dense cytoplasmic granules. These granules appear to represent lysosomes. The detailed account of the galliumbinding granules will be published in another paper.

As Hayes and others (11) have reported, when stable carrier gallium was administered simultaneously with a carrier-free ⁶⁷Ga-citrate, its uptake into bones was excellent while the uptake by the tumor, the liver, and other organs was poor. This is also true in the whole-body autoradiogram of the mice (LAF_1) bearing Furth's mastocytoma as seen in Fig. 9. As to the uptake mechanism of ⁶⁷Ga-citrate in the cells, there seems to be a difference between the tumor and the bones. The ⁶⁷Ga-citrate bound with serum protein would be taken up by the tumor and liver cells, while the free 67Ga would be more likely bound to apatite in bone. When carrier-free 67Gacitrate was injected into mice, its excretion in the feces was larger in amount than that in urine. However, when ⁶⁷Ga-citrate containing a small amount of carrier of stable gallium-citrate was injected, its excretion in the urine was more rapid and larger than that in feces (10). The author would like to interpret this result as follows: the larger amount of free ⁶⁷Ga-citrate which was not bound with serum protein in blood is destined to be excreted by the kidney.

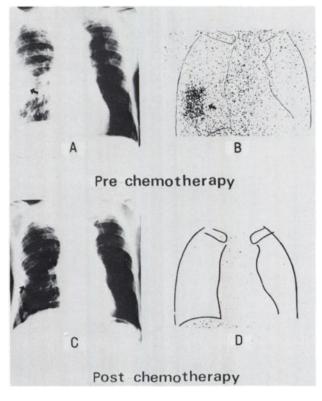

FIG. 4. Case 4. Pulmonary tuberculosis. Chest x-ray (A) taken before chemotherapy shows productive shadow in right lower lobe. Gallium-67 scintigram (B) reveals positive scan corresponding to shadow in chest x-ray picture (indicated by arrow). Chest x-ray (C) and ${}^{\sigma}$ Ga scintigram (D) were taken at time of completion of chemotherapy. Concentration of ${}^{\sigma}$ Ga is greatly reduced due to effective treatment.

Clinical studies show that lung cancer readily results in a positive scintigram. On histologic examination, the undifferentiated carcinomas showed markedly positive scintigrams. It seems that ⁶⁷Gacitrate was less readily taken up by squamous cell and adenocarcinomas than by undifferentiated carcinomas. Cobalt-60 therapy decreased the uptake of ⁶⁷Ga-citrate by the malignant tumor. As seen in Fig. 3, with an increase of dose of the ⁶⁰Co irradia-

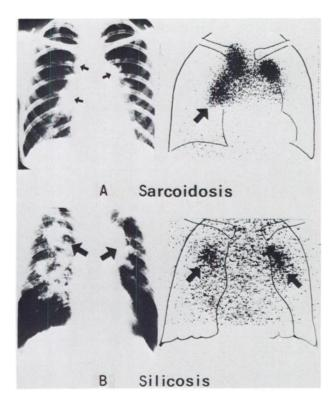

FIG. 5. Case 5, sarcoidosis, and Case 6, silicosis. Chest x-ray (A) of sarcoidosis shows enlargement of hilar regions bilaterally. Gallium-67 scintigram reveals strongly positive scan corresponding to shadows on chest x-ray. Chest x-ray (B) of silicosis shows proliferative and nodular shadow in upper lung fields bilaterally. Gallium-67 scintigram reveals positive scan corresponding to shadow on chest x-ray.

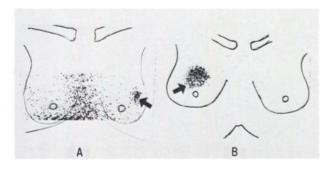

FIG. 6. Cases 7 and 8. Breast carcinoma. Gallium-67 scintigrams (A and B) are strongly positive (indicated by arrow). As seen in second scintigram (B) uptake by liver and vertebrae is slight when compared with uptake of ${}^{\sigma}Ga$ -citrate by tumor. In Case 7 (A) patient was operated 5 days after administration of ${}^{\sigma}Ga$ -citrate. Radioactivity in cancer tissue was 9.4 times higher than that in surrounding unaffected breast tissue.

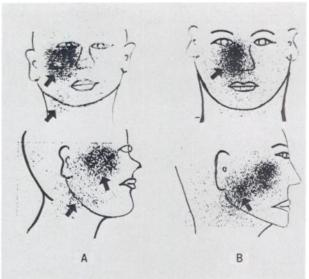

FIG. 7. Case 9 and Case 10. Cancer of maxillary sinus. Anterior and lateral "Ga scintigrams are shown in A and B. In anterior scintigram (A) accumulation in center of tumor is less noticeable. It may be due to central necrosis. In lateral scintigram (B) infiltration to upper pharyngeal region is well demonstrated.

tion, the accumulation of 67 Ga-citrate into the tumor diminished. The same clinical results have been reported by Edwards (4) and Vaidya (12). The relation between the radiation dose and the accumulation of 67 Ga is still obscure. However, the uptake of 67 Ga by tumor seemed to decrease in proportion to the radiation dose (Fig. 3). Therefore it seems that the accumulation of 67 Ga-citrate in the tumor cells is related to cell function. Furthermore, in some cases it was possible to anticipate the appearance of metastatic lesions by using the 67 Ga scintigram before it became visible roentgenographically (Fig. 2B).

In Fig. 1 it is obvious that when the uptake of ⁶⁷Ga-citrate into the tumor is greater, the uptake into the liver is smaller. The mechanism of uptake of 67Ga-citrate into the tumor would be different from that of the liver. In addition, ⁶⁷Ga-citrate was obviously taken up by the active inflammatory lesion of the lung (Fig. 4). Examination of the microautoradiograms of the inflammatory lesions of the animal experiments showed that ⁶⁷Ga-citrate was distributed in the infiltrating neutrophil leucocytes. In the cases of sarcoidosis and silicosis, ⁶⁷Ga-citrate was taken up by the active granulomatous lesions (Fig. 5). This uptake would be due to phagocytosis of histiocytes in the granuloma. When the inflammatory lesion responded to chemotherapy, there was a disappearance of leucocytes and lymphocytes with a concomitant drop in 67Ga-citrate concentration. The uptake of ⁶⁷Ga-citrate by the inflammatory lesion is largely dependent on its stage of activity.



FIG. 8. Case 11. Carcinoma of colon. X-ray of colon shows large filling defect in transverse colon due to carcinoma. Gallium-67 scintigram is strongly positive in region corresponding to filling defect of x-ray. This patient was operated 10 days after administration of "Ga-citrate. Radioactivity in cancer tissue was 2.2 times higher than that in surrounding unaffected colon tissue.

Because ⁶⁷Ga-citrate accumulates in inflammatory lesions as well as tumor tissue, it is evident that gallium is not specific for the metabolism of tumor cells. Biologic function of the gallium which has been taken up by the cell is also obscure.

Clinically it is possible to differentiate malignant tumors from benign ones with the aid of scanning. It is, however, difficult to differentiate malignant tumors from inflammatory lesions. At present it is still difficult to obtain positive scintigrams in cases of cancer of the stomach, pancreas, esophagus, intestine, and liver. According to the whole-body autoradiograms of the tumor-bearing mice (Fig. 9), ⁶⁷Gacitrate accumulates in the normal skeleton, liver, and mucous membranes of the stomach and intestines. Therefore it may be difficult to demonstrate the cancerous lesion of these organs as positive scintigrams. On the other hand, ⁶⁷Ga-citrate is poorly taken up by the normal lung and muscles so that a positive scintigram may be obtained in cancers of lung and breast.

That ⁶⁷Ga-citrate accumulates in malignant tissues is well known. Although the mechanism is unknown it is possible that when this mechanism is elucidated, a good tumor-seeking radiopharmaceutical will be produced. Further studies in this are necessary.

SUMMARY

Gallium-67-citrate scintiscans was performed in 149 cases with a variety of malignant, benign, and inflammatory lesions. Gallium-67-citrate was noted to be valuable in the diagnosis of cancers of lung, breast, and maxillary sinuses. At present, however, it is rather difficult to obtain positive scintigrams in cases of the stomach, pancreas, esophagus, and liver.

The following conclusions could be drawn from this study. (A) 67 Ga scanning was useful in establishing the extent of lesions as well as the presence of undetected metastases. (B) By using a 67 Ga scintigram, it is possible to detect cancerous lesions which are not visible roentgenographically. (c) 67 Ga scanning is useful for the determination of the irradiation area in radiotherapy, the evaluation of the effectiveness of the treatment, and the susceptibility of tumor cells to irradiation.

The major problem remains the accumulation of ⁶⁷Ga-citrate by inflammatory and granulomatous lesions, therefore making the differentiation between malignant tumor and these two groups difficult.

ACKNOWLEDGMENTS

The authors wish to express their appreciation to S. Baba, Keio University, School of Medicine, K. Kato, Yokohama Keiyu Hospital, T. Masuoka, Nihonkōkan Hospital, K. Kawai, Tokyo College of Pharmacy, and J. Levy and R. E. Mindelzum, U.S. Naval Hospital, Yokosuka, Japan. This research was partially sponsored by a grant from Japan Ministry of Education.

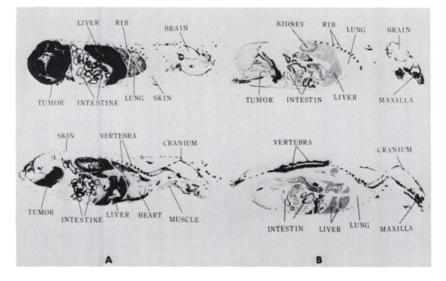

FIG. 9. Whole - body autoradiogram (A) of mouse bearing Furth's mastocytoma was taken 48 hr after administration of 150 μ Ci of carrier-free "Ga-citrate. Whole-body autoradiogram (B) was taken 48 hr after administration of 150 μ Ci of "Ga-citrate containing carrier dose of 2 mg stable gallium-citrate under identical conditions. Note excellent skeletal definition in (B) compared with (A).

REFERENCES

1. EDWARDS CL, HAYES RL: Tumor scanning with "Ga citrate. J Nucl Med 10: 103-105, 1969

2. HIGASI T, IKEMOTO S, NAKAYAMA Y, et al: Diagnosis of malignant tumor with "Ga-citrate (1st report). Jap J Nucl Med 6: 217-226, 1969

3. HIGASI T, HISADA T, NAKAYAMA Y, et al: Diagnosis of malignant tumor with "Ga-citrate (2nd report). Radioisototopes 19: 17-24, 1970

4. EDWARDS CL, HAYES RL: Scanning malignant neoplasms with gallium 67. JAMA 212: 1182-1190, 1970

5. WINCHELL HS, SANCHEZ PD, WATANABE CK, et al: Visualization of tumors in humans using "Ga-citrate and the Anger whole-body scanner, scintillation camera, and tomographic scanner. J Nucl Med 11: 459-466, 1970

6. LAVENDER JP, LOWE J, BARKER JR, et al: Gallium 67 citrate scanning in neoplastic and inflammatory lesions. *Brit J Radiol* 44: 361–366, 1971 7. KINOSITA F, MAEKAWA M, KUBO T, et al: Diagnosis of malignant tumor. (Scintigram of lung cancer.) Jap J Clini Radiol 15: 583-597, 1970

8. MIYAMAE T, WATARI T, MOMOSE I, et al: Evaluation of tumor scanning with "Ga-citrate. Jap J Clini Radiol 15: 598-608, 1970

9. HAYES RL, NELSON B, SWARTZENDRUBER DC, et al: Gallium-67 localization in rat and mouse tumors. *Science* 167: 289-290, 1970

10. HIGASI T, NAKAYAMA Y, AKIBA H, et al: Diagnosis of malignant tumor with "Ga-citrate (3rd report). Animal experiments. Jap J Nucl Med 8: 155-164, 1971

11. HAYES RL, CARLTON JE, BYRD BL: Bone scanning with gallium-68: A carrier effect. J Nucl Med 6: 605-610, 1965

12. VAIDYA SG, CHAUDHRI MA, MORRISON R, et al: Localization of gallium-67 in malignant neoplasms. *Lancet* 31: 911–914, 1970

THE SOCIETY OF NUCLEAR MEDICINE 19th ANNUAL MEETING

July 11-14, 1972

Sheraton-Boston Hotel

Boston, Mass.

SIXTH CALL FOR SCIENTIFIC EXHIBITS

The Scientific Exhibits Committee announces that abstracts of exhibits are now being reviewed for the 19th Annual Meeting. Abstracts of exhibits, large or small, are welcomed from members, nonmembers and organizations. Exhibits supporting scientific papers to be presented are encouraged. View boxes for transilluminated material will be available.

Abstract format: Abstracts must be submitted on a special abstract form for scientific exhibits which is available from the Society of Nuclear Medicine, 211 E. 43rd Street, New York, N.Y. 10017.

Scientific Exhibit Awards. The Society is pleased to announce the presentation of Gold Medal, Silver Medal, and Bronze Medal awards for outstanding exhibits in each of the following categories: Clinical Nuclear Medicine; Instructional; and Biophysics and Instrumentation. Judging is based on scientific merit, originality, display format and appearance. Judging will occur on the first full meeting day.

Abstract deadline: Abstracts should be submitted on or before April 1, 1972 to:

Russell C. Briggs, M.D. Division of Nuclear Medicine Maine Medical Center Portland, Maine 04102