# Multiparametric <sup>18</sup>F-FDG PET-MRI of the breast: are there differences in imaging biomarkers of contralateral healthy tissue between patients with and without breast cancer?

Doris Leithner, MD<sup>1,2,3</sup>; Thomas H. Helbich, MD, MBA, MSc<sup>3</sup>; Blanca Bernard-Davila, MPH, MS<sup>4</sup>; Maria Adele Marino, MD<sup>1,5</sup>; Daly Avendano, MD<sup>1,6</sup>; Danny F. Martinez, MS<sup>1</sup>; Maxine S. Jochelson, MD<sup>1</sup>; Panagiotis Kapetas, MD<sup>3</sup>; Pascal A. T. Baltzer, MD<sup>3</sup>; Alexander Haug, MD<sup>7,8</sup>; Marcus Hacker, MD<sup>7</sup>; Yasemin Tanyildizi, MD<sup>9</sup>; Elizabeth A. Morris, MD<sup>1</sup>; Katja Pinker, MD, PhD<sup>1,3</sup>

- <sup>1</sup> Department of Radiology, Breast Imaging Service, Memorial Sloan Kettering Cancer Center, New York, New York, USA
- <sup>2</sup> University Hospital Frankfurt, Department of Diagnostic and Interventional Radiology, Frankfurt, Germany
- <sup>3</sup> Department of Biomedical Imaging and Image-guided Therapy, Division of Molecular and Gender Imaging, Medical University of Vienna, Vienna, Austria
- <sup>4</sup> Department of Epidemiology and Biostatistics, Memorial Sloan Kettering Cancer Center, New York, New York, USA
- <sup>5</sup> Department of Biomedical Sciences and Morphologic and Functional Imaging, University of Messina, Messina, Italy
- <sup>6</sup> Department of Breast Imaging, Breast Cancer Center TecSalud, ITESM Monterrey, Nuevo Leon, Mexico
- <sup>7</sup> Department of Biomedical Imaging and Image-guided Therapy, Division of Nuclear Medicine, Medical University of Vienna, Vienna, Austria
- <sup>8</sup> Christian Doppler Laboratory for Applied Metabolomics (CDL AM), Medical University of Vienna, Vienna, Austria

<sup>9</sup> Department of Neuroradiology, University Medical Center of the Johannes Gutenberg-

University, Mainz, Germany

Running Title: PET-MRI biomarkers in breast cancer

**Key Words:** <sup>18</sup>F-FDG PET-MRI; Breast Cancer; Dynamic Contrast-Enhanced MRI;

Diffusion-Weighted Imaging; Imaging Biomarker

Word count: 4998

Disclaimer: none

**Financial support:** Funding was provided by the 2020 – Research and Innovation

Framework Programme PHC-11-2015 Nr. 667211-2, seed grants from Novomed Austria

and Guerbet France, the National Institutes of Health/National Cancer Institute Cancer

Center Support Grant P30 CA008748, Breast Cancer Research Foundation, and Susan

G. Komen Foundation.

Corresponding author:

Katja Pinker, MD, PhD

Department of Radiology/ Breast Imaging Service

Memorial Sloan Kettering Cancer Center

300 E 66th St, 7th Floor

New York, NY 10065

USA

Phone: +1(646)714-4654

Email: pinkerdk@mskcc.org

2

### **Abstract**

**Rationale:** To assess whether there are differences in multiparametric <sup>18</sup>F-fluorodeoxyglucose positron emission tomography–magnetic resonance imaging (<sup>18</sup>F-FDG PET-MRI) biomarkers of contralateral healthy breast tissue in patients with benign and malignant breast tumors.

**Methods:** In this IRB-approved prospective single-institution study, 141 women with imaging abnormalities on mammography or sonography (BI-RADS 4/5) underwent combined <sup>18</sup>F-FDG PET-MRI of the breast at 3T with dynamic contrast-enhanced MRI (DCE-MRI), diffusion-weighted imaging (DWI) and the radiotracer <sup>18</sup>F-FDG. In all patients, the following imaging biomarkers were recorded for the contralateral (tumorfree) breast: breast parenchymal uptake (BPU) (from <sup>18</sup>F-FDG PET), mean apparent diffusion coefficient (ADCmean) (from DWI), background parenchymal enhancement (BPE) and amount of fibroglandular tissue (FGT) (from MRI). Appropriate statistical tests were used to assess differences in <sup>18</sup>F-FDG PET-MRI imaging biomarkers between patients with benign and malignant lesions.

**Results:** There were 100 malignant and 41 benign lesions. BPE was minimal in 61, mild in 56, moderate in 19, and marked in 5 patients. BPE differed significantly (P<0.001) between patients with benign and malignant lesions, with patients with cancer demonstrating decreased BPE in the contralateral tumor-free breast. FGT approached but did not reach significance (P=0.055). BPU for patients with minimal BPE was 1.5, for mild BPE 1.9, for moderate BPE 2.2, and for marked BPE 1.9. BPU differed significantly between patients with benign (mean, 1.9) and malignant lesions (mean, 1.8) (P<0.001). ADCmean did not differ between groups (P=0.19).

**Principal Conclusions:** Differences in multiparametric <sup>18</sup>F-FDG PET-MRI biomarkers, obtained from contralateral tumor-free breast tissue, exist between patients with benign and malignant breast tumors. Contralateral BPE, BPU, and FGT are decreased in breast cancer patients, and may potentially serve as imaging biomarkers for the presence of malignancy.

# Introduction

Breast cancer is the most common cancer in women in the United States, and despite advances in early detection and treatment it accounts for approximately 40,000 deaths per year (1). Early detection remains key to improved prognosis and survival. Screening mammography has decreased the mortality for breast cancer by 30%, but its sensitivity is limited (approx. 70%) and is decreased in women with dense breasts (2,3). Such shortcomings warrant further refinements in breast cancer screening modalities and the identification of imaging biomarkers to enable risk-adapted screening and guide risk-reduction strategies in clinical practice.

Magnetic resonance imaging (MRI) is the most sensitive test for breast cancer detection, outperforming mammography and sonography. Adjunct screening with breast MRI is recommended for women at high (>20%) lifetime risk of breast cancer (4-6), and recently the American College of Radiology issued a similar recommendation for its use in women at intermediate (>15%) lifetime risk (7). Additionally, there is evidence that women at average cancer risk might also benefit from screening MRI (8). MRI provides not only morphological and functional information on breast tumors but also insight into the amount of fibroglandular breast tissue (FGT) and its physiologic activity, i.e., background parenchymal enhancement (BPE) (9,10). Initial results already indicate that BPE and to some extent FGT, which is equivalent to breast density in mammography (11,12), are increased in high-risk breast cancer patients (11,13). To date, multiparametric MRI of the breast including DCE-MRI and diffusion-weighted imaging (DWI) with apparent diffusion coefficient (ADC) mapping has been implemented into the clinical routine and provides additional functional information on breast tissue (14). However, whereas it has been demonstrated that ADC of breast tumors is an imaging

biomarker for tumor grade, invasiveness, and receptor status (15,16), little is known about the significance of ADC values of healthy breast tissue.

Like MRI, positron emission tomography (PET) using the radiotracer 18F-fluorodeoxyglucose (<sup>18</sup>F-FDG) provides information on tissue glucose metabolism and hence, physiologic activity of breast parenchyma (*17*). Fibroglandular breast tissue shows varying degrees of <sup>18</sup>F-FDG uptake, i.e., breast parenchymal uptake (BPU), which is correlated with both BPE and FGT (*17,18*) and therefore might also serve as another important imaging biomarker in breast cancer.

Hybrid PET/MRI scanners, now being increasingly used (19-21), can simultaneously assess and spatio-longitudinally monitor these multiple imaging biomarkers and could therefore significantly contribute to risk-adapted screening and risk-reduction strategies in clinical practice. The aim of our study was to assess whether there may be differences in multiparametric <sup>18</sup>F-FDG PET-MRI biomarkers of contralateral healthy breast tissue in patients with benign and malignant breast tumors.

### **Material and Methods**

### **Patients**

The institutional review board/ethics committee of the Medical University of Vienna approved this prospective, single-institution study and retrospective data analysis and all subjects signed a written informed consent. From December 2009–November 2014, 191 consecutive patients who fulfilled the following inclusion criteria were included in this study: ≥18 years; not pregnant; not breastfeeding; imaging abnormality in mammography or sonography (BI-RADS 4, suspicious abnormality; 5, highly suggestive for malignancy); no contraindications for MRI or contrast agents. All patients underwent combined multiparametric <sup>18</sup>F-FDG PET-MRI of the breast at 3T. Exclusion criteria were: incomplete examinations (n=6), previous treatment (n=8), and tumor of the contralateral breast (BI-RADS 2–5) (n=36). All lesions were histopathologically verified after <sup>18</sup>F-FDG-PET/CT and MRI by surgical or image-guided biopsy. Thus, 141 patients (140 female; mean age, 57±14.3 years, range 18-86 years) with a tumor-free contralateral breast in mammography, ultrasound, MRI, and <sup>18</sup>F-FDG PET-MRI (BI-RADS 1) were included in this retrospective analysis. A number of patients have been previously analyzed and reported in a different context (17,19,22).

### **Imaging**

All patients underwent combined multiparametric <sup>18</sup>F-FDG PET-MRI with <sup>18</sup>F-FDG-PET/CT and 3T multiparametric MRI of the breast. Examinations were no longer than six days apart (mean, 1.15; range, 1–6; same day, n=70; 1 day, n=31; 2 days, n=12; 3 days, n=11; 4 days, n=11; 5 days, n=5; 6 days, n=1).

### <sup>18</sup>F-FDG-PET/CT

PET imaging was performed using a combined PET/CT in-line system (Biograph 64 TruePoint PET/CT system, Siemens, Erlangen, Germany). Patients fasted six hours before the body weight-adapted injection of approximately 300 MBq <sup>18</sup>F-FDG. Blood glucose levels were <150 mg/dl (8.3 mmol/l). Scanning started after an uptake time of 45 minutes. CT images were used for attenuation correction. PET images were reconstructed using the iterative TrueX algorithm (Siemens, Erlangen, Germany. Four iterations per 21 subsets were used, with a matrix size of 168×168, transaxial field of view of 605 mm (pixel size, 3.6 mm), and section thickness of 5 mm.

### Multiparametric MRI

MRI was performed in the prone position using a 3T MRI (Tim Trio, Siemens, Erlangen, Germany) and a four-channel breast coil (InVivo, Orlando, FL, USA). In premenopausal women MRI was performed between the 7<sup>th</sup> and 14<sup>th</sup> day of the menstrual cycle (*4*). The MRI protocol consisted of:

A fat-saturated T2-weighted turbo-spin-echo (TSE) sequence: TR/TE = 4800/9 ms; FOV 340 mm; 48 slices at 3 mm; flip angle 128°; matrix 384×512; time of acquisition (TA): 2 min, 16 s.

An axial three-acquisition trace diffusion-weighted, double-refocused, single-shot echo-planar imaging (EPI) with inversion recovery fat suppression (TR/TE/ time of inversion (TI) 8000/59/210 ms; FOV 360×202 mm; 24 slices at 5 mm; intersection gap 10%, matrix 172×96 [50% oversampling]; b-values 50 and 850 s/mm; TA: 2 min, 56 s) (23).

For DCE-MRI until 12/2011 a hybrid protocol was used (24), consisting of five alternating sections of high-spatial and high-temporal resolution T1-weighted sequences

using turbo fast-low-angle-shot (FLASH)-3D without preparation pulse and with selective water-excitation (TR/TE 877/3.82 ms; FOV 320 mm; 96 slices; 1 mm isotropic; matrix 320×134; one average; bandwidth 200 Hz/pixel) and a T1-weighted volume-interpolated-breathhold-examination (VIBE) (TR/TE 3.61/1.4 ms; FOV 320 mm; 72 slices; 1.7 mm isotropic; matrix 192×192; one average; bandwidth 400 Hz/pixel). TA: 9 min 20 s.

From 01/2012 onwards, a transversal T1-weighted time-resolved angiography with stochastic trajectories (TWIST) was acquired: water excitation fat-saturation; TR/TE 6.23/2.95 ms; flip angle 15°, FOV 196×330 mm²; 144 slices; spatial resolution 0.9×0.9×1 mm; temporal interpolation factor 2; temporal resolution 14 s; matrix 384×384; one average; center k-space region, resampling rate 23%; reacquisition density peripheral k-space 20%; TA: 6 min, 49 s.

A standard dose (0.1 mmol/kg body-weight) of Gadoteratemeglumine (Gd-DOTA; Dotarem®, Guerbet, France) was injected in an antecubital vein using a power injector (Spectris Solaris EP®, Medrad, Pittsburgh, PA, USA) at 4 ml/s, followed by a saline flush.

To generate combined <sup>18</sup>F-FDG PET-MRI data, multiparametric MRI and PET data were fused semiautomatically using the "landmark matching" tool of the TrueD fusion workstation (Siemens, Erlangen, Germany).

### Data analysis

In all patients, two readers (r1, r2; 13 and 4 years of experience) independently assessed the following imaging biomarkers from the contralateral tumor-free breast: BPU (from <sup>18</sup>F-FDG PET), FGT (from unenhanced fat-saturated T1-weighted

sequences), BPE (from DCE-MRI on early post-contrast sequences), and ADCmean (from DWI).

For quantification of BPU from <sup>18</sup>F-FDG PET, a three-dimensional volume of interest (VOI) was placed around the parenchyma of the normal contralateral breast by a breast radiologist trained in hybrid imaging, under the supervision of a nuclear medicine physician, using the TrueD workstation (Siemens, Erlangen, Germany). Adequate distance to surrounding anatomical structures was maintained. The maximum standardized uptake value (SUVmax) was recorded from each VOI. Measurements were repeated three times and averaged. The same reader (r1) repeated all SUVmax measurements three weeks later to calculate intra-reader agreement. Another independent reader (r2) repeated all measurements to assess inter-reader agreement.

BPE and FGT in MRI of the healthy contralateral breast were assessed qualitatively by two breast radiologists independently (r1, r2). As recommended in the revised ACR BI-RADS MRI lexicon (25), FGT and BPE were evaluated through visual subjective estimation. FGT was classified as ACR a for almost entirely fatty breasts, ACR b for scattered fibroglandular tissue, ACR c for heterogeneous fibroglandular tissue, and ACR d for breasts with extreme amount of fibroglandular tissue. BPE was graded as minimal, mild, moderate, or marked. Inter-reader agreement was calculated for both parameters.

To assess mean ADC values, a region of interest (ROI) was drawn manually on the healthy contralateral breast parenchyma on ADC maps by two breast radiologists independently (r1, r2).

BPU, BPE and FGT of the ipsilateral diseased breast were also assessed.

### Statistical Analysis

Descriptive statistics were used to summarize continuous variables, frequencies, and percentages. The association between disease status (malignant/benign) and imaging parameters was evaluated using Fisher's Exact test for categorical variables and Wilcoxon rank-sum test for continuous variables. The Wilcoxon rank-sum test was also applied to compare BPE, BPU, and FGT between the healthy and affected breast.

A stratified analysis was conducted to test confounding by menopause.

Inter- and intra-reader agreement were assessed using the concordance correlation coefficient (CCC); the closer the value is to 1, the better the agreement (26).

We considered *P* values <0.05 as statistically significant. Statistical analyses were conducted using SAS release 9.4 (SAS Institute, Cary, NC, USA).

# **Results**

There were 100 malignant (mean size, 27 mm (range 6–100)) and 41 benign (mean size, 23 mm (range 5–80)) lesions. Of the patients with malignant breast tumors, 20 were pre- (20%), 2 peri- (2%), and 78 postmenopausal (78%), while of the patients with benign lesions, 19 were pre- (46.3%), 1 peri- (2.4%), and 21 postmenopausal (51.2%).

Mean, SD, minimum, and maximum BPU SUVmax values of healthy contralateral breast tissue on <sup>18</sup>F-FDG-PET/CT were 1.8, 0.6, 0.9, and 4.6, respectively. BPU differed significantly between patients with benign (mean, 1.9) and malignant lesions (mean, 1.8) (P<0.001).

Results of ACR classification for BPE and FGT by both readers are summarized in Table 1. BPE differed significantly (P<0.001) between patients with benign and malignant lesions, with patients with cancer demonstrating lower BPE in the contralateral breast. FGT between patients with benign and malignant lesions approached but did not achieve statistical significance (P=0.055). Mean BPU SUVmax and SD for patients with minimal BPE was 1.5±0.6, for mild BPE 1.9±0.6, for moderate BPE 2.2±0.5, and for marked BPE 1.9±0.8. Mean BPU SUVmax and SD for patients with ACR a was 1.5±0.5, for ACR b 1.7±0.5, for ACR c 2.1±0.7, and for ACR d 2.5±0.6. Results are based on r1.

Mean, SD, minimum, and maximum ADCmean of healthy contralateral breast tissue on DWI were 1.72, 0.27, 1.12, and 2.4×10<sup>-3</sup> mm<sup>2</sup>/s, respectively. ADCmean did not differ significantly between benign (mean, 1.7×10<sup>-3</sup> mm<sup>2</sup>/s) and malignant lesions (mean, 1.74×10<sup>-3</sup> mm<sup>2</sup>/s) (P=0.19).

The crude odds radio (OR) for the association between menopause and breast cancer was assessed. Menopause was not associated with outcome among the

unexposed (OR=3.64, 95% CI=0.29-45.95) and the exposed (OR=0.06, 95% CI=0.018-0.219). Controlling for menopause changed the results less than 10%.

There were no significant differences in imaging biomarkers between contralateral healthy and ipsilateral diseased breast excluding a potential stealing phenomenon of the diseased breast with respect to vascularity and metabolic activity.

Mean scores among patients with malignant lesions for BPE of the affected and healthy breast were similar (r1, range, 60.4–62.9; r2, range, 60.1–62.6). Likewise, mean scores among patients with malignant lesions for BPU and FGT of the affected and healthy breast were similar (BPU: r1, range, 61.4–65.5; r2, range, 62.6–65.5; FGT: r1, range, 63.6–66; r2, range, 63.7–66.9). Similarly, in patients with benign lesions, no asymmetry in BPE, BPU and FGT was found.

Inter- and intra-reader agreement did not vary considerably among most parameters (Table 2). The best result was achieved for intra-reader agreement of BPU (CCC: 0.96), followed by inter-reader agreement of BPU (CCC: 0.95). Agreement was substantial for all parameters, except inter-reader agreement of ADCmea, when compared to the others.

# **Discussion**

Hybrid PET/MRI scanners are now being used in clinical practice (19-21) and can simultaneously assess and spatio-longitudinally monitor different PET and MR imaging biomarkers. In this study, we demonstrate differences in multiparametric <sup>18</sup>F-FDG PET-MRI imaging biomarkers, obtained from contralateral healthy breast tissue, between patients with benign and malignant breast tumors. Contralateral BPU, BPE, and, to a lesser degree, FGT, are lower in patients with a breast malignancy; hence, they may be useful biomarkers for the presence of cancer, with the potential to significantly contribute to risk-adapted screening and risk-reduction strategies in clinical practice. However, there are no differences in ADC values of contralateral breast parenchyma between patients with benign and malignant lesions.

To our knowledge, this is the first study using <sup>18</sup>F-FDG PET to examine patients with benign and malignant tumors for differences in BPU of the contralateral tumor-free breast. In contrast to both BPE and FGT which are usually assessed through subjective visual estimation, BPU can be easily quantified, is highly reproducible (17,27,28), and therefore may serve as a more stable, non-invasive imaging biomarker. In a recent study that assessed the correlation and reproducibility of quantitatively measured BPU with qualitatively evaluated BPE and FGT as well as age, there were significant direct correlations between BPU and BPE, and BPU and FGT of the healthy contralateral breast (17), with almost perfect inter- and intra-rater agreement for all parameters. These results were confirmed by Mema et al., who performed qualitative and quantitative analysis of BPE (18), and An et al. who demonstrated a significant direct correlation of BPU and BPE (29).

In the present study, we found that BPE of the contralateral tumor-free breast was significantly lower in patients with breast cancer. These findings are unexpected, as previous studies found that breast cancer risk increases with higher levels of BPE (11,13). These results were confirmed by Grimm et al., who compared 61 high-risk breast cancer patients with high-risk controls matched for age and high-risk indication who did not develop cancer (30). An interpretation of these findings is that BPE represents the metabolic activity of breast tissue and, as such, a favorable environment for cancer development (31). Nevertheless, it must be noted that the biological parameter that BPE truly represents has not yet been discovered. In this study, we investigated differences in patients with benign and malignant breast tumors at average risk of breast cancer. Our divergent results with respect to BPE might be explained by the fact that prior studies focused solely on a high-risk population with and without the development of breast cancer, whose breast tissue is known to differ substantially from women of average cancer risk (32). Additionally, in the first two studies, there is no information available on the time point of MRI examinations during menstrual cycle, and in the study by Dontchos et al., the proportion of postmenopausal women is unclear. However it has to be noted that so far differences in BPE and BPU of the contralateral unaffected breast in high-risk women with benign and malignant lesions have not been investigated. If our findings can be confirmed also in this patient collective, there might be relevant clinical applications If there is a longitudinal decrease of BPE and BPU without concurrent development of a suspicious MRI finding, short-term follow-up might be considered to facilitate detection of an arising breast cancer at the earliest stage. If there is a longitudinal decrease of BPE and BPU with concurrent development of a MRI finding our results indicate the necessity for image-guided breast biopsy even if the

lesion presents with probably benign imaging features (BI-RADS 3). Bennani-Baiti et al., the first to investigate BPE in an average risk population, found no association between breast cancer odds and BPE (33). To examine a potential stealing phenomenon of contrast agent/tracer to the breast with a malignancy due to increased vascularity, we additionally evaluated BPE and BPU of the ipsilateral diseased breast with FGT assessed as a reference. We found neither a left-right asymmetry of FGT in patients with malignant and benign lesions, nor significant differences in BPE and BPU between contralateral healthy and ipsilateral diseased breast, excluding a stealing phenomenon of the diseased breast. At this point, the underlying processes for the results of our study remain unclear and must be confirmed by studies with larger numbers of individuals at average cancer risk.

Although FGT in MRI is equivalent to mammographic breast density—an established independent risk factor for breast cancer (31)—the role of FGT with regards to breast cancer risk remains unclear. While King et al. demonstrated mildly increased breast cancer odds for patients with increased FGT (OR, 1.2) in a high-risk population (11), Bennani-Baiti et al. found no correlation between FGT and cancer risk in an average risk population (33). In the present study, contralateral FGT was found to be decreased in patients with breast cancer, although the difference was not significant. Further research is warranted to explore the potential of FGT as an imaging biomarker for breast cancer.

While studies that investigate DWI of healthy breast parenchyma are rare, McDonald et al. showed that breast tissue ADC values increase with mammographic breast density but are independent of BPE (34). Other previous studies have demonstrated stable ADC values of normal breast parenchyma during different phases

of the menstrual cycle (35,36). A recent study found that ADC values of 248 benign and malignant lesions were independent of BPE, FGT and menopausal status (37). These findings are in good agreement with our results, where ADC values did not differ significantly between patients with benign and malignant breast lesions.

This study has limitations. BPE and FGT were assessed qualitatively; the ACR BI-RADS lexicon currently does not recommend quantitative measurements of those parameters and no standardized measurement tool is available (25). However, excellent inter- and intra-reader agreement for BPE and FGT were demonstrated previously (17). Second, not all PET/CT and MRI examinations were performed on the same day, which might have impacted BPU and BPE due to hormonal changes. Nevertheless, the time between both examinations was short (mean 1.15 days); hence, substantial changes in BPU and BPE should not have occurred. Third, it might be possible that extensive FDG avidity of a large tumor might falsely decrease FDG uptake in the contralateral breast. Nevertheless, we did not find a side difference in BPU between the healthy and affected breast in all patients. Additionally, as PET/CT is an excellent tool for the detection of distant metastasis, and mean tumor size of benign and malignant lesions in our patient collective were similar (23 and 27 mm), an impact seems unlikely. Further studies with bilateral quantitative assessment of <sup>18</sup>F-FDG PET-MRI imaging biomarkers are warranted to confirm our findings.

Differences in multiparametric <sup>18</sup>F-FDG PET-MRI biomarkers, obtained from contralateral tumor-free breast tissue, exist between patients with benign and malignant breast tumors. Contralateral BPE, BPU, and FGT are decreased in breast cancer patients, and may potentially serve as imaging biomarkers for the presence and risk of malignancy.

### **Disclosures**

Funding was provided by the 2020 – Research and Innovation Framework Programme PHC-11-2015 Nr. 667211-2, seed grants from Novomed Austria and Guerbet France, the National Institutes of Health/National Cancer Institute Cancer Center Support Grant P30 CA008748, Breast Cancer Research Foundation, and Susan G. Komen Foundation. Maxine S. Jochelson reveiced speaker honoraria from GE Healthcare. All other authors report no conflicts of interest.

### Acknowledgements

The authors gratefully acknowledge the support in manuscript writing and editing from Joanne Chin.

### **Key Points**

Question: The aim of this study was to evaluate whether there are differences in <sup>18</sup>F-FDG PET-MRI imaging biomarkers of contralateral healthy breast tissue between patients with benign and malignant breast lesions.

Pertinent Findings: In this retrospective study including 141 patients, a significant difference in background parenchymal enhancement (BPE) and breast parenchymal uptake (BPU) between patients with benign and malignant lesions was found. Patients with cancer showed lower BPE and BPU in the tumor-free breast.

Implications for Patient Care: Imaging features of the contralateral breast may potentially serve as biomarkers for the risk and presence of malignancy.

# References

- **1.** Hamstra DA, Rehemtulla A, Ross BD. Diffusion magnetic resonance imaging: a biomarker for treatment response in oncology. *J Clin Oncol.* 2007;25:4104-4109.
- **2.** Tabar L, Vitak B, Chen TH, et al. Swedish two-county trial: impact of mammographic screening on breast cancer mortality during 3 decades. *Radiology*. 2011;260:658-663.
- **3.** Pisano ED, Gatsonis C, Hendrick E, et al. Diagnostic performance of digital versus film mammography for breast-cancer screening. *N Engl J Med.* 2005;353:1773-1783.
- **4.** Mann RM, Balleyguier C, Baltzer PA, et al. Breast MRI: EUSOBI recommendations for women's information. *Eur Radiol.* 2015;25:3669-3678.
- **5.** Sardanelli F, Boetes C, Borisch B, et al. Magnetic resonance imaging of the breast: recommendations from the EUSOMA working group. *Eur J Cancer*. 2010;46:1296-1316.
- **6.** Saslow D, Boetes C, Burke W, et al. American Cancer Society guidelines for breast screening with MRI as an adjunct to mammography. *CA Cancer J Clin*. 2007;57:75-89.

- 7. Monticciolo DL, Newell MS, Moy L, Niell B, Monsees B, Sickles EA. Breast Cancer Screening in Women at Higher-Than-Average Risk: Recommendations From the ACR. *J Am Coll Radiol.* 2018;15:408-414.
- **8.** Kuhl CK, Strobel K, Bieling H, Leutner C, Schild HH, Schrading S. Supplemental Breast MR Imaging Screening of Women with Average Risk of Breast Cancer. *Radiology.* 2017;283:361-370.
- **9.** Amarosa AR, McKellop J, Klautau Leite AP, et al. Evaluation of the kinetic properties of background parenchymal enhancement throughout the phases of the menstrual cycle. *Radiology*. 2013;268:356-365.
- **10.** Baltzer PA, Dietzel M, Vag T, et al. Clinical MR mammography: impact of hormonal status on background enhancement and diagnostic accuracy. *Rofo.* 2011;183:441-447.
- **11.** King V, Brooks JD, Bernstein JL, Reiner AS, Pike MC, Morris EA. Background parenchymal enhancement at breast MR imaging and breast cancer risk. *Radiology*. 2011;260:50-60.

- **12.** Boyd NF, Guo H, Martin LJ, et al. Mammographic density and the risk and detection of breast cancer. *N Engl J Med.* 2007;356:227-236.
- **13.** Dontchos BN, Rahbar H, Partridge SC, et al. Are Qualitative Assessments of Background Parenchymal Enhancement, Amount of Fibroglandular Tissue on MR Images, and Mammographic Density Associated with Breast Cancer Risk? *Radiology*. 2015;276:371-380.
- **14.** Pinker K, Bickel H, Helbich TH, et al. Combined contrast-enhanced magnetic resonance and diffusion-weighted imaging reading adapted to the "Breast Imaging Reporting and Data System" for multiparametric 3-T imaging of breast lesions. *Eur Radiol.* 2013;23:1791-1802.
- **15.** Martincich L, Deantoni V, Bertotto I, et al. Correlations between diffusion-weighted imaging and breast cancer biomarkers. *Eur Radiol.* 2012;22:1519-1528.
- **16.** Bickel H, Pinker-Domenig K, Bogner W, et al. Quantitative apparent diffusion coefficient as a noninvasive imaging biomarker for the differentiation of invasive breast cancer and ductal carcinoma in situ. *Invest Radiol.* 2015;50:95-100.
- **17.** Leithner D, Baltzer PA, Magometschnigg HF, et al. Quantitative Assessment of Breast Parenchymal Uptake on 18F-FDG PET/CT: Correlation with Age, Background

Parenchymal Enhancement, and Amount of Fibroglandular Tissue on MRI. *J Nucl Med.* 2016;57:1518-1522.

- **18.** Mema E, Mango VL, Guo X, et al. Does breast MRI background parenchymal enhancement indicate metabolic activity? Qualitative and 3D quantitative computer imaging analysis. *J Magn Reson Imaging*. 2018;47:753-759.
- **19.** Magometschnigg HF, Baltzer PA, Fueger B, et al. Diagnostic accuracy of (18)F-FDG PET/CT compared with that of contrast-enhanced MRI of the breast at 3 T. *Eur J Nucl Med Mol Imaging*. 2015;42:1656-1665.
- **20.** Avril S, Muzic RF, Jr., Plecha D, Traughber BJ, Vinayak S, Avril N. (1)(8)F-FDG PET/CT for Monitoring of Treatment Response in Breast Cancer. *J Nucl Med.* 2016;57 Suppl 1:34s-39s.
- **21.** Koolen BB, van der Leij F, Vogel WV, et al. Accuracy of 18F-FDG PET/CT for primary tumor visualization and staging in T1 breast cancer. *Acta Oncol.* 2014;53:50-57.
- **22.** Pinker K, Bogner W, Baltzer P, et al. Improved differentiation of benign and malignant breast tumors with multiparametric 18fluorodeoxyglucose positron emission tomography magnetic resonance imaging: a feasibility study. *Clin Cancer Res.* 2014;20:3540-3549.

- **23.** Bogner W, Pinker-Domenig K, Bickel H, et al. Readout-segmented echo-planar imaging improves the diagnostic performance of diffusion-weighted MR breast examinations at 3.0 T. *Radiology.* 2012;263:64-76.
- **24.** Pinker K, Grabner G, Bogner W, et al. A combined high temporal and high spatial resolution 3 Tesla MR imaging protocol for the assessment of breast lesions: initial results. *Invest Radiol.* 2009;44:553-558.
- **25.** D'Orsi CJ SE, Mendelson EB, Morris EA, et al. *ACR BI-RADS® Atlas, Breast Imaging Reporting and Data System*. Reston, VA: American College of Radiology; 2013.
- **26.** Lin LI. A concordance correlation coefficient to evaluate reproducibility. *Biometrics*. 1989;45:255-268.
- **27.** Vranjesevic D, Schiepers C, Silverman DH, et al. Relationship between 18F-FDG uptake and breast density in women with normal breast tissue. *J Nucl Med.* 2003;44:1238-1242.
- **28.** Mavi A, Cermik TF, Urhan M, et al. The effect of age, menopausal state, and breast density on (18)F-FDG uptake in normal glandular breast tissue. *J Nucl Med.* 2010;51:347-352.

- **29.** An YS, Jung Y, Kim JY, et al. Metabolic Activity of Normal Glandular Tissue on (18)F-Fluorodeoxyglucose Positron Emission Tomography/Computed Tomography: Correlation with Menstrual Cycles and Parenchymal Enhancements. *J Breast Cancer*. 2017;20:386-392.
- **30.** Grimm LJ, Saha A, Ghate SV, et al. Relationship between Background Parenchymal Enhancement on High-risk Screening MRI and Future Breast Cancer Risk. *Acad Radiol.* 2019;26:69-75.
- **31.** Pike MC, Pearce CL. Mammographic density, MRI background parenchymal enhancement and breast cancer risk. *Ann Oncol.* 2013;24 Suppl 8:viii37-viii41.
- **32.** Ramadan S, Arm J, Silcock J, et al. Lipid and Metabolite Deregulation in the Breast Tissue of Women Carrying BRCA1 and BRCA2 Genetic Mutations. *Radiology*. 2015;275:675-682.
- **33.** Bennani-Baiti B, Dietzel M, Baltzer PA. MRI Background Parenchymal Enhancement Is Not Associated with Breast Cancer. *PLoS One.* 2016;11:e0158573.

- **34.** McDonald ES, Schopp JG, Peacock S, et al. Diffusion-weighted MRI: association between patient characteristics and apparent diffusion coefficients of normal breast fibroglandular tissue at 3 T. *AJR Am J Roentgenol*. 2014;202:W496-502.
- **35.** Partridge SC, McKinnon GC, Henry RG, Hylton NM. Menstrual cycle variation of apparent diffusion coefficients measured in the normal breast using MRI. *J Magn Reson Imaging*. 2001;14:433-438.
- **36.** O'Flynn EA, Morgan VA, Giles SL, deSouza NM. Diffusion weighted imaging of the normal breast: reproducibility of apparent diffusion coefficient measurements and variation with menstrual cycle and menopausal status. *Eur Radiol.* 2012;22:1512-1518.
- **37.** Horvat JV, Durando M, Milans S, et al. Apparent diffusion coefficient mapping using diffusion-weighted MRI: impact of background parenchymal enhancement, amount of fibroglandular tissue and menopausal status on breast cancer diagnosis. *Eur Radiol.* 2018;28:2516-2524.

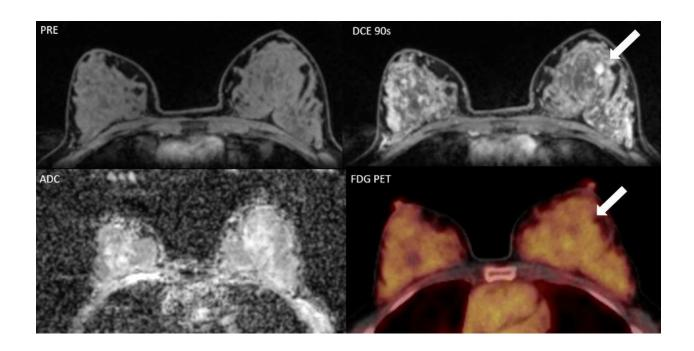

**Figure 1.** 50-year-old postmenopausal woman with a fibroadenoma in the left breast. Unenhanced fat-saturated T1-weighted MRI (**a**) shows an extreme amount of fibroglandular tissue (ACR d), with moderate BPE on DCE-MRI (**b**). ADCmean of breast parenchyma of the contralateral breast on DWI with ADC mapping (**c**) is 1.5x10<sup>-3</sup> mm<sup>2</sup>/s. On <sup>18</sup>F-FDG-PET/CT (**d**), the lesion is not <sup>18</sup>F-FDG avid, and BPU of normal breast parenchyma is relatively high with a SUVmax of 3.2.

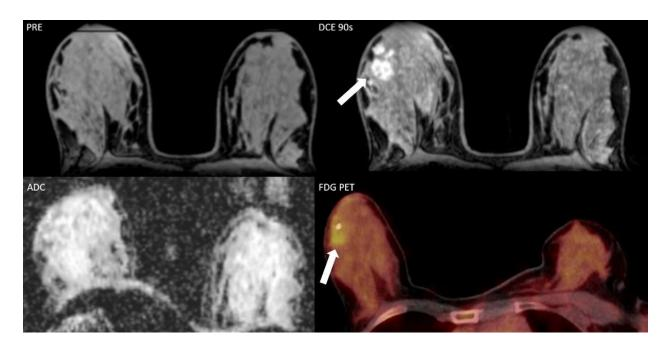

**Figure 2.** Mucinous carcinoma in the right breast in a 42-year-old premenopausal woman. Pre-contrast fat-saturated T1-weighted MR images (**a**) show an extreme amount of fibroglandular tissue (ACR d), whereas BPE in DCE-MRI (**b**) is mild. On DWI (**c**), ADC values of normal breast parenchyma are 2.17x10<sup>-3</sup> mm<sup>2</sup>/s, while SUVmax (BPU) in <sup>18</sup>F-FDG-PET/CT (**d**) is 2.58.

# **Tables**

Table 1. ACR classification for BPE and FGT by both readers

Imaging characteristic	r1	r2
BPE		
Minimal	61 (43.3%)	65 (46.1%)
Mild	56 (39.7%)	52 (36.9%)
Moderate	19 (13.5%)	17 (12.1%)
Marked	5 (3.5%)	7 (5%)
FGT		
Almost entirely fat	35 (24.8%)	33 (23.4%)
Scattered fibroglandular	61 (43.3%)	64 (45.4%)
Heterogeneously dense	29 (20.6%)	24 (17%)
Extremely dense	16 (11.3%)	20 (14.2%)

r1=Reader 1; r2=Reader 2; BPE, background parenchymal enhancement; FGT, amount of fibroglandular tissue. Data are numbers of subjects, with percentages in parentheses.

Table 2. Inter- and intra-reader agreement of parameters of the healthy contralateral breast

Agreement	CCC
Intra-reader BPU	0.956 (0.942,0.970)
Inter-reader BPU	0.949 (0.932,0.965)
Inter-reader BPE	0.907 (0.878,0.937)
Inter-reader FGT	0.933 (0.911,0.954)
Inter-reader ADCmean	0.677 (0.587,0.766)

CCC, concordance correlation coefficient; BPU, breast parenchymal uptake; BPE, background parenchymal enhancement; FGT, amount of fibroglandular tissue; ADCmean, mean apparent diffusion coefficient. 95% confidence intervals are given in parentheses.