Standardized Response Assessment Criteria and their Applications in Lymphoma: Part 2

Mateen C. Moghbel¹, Erik Mittra¹, Andrea Gallamini², Ryan Niederkohr³, Delphine L. Chen⁴, Katherine Zukotynski⁵, Helen Nadel⁶, Lale Kostakoglu⁷

Affiliations

- 1. Stanford University Medical Center, Stanford, CA, USA
- 2. Antoine Lacassagne Cancer Center, Nice University, Nice, France
- 3. Kaiser Permanente, Santa Clara, CA, USA
- 4. Washington University in St. Louis, St. Louis, MO, USA
- 5. McMaster University, Hamilton, ON, Canada
- 6. University of British Columbia, Vancouver, BC, Canada
- 7. Mount Sinai Hospital, New York, NY, USA

Corresponding Author: Mateen Moghbel Stanford University School of Medicine 300 Pasteur Dr., Rm. H2200 Stanford, CA 94305-5281 P: 650.721.2024 F: 650.498.5047

Counts:

Abstract: 91 words Published Text: 7657 words Tables: 7 Supplemental Text: 871 words Supplemental Figures: 4 Supplemental Tables: 1

ABSTRACT

Interim and end-of-treatment PET/CT have become central to the evaluation of Hodgkin's and non-Hodgkin's lymphoma. This review article seeks to aid clinical decision-making by providing an overview of available data on the diagnostic and prognostic value of PET/CT imaging for response assessment and pre-transplant evaluation in lymphoma. The relative strengths and limitations of these techniques in various disease subtypes and clinical scenarios are explored, along with their current standards for reporting and latest developments. Particular attention is given to response-adapted therapy, which is emerging as a cornerstone of clinical management.

KEYWORDS

Lymphoma, PET/CT, response assessment, response-adapted therapy

INTRODUCTION

Computed tomography (CT) and positron emission tomography (PET) with ¹⁸F-fluorodeoxyglucose (¹⁸F-FDG) have come to play integral roles in evaluating Hodgkin's lymphoma (HL) and non-Hodgkin's lymphoma (NHL). Soon after the incorporation of CT into staging and response assessment criteria, the advantages of utilizing PET's metabolic data in conjunction with CT's structural information for these applications began to become apparent. This combination was especially helpful in the staging and restaging of lymphoma; it was shown to (a) reliably identify the 80-95% of post-treatment residual masses that are nonmalignant, thereby sparing patients unnecessary therapy and morbidity; and (b) alter staging in 20% of cases, most frequently upstaging patients by better detecting bone marrow involvement (*1,2*).

Following the integration of PET into the International Working Group criteria in 2007, PET/CT was widely adopted as a first-line imaging tool for evaluating end-of-treatment response in lymphoma (*3*). Subsequent studies laid the groundwork for the Deauville five-point scale (D5PS) criteria, designed for the visual interpretation of PET scans (*4*). This was expanded by the Lugano guidelines, which established PET/CT as the modality of choice for staging and response assessment in ¹⁸F-FDG-avid subtypes of lymphoma, but maintained CT as the preferred tool for the small histologic subset with low or variable avidity (*5*). These guidelines are particularly important for interim response assessment, a novel approach offering actionable data to inform prognosis and management prior to the completion of treatment. The D5PS criteria have now been validated as the preferred interpretation method for both interim and end-of-treatment PET in HL and NHL (*6-9*).

Response assessment in lymphoma, in the interim and end-of-treatment settings, is the focus of this two-part review. Part 1 provided a historical overview of response assessment and described the numerous criteria that have been developed for this application in lymphoma. This installment builds on that foundation by reviewing published data on the diagnostic and prognostic accuracy of interim and end-of-treatment response assessment in HL and NHL. The methodologies and findings of prior studies that have compared survival data between patients according to their imaging results are presented below. The most recent developments in response assessment, along with their implications for the future, are also explored. Overall, the aim of this review is to guide clinical strategies for the diagnosis and treatment of lymphoma.

INTERIM RESPONSE ASSESSMENT IN HL

PET-based interim response assessment in HL has been a focus of intense research since the mid-2000s. Many of the earliest studies were presented in a meta-analysis performed by Terasawa et al, comprising 360 advanced HL patients across 7 studies with varying treatment and interpretation methods. The meta-analysis lent credence to interim PET by demonstrating pooled sensitivity and specificity values of 0.81 and 0.97, indicating accuracy comparable to that of endof-treatment imaging (*10*). A more recent meta-analysis of 10 studies with 1389 patients reported slightly lower pooled sensitivity and specificity values of 0.71 and 0.90, respectively (*11*).

The predictive value of interim scans has also been validated by a host of studies comparing outcomes in PET+ and PET- patients (Table 1). The majority of these studies performed PET scans after 2 cycles of chemotherapy (PET-2) and at the completion of therapy and follow-up. The value of interim imaging at other points during treatment has been compared to that of PET-2; PET-1 has been shown to be prognostically inferior (*12*), while PET-4 been comparable (*13,14*). PET-2 has therefore come to be the most common and well-validated interim response measurement in HL. Similarly, several methods of image interpretation have been employed, but most studies have come to favor D5PS. Within the context of this 5-point visual scale, scores of 1-3 and 4-5 have generally been taken to represent PET- and PET+ results, respectively (Supplemental Table 1). A case example of HL evaluated by interim PET and accompanied by a sample imaging report drafted according to the Lugano guidelines is included in Supplemental Figure 1.

Studies evaluating response assessment in HL have controlled for disease severity and found that the utility of interim PET varies considerably between limited and advanced disease. In the case of the limited HL, the prognosis is typically excellent regardless of PET status, and so interim imaging frequently fails to distinguish between patients in terms of outcome (15,16). By contrast, studies that have exclusively enrolled subjects with advanced HL have found not only poorer outcomes overall, but also sizeable differences in survival based on interim PET status (6,17,18). This is borne out by analyses that have stratified outcomes by disease severity and noted similar findings (19).

Studies that have accounted for CT findings alongside PET-based response assessment have demonstrated improved stratification of patients and prediction of clinical outcomes. One such study in early HL reported striking differences across these strata, with PET-/CT-, PET-/CT+, PET+/CT-, and PET+/CT+ patients demonstrating 2-year PFS values of 95%, 78%, 71%, and

36%, respectively (20). A similar study of end-of-treatment PET in advanced HL illustrated the ability to distinguish between PET+ patients on the basis of changes in residual tumor size on CT; those with a reduction in tumor size of less than 40% had a 1-year relapse rate of 23.1%, whereas those with a reduction exceeding 40% had a rate of only 5.3% (21).

RESPONSE-ADAPTED THERAPY IN HL

The ability to reliably differentiate between responders and non-responders using interim imaging gave rise to response-adapted therapy, wherein treatment regimens are adjusted in accordance to findings on interim scans. Studies of response-adapted therapy have varied in their patient populations and methodologies, but many adhere to a common framework. Typically, studies have called for PET-2 imaging during standard treatment with ABVD. Patients who are determined to be PET- have gone on to complete the prescribed regimen, while those who are PET+ are advanced to more intensive regimens, such as escalated BEACOPP (eBEACOPP). Although eBEACOPP offers a higher cure rate—85% in the case of advanced HL, as compared to 70% for ABVD (22)—it also carries a significantly higher risk of adverse events such as anemia, leukopenia, febrile neutropenia, and sepsis (23). Thus, response-adapted therapy promises to improve outcomes while minimizing toxicities by identifying patients who are most likely to benefit from more potent treatment regimens.

Patient outcomes in studies of response-adapted therapy in HL have tended to be better than those of earlier trials without risk stratification (Table 2). The potential survival benefit was exemplified by a study involving patients with advanced HL, where the 2-year PFS of PET-2+ patients advanced to BEACOPP was measured at 64%, more than double the estimate of 15-30% for non-adapted treatment with ABVD (24). On the other hand, the possible improvement in morbidity was illustrated by a study comparing a control arm receiving 6 cycles of BEACOPP with a response-adapted experimental arm where interim PET- patients were de-escalated to ABVD. The authors reported comparable outcomes in the two groups, but a significant decrease in the rate of serious adverse events from 24% to 15% in the response-adapted group (23). Collectively, these results support the use of interim scans in HL to abbreviate therapy in PETpatients and to escalate treatment in PET+ patients.

Studies that have omitted radiotherapy (RT) based on interim PET findings have not been as encouraging. The RAPID trial, which randomized early HL patients who were PET-3- to receive

either RT or no further treatment, failed to demonstrate non-inferiority (25). Similarly, the EORTC/LYSA/FIL H10 trial, which subjected PET- early HL patients to de-escalated therapy without RT, was also unsuccessful in establishing non-inferiority (26).

INTERIM RESPONSE ASSESSMENT IN NHL

Studies of interim imaging in NHL have displayed more heterogeneity in their methodologies and revealed less diagnostic and prognostic accuracy in their results than their counterparts investigating HL. The standard treatment regimen administered in these cases has been R-CHOP, but several experimental regimens have also been tested, especially in subtypes of NHL other than diffuse large B-cell lymphoma (DLBCL). Moreover, there has been less of a consensus on when to acquire interim scans, with most studies calling for 2-4 cycles of treatment prior to imaging. Figure 2 illustrates a case example of a DLBCL patient evaluated by interim PET.

The diagnostic accuracy of interim imaging in NHL was addressed in the aforementioned meta-analysis by Terasawa et al, which included 311 patients with DLBCL (*10*). The authors reported pooled sensitivity and specificity values of 0.78 and 0.87, respectively, both slightly lower than the pooled metrics for HL. There is evidence to suggest that the diagnostic accuracy of PET-based response assessment is particularly limited in patients receiving immunochemotherapy. A meta-analysis by Sun et al, which compiled 6 studies and 605 DLBCL patients receiving R-CHOP, reported low pooled sensitivity and specificity values of 0.52 and 0.68, respectively (*27*).

The prognostic value of interim PET across several subtypes of NHL has been the focus of numerous studies (Table 3). Those involving DLBCL have typically found—with a few notable exceptions (28-30)—that a significant distinction can be drawn in the prognoses of interim PET+ and PET- patients. The results for non-DLBCL subtypes have been more mixed. Whereas interim scans of natural killer (NK)/T-cell lymphoma patients have been exceptionally reliable in predicting outcome (31,32), those of follicular lymphoma (FL) patients have shown only marginal prognostic ability (33).

RESPONSE-ADAPTED THERAPY IN NHL

Several studies have validated response-adapted therapy in NHL, almost exclusively in DLBCL (Table 4). They are methodologically analogous to their non-adapted counterparts, with

interim imaging performed after 2-4 cycles of R-CHOP. Patients identified as high-risk by virtue of being interim PET+ are advanced to stronger treatments, including R-ICE and autologous stem cell transplantation (ASCT). The survival of high-risk patients in these studies is higher than in those without response-adapted therapy, supporting its efficacy in NHL. However, there is presently insufficient evidence to support changing management based on interim PET imaging in DLBCL. A case example of a DLBCL patient treated with response-adapted therapy is depicted in Figure 3.

FUTURE TRENDS IN INTERIM RESPONSE ASSESSMENT

Immune checkpoint inhibitors have shown promise in an array of cancers, including lymphoma, but have also demonstrated a tendency to produce pseudo-progression through delayed response and tumor flare, a potential byproduct of drug-mediated immune activation. Inspired by the immune-related response criteria that modified RECIST, a workshop was convened to adapt the Lugano classifications to prevent the curtailing of effective immunomodulatory treatment in patients demonstrating pseudo-progression. The result was the Lymphoma Response to Immunomodulatory Therapy Criteria (LYRIC), a set of provisional guidelines that are expected to evolve as the understanding of immunomodulatory therapy and the ability to identify pseudo-progression improve (*34*). Foremost among the proposed changes was the new interim response classification of "indeterminate response," which calls for biopsy and re-evaluation after 12 weeks to distinguish between pseudo-progression and true progression.

Another area of growing interest is the pairing of interim PET with biomarkers that enhance predictive value. In a study of 310 HL patients, the expression of neoplastic cell-associated and microenvironment-associated biomarkers such as CD68, PD-1, and STAT-1 allowed for the reclassification of PET- patients as either low-risk or high-risk, with corresponding 3-year PFS values of 95% and 63%, respectively (*35*). Similarly, bcl-2 expression has served as a complement to interim PET in NHL patients, helping to stratify risk. In a study of 48 DLBCL patients, those who were PET-2- had a relapse rate of 38% if they had high blc-2 expression and 0% if they had low expression (*36*).

END-OF-TREATMENT RESPONSE ASSESSMENT IN HL

While it lacks the practical advantages of early response assessment, end-of-treatment imaging has generally demonstrated superior diagnostic and prognostic accuracy. A meta-analysis by Zijlstra et al collected 408 HL patients across 15 studies, reporting a sensitivity of 0.84 and a specificity of 0.90 for end-of-treatment scans (*37*). Terasawa et al's meta-analysis of 19 studies with 474 HL patients reported a wide range of sensitivities (0.50-1.00) and specificities (0.67-1.00), but skewed toward the upper range of these values (*38*). Studies investigating the prognostic ability of end-of-treatment PET have sharply differentiated patients with respect to survival (Table 5). In fact, studies have shown that even in cases where interim scans are not found to be prognostic, as in early-stage disease, post-treatment PET is still predictive of outcome (*15*). Figure 4 shows a case example of an end-of-treatment PET scan of an HL patient.

END-OF-TREATMENT RESPONSE ASSSESSMENT IN NHL

The accuracy of end-of-treatment imaging in NHL has been established by meta-analyses by Zijlstra et al and Terasawa et al, which included 350 and 254 NHL patients. The former published sensitivity and specificity values of 0.72 and 1.00, while the latter reported ranges of 0.33-0.77 and 0.82-1.00 for sensitivity and specificity (*37,38*). When compared to their respective HL cohorts, the NHL patients in these studies showed lower sensitivity and higher specificity.

In terms of predicting outcomes, studies have validated the prognostic utility of posttherapy PET in numerous NHL subtypes (Table 6). These studies are highly varied in methodology, but they consistently corroborate the reliability of end-of-treatment imaging. Similar to HL, studies of NHL have shown that even when interim imaging fails to significantly distinguish between patients, post-treatment PET is reliably prognostic (*39,40*).

FUTURE TRENDS IN END-OF-TREATMENT RESPONSE ASSESSMENT

The reliable prognostic information of end-of-treatment PET, specifically in identifying patients at higher risk for treatment failure, has prompted investigations into its use in determining indications for consolidative RT. The GHSG HD15 trial, which included 2126 advanced HL patients, reserved RT for those with residual masses larger than 2.5 cm and a positive post-therapy imaging (*41*). The high predictive value (94.1%) of end-of-treatment PET justified the dramatic reduction in the rate of RT administration to 11%, as compared to 71% in the earlier HD9 trial. Similarly, a study of 163 advanced HL patients spared PET- patients further treatment and found

that their 3-year PFS (89%) remained significantly higher than that of PET+ patients who had undergone RT (55%) (42).

End-of-treatment PET/CT has not been as reliable a guide for RT in NHL patients. A study of 77 DLBCL patients failed to demonstrate a significant difference in the relapse rates of PET+ patients who did and did not receive RT (63% vs. 50%) (43). By contrast, a larger prospective study of 262 DLBCL patients revealed that the 4-year OS of irradiated PET+ patients (85%) compared favorably to that of non-irradiated PET+ patients (30%) and was similar to that of non-irradiated PET- patients (83%) (44).

PRE-TRANSPLANT ASSESSMENT

Another established application of functional imaging in lymphoma has been to predict outcomes in patients with relapsed or refractory disease who undergo ASCT. Studies investigating this have generally acquired PET scans after patients receive salvage and high-dose chemotherapy but before they undergo transplantation. These studies have shown that in HL and NHL alike, the failure rate of ASCT is significantly higher in patients who remain PET+ after chemotherapy (Table 7). A meta-analysis by Poulou et al, which comprised seven such studies including both HL and NHL patients, revealed hazard ratios of 3.23 and 4.53 for pooled PFS and OS, respectively, in patients with positive pre-transplant PET scans (45). The familiar trade-off between the early accrual of actionable data and the prognostic accuracy of these data is present in pre-transplantation imaging, as reports have shown that imaging acquired later in treatment, especially after ASCT, is better able to predict survival (46-48).

CONCLUSION

The vast array of data presented in this review illustrates several points of strength of interim and end-of-treatment PET as diagnostic and prognostic tools in lymphoma, but also outlines their current limitations. At the heart of every comparison between the two methods is the trade-off between how early in the course of treatment a PET/CT scan is acquired and how accurate its predictions will be. This phenomenon is exemplified by studies where end-of-treatment imaging was successful in significantly predicting outcomes but interim imaging was not (*15,39,40*). However, the difference in accuracy between interim and end-of-therapy results has been marginal in many cases (*38*), and is often outweighed by the tremendous advantages of gleaning information

as early as possible to determine whether to stay the course of treatment or change the management strategy. The prevailing trend in recent years has therefore favored interim response assessment.

An especially promising development has been the emergence of response-adapted therapy, which has been widely validated by an assortment of studies in both HL and NHL. There is mounting evidence to suggest that this management strategy significantly improves survival in high-risk patients by promoting escalation to more intense regimens and reduces toxicity in low-risk patients by sparing them unnecessary treatment (23,24). Therefore, response-adapted therapy will likely become established as a cornerstone of clinical decision-making. Other innovations, such as the complementation of interim imaging with biomarkers and the use of end-of-treatment imaging as a guide to adjuvant RT, require further investigation before being adopted as the standard of care.

Despite these advances, there remain caveats and limitations to response assessment in lymphoma. Both interim and end-of-treatment imaging have generally been slightly less reliable in patients with NHL (*38*), especially those who are treated with immunochemotherapy (*27*). And unlike in HL, where studies have established PET-2 as optimal for interim imaging, there is no consensus on the timing of interim response assessment in NHL. In a broader sense, a lack of standardization with regards to response assessment criteria affects all subtypes. Although the D5PS criteria and Lugano guidelines have been widely adopted in academic institutions, the choice of criteria in the clinical setting has yet to be standardized. Nevertheless, it can be said that the available data largely supports the indispensable role that PET/CT imaging has come to play across the many stages of treatment and subtypes of disease encompassed by lymphoma.

REFERENCES

1. Surbone A, Longo DL, DeVita V, et al. Residual abdominal masses in aggressive non-Hodgkin's lymphoma after combination chemotherapy: significance and management. *J Clin Oncol.* 1988;6:1832-1837.

2. Barrington SF, Kirkwood AA, Franceschetto A, et al. PET-CT for staging and early response: results from the Response-Adapted Therapy in Advanced Hodgkin Lymphoma study. *Blood.* 2016;127:1531-1538.

3. Cheson BD, Pfistner B, Juweid ME, et al. Revised response criteria for malignant lymphoma. *J Clin Oncol.* 2007;25:579-586.

4. Meignan M, Gallamini A, Meignan M, et al. Report on the first international workshop on interim-PET scan in lymphoma. *Leuk Lymphoma*. 2009;50:1257-1260.

5. Cheson BD, Fisher RI, Barrington SF, et al. Recommendations for initial evaluation, staging, and response assessment of Hodgkin and non-Hodgkin lymphoma: the Lugano classification. *J Clin Oncol.* 2014;32:3059-3067.

6. Biggi A, Gallamini A, Chauvie S, et al. International validation study for interim PET in ABVD-treated, advanced-stage Hodgkin lymphoma: interpretation criteria and concordance rate among reviewers. *J Nucl Med.* 2013;54:683-690.

7. Gallamini A, Barrington SF, Biggi A, et al. The predictive role of interim positron emission tomography for Hodgkin lymphoma treatment outcome is confirmed using the interpretation criteria of the Deauville five-point scale. *Haematologica*. 2014;99:1107-1113.

8. Mamot C, Klingbiel D, Hitz F, et al. Final results of a prospective evaluation of the predictive value of interim positron emission tomography in patients with diffuse large B-cell lymphoma treated with R-CHOP-14 (SAKK 38/07). *J Clin Oncol.* 2015;33:2523-2529.

9. Trotman J, Fournier M, Lamy T, et al. Positron emission tomography–computed tomography (PET-CT) after induction therapy is highly predictive of patient outcome in follicular lymphoma: analysis of PET-CT in a subset of PRIMA trial participants. *J Clin Oncol.* 2011;29:3194-3200.

10. Terasawa T, Lau J, Bardet S, et al. Fluorine-18-fluorodeoxyglucose positron emission tomography for interim response assessment of advanced-stage Hodgkin's lymphoma and diffuse large B-cell lymphoma: a systematic review. *J Clin Oncol.* 2009;27:1906-1914.

11. Adams HJ, Nievelstein RA, Kwee TC. Prognostic value of interim FDG-PET in Hodgkin lymphoma: systematic review and meta-analysis. *Br J Haematol.* 2015;170:356-366.

12. Hutchings M, Kostakoglu L, Zaucha JM, et al. In vivo treatment sensitivity testing with positron emission tomography/computed tomography after one cycle of chemotherapy for Hodgkin lymphoma. *J Clin Oncol.* 2014;32:2705-2711.

13. Le Roux P-Y, Gastinne T, Le Gouill S, et al. Prognostic value of interim FDG PET/CT in Hodgkin's lymphoma patients treated with interim response-adapted strategy: comparison of International Harmonization Project (IHP), Gallamini and London criteria. *Eur J Nucl Med Mol Imaging*. 2011;38:1064-1071.

14. Markova J, Kahraman D, Kobe C, et al. Role of [18F]-fluoro-2-deoxy-D-glucose positron emission tomography in early and late therapy assessment of patients with advanced Hodgkin lymphoma treated with bleomycin, etoposide, adriamycin, cyclophosphamide, vincristine, procarbazine and prednisone. *Leuk Lymphoma*. 2012;53:64-70.

15. Barnes J, LaCasce A, Zukotynski K, et al. End-of-treatment but not interim PET scan predicts outcome in nonbulky limited-stage Hodgkin's lymphoma. *Ann Oncol.* 2011;22:910-915.

16. Filippi AR, Botticella A, Bellò M, et al. Interim positron emission tomography and clinical outcome in patients with early stage Hodgkin lymphoma treated with combined modality therapy. *Leuk Lymphoma*. 2013;54:1183-1187.

17. Gallamini A, Hutchings M, Rigacci L, et al. Early interim 2-[18F] fluoro-2-deoxy-D-glucose positron emission tomography is prognostically superior to international prognostic score in advanced-stage Hodgkin's lymphoma: a report from a joint Italian-Danish study. *J Clin Oncol.* 2007;25:3746-3752.

18. Cerci JJ, Pracchia LF, Linardi CC, et al. 18F-FDG PET after 2 cycles of ABVD predicts event-free survival in early and advanced Hodgkin lymphoma. *J Nucl Med.* 2010;51:1337-1343.

19. Oki Y, Chuang H, Chasen B, et al. The prognostic value of interim positron emission tomography scan in patients with classical Hodgkin lymphoma. *Br J Haematol.* 2014;165:112-116.

20. Kostakoglu L, Schöder H, Johnson JL, et al. Interim [18F] fluorodeoxyglucose positron emission tomography imaging in stage I–II non-bulky Hodgkin lymphoma: would using combined positron emission tomography and computed tomography criteria better predict response than each test alone? *Leuk Lymphoma*. 2012;53:2143-2150.

21. Kobe C, Kuhnert G, Kahraman D, et al. Assessment of tumor size reduction improves outcome prediction of positron emission tomography/computed tomography after chemotherapy in advanced-stage Hodgkin lymphoma. *J Clin Oncol.* 2014;32:1776-1781.

22. Ganesan P, Rajendranath R, Kannan K, et al. Phase II study of Interim PET-CT guided response adapted therapy in advanced Hodgkin's lymphoma. *Ann Oncol.* 2015:mdv077.

23. Casasnovas O, Brice P, Bouabdallah R, et al. Randomized phase III study comparing an early PET driven treatment de-escalation to a not PET-monitored strategy in patients with advanced stages Hodgkin lymphoma: Interim analysis of the AHL2011 Lysa study. *Blood*. 2015;126:577-577.

24. Press OW, Li H, Schöder H, et al. US Intergroup Trial of Response-Adapted Therapy for Stage III to IV Hodgkin Lymphoma Using Early Interim Fluorodeoxyglucose–Positron Emission Tomography Imaging: Southwest Oncology Group S0816. *J Clin Oncol.* 2016:JCO631119.

25. Radford J, Illidge T, Counsell N, et al. Results of a trial of PET-directed therapy for early-stage Hodgkin's lymphoma. *N Engl J Med.* 2015;372:1598-1607.

26. Raemaekers JM, André MP, Federico M, et al. Omitting radiotherapy in early positron emission tomography–negative stage I/II Hodgkin lymphoma is associated with an increased risk of early relapse: clinical results of the preplanned interim analysis of the randomized EORTC/LYSA/FIL H10 trial. *J Clin Oncol.* 2014;32:1188-1194.

27. Sun N, Zhao J, Qiao W, et al. Predictive value of interim PET/CT in DLBCL treated with R-CHOP: meta-analysis. *BioMed Res Int.* 2015;2015.

28. Yoo C, Lee DH, Kim JE, et al. Limited role of interim PET/CT in patients with diffuse large B-cell lymphoma treated with R-CHOP. *Ann Hematol.* 2011;90:797-802.

29. Pregno P, Chiappella A, Bellò M, et al. Interim 18-FDG-PET/CT failed to predict the outcome in diffuse large B-cell lymphoma patients treated at the diagnosis with rituximab-CHOP. *Blood.* 2012;119:2066-2073.

30. Huang H, Lin J, Guo C, et al. Predictive Value of Interim 18 f-FDG PET-CT Scans on Diffuse Large B-Cell Lymphoma Treated with R-CHOP: A Prospective Study. *Blood*. 2015;126:1458-1458.

31. Khong PL, Huang B, Phin Lee EY, et al. Midtreatment 18F-FDG PET/CT Scan for Early Response Assessment of SMILE Therapy in Natural Killer/T-Cell Lymphoma: A Prospective Study from a Single Center. *J Nucl Med.* 2014;55:911-916.

32. Fukumoto K, Fujisawa M, Suehara Y, et al. Utility of Interim and Post-Therapy PET/CT in T-Cell and NK-Cell Lymphoma: A Single Institutional Analysis over 9 Years. *Blood.* 2015;126:3915-3915.

33. Dupuis J, Berriolo-Riedinger A, Julian A, et al. Impact of [18F] fluorodeoxyglucose positron emission tomography response evaluation in patients with high–tumor burden follicular lymphoma treated with immunochemotherapy: a prospective study from the Groupe d'Etudes des Lymphomes de l'Adulte and GOELAMS. *J Clin Oncol.* 2012;30:4317-4322.

34. Cheson BD, Ansell S, Schwartz L, et al. Refinement of the Lugano classification response criteria for lymphoma in the era of immunomodulatory therapy. *Blood.* 2016:blood-2016-2005-718528.

35. Agostinelli C, Gallamini A, Stracqualursi L, et al. The combined role of biomarkers and interim PET scan in prediction of treatment outcome in classical Hodgkin's lymphoma: a retrospective, European, multicentre cohort study. *The Lancet Haematology*. 2016;3:e467-e479.

36. Fields PA, Mikhaeel G, Hutchings M, et al. The prognostic value of interim positron emission tomography scans combined with immunohistochemical data in diffuse large B-cell lymphoma. *Haematologica*. 2005;90:1711-1713.

37. Zijlstra JM, Lindauer-van der Werf G, Hoekstra OS, et al. 18F-fluoro-deoxyglucose positron emission tomography for post-treatment evaluation of malignant lymphoma: a systematic review. *Haematologica*. 2006;91:522-529.

38. Terasawa T, Nihashi T, Hotta T, et al. 18F-FDG PET for posttherapy assessment of Hodgkin's disease and aggressive Non-Hodgkin's lymphoma: a systematic review. *J Nucl Med.* 2008;49:13-21.

39. Lu Z, Lin M, Downe P, et al. The prognostic value of mid-and post-treatment [18F] fluorodeoxyglucose (FDG) positron emission tomography (PET) in indolent follicular lymphoma. *Ann Nucl Med.* 2014;28:805-811.

40. Priel E, Kedmi M, Davidson T, et al. Prognostic Value of Interim and End of Treatment FDG-PET/CT Scan Results in Adult Patients with Burkitt Lymphoma-a Retrospective Analysis of a Single Center Cohort. *Blood.* 2015;126:5025-5025.

41. Engert A, Haverkamp H, Kobe C, et al. Reduced-intensity chemotherapy and PET-guided radiotherapy in patients with advanced stage Hodgkin's lymphoma (HD15 trial): a randomised, open-label, phase 3 non-inferiority trial. *Lancet*. 2012;379:1791-1799.

42. Savage K, Connors J, Klasa R, et al. The use of FDG-PET to guide consolidative radiotherapy in patients with advanced-stage Hodgkin lymphoma with residual abnormalities on CT scan following ABVD chemotherapy. Paper presented at: ASCO Annual Meeting Proceedings, 2011.

43. Kahn ST, Flowers C, Lechowicz MJ, et al. Value of PET restaging after chemotherapy for non-Hodgkin's lymphoma: Implications for consolidation radiotherapy. *Int J Radiat Oncol Biol Phys.* 2006;66:961-965.

44. Sehn L, Klasa R, Shenkier T, et al. Long-term experience with PET-guided consolidative radiation therapy (XRT) in patients with advanced stage diffuse large B-cell lymphoma (DLBCL) treated with R-CHOP. *Hematol Oncol.* 2013;31:137.

45. Poulou LS, Thanos L, Ziakas PD. Unifying the predictive value of pretransplant FDG PET in patients with lymphoma: a review and meta-analysis of published trials. *Eur J Nucl Med Mol Imaging*. 2010;37:156-162.

46. Schot BW, Pruim J, van Imhoff GW, et al. The role of serial pre-transplantation positron emission tomography in predicting progressive disease in relapsed lymphoma. *Haematologica*. 2006;91:490-495.

47. Filmont JE, Gisselbrecht C, Cuenca X, et al. The impact of pre-and post-transplantation positron emission tomography using 18-fluorodeoxyglucose on poor-prognosis lymphoma patients undergoing autologous stem cell transplantation. *Cancer.* 2007;110:1361-1369.

48. Qiao W, Zhao J, Wang C, et al. Predictive value of 18F-FDG hybrid PET/CT for the clinical outcome in patients with non-Hodgkin's lymphoma prior to and after autologous stem cell transplantation. *Hematology*. 2010;15:21-27.

49. Straus DJ, Johnson JL, LaCasce AS, et al. Doxorubicin, vinblastine, and gemcitabine (CALGB 50203) for stage I/II nonbulky Hodgkin lymphoma: pretreatment prognostic factors and interim PET. *Blood.* 2011;117:5314-5320.

50. Rossi C, Kanoun S, Berriolo-Riedinger A, et al. Interim 18F-FDG PET SUVmax reduction is superior to visual analysis in predicting outcome early in Hodgkin lymphoma patients. *J Nucl Med.* 2014;55:569-573.

51. Gallamini A, Patti C, Viviani S, et al. Early chemotherapy intensification with BEACOPP in advanced-stage Hodgkin lymphoma patients with a interim-PET positive after two ABVD courses. *Br J Haematol.* 2011;152:551-560.

52. Straus DJ, Pitcher B, Kostakoglu L, et al. Initial Results of US Intergroup Trial of Response-Adapted Chemotherapy or Chemotherapy/Radiation Therapy Based on PET for Non-Bulky Stage I and II Hodgkin Lymphoma (HL)(CALGB/Alliance 50604). *Blood.* 2015;126:578-578.

53. Zinzani PL, Broccoli A, Gioia DM, et al. Interim Positron Emission Tomography Response–Adapted Therapy in Advanced-Stage Hodgkin Lymphoma: Final Results of the Phase II Part of the HD0801 Study. *J Clin Oncol.* 2016;34:1376-1385.

54. Lin C, Itti E, Haioun C, et al. Early 18F-FDG PET for prediction of prognosis in patients with diffuse large B-cell lymphoma: SUV-based assessment versus visual analysis. *J Nucl Med.* 2007;48:1626-1632.

55. Casasnovas R-O, Meignan M, Berriolo-Riedinger A, et al. SUVmax reduction improves early prognosis value of interim positron emission tomography scans in diffuse large B-cell lymphoma. *Blood.* 2011;118:37-43.

56. Cashen AF, Dehdashti F, Luo J, et al. 18F-FDG PET/CT for early response assessment in diffuse large B-cell lymphoma: poor predictive value of international harmonization project interpretation. *J Nucl Med.* 2011;52:386-392.

57. Yang D-H, Min J-J, Song H-C, et al. Prognostic significance of interim 18 F-FDG PET/CT after three or four cycles of R-CHOP chemotherapy in the treatment of diffuse large B-cell lymphoma. *Eur J Cancer*. 2011;47:1312-1318.

58. Safar V, Dupuis J, Itti E, et al. Interim [18F] fluorodeoxyglucose positron emission tomography scan in diffuse large B-cell lymphoma treated with anthracycline-based chemotherapy plus rituximab. *J Clin Oncol.* 2012;30:184-190.

59. Itti E, Meignan M, Berriolo-Riedinger A, et al. An international confirmatory study of the prognostic value of early PET/CT in diffuse large B-cell lymphoma: comparison between Deauville criteria and Δ SUVmax. *Eur J Nucl Med Mol Imaging*. 2013;40:1312-1320.

60. Carr R, Fanti S, Paez D, et al. Prospective international cohort study demonstrates inability of interim PET to predict treatment failure in diffuse large B-cell lymphoma. *J Nucl Med.* 2014;55:1936-1944.

61. Nols N, Mounier N, Bouazza S, et al. Quantitative and qualitative analysis of metabolic response at interim positron emission tomography scan combined with International Prognostic Index is highly predictive of outcome in diffuse large B-cell lymphoma. *Leuk Lymphoma*. 2014;55:773-780.

62. Moskowitz C, Hamlin PA, Horwitz SM, et al. Phase II trial of dose-dense R-CHOP followed by risk-adapted consolidation with either ICE or ICE and ASCT, based upon the results of biopsy confirmed abnormal interim restaging PET scan, improves outcome in patients with advanced stage DLBCL. *Blood.* 2006;108:532-532.

63. Kasamon YL, Wahl RL, Ziessman HA, et al. Phase II study of risk-adapted therapy of newly diagnosed, aggressive non-Hodgkin lymphoma based on midtreatment FDG-PET scanning. *Biol Blood Marrow Transplant.* 2009;15:242-248.

64. Moskowitz CH, Schöder H, Teruya-Feldstein J, et al. Risk-adapted dose-dense immunochemotherapy determined by interim FDG-PET in advanced-stage diffuse large B-cell lymphoma. *J Clin Oncol.* 2010;28:1896-1903.

65. Swinnen LJ, Li H, Quon A, et al. Response-Adapted Therapy for diffuse large B-cell non-Hodgkin's lymphoma (DLBCL) based on early [18F] FDG-PET scanning: an Eastern Cooperative Oncology Group Study (E3404). *Blood.* 2012;120:687-687.

66. Sehn LH, Hardy EL, Gill KK, et al. Phase 2 trial of interim pet scan-tailored therapy in patients with advanced stage diffuse large B-cell lymphoma (DLBCL) in British Columbia (BC). *Blood.* 2014;124:392-392.

67. Swinnen LJ, Li H, Quon A, et al. Response-adapted therapy for aggressive non-Hodgkin's lymphomas based on early [18F] FDG-PET scanning: ECOG-ACRIN Cancer Research Group study (E3404). *Br J Haematol.* 2015;170:56-65.

68. Spaepen K, Stroobants S, Dupont P, et al. Can positron emission tomography with [18F]-fluorodeoxyglucose after first-line treatment distinguish Hodgkin's disease patients who need additional therapy from others in whom additional therapy would mean avoidable toxicity? *Br J Haematol.* 2001;115:272-278.

69. Weihrauch MR, Re D, Scheidhauer K, et al. Thoracic positron emission tomography using18F-fluorodeoxyglucose for the evaluation of residual mediastinal Hodgkin disease. *Blood.* 2001;98:2930-2934.

70. Kobe C, Dietlein M, Franklin J, et al. Positron emission tomography has a high negative predictive value for progression or early relapse for patients with residual disease after first-line chemotherapy in advanced-stage Hodgkin lymphoma. *Blood.* 2008;112:3989-3994.

71. Bishu S, Quigley JM, Bishu SR, et al. Predictive value and diagnostic accuracy of F-18-fluoro-deoxy-glucose positron emission tomography treated grade 1 and 2 follicular lymphoma. *Leuk Lymphoma*. 2007;48:1548-1555.

72. Zinzani PL, Musuraca G, Alinari L, et al. Predictive role of positron emission tomography in the outcome of patients with follicular lymphoma. *Clin Lymphoma Myeloma*. 2007;7:291-295.

73. Itti E, Lin C, Dupuis J, et al. Prognostic value of interim 18F-FDG PET in patients with diffuse large B-Cell lymphoma: SUV-based assessment at 4 cycles of chemotherapy. *J Nucl Med.* 2009;50:527-533.

74. Le Dortz L, De Guibert S, Bayat S, et al. Diagnostic and prognostic impact of 18F-FDG PET/CT in follicular lymphoma. *Eur J Nucl Med Mol Imaging*. 2010;37:2307-2314.

75. Mato AR, Svoboda J, Feldman T, et al. Post-treatment (not interim) positron emission tomography-computed tomography scan status is highly predictive of outcome in mantle cell lymphoma patients treated with R-HyperCVAD. *Cancer.* 2012;118:3565-3570.

76. Zinzani PL, Pellegrini C, Broccoli A, et al. Fludarabine-mitoxantrone-rituximab regimen in untreated intermediate/high-risk follicular non-Hodgkin's lymphoma: Experience on 142 patients. *Am J Hematol.* 2013;88:E273-E276.

77. Luminari S, Biasoli I, Versari A, et al. The prognostic role of post-induction FDG-PET in patients with follicular lymphoma: a subset analysis from the FOLL05 trial of the Fondazione Italiana Linfomi (FIL). *Ann Oncol.* 2014;25:442-447.

78. Martelli M, Ceriani L, Zucca E, et al. [18F] fluorodeoxyglucose positron emission tomography predicts survival after chemoimmunotherapy for primary mediastinal large B-cell lymphoma: results of the International Extranodal Lymphoma Study Group IELSG-26 Study. *J Clin Oncol.* 2014;32:1769-1775.

79. Tychyj-Pinel C, Ricard F, Fulham M, et al. PET/CT assessment in follicular lymphoma using standardized criteria: central review in the PRIMA study. *Eur J Nucl Med Mol Imaging*. 2014;41:408-415.

80. Svoboda J, Andreadis C, Elstrom R, et al. Prognostic value of FDG-PET scan imaging in lymphoma patients undergoing autologous stem cell transplantation. *Bone Marrow Transplant*. 2006;38:211-216.

81. Jabbour E, Hosing C, Ayers G, et al. Pretransplant positive positron emission tomography/gallium scans predict poor outcome in patients with recurrent/refractory Hodgkin lymphoma. *Cancer*. 2007;109:2481-2489.

82. Crocchiolo R, Canevari C, Assanelli A, et al. Pre-transplant 18FDG-PET predicts outcome in lymphoma patients treated with high-dose sequential chemotherapy followed by autologous stem cell transplantation. *Leuk Lymphoma*. 2008;49:727-733.

83. Dickinson M, Hoyt R, Roberts AW, et al. Improved survival for relapsed diffuse large B cell lymphoma is predicted by a negative pre-transplant FDG-PET scan following salvage chemotherapy. *Br J Haematol.* 2010;150:39-45.

84. Moskowitz AJ, Yahalom J, Kewalramani T, et al. Pretransplantation functional imaging predicts outcome following autologous stem cell transplantation for relapsed and refractory Hodgkin lymphoma. *Blood.* 2010;116:4934-4937.

85. Mocikova H, Pytlik R, Markova J, et al. Pre-transplant positron emission tomography in patients with relapsed Hodgkin lymphoma. *Leuk Lymphoma*. 2011;52:1668-1674.

86. Moskowitz CH, Matasar MJ, Zelenetz AD, et al. Normalization of pre-ASCT, FDG-PET imaging with second-line, non–cross-resistant, chemotherapy programs improves event-free survival in patients with Hodgkin lymphoma. *Blood*. 2012;119:1665-1670.

87. Cohen J, Hall N, Ruppert A, et al. Association of pre-transplantation positron emission tomography/computed tomography and outcome in mantle cell lymphoma. *Bone Marrow Transplant*. 2013;48:1212-1217.

TABLES

Study	Patient	Cycles Completed	Results		
	Population	Prior to Imaging	PET+	PET-	
Gallamini,	190 advanced HL	2 (ABVD)	2-year PFS:	2-year PFS:	
2007 (17)	patients		12.8%	95.0%	
Cerci,	115 advanced HL	2 (ABVD)	3-year EFS:	3-year EFS:	
2010 (18)	patients		53.4%	90.5%	
Barnes,	96 limited HL	2-4 (ABVD)	4-year PFS:	4-year PFS:	
2011 (15)	patients		87%*	91%*	
Le Roux,	90 patients with	4 (ABVD)	2-year PFS:	2-year PFS:	
2011 (13)	HL (45 limited, 45		16%	95%	
	advanced)				
Straus,	99 patients with	2 (doxorubicin,	2-year PFS:	2-year PFS:	
2011 (49)	limited HL	vinblastine,	54%	88%	
		gemcitabine)			
Kostakoglu,	88 limited HL	2 (doxorubicin,	2-year PFS:	2-year PFS:	
2012 (20)	patients	vinblastine,	54% (IHP),	88% (IHP),	
		gemcitabine)	46% (D5PS),	87% (D5PS),	
			62% (CT)	91% (CT)	
Markova,	69 advanced HL	4 (eBEACOPP)	4-year PFS:	4-year PFS:	
2012 (14)	patients		78%	96%	
Biggi,	260 advanced HL	2 (ABVD)	3-year FFS:	3-year FFS:	
2013 (6)	patients		28%	95%	
Filippi,	80 limited HL	2 (ABVD)	3-year PFS:	3-year PFS:	
2013 (16)	patients		100%*	97%*	
Gallamini,	207 advanced HL	2 (ABVD)	3-year PFS:	3-year PFS:	
2014 (7)	patients		28%	95%	
Hutchings,	126 HL patients	1-2 (ABVD)	2-year PFS:	2-year PFS:	
2014 (12)	(68 limited,		38.5% (PET-1),	98.3% (PET-1),	
	58 advanced)		23.1% (PET-2)	90.2% (PET-2)	
Oki,	229 HL patients	2-3 (ABVD)	3-year PFS:	3-year PFS:	
2014 (19)	(138 limited,		76.9%	95.9% (limited),	
	91 advanced)		(limited),	83.3% (limited,	
			20.0% (limited,	bulky), 71.0%	
			bulky), 44.4%	(advanced)	
			(advanced)		
Rossi,	59 HL patients	2 (anthracycline-	4-year PFS:	4-year PFS:	
2014 (50)	(22 limited,	based	45%	81%	
	37 advanced)	chemotherapy)			

Table 1: Overview of studies investigating the predictive ability of interim PET imaging in HL

* - Non-significant

Study	Patient	Methodology	Results	
-	Population		PET+	PET-
Gallamini,	165 HL	PET-2 (ABVD);	2-year	2-year
2011 (51)	patients	PET- completed 6 more cycles;	FFS:	FFS:
	(78 limited,	PET+ escalated to 4 cycles of	65%	92%
	87 advanced)	eBEACOPP, 4 cycles BEACOPP		
Raemaekers,	1,137 early	PET-2 (ABVD);	N/A	N/A
2014 (26)	HL patients	PET- completed 2 more cycles if		
	(444	favorable, 4 more cycles if unfavorable;		
	favorable, 693	PET+ escalated to 2 cycles eBEACOPP,		
	unfavorable)	RT		
Casasnovas,	782 advanced/	PET-2 (BEACOPP);	2-year	2-year
2015 (23)	bulky HL	PET- de-escalated to 4 cycles ABVD;	PFS:	PFS:
~ /	patients	PET+ completed 4 more cycles;	72.9%	92.8%
	1	Controls completed 6 cycles BEACOPP		
Ganesan,	50 advanced/	PET-2 (ABVD);	2-year	2-year
2015 (22)	bulky HL	PET- completed 4 more cycles;	EFS:	EFS:
~ /	patients	PET+ escalated to 4 cycles BEACOPP	50%	82%
Radford,	602 limited	PET-3 (ABVD);	PFS:	PFS:
2015 (25)	HL patients	PET- underwent RT or no therapy;	87.6%	92.3%
~ /	1	PET+ completed 1 more cycle or RT		(RT),
				88.6%
				(no RT)
Straus,	164 limited	PET-2 (ABVD);	3-year	3-year
2015 (52)	HL patients	PET- completed 2 more cycles;	PFS:	PFS:
× ,	1	PET+ escalated to 2 cycles BEACOPP,	66%	92%
		RT		
Press,	358 advanced	PET-2 (ABVD);	2-year	2-year
2016 (24)	HL patients	PET- completed 2 more cycles;	PFS:	PFS:
~ /	1	PET+ escalated to 6 cycles BEACOPP	64%	82%
Zinzani,	519 advanced	PET-2 (ABVD);	2-year	2-year
2016 (53)	HL patients	PET- completed 4 more cycles;	PFS:	PFS:
~ /	· ·	PET+ escalated to salvage therapy, ASCT	76%	81%

Table 2: Overview of studies investigating response-adapted therapy in HL

Study	Patient Population	Cycles Completed	Results	
-	-	Prior to Imaging	PET+	PET-
Lin, 2007 (54)	92 DLBCL patients (11 limited, 81 advanced)	2 (CHOP, R- CHOP, ACVBP, R-ACVBP)	2-year EFS: 51%	2-year EFS: 79%
Casasnovas, 2011 (55)	102 NHL patients	2-4 (R-ACVBP, R- CHOP)	2-year PFS: 73% (IHP), 79% (D5PS)	2-year PFS: 77% (IHP), 88% (D5PS)
Cashen, 2011 (56)	50 advanced DLBCL patients	2 (R-CHOP)	2-year EFS: 63%	2-year EFS: 85%
Yang, 2011 (57)	161 DLBCL patients(94 limited,67 advanced)	3-4 (R-CHOP)	3-year PFS: 52.5%	3-year PFS: 88.3%
Yoo, 2011 (28)	155 DLBCL patients (68 limited, 87 advanced)	2-4 (R-CHOP)	3-year PFS: 66%*	3-year PFS: 84%*
Dupuis, 2012 (<i>33</i>)	121 FL patients	4 (R-CHOP)	2-year PFS: 61%	2-year PFS: 86%
Pregno, 2012 (29)	88 DLBCL patients (29 limited, 59 advanced)	2-4 (R-CHOP)	2-year PFS: 72%*	2-year PFS: 85%*
Safar, 2012 (58)	112 DLBCL patients(21 limited,91 advanced)	2 (R-CHOP, R- ACVBP)	3-year PFS: 47%	3-year PFS: 84%
Itti, 2013 (59)	114 DLBCL patients	2 (rituximab)	3-year PFS: 59%	3-year PFS: 81%
Carr, 2014 (60)	61 DLBCL patients (24 limited, 37 advanced)	2-3 (R-CHOP)	2-year EFS: 58%; 2-year OS: 72%	2-year EFS: 90%; 2-year OS: 93%
Khong, 2014 (<i>31</i>)	24 patients NK/T-cell lymphoma patients	2 -3 (SMILE)	2-year PFS: 17%; 2-year OS: 17%	2-year PFS: 62%; 2-year OS: 81%
Nols, 2014 (<i>61</i>)	73 DLBCL patients (23 limited, 50 advanced)	3-4 (R-CHOP, ACVBP)	PFS: 47% (D5PS)	PFS: 84% (D5PS)
Huang, 2015 (<i>30</i>)	32 DLBCL patients(9 limited,23 advanced)	2 (R-CHOP)	2-year PFS: 82%*	2-year PFS: 88%*
Fukumoto, 2015 (<i>32</i>)	79 NK/T-cell lymphoma patients	2-4	5-year PFS: 9.2%	5-year PFS: 66%
Mamot, 2015 (8)	138 DLBCL patients (64 limited, 74 advanced)	2 (R-CHOP)	2-year EFS: 48%; 2-year OS: 88%*	2-year EFS: 74%; 2-year OS: 91%*

Table 3: Overview of studies investigating the predictive ability of interim PET imaging in NHL

* - Non-significant

Study	Patient Population	Methodology	Results	
			PET+	PET-
Moskowitz, 2006 (62)	87 bulky/advanced DLBCL	PET-4 (R-CHOP); PET- and PET+/biopsy- completed 3 cycles ICE;	EFS: 87%*	EFS: 91%*
		PET+/biopsy+ completed 3 cycles ICE, high-dose chemotherapy, ASCT		
Kasamon,	59 patients (56	PET-2 or PET-3;	2-year	2-year
2009 (63)	DLBCL, 10 primary mediastinal large B- cell lymphoma, 2 FL, 1 peripheral T-cell; 20 limited, 39 advanced)	PET- completed standard therapy; PET+ escalated to salvage chemotherapy, ASCT	EFS: 67%	EFS: 89%
Moskowitz,	98 DLBCL patients	PET-4 (R-CHOP);	PFS:	PFS:
2010 (64)	(15 limited/bulky, 83	PET- and PET+/biopsy-	60%	86%
	advanced)	completed 3 cycles ICE;	(biopsy+),	
		PET+/biopsy+ completed 3 cycles	79%	
		ICE, high-dose chemotherapy, ASCT	(biopsy-)	
Swinnen,	78 bulky/advanced	PET-3 or PET-4 (R-CHOP);	2-year	2-year
2012 (65)	DLBCL patients	PET- completed 2 more cycles; PET+ escalated to 4 cycles R-ICE	PFS: 45%	PFS: 77%
Sehn,	155 DLBCL patients	PET-4 (R-CHOP);	4-year	4-year
2014 (66)	(50 limited, 105	PET- completed 2 more cycles;	PFS:	PFS:
	advanced)	PET+ escalated to 4 cycles R-ICE	59%;	91%;
			4-year	4-year
			OS: 73%	OS: 96%
Swinnen,	80 DLBCL patients	PET-3 or PET-4 (R-CHOP);	2-year	2-year
2015 (67)	(8 limited,	PET- completed 2 more cycles;	PFS:	PFS:
	72 advanced)	PET+ escalated to 4 cycles R-ICE	42%;	76%;
			3-year	3-year
			OS:	OS:
			69%	93%

Table 4: Overview of studies investigating response-adapted therapy in NHL

* - Non-significant

Study	Patient	Treatment Regimen	Results	
-	Population	_	PET+	PET-
Spaepen,	60 HL patients	Stanford V,	2-year PFS:	2-year PFS:
2001 (68)	(25 limited,	MOPP/ABV	0%	91%
	35 advanced)			
Weihrauch,	28 HL patients	Non-uniform	1-year DFS:	1-year DFS:
2001 (69)	(10 limited, 18		40%	95%
	advanced/relapsed)			
Kobe,	817	6-8 cycles	2-year PFS:	2-year PFS:
2008 (70)	bulky/advanced	(BEACOPP)	86%	96%
	HL patients			
Barnes,	96 limited HL	4 cycles (ABVD)	4-year PFS:	4-year PFS:
2011 (15)	patients		54%	94%
Kobe,	739 advanced HL	6-8 cycles	4-year PFS:	4-year PFS:
2014 (21)	patients	(BEACOPP)	86.1%	91.5%

Table 5: Overview of studies investigating the predictive ability of end-of-treatment PET imaging in HL

Study	Patient Population	Treatment Regimen	Results	
			PET+	PET-
Bishu, 2007 (71)	31 FL patients	Non-uniform	Median PFS: 5.8 months	Median PFS: 29.5 months
Zinzani, 2007 (72)	45 FL patients	6 cycles (R-FM, R- CHOP)	2-year PFS: 20%	2-year PFS: 90%
Itti, 2009 (73)	80 DLBCL patients (10 limited, 70 advanced)	4 cycles (CHOP, R- CHOP, ABVBP/ACE, R- ACVBP)	2-year EFS: 25%	2-year EFS: 82%
Le Dortz, 2010 (74)	45 FL patients	6 cycles (R-CHOP)	Median PFS: 17.2 months	Median PFS: 48.0 months
Trotman, 2011 (9)	122 FL patients (14 limited, 108 advanced)	6 cycles (R-CHOP), 8 cycles (R-CVP)	42-month PFS: 32.9%	42-months PFS: 70.7%
Dupuis, 2012 (<i>33</i>)	121 FL patients	6 cycles (R-CHOP)	2-year PFS: 51%	2-year PFS: 87%
Pregno, 2012 (29)	88 DLBCL patients(29 limited,59 advanced)	2-4 cycles (R-CHOP)	2-year PFS: 64%	2-year PFS: 83%
Mato, 2012 (75)	148 mantle cell lymphoma patients	R-HyperCVAD, R- araC/methotrexate	Median PFS: 11.1 months; Median OS: 56.9 months	Median PFS: Not reached; Median OS: Not reached
Zinzani, 2013 (76)	142 intermediate- high risk FL patients	6 cycles (R-FM)	5-year PFS: 42%	5-year PFS: 76%
Khong, 2014 (<i>31</i>)	24 NK/T-cell lymphoma patients	6 cycles (SMILE)	2-year PFS: 0%; 2-year OS: 0%	2-year PFS: 68%; 2-year OS: 91%
Lu, 2014 (<i>39</i>)	47 indolent FL patients	6 cycles (R-CHOP)	Median OS: 45.0 months	Median OS: 95.2 months
Luminari, 2014 (77)	202 FL patients	8 cycles (R-CVP), 6 cycles (R-CHOP, R-FM)	3-year PFS: 35%	3-year PFS: 66%
Martelli, 2014 (78)	115 PMLBCL patients	Rituximab, anthracycline	5-year PFS: 68%; 5-year OS: 83%	5-year PFS: 99%; 5-year OS: 100%
Tychyj- Pinel, 2014 (79)	119 FL patients	6 cycles (R-CHOP), 8 cycles (R-CVP)	42-month PFS: 25.0%	42-month PFS: 61.4%
Priel, 2015 (40)	33 Burkitt's lymphoma patients	6 cycles (GMALL B- ALL/NHL 2002 protocol)	3-year OS: 30%	3-year OS: 90%

Table 6: Overview of studies investigating the predictive ability of end-of-treatment PET imaging in NHL

Study	Patient	PET Acquisition	Results		
-	Population		PET+	PET-	
Schot, 2006 (46)	39 patients (11 HL, 28 NHL)	Before second-line chemotherapy, 2 cycles into treatment, and before ASCT	2-year PFS: 27% (PET-2), 18% (PET-3)	2-year PFS: 71% (PET-2), 60% (PET-3)	
Svoboda, 2006 (80)	50 patients (19 HL, 31 NHL)	After 2 cycles of salvage chemotherapy and before ASCT	Median PFS: 5 months	Median PFS: 19 months	
Filmont, 2007 (47)	60 patients (10 HL, 50 NHL)	After consolidative chemotherapy and before ASCT	1-year EFS: 43% (pre- ASCT), 25% (post-ASCT)	1-year EFS: 80% (pre- ASCT), 81% (post-ASCT)	
Jabbour, 2007 (81)	211 HL patients	After high-dose chemotherapy and before ASCT	3-year PFS: 23%; 3-year OS: 58%	3-year PFS: 69%; 3-year OS: 87%	
Crocchiolo, 2008 (82)	53 patients (14 HL, 39 NHL)	Before ASCT	3-year PFS: 55%; 5-year OS: 55%	3-year PFS: 79%; 5-year OS: 90%	
Dickinson, 2010 (83)	39 DLBCL patients	Before ASCT	3-year PFS: 35%	3-year PFS: 81%	
Moskowitz, 2010 (84)	153 HL patients	After ICE-based salvage chemotherapy and high-dose chemotherapy, and before/after ASCT	5-year EFS: 31%	5-year EFS: 75%	
Qiao, 2010 (48)	31 NHL patients	Before and after ASCT	1-year PFS: 28.6% (pre- ASCT), 23.1% (post- ASCT)	1-year PFS: 88.2% (pre- ASCT), 88.9% (post- ASCT)	
Mocikova, 2011 (85)	76 HL patients	After salvage chemotherapy and before ASCT	2-year PFS: 36.1%; 2-year OS: 61.4%	2-year PFS: 72.7%; 2-year OS: 90.3%	
Moskowitz, 2012 (86)	97 HL patients	After salvage chemotherapy	EFS: 28.6%	EFS: >80%	
Cohen, 2013 (87)	29 mantle cell lymphoma patients	Before ASCT	2-year PFS: 64%; 2-year OS: 60%	2-year PFS: 87%; 2-year OS: 100%	

Table 7: Overview of studies investigating the predictive ability of pre-transplant PET imaging

SUPPLEMENTALS

CASE EXAMPLES

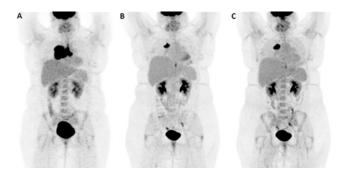

Supplemental Figure 1: 30-year-old woman with classical HL. A, MIP image from initial FDG PET/CT study shows hypermetabolic mediastinal lymphadenopathy. B, Interim FDG PET/CT study acquired after 4 cycles of ABVD chemotherapy shows interval improvement, but with persistent intense hypermetabolism within the dominant nodal lesion in the right anterior mediastinum. D5PS score of 5 was assigned, suggesting persistent active disease. Decision was made to continue with ABVD given suggestion of responding disease. C. FDG PET/CT study acquired at completion of ABVD chemotherapy shows interval increase in size and metabolic activity of the dominant right anterior mediastinal nodal lesion. D5PS score of 5 was again assigned. Subsequent biopsy of this mass confirmed persistent active lymphoma, resulting in conversion to second-line therapy.

Sample Standardized Report for Case in Figure 2:

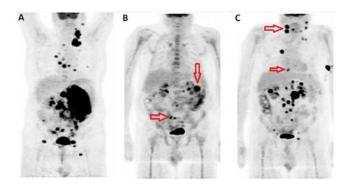

CLINICAL HISTORY: 30-year-old woman with classical HL, after 4 cycles of ABVD chemotherapy, referred for evaluation of response to therapy.

COMPARISON: FDG PET/CT on [].

TECHNIQUE: [] MBq ([] mCi) of FDG was administered intravenously following a 6-hour fast. Prior to injection, the blood glucose level was [] mmol/L. After an uptake time of [] minutes, low mA non-contrast CT and co-registered emission PET images were acquired from the base of the brain to the proximal thighs.

FINDINGS: HEAD AND NECK: []

CHEST: Decreased size and FDG uptake of previously noted large anterior mediastinal mass.

ABDOMEN/PELVIS: []

MUSCULOSKELETAL: []

INDEX LESIONS:

1. Dominant mediastinal mass, CT image [], 2.8 x 3.7 cm, SUVmax 10.9 (previously CT image [],4.7 x 6.8 cm, SUVmax 12.8).

Deauville 5 Point Scale: 5.

IMPRESSION:

1. Decrease in metabolic activity and size of a mediastinal mass is consistent with a partial metabolic response.

Supplemental Figure 2: 66-year-old man with DLBCL. A, Initial FDG PET/CT study showed extensive hypermetabolic lymphadenopathy in addition to a bulky hypermetabolic extra-nodal mass surrounding the left kidney. B, Interim FDG PET/CT study acquired after 2 cycles of R-CHOP chemotherapy showed all lesions to have decreased in size and metabolic activity, but with several persistent intensely FDG-avid lesions (e.g., left pararenal mass and lower retroperitoneal nodes as highlighted by arrows). These residual lesions showed FDG uptake which was moderately to markedly greater than liver activity (D5PS score of 4-5), but less intense than baseline activity level. Per Lugano response criteria, at the time of interim scan this suggests responding disease (D5PS score 4 or 5 with reduced uptake compared to baseline and no new or progressive lesions). R-CHOP chemotherapy was continued. C. Subsequent FDG PET/CT study acquired at completion of R-CHOP chemotherapy showed mixed changes: some of the previous FDG-avid lesions showed interval improvement or resolution, but there were multiple new and/or progressive FDG-avid nodal lesions elsewhere when compared with the interim scan. Of note, some of the FDG-avid nodal lesions on this study (highlighted by arrows) were new when compared the baseline study. Based on Lugano response criteria, category of progressive disease was assigned given D5PS score of 5 including new FDG-avid lesions when compared with the baseline study.

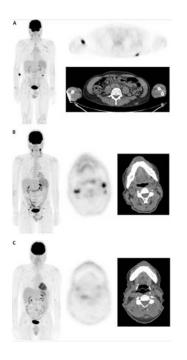

Supplemental Figure 3: 66-year-old man with DLBCL. A, Initial FDG PET/CT study showed hypermetabolic subcutaneous soft tissue masses at several sites (selected axial images highlight lesions along right forearm and left flank) and multifocal hypermetabolic lymphadenopathy. B, Interim FDG PET/CT study acquired after 3 cycles of R-CHOP showed mixed changes: all subcutaneous lesions showed metabolic resolution, while lymphadenopathy showed generalized progression at most sites (selected axial images highlight cervical nodal lesions). Based on metabolic progression of nodal lesions, D5PS score of 5 was assigned. This triggered biopsy of a cervical node, which confirmed active lymphoma, resulting in conversion to second-line chemotherapy. C. Subsequent FDG PET/CT study acquired at completion of second-line (R-ICE) chemotherapy showed complete metabolic treatment response. All nodal lesions showed marked interval decrease in size and metabolic activity, with small residual nodal lesions showing only minimal FDG uptake less intense than the mediastinal blood pool (D5PS score of 2). Based on Lugano response criteria, category of complete response was assigned.

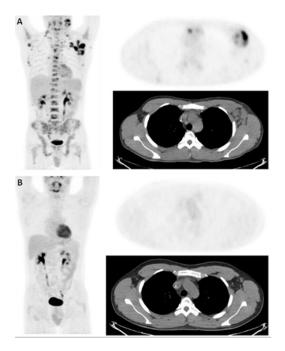

Supplemental Figure 4: 25-year-old man with classical HL. A, Initial FDG PET/CT study showed multifocal lymphadenopathy above and below the diaphragm and multifocal bone marrow involvement (MIP and selected axial images highlighting axillary lymphadenopathy and marrow-based lesion in manubrium). B, Interim FDG PET/CT study acquired after 2 cycles of ABVD chemotherapy showed complete metabolic resolution of all previous nodal and bone marrow lesions. D5PS score of 1 was assigned, indicating complete metabolic response.

Supplemental Table 1: Tumor response classifications of the Deauville 5-point scale (D5PS) criteria

Classification	Criteria
1	No uptake above background activity
2	Uptake equal to or lower than mediastinal blood pool activity
3	Uptake between mediastinal blood pool and liver activity
4	Uptake moderately higher than liver activity
5	Uptake markedly higher than liver activity

TREATMENT REGIMENT ABBREVIATIONS

ABVD: Adriamycin, bleomycin, vinblastine, dacarbazine

BEACOPP: Bleomycin, etoposide, Adriamycin, cyclophosphamide, oncovin, procarbazine, prednisone

GMAL B-ALL/NHL 2002 protocol: rituximab, high-dose methotrexate, high-dose cytosine arabinoside, cyclophosphamide, etoposide, ifosphamide, corticosteroids, triple intrathecal therapy

MOPP/ABV: Mechlorethamine, oncovin, procarbazine, prednisone, adriamycin, bleomycin, vinblastine

R-ACVBP: Rituximab, Adriamycin, cyclophosphamide, vindesine, bleomycin, prednisone

R-CHOP: Rituximab, cyclophosphamide, oncovin, prednisone

R-CVP: Rituximab, cyclophosphamide, vincristine, prednisone

R-HyperCVAD: rituximab, cyclophosphamide, doxorubicin, vincristine, dexamethasone alternating with cytarabine, methotrexate

R-ICE: Rituximab, ifosfamide, carboplatin, etoposide

SMILE: Dexamethasone, methotrexate, ifosfamide, L-asparaginase, etoposide R-FM: rituximab, fludarabine, mitoxantrone