
Early Determination of Prognosis by Interim 3'-Deoxy-3'-¹⁸F-Fluorothymidine PET in Patients with Non-Hodgkin Lymphoma

Hyewon Lee*¹, Seok-ki Kim*², Yong-il Kim³, Tae Sung Kim², Se Hun Kang⁴, Weon Seo Park⁵, Tak Yun¹, and Hyeon-Seok Eom¹

¹Hematology-Oncology Clinic, National Cancer Center, Goyang, South Korea; ²Department of Nuclear Medicine, National Cancer Center, Goyang, South Korea; ³Department of Nuclear Medicine, Seoul National University, Seoul, South Korea; ⁴Molecular Imaging and Therapy Branch, National Cancer Center, Goyang, South Korea; and ⁵Department of Pathology, National Cancer Center, Goyang, South Korea

PET is a potentially useful modality for response analysis and prognosis prediction in patients with high-grade non-Hodgkin lymphoma (NHL). The thymidine analog 3'-deoxy-3'-¹⁸F-fluorothymidine (¹⁸F-FLT) was recently introduced as a new tracer. ¹⁸F-FLT uptake correlates with tumor cell proliferation and is suggested to reflect early response to treatment. We performed a prospective study to evaluate the prognostic value of early interim ¹⁸F-FLT PET in patients with NHL. **Methods:** Patients with untreated NHL were enrolled between 2005 and 2007. Among them, 61 pairs of ¹⁸F-FLT PET images were obtained at baseline (pre), after 1 cycle of chemotherapy (interim), and at the end of all scheduled first-line chemotherapy (final). All ¹⁸F-FLT PET scans were interpreted by quantitative methods (maximum standardized uptake value [SUVmax] and mean standardized uptake value [SUVmean]). Receiver-operating-characteristic curve analysis was performed to define ¹⁸F-FLT PET positivity using a cutoff value predicting disease progression, relapse, or death. Survival outcome was measured by progression-free survival (PFS) and overall survival (OS) rates. **Results:** Receiver-operating-characteristic curve analysis of SUVmax for prediction of disease progression and death showed the highest area under the curve (AUC) in interim ¹⁸F-FLT PET scans (AUC of 0.841 for PFS and 0.834 for OS, with a cutoff of 1.86; $P < 0.001$), compared with pre and final ¹⁸F-FLT PET scans. The SUVmean in interim ¹⁸F-FLT PET scans also showed better prediction (AUC of 0.842 for PFS and 0.824 for OS, with a cutoff value of 1.65; $P < 0.001$) than pre and final ¹⁸F-FLT PET scans. Patients with an interim ¹⁸F-FLT PET SUVmax more than 1.86, who were defined as the interim PET-positive group, were associated with worse 5-y PFS and OS rates than the interim PET-negative group (for PFS: 52.0% vs. 80.7%, respectively, and $P < 0.001$; for OS: 56.2% vs. 81.4%, respectively, and $P < 0.001$). By multivariable analysis, the prognostic value of interim ¹⁸F-FLT PET positivity by SUVmax remained significant after adjustment with other prognostic factors (for PFS: hazard ratio, 7.82, 95% confidence interval, 1.65–36.96, and $P = 0.009$; for OS: hazard ratio, 5.55, 95% confidence interval, 1.47–33.77, and $P = 0.014$). **Conclusion:** In patients with aggressive NHL, early interim ¹⁸F-FLT PET is a significant predictor of PFS

and OS. Early ¹⁸F-FLT PET imaging also has a potential to identify patients with delayed response and nonfavorable prognosis despite achieving a clinical complete response.

Key Words: positron emission tomography (PET); ¹⁸F-FLT; non-Hodgkin lymphoma (NHL); standardized uptake value; prognosis

J Nucl Med 2014; 55:216–222

DOI: 10.2967/jnumed.113.124172

PET with ¹⁸F-FDG has been widely used for staging and monitoring of malignant lymphoma (1,2). This technique is based on the principle that tumor cells are associated with increased glucose metabolism, compared with normal cells, and this modality is highly sensitive for detecting various tumor cells (3–5). The International Working Group response criteria for malignant lymphoma, which were previously based on CT data (6), were revised in 2007 to reflect the widespread use of ¹⁸F-FDG PET in response assessment (7).

Achievement of complete remission after first-line treatment is an important prognostic factor in patients with malignant lymphoma (8). However, a final response analysis performed after completion of all scheduled treatment does not modify the therapeutic strategy for high-risk patients based on their response to chemotherapy. The prognostic value of interim ¹⁸F-FDG PET has been investigated in patients with various types of malignant lymphoma (9–11), and recently the use of interim ¹⁸F-FDG PET after 2 cycles of rituximab-containing chemoimmunotherapy has been validated as a prognostic tool in patients with diffuse large B-cell lymphoma (DLBL) (12). However, some limitations of the technique, including nonspecific tracer uptake and certain difficulties with data interpretation, have emerged (13).

To improve the utility of early PET assessment, a new PET tracer, the thymidine analog 3'-deoxy-3'-¹⁸F-fluorothymidine (¹⁸F-FLT), has been introduced (14). The kinetics of ¹⁸F-FLT uptake in vivo reflect the level of thymidine kinase 1 activity and are thus highly associated with tumor cell proliferation (15). Previous data suggested the possibility of noninvasive tumor grading and early response assessments in patients with malignant diseases (16–21). The results suggested that ¹⁸F-FLT PET might predict outcomes more precisely than conventional methods in patients with non-Hodgkin lymphoma (NHL).

Received Apr. 1, 2013; revision accepted Aug. 16, 2013.

For correspondence or reprints contact: Hyeon-Seok Eom, Hematology-Oncology Clinic, Center for Specific Organs Cancer, Research Institute and Hospital, National Cancer Center, Korea, 323 Ilsan-ro, Ilsandong-gu, Goyang, Gyeonggi 410-769, Republic of Korea.

E-mail: hseom@ncc.re.kr

*Contributed equally to this work.

Published online Jan. 16, 2014.

COPYRIGHT © 2014 by the Society of Nuclear Medicine and Molecular Imaging, Inc.

Therefore, we performed the present prospective study to evaluate the prognostic value of response analysis using ^{18}F -FLT PET, particularly early interim ^{18}F -FLT PET after 1 cycle of chemotherapy, in patients with NHL.

MATERIALS AND METHODS

Study Design and Population

Between 2005 and 2007, previously untreated patients with histologically proven NHL were prospectively enrolled in the present study at the National Cancer Center, Goyang, Korea. The study was designed to evaluate the prognostic value of interim response assessment using ^{18}F -FLT PET after 1 cycle of chemotherapy in terms of disease progression and survival. Patients with disease of any stage, who were older than 18 y, of adequate performance status (Eastern Cooperative Oncology Group ≤ 3), and with adequate organ functions (serum creatinine ≤ 1.5 mg/dL, total bilirubin ≤ 1.2 mg/dL, liver enzymes ≤ 2 times the upper normal limit, and cardiac ejection fraction $\geq 45\%$) were included. Patients who had primary central nervous system lymphoma, secondary lymphoma after prior chemotherapy or radiotherapy, transformed lymphoma from another lymphoma subtype, or posttransplant lymphoproliferative disorder were excluded. Before chemotherapy, patients underwent baseline evaluation, including a physical examination, a blood test battery, bone marrow analysis, and imaging (CT and ^{18}F -FDG PET scanning). An International Prognostic Index (IPI) value was calculated for all patients.

The objective of the present study was to evaluate the prognostic value of positive interim ^{18}F -FLT PET results in terms of the outcomes of NHL. Clinical outcomes were defined as the 5-y progression-free survival (PFS) and overall survival (OS) rates. The study was approved by the Institutional Review Board of the National Cancer Center, Goyang, Korea, and all subjects provided written informed consent.

Treatment and response assessment were conducted as described below. All patients were treated with chemotherapy according to the pathologic diagnosis, age, performance status, and IPI score. Irradiation was sometimes used as adjuvant therapy after complete remission (CR) was achieved (in detail, early-stage DLBL who received 4 cycles of rituximab, cyclophosphamide, doxorubicin, vincristine, and prednisolone (R-CHOP) chemotherapy or bulky disease at diagnosis). The study protocol required an ^{18}F -FLT PET scan at baseline (pre ^{18}F -FLT PET), 3 wk after the first chemotherapy administration (interim ^{18}F -FLT PET), and at the end of all planned induction therapy (final ^{18}F -FLT PET). If indicated, postremission treatments including irradiation or high-dose chemotherapy with autologous stem cell transplantation were allowed after the final ^{18}F -FLT PET scan was obtained. Patients were monitored regularly during the follow-up period using reference imaging studies such as CT and ^{18}F -FDG PET scanning every 3 mo for 2 y and thereafter every 6 mo for 3 y.

^{18}F -FLT PET Imaging and Analysis

^{18}F -FLT was synthesized as described previously (22). Patients were injected with approximately 370 MBq of ^{18}F -FLT (mean, 380.1; range, 326–444 MBq) without fasting before injection. All ^{18}F -FLT PET images were obtained according to the PET/CT protocol approximately 60 min after injection (mean, 61 min; range, 53–69 min). Imaging was performed from the skull base to the proximal (Discovery LS PET/CT scanner; GE Healthcare). All images were calibrated with respect to the injected dose and patient weight. Noncontrast CT covering the region from the skull base to the upper thigh area was conducted during shallow breathing using a low-dose CT protocol for the attenuation map (90 mA, 140 kVp, 4.25-mm section width). Emission scans were obtained 60 min after intravenous administration of ^{18}F -FLT, and the section width was 4.25 mm. The acquisition time was 5 min per bed

position, and each image was reconstructed using ordered-subsets expectation maximization. The resolution of PET images from our scanner was 7–8 mm (full width at half maximum). We prepared ^{18}F -FLT sufficiently often to ensure that no treatment schedule was delayed by more than 1 wk.

All ^{18}F -FLT PET/CT images were reviewed using a dedicated workstation and software (AW; GE Healthcare), and uptake of ^{18}F -FLT was assessed quantitatively. All ^{18}F -FLT PET/CT scans were evaluated by 3 nuclear medicine physicians masked to clinical data and the results of other imaging studies. For semiquantitative analysis of tracer uptake, a region of interest was manually placed around the most prominent lesion (the lesion including the voxel with the highest ^{18}F -FDG uptake), and a standardized uptake value was measured using the following equation to identify maximum standardized uptake value (SUVmax) and mean standardized uptake value (SUVmean): standardized uptake value (SUV) = $100 \times (\text{tissue radioactivity [Bq]}/\text{tissue weight [g]})/(\text{total injected activity [Bq]}/\text{body weight [g]})$. SUVmax was defined as the most prominent SUV visible in the scanned body, and SUVmean was defined as the average of the SUVs in the most prominent lesion with the circular region of interest of 10 mm in diameter. Agreement was reached for discordant cases of ^{18}F -FLT PET/CT scans after the primary evaluation.

Statistical Analysis

To evaluate the prognostic value of ^{18}F -FLT PET response analysis, we first calculated the cutoff level of residual ^{18}F -FLT uptake that predicted relapse or disease progression of NHL using receiver-operating-characteristic curve analysis. SUVmax and SUVmean were measured on both the interim and the final ^{18}F -FLT PET scans, and the area under the curve (AUC) values of each modality were compared to identify the levels that afforded the most precise predictions. ^{18}F -FLT PET positivity was defined when the SUV uptake was higher than the calculated cutoff level.

The prognostic value of a positive ^{18}F -FLT PET result was validated using the Kaplan–Meier method with the log-rank test. Survival outcomes were 5-y PFS and OS. PFS was defined as the interval from study enrollment to the date of death, relapse, or disease progression. OS was the time from enrollment to all-cause death. Cox's proportional hazards model was used in multivariate analysis. All tests were 2-sided, and the significance level was set at 0.05. All statistical analyses were performed using SPSS 14.0 (SPSS Inc.).

RESULTS

Patient Characteristics and Outcomes

Informed consent was obtained from 75 newly diagnosed NHL cases during the study period. After enrollment, pre ^{18}F -FLT PET could not be performed in 2 patients because of consent withdrawal by one patient and a technical problem with the other. The mean time difference between the date of consent and the pre ^{18}F -FLT PET was 1.79 d (range, 0–10 d). Of the 73 (97.3%) patients who underwent pre ^{18}F -FLT PET scans at diagnosis, 67 (89.3%) interim ^{18}F -FLT PET scans were subsequently obtained after 1 cycle of chemotherapy. At the end of first-line chemotherapy, all 3 paired ^{18}F -FLT PET scans, including final ^{18}F -FLT PET scans, were available for 61 (81.3%) patients (Fig. 1).

Data on these 61 patients were used in response analysis, and the patients' characteristics are described in Table 1. The median age of the patients was 57 y (range, 29–80 y). Fifty-six patients (91.8%) had B cell lineage NHL, and 50 (82%) had the DLBL subtype. Fifty-four patients (96.4%) with CD20⁺ lymphoma received a rituximab-containing regimen as induction therapy. The median number of received chemotherapy cycles was 6 (range, 0–8). There were 20

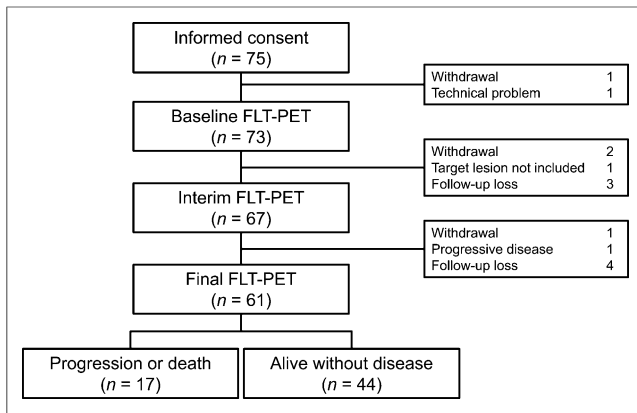

FIGURE 1. Consort diagram and clinical outcome of enrolled patients.

(32.8%) patients with stage III–IV disease, and 13 patients (21.3%) had an IPI score of 3 or more. The final response to first-line induction chemotherapy based on reference methods (conventional CT or ^{18}F -FDG PET) was available in all 61 patients, including 52 CRs (85.3%), 6 partial remissions (9.8%), and 3 progressive diseases (4.9%).

TABLE 1
Characteristics of Analyzed Patients

Demographic	<i>n</i> = 61
Age (y)	
Median	57
Range	29–80
Sex	
Male	36 (59)
Female	25 (41)
Ann Arbor Stage	
I–II	41 (67.2)
III–IV	20 (32.8)
B symptom	7 (11.5)
Extranodal involvement \geq 2	9 (14.8)
Bone marrow involvement	3 (4.9)
Lactate dehydrogenase* (IU/mL)	
Mean	239
Range	122–1,829
IPI	
Low	37 (60.7)
Low-intermediate	11 (18)
High-intermediate	11 (18)
High	2 (3.3)
Ki 67 (%)	
Median	50
Range	5–95
Diagnosis	
DLBL	50 (82)
Mantle cell lymphoma	4 (6.6)
Follicular lymphoma	1 (1.6)
Burkitt lymphoma	1 (1.6)
Extranodal natural killer/T cell lymphoma, nasal type	4 (6.6)
Peripheral T cell lymphoma, NOS	1 (1.6)

*Reference range for lactate dehydrogenase is 101–202 IU/mL. Data in parentheses are percentages.

After a median follow-up duration of 72 mo (range, 7.8–87.6 mo), 9 deaths were observed. All of these patients died of progressive disease. The 5-y PFS and OS rates of all enrolled patients were 71.4% and 77%, respectively.

Response Analysis of ^{18}F -FLT Uptake

At baseline, the mean SUVmax of pre ^{18}F -FLT PET was 8.21 (range, 1.03–26.49), and the SUVmean was 6.71 (range, 0.89–24.81). After 1 cycle of chemotherapy, the mean uptake was reduced to 2.68 of SUVmax (range, 0.46–15.98) and 2.16 of SUVmean (range, 0.38–11.14). Subsequently, the mean SUVmax fell further to 2.05 (range, 0.38–13.98) and SUVmean to 1.64 (range, 0.31–13.01) at the end of treatment of the 61 patients. Representative ^{18}F -FLT PET images are shown in Figure 2.

When baseline ^{18}F -FLT PET scans were compared with ^{18}F -FDG PET scans, discrepancies were observed in 27 lesions, composed of twenty ^{18}F -FLT–negative/ ^{18}F -FDG–positive lesions and seven ^{18}F -FLT–positive/ ^{18}F -FDG–negative lesions. Of the twenty ^{18}F -FLT–negative/ ^{18}F -FDG–positive lesions, 7 were in mediastinal lymph nodes and 8 were caused by pneumonia, liver abscess, arthritis, or benign nodules. All other lesions were determined to be true lesions. Of the seven ^{18}F -FLT–positive/ ^{18}F -FDG–negative lesions, 4 featured irregular spinal uptake. The other ^{18}F -FLT–positive/ ^{18}F -FDG–negative lesions were not determined clinically to be either true or false.

Receiver-operating-characteristic curve analysis was performed to compare the utility of SUVmax and SUVmean detected on each ^{18}F -FLT PET scan in the prediction of disease progression and death. The AUC values of residual SUVs predicting PFS and OS are described in Table 2. The AUCs derived from interim ^{18}F -FLT PET were significantly higher than those at baseline and final ^{18}F -FLT PET scans ($P < 0.05$ for all comparisons). The cutoff levels of residual SUVmax and SUVmean derived from the interim ^{18}F -FLT PET were 1.86 and 1.65, respectively. The sensitivities and specificities of interim ^{18}F -FLT PET positivity in predicting disease progression or death were 88.2% and 70.5% for SUVmax and 85.7% and 66.0% for SUVmean, respectively, using these cutoff levels. In addition, the positive predictive and negative predictive values were 53.6% and 93.9% for SUVmax and 60% and 94.4% for SUVmean, respectively.

The results of interim ^{18}F -FLT PET analysis using SUVmax indicated that 33 (54.1%) patients achieved ^{18}F -FLT PET negativity. At the end of first-line chemotherapy, the number of patients with negative PET results was increased to 42 (68.9%). Among them, 10 (16.4%) were slow responders who once showed positive residual SUVmax in interim ^{18}F -FLT PET and subsequently achieved CR as assessed on the final PET (interim ^{18}F -FLT PET–positive/final ^{18}F -FLT PET–negative).

We also performed additional receiver-operating-characteristic analysis using the differences of SUVs between pre- and post-treatment ^{18}F -FLT PET scans (supplemental data, section 1; supplemental materials are available at <http://jnm.snmjournals.org>). The diagnostic performances of interim Δ SUVmax and Δ SUVmean (the reduction of SUVmax and SUVmean from the baseline values) were better than the values of final Δ SUVmax and Δ SUVmean. The AUCs of interim Δ SUVmax and Δ SUVmean were 0.774 ($P = 0.001$; sensitivity, 82.4%; specificity, 70.5%; positive predictive value, 51.9%; and negative predictive value, 91.2%) and 0.745 ($P = 0.003$; sensitivity, 82.4%; specificity, 70.5%; positive predictive value, 51.9%; and negative predictive value, 91.2%) in the prediction of disease progression or death.

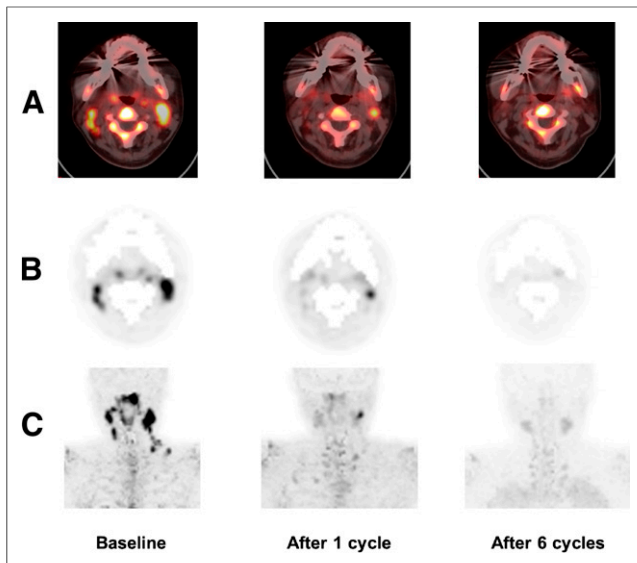

FIGURE 2. Images of representative ^{18}F -FLT PET scans. A 39-y-old woman with DLBL with involvement of multiple cervical lymph nodes (SUVmax, 7.7) achieved CR after induction chemotherapy. However, her interim ^{18}F -FLT PET scan showed residual uptake (SUVmax, 4.6). She experienced relapse 16 mo after induction therapy and subsequently died because of disease progression. Corresponding sections of PET/CT fusion (A), axial (B), and maximum-intensity-projection ^{18}F -FLT PET images (C) at different time points show regression of lymphoma. Non-specific ^{18}F -FLT uptake of bone was subtracted (B and C) to compare the mild residual ^{18}F -FLT uptake after treatment. Subtraction was performed only in this figure.

Survival Outcomes According to ^{18}F -FLT PET–Based Response

Survival outcomes according to the ^{18}F -FLT PET response are shown in Figure 3. Interim ^{18}F -FLT PET positivity as revealed by residual SUVmax higher than the cutoff value was significantly associated with a worse 5-y PFS (51.98% vs. 80.70%, respectively; $P < 0.001$) and 5-y OS rates (56.24% vs. 81.44%, respectively; $P < 0.001$), compared with those of patients with negative interim ^{18}F -FLT PET results. When we performed the same survival analysis using the residual SUVmean, patients with a positive interim ^{18}F -FLT PET result also showed worse 5-y PFS (47.36% vs. 81.06%, respectively; $P < 0.001$) and 5-y OS rates (52.05% vs. 81.70%, respectively; $P < 0.001$) than did those with negative interim ^{18}F -FLT PET. Interestingly, among responders who ultimately showed negative ^{18}F -FLT PET results, slow responders who were interim ^{18}F -FLT PET–positive/final ^{18}F -FLT PET–negative had significantly worse 5-y PFS (56.3% vs. 93.6%, respectively; $P < 0.001$) and OS rates (57.1% vs. 93.8%, respectively; $P < 0.001$) than did early responders with interim ^{18}F -FLT PET–negative/final ^{18}F -FLT PET–negative results (Fig. 4).

TABLE 2

AUC Values of ^{18}F -FLT Uptake for Disease Progression or Death in Patients with NHL

^{18}F -FLT PET	SUVmax		SUVmean	
	PFS	OS	PFS	OS
Pre	0.491	0.546	0.497	0.561
Interim	0.841	0.834	0.842	0.824
Final	0.706	0.669	0.709	0.674

To validate the prognostic value of residual ^{18}F -FLT uptake detected on interim ^{18}F -FLT PET scans, multivariable analysis was performed using factors that could have influenced patient prognosis and previously known prognostic factors (Table 3). A positive interim ^{18}F -FLT PET result by SUVmax (an SUVmax higher than the cutoff of 1.86) remained significant after adjustment for both PFS ($P = 0.009$) and OS ($P = 0.014$). The hazard ratio associated with a positive interim ^{18}F -FLT PET result was 7.82 (95% confidence interval, 1.65–36.96) for disease progression or death (PFS), and the hazard ratio for all-cause death (OS) was 5.55 (95% confidence interval, 1.47–33.77).

DISCUSSION

The purpose of this study was to determine the prognostic value of the ^{18}F -FLT PET response, and particularly that of early interim ^{18}F -FLT PET analysis, in patients with NHL. We found that interim ^{18}F -FLT PET discriminated patients with poor prognosis from others after only 1 cycle of chemotherapy. The 5-y PFS rates according to interim ^{18}F -FLT PET results were 80.7% for PET–negative patients and 51.98% for PET–positive patients when the SUVmax cutoff of 1.86 was used.

Early identification of a high-risk group likely to experience relapse or progression during management of NHL has been studied for decades. Precise discrimination of high-risk patients using interim PET might enable modification of treatment strategies. However, no consensus on interpretation of interim PET data or application of such data in practice has yet been attained. The prognostic value of interim PET in patients with NHL, mainly those with DLBL using ^{18}F -FDG, has been known since the early 2000s (23–25). These studies showed that patients with significant residual ^{18}F -FDG uptake after 2–3 cycles of chemotherapy had 2-y PFS rates of only 0%–30%. However, the widespread use of rituximab in NHL patients is associated with false-positive ^{18}F -FDG PET findings (13,26), suggesting a need for validation of the utility of interim ^{18}F -FDG PET response analysis in the rituximab era. Recently, 2 studies on interim ^{18}F -FDG PET in DLBL patients treated with rituximab-containing regimens were published (12,27). The authors showed that positive interim ^{18}F -FDG PET had prognostic value in predicting PFS in the rituximab era. Casasnovas et al. (27) reported that the 2-y PFS rate was 57% in the PET–positive group using a quantitative method after 2–4 cycles of chemotherapy. Safar et al. (12) reported that the 3-y PFS rate was 47% in patients with positive PET results using visual analysis after 2 cycles of chemotherapy. Thus, the PFS rates of PET–positive groups seem to be higher than those reported in studies conducted before the rituximab era. In addition, false-negative ^{18}F -FDG PET results have been reported in patients with specific tumor types, such as marginal zone lymphoma and peripheral T cell lymphoma, and such results have also been associated with tumor size, location, and presence of underlying diabetes (28).

With the introduction of ^{18}F -FLT, this new tracer has been expected to improve the utility of early PET assessment of patients with malignant lymphoma, compared with ^{18}F -FDG PET. ^{18}F -FLT uptake has been known to correlate well with tumor cell proliferation and early reduction of tumor cells (15,29). We hypothesized that ^{18}F -FLT uptake would reflect early cellular changes after the administration of chemotherapy.

In an effort to improve the utility of early PET assessment, modifications to the interpretation of PET scans have been proposed recently. These modifications include quantitative analyses

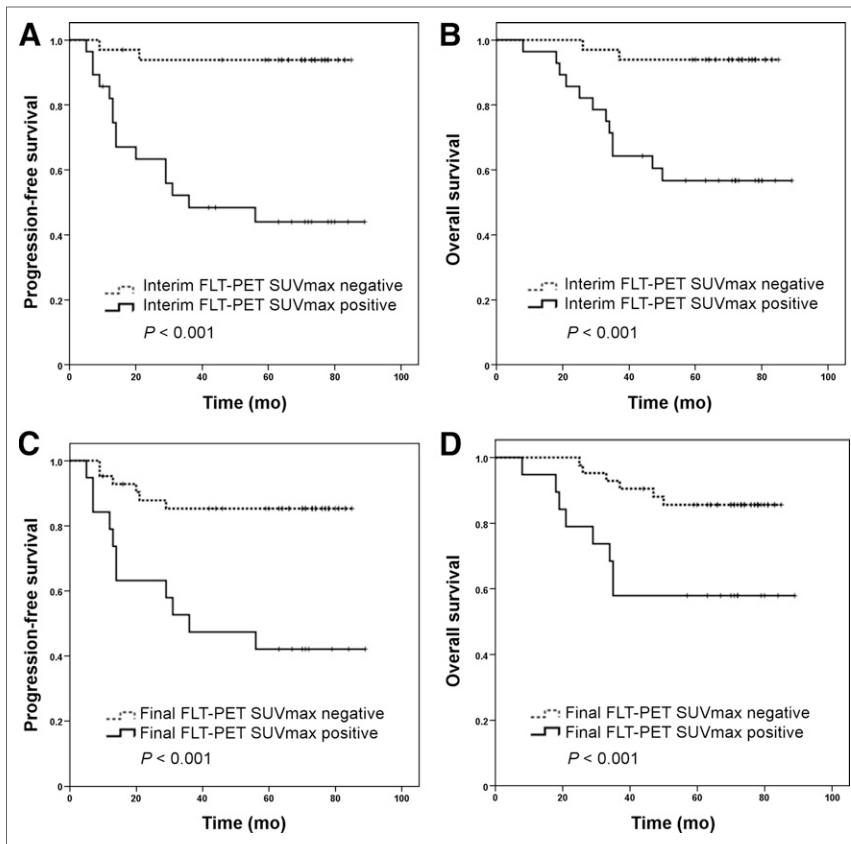

FIGURE 3. Kaplan–Meier estimates of PFS and OS according to interim ^{18}F -FLT PET (A and B) and final ^{18}F -FLT PET (C and D) response analysis using SUVmax cutoff. There were significant differences in PFS and OS between ^{18}F -FLT PET SUVmax–negative versus –positive patients (all $P < 0.001$).

using SUVs instead of dichotomous visual analysis. Casanovas et al. (27) observed a significant association between reduction in the ^{18}F -FDG SUVmax over 2 cycles of chemotherapy and prolonged survival in DLBL patients. Safar et al. (12) also reported that a reduction in SUVmax by more than 66% and negative visual analysis of an interim ^{18}F -FDG PET scan, conducted after 2 cycles of a rituximab-containing regimen for DLBL, were sig-

nificantly associated with prolonged PFS and OS. In our study, we investigated whether the ^{18}F -FLT could provide an improved response analysis in patients with NHL using semiquantitative methods. The residual SUVmax on interim ^{18}F -FLT PET was useful to predict both disease progression and death. The AUC for PFS was 0.841 and that for OS was 0.834, with a cutoff of 1.86.

No standardized guidelines for the interpretation of ^{18}F -FLT PET scans, particularly in terms of interim response analysis, have been established. In the current study, we adopted quantitative methods using SUVmax and SUVmean for ^{18}F -FLT PET interpretation. High residual ^{18}F -FLT uptake (SUVmax and SUVmean) after chemotherapy was significantly associated with disease progression or death. To obtain more objective results, several other methods were introduced into our data analysis, such as the δ values of SUVmax and SUVmean (the differences between the values obtained on pre versus interim and final ^{18}F -FLT PET/CT). Use of δ values reduced the predictability of both PFS and OS, despite of its complexity. We ultimately found that direct measurement of interim SUVmax and SUVmean showed the best results in terms of predicting clinical outcomes.

In this study, we performed interim ^{18}F -FLT PET analysis early, because we hypothesized this modality might capture the sensitivity of tumor cells to chemotherapeutic agents. Similarly, Hermann et al. (29) investigated the early response of ^{18}F -FLT uptake in high-grade NHL, showing that patients with a marked reduction of ^{18}F -FLT uptake within 1 wk after the first dose of chemotherapy subsequently achieved a CR at the end of therapy. In our data, end-of-treatment ^{18}F -FLT PET scans identified more responders who achieved PET CR than did interim ^{18}F -FLT PET scans. Responders identified at the end of treatment consisted of early responders who were PET-negative after only 1 cycle of chemotherapy and slow responders who were interim PET-positive but subsequently achieved PET negativity after repeated chemotherapy cycles. The proportion of slow responders in this study was 16.4%. Unfortunately, these patients exhibited worse clinical outcomes, compared with early responders (5-y OS, 57.1% vs. 93.8%). Evaluating the early response to chemotherapy with ^{18}F -FLT PET scans could identify slow and suboptimal responders with poor prognosis. It also discriminated patients with good prognosis. These results suggest the possibility of personalized treatment based on early response to chemotherapy. The slow responders might be rescued by risk-adapted treatment. However, whether intensified treatment based on early PET

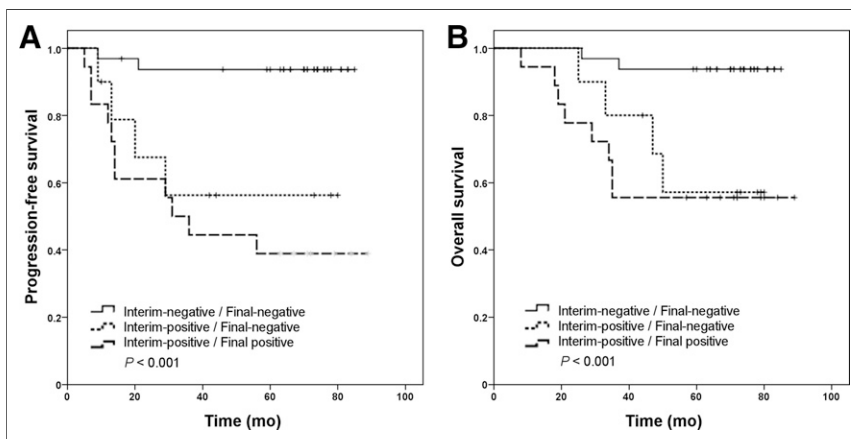

FIGURE 4. Kaplan–Meier estimates of PFS (A) and OS (B) according to type of responses. Patients who achieved PET CR after only 1 cycle of chemotherapy showed better PFS and OS than others ($P < 0.001$). Slow responders who were interim ^{18}F -FLT PET–positive and final ^{18}F -FLT PET–negative were also associated with poor PFS and OS.

TABLE 3
Multivariate Analysis of Interim ¹⁸F-FLT PET/CT Response by SUVmax for Disease Progression and Survival

Variable	PFS			OS		
	Hazard ratio	95% confidence interval	P	Hazard ratio	95% confidence interval	P
Age (y)	1.04	1.00–1.09	0.074	1.03	0.97–1.08	0.343
Sex (female)	2.01	0.55–7.35	0.290	5.34	1.00–28.65	0.051
Ann Arbor Stage (III–IV)	1.86	0.39–8.89	0.435	—	—	—
B symptom (present)	2.65	0.81–8.64	0.107	3.28	0.97–11.04	0.055
Extranodal involvement (≥2 sites)	2.09	0.49–8.96	0.320	—	—	—
Bone marrow involvement (present)	6.70	1.16–38.85	0.034	—	—	—
Interim SUVmax* (positive [†])	7.82	1.65–36.96	0.009	7.05	1.47–33.77	0.014

*¹⁸F-FLT PET/CT after 1 cycle of chemotherapy.

[†]Positive designates higher SUVmax than cutoff level (1.86).

response could prolong survival outcomes has not yet been proven. Moskowitz et al. (30) applied a risk-adapted therapy strategy based on interim ¹⁸F-FDG PET responses; however, they could not validate the benefit of this therapy in patients with DLBL. In the future studies for risk-adapted therapy, we should make an effort to develop more effective treatment regimens than R-CHOP and to refine the PET-based response analysis. False-positive ¹⁸F-FDG PET results are problematic in many cases, and biopsy during active chemotherapy may often be difficult to perform. If interim ¹⁸F-FLT PET could noninvasively discriminate high-risk patients more precisely than ¹⁸F-FDG PET, it might help us provide individualized management to patients with NHL, although future prospective clinical trials are warranted.

It is difficult to assert that ¹⁸F-FLT is better than ¹⁸F-FDG because our study was not originally designed to compare ¹⁸F-FLT PET with ¹⁸F-FDG PET. Previously, a few studies have directly compared ¹⁸F-FDG PET and ¹⁸F-FLT PET scans. Kasper et al. (31) performed ¹⁸F-FDG PET and ¹⁸F-FLT PET scans simultaneously in NHL patients who had residual masses at the end of induction therapy. Nine (18.8%) discrepancies were evident, and ¹⁸F-FDG-positive but ¹⁸F-FLT-negative results seemed to be associated with prolonged OS, compared with ¹⁸F-FDG-positive/¹⁸F-FLT-positive results. However, the scans did not show any additional advantage of ¹⁸F-FLT PET over ¹⁸F-FDG PET alone in predicting survival outcome. In our study, ¹⁸F-FLT PET scans yielded accurate information on some patients with false-positive ¹⁸F-FDG PET lesions. However, it was difficult to define spinal involvement of NHL because of the physiologic uptake of ¹⁸F-FLT. It is necessary to develop conclusive consensus views on response analysis and interpretation of ¹⁸F-FLT PET data obtained from site-specific lesions.

Finally, some limitations of our study should be noted. Most of our patients had the DLBL subtype, and it is uncertain whether interim ¹⁸F-FLT PET analysis would work equally well in patients with T cell or indolent B cell lymphoma, compared with patients with DLBL. When we performed subgroup analysis using DLBL patient data only, the results were similar to those described above, indicating that response analysis based on interim ¹⁸F-FLT PET was feasible (supplemental data, section 2). In addition, we did not conduct histologic confirmation of PET-positive lesions (such confirmation was done in previous studies) (30,31). In practice, it is difficult to perform invasive procedures, such as biopsies, in patients with hematologic malignancies who are on active chemotherapy.

CONCLUSION

In patients with aggressive NHL, early interim ¹⁸F-FLT PET can provide superior prediction of PFS and OS. Early ¹⁸F-FLT PET imaging also has a potential to identify patients with delayed response and nonfavorable prognosis despite achieving a clinical complete response. Because this is the first study to evaluate the prognostic value of interim ¹⁸F-FLT PET, further studies to establish a standard protocol for ¹⁸F-FLT PET and interpretation criteria are needed. In the future, well-designed prospective trials will be required to validate the usefulness of interim ¹⁸F-FLT PET in modifying the treatment strategies in high-risk NHL patients and compare it with ¹⁸F-FDG PET/CT.

DISCLOSURE

The costs of publication of this article were defrayed in part by the payment of page charges. Therefore, and solely to indicate this fact, this article is hereby marked “advertisement” in accordance with 18 USC section 1734. This work was supported by the National Cancer Center grant (NCC-1110190-2, NCC-0510510). No other potential conflict of interest relevant to this article was reported.

REFERENCES

- Juweid ME, Cheson BD. Positron-emission tomography and assessment of cancer therapy. *N Engl J Med*. 2006;354:496–507.
- Juweid ME, Cheson BD. Role of positron emission tomography in lymphoma. *J Clin Oncol*. 2005;23:4577–4580.
- Vansteenkiste JF, Stroobants SG, De Leyn PR, et al. Lymph node staging in non-small-cell lung cancer with FDG-PET scan: a prospective study on 690 lymph node stations from 68 patients. *J Clin Oncol*. 1998;16:2142–2149.
- Hong SP, Hahn JS, Lee JD, Bae SW, Youn MJ. ¹⁸F-fluorodeoxyglucose-positron emission tomography in the staging of malignant lymphoma compared with CT and ⁶⁷Ga scan. *Yonsei Med J*. 2003;44:779–786.
- Crippa F, Agresti R, Seregni E, et al. Prospective evaluation of fluorine-18-FDG PET in presurgical staging of the axilla in breast cancer. *J Nucl Med*. 1998;39:4–8.
- Cheson BD, Horning SJ, Coiffier B, et al. Report of an international workshop to standardize response criteria for non-Hodgkin's lymphomas. NCI Sponsored International Working Group. *J Clin Oncol*. 1999;17:1244–1253.
- Cheson BD, Pfistner B, Juweid ME, et al. Revised response criteria for malignant lymphoma. *J Clin Oncol*. 2007;25:579–586.
- de Wit M, Bumann D, Beyer W, Herbst K, Clausen M, Hossfeld DK. Whole-body positron emission tomography (PET) for diagnosis of residual mass in patients with lymphoma. *Ann Oncol*. 1997;8:57–60.
- Le Roux PY, Gastinne T, Le Gouill S, et al. Prognostic value of interim FDG PET/CT in Hodgkin's lymphoma patients treated with interim response-adapted strategy: comparison of International Harmonization Project (IHP), Gallamini and London criteria. *Eur J Nucl Med Mol Imaging*. 2011;38:1064–1071.

10. Itti E, Juweid ME, Haioun C, et al. Improvement of early ^{18}F -FDG PET interpretation in diffuse large B-cell lymphoma: importance of the reference background. *J Nucl Med.* 2010;51:1857–1862.
11. Cashen AF, Dehdashti F, Luo J, Homb A, Siegel BA, Bartlett NL. ^{18}F -FDG PET/CT for early response assessment in diffuse large B-cell lymphoma: poor predictive value of international harmonization project interpretation. *J Nucl Med.* 2011;52:386–392.
12. Safar V, Dupuis J, Itti E, et al. Interim ^{18}F fluorodeoxyglucose positron emission tomography scan in diffuse large B-cell lymphoma treated with anthracycline-based chemotherapy plus rituximab. *J Clin Oncol.* 2012;30:184–190.
13. Han HS, Escalon MP, Hsiao B, Serafini A, Lossos IS. High incidence of false-positive PET scans in patients with aggressive non-Hodgkin's lymphoma treated with rituximab-containing regimens. *Ann Oncol.* 2009;20:309–318.
14. Shields AF, Grierson JR, Dohmen BM, et al. Imaging proliferation in vivo with ^{18}F -FLT and positron emission tomography. *Nat Med.* 1998;4:1334–1336.
15. Barthel H, Perumal M, Latigo J, et al. The uptake of 3'-deoxy-3'- ^{18}F fluorothymidine into L5178Y tumours in vivo is dependent on thymidine kinase 1 protein levels. *Eur J Nucl Med Mol Imaging.* 2005;32:257–263.
16. Jeong SY, Lee TH, Rhee CH, et al. 3'-deoxy-3'- ^{18}F fluorothymidine and O-(2- ^{18}F fluoroethyl)-L-tyrosine PET in patients with suspicious recurrence of glioma after multimodal treatment: initial results of a retrospective comparative study. *Nucl Med Mol Imaging.* 2010;44:45–54.
17. Park SH, Ryu JS, Oh SJ, et al. The feasibility of ^{18}F -fluorothymidine PET for prediction of tumor response after induction chemotherapy followed by chemoradiotherapy with S-1/oxaliplatin in patients with resectable esophageal cancer. *Nucl Med Mol Imaging.* 2012;46:57–64.
18. Herrmann K, Wieder HA, Buck AK, et al. Early response assessment using 3'-deoxy-3'- ^{18}F fluorothymidine-positron emission tomography in high-grade non-Hodgkin's lymphoma. *Clin Cancer Res.* 2007;13:3552–3558.
19. Zander T, Scheffler M, Nogova L, et al. Early prediction of nonprogression in advanced non-small-cell lung cancer treated with erlotinib by using ^{18}F fluorodeoxyglucose and ^{18}F fluorothymidine positron emission tomography. *J Clin Oncol.* 2011;29:1701–1708.
20. Contractor KB, Kenny LM, Stebbing J, et al. ^{18}F -3'-deoxy-3'-fluorothymidine positron emission tomography and breast cancer response to docetaxel. *Clin Cancer Res.* 2011;17:7664–7672.
21. Hermann K, Ott K, Buck AK, et al. Imaging gastric cancer with PET and the radio-tracers ^{18}F -FLT and ^{18}F -FDG: a comparative analysis. *J Nucl Med.* 2007;48:1945–1950.
22. Oh SJ, Mosdzianowski C, Chi DY, et al. Fully automated synthesis system of 3'-deoxy-3'- ^{18}F fluorothymidine. *Nucl Med Biol.* 2004;31:803–809.
23. Jerusalem G, Beguin Y, Fassotte MF, et al. Persistent tumor ^{18}F -FDG uptake after a few cycles of polychemotherapy is predictive of treatment failure in non-Hodgkin's lymphoma. *Haematologica.* 2000;85:613–618.
24. Fruchart C, Reman O, Le Stang N, et al. Prognostic value of early ^{18}F fluorodeoxyglucose positron emission tomography and gallium-67 scintigraphy in aggressive lymphoma: a prospective comparative study. *Leuk Lymphoma.* 2006;47:2547–2557.
25. Spaepen K, Stroobants S, Dupont P, et al. Early restaging positron emission tomography with ^{18}F -fluorodeoxyglucose predicts outcome in patients with aggressive non-Hodgkin's lymphoma. *Ann Oncol.* 2002;13:1356–1363.
26. Yoo C, Lee DH, Kim JE, et al. Limited role of interim PET/CT in patients with diffuse large B-cell lymphoma treated with R-CHOP. *Ann Hematol.* 2011;90:797–802.
27. Casasnovas RO, Meignan M, Berriolo-Riedinger A, et al. SUVmax reduction improves early prognosis value of interim positron emission tomography scans in diffuse large B-cell lymphoma. *Blood.* 2011;118:37–43.
28. Belhocine T, Spaepen K, Dusart M, et al. ^{18}F FDG PET in oncology: the best and the worst. *Int J Oncol.* 2006;28:1249–1261.
29. Herrmann K, Buck AK, Schuster T, et al. Predictive value of initial ^{18}F -FLT uptake in patients with aggressive non-Hodgkin lymphoma receiving R-CHOP treatment. *J Nucl Med.* 2011;52:690–696.
30. Moskowitz CH, Schoder H, Teruya-Feldstein J, et al. Risk-adapted dose-dense immunochemotherapy determined by interim FDG-PET in advanced-stage diffuse large B-cell lymphoma. *J Clin Oncol.* 2010;28:1896–1903.
31. Kasper B, Egerer G, Gronkowski M, et al. Functional diagnosis of residual lymphomas after radiochemotherapy with positron emission tomography comparing FDG- and FLT-PET. *Leuk Lymphoma.* 2007;48:746–753.