THIS MONTH IN JNM

Weber looks at the sometimes-puzzling phenomenon of brown-fat radiotracer uptake and recent innovations that promise to resolve some of the imaging difficulties it has posed for nuclear medicine specialists. **Page 1101**



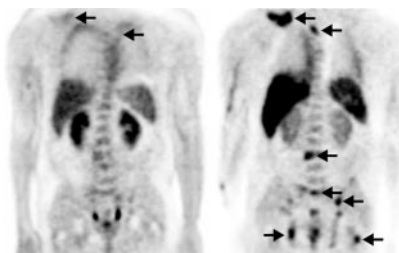

Goldsmith comments on difficulties in establishing the relationship between radiation-absorbed dose and radiobiologic response and advocates the determination of the microdosimetry of tracers on a microscopic and histopathologic scale. **Page 1104**

Strauss et al. assess current research on the relationship of ^{18}F -FDG localization to macrophage activity in atherosclerosis and note that this relationship is likely to be a key to predicting significant cardiac events. **Page 1106**

Kasama et al. present scintigraphic and other evidence suggesting that atrial natriuretic peptide can benefit cardiac sympathetic nerve activity and improve left ventricular remodeling in patients with acute heart failure. **Page 1108**

Kurata et al. report on a study using ^{123}I -MIBG imaging to determine whether kidney transplantation improves cardiac sympathetic nervous system function. **Page 1114**

Akashi et al. used ^{123}I -MIBG myocardial scintigraphy to uncover significant clues to the origins of reversible left ventricular dysfunction in patients with “takotsubo” cardiomyopathy. **Page 1121**

Slomka et al. introduce a novel “motion-frozen” technique to improve the image quality and accuracy of gated myocardial perfusion SPECT by eliminating the influence of cardiac left ventricular motion on display and quantification. **Page 1128**

Whone et al. discuss the results of a large, multiinstitutional study of ^{18}F -DOPA PET scans of patients with Parkinson’s disease, in an effort to provide centralized assessment of biomarkers of disease progression and therapy. **Page 1135**

Levivier et al. outline a technique that allows routine integration of functional PET data with stereotactic γ -knife neurosurgery in the treatment of brain tumors. **Page 1146**

Simonian et al. report on a dual-isotope technique for simultaneous measurement of gastric emptying and accommodation in a single test that could prove beneficial for patients with upper gastrointestinal symptoms. **Page 1155**

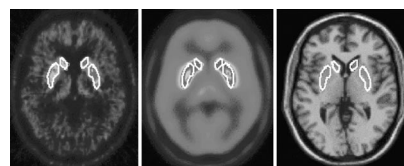

Becherer et al. compare ^{18}F -FDOPA PET and ^{111}In -labeled somatostatin receptor scintigraphy in imaging and staging of neuroendocrine tumors. **Page 1161**

de Jong et al. critique the assumption of homogeneous renal radioactivity in dose calculations for injected tracers and note the inadequacy of these assumptions for calculations in peptide receptor radionuclide therapy. **Page 1168**

Kushner presents a continuing education review of clinical presentation, staging, prognosis, treatment, and nuclear medicine imaging options in neuroblastoma. **Page 1172**

Tatsumi et al. report on the result of a study in rodents suggesting that drugs and environmental conditions can affect the high ^{18}F -FDG uptake of brown adipose tissue and suggest that such variables be considered routinely. **Page 1189**



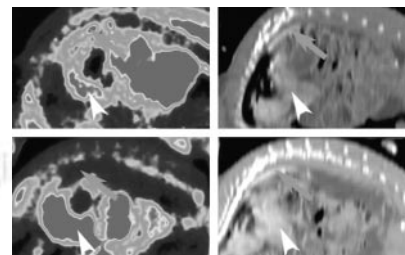

Sakuma et al. look at $^{99\text{m}}\text{Tc}$ labeling of myocardial microthromboemboli to provide both diagnostic and prognostic information on patients undergoing primary percutaneous transluminal coronary angioplasty. **Page 1194**

Rusckowski et al. present evidence that $^{99\text{m}}\text{Tc}$ -labeled bacteriophages may exhibit specific binding to bacteria and bacterial fragments, suggesting the possibility of effective imaging for both diagnosis of infection and assessment of treatment. **Page 1201**

Siaens et al. discuss the feasibility of and initial animal studies in SPECT of fungal infections with ^{123}I -labeled chitinase, a bacterium-derived enzyme. **Page 1209**

Rennen et al. investigate affinities to receptors on neutrophils and their suitability for infection imaging and suggest possible avenues for additional research. **Page 1217**

Koppe et al. detail the characteristics of a range of radionuclides and their potential for use in radioimmunotherapy of small peritoneal metastases of colorectal origin. **Page 1224**

Seltzer et al. provide new estimates for ^{11}C -acetate dosimetry in dynamic whole-body PET, suggesting that current recommended limits can be raised to improve overall image quality and tumor detection. **Page 1233**

González Trotter et al. assess the feasibility of quantitative murine ^{124}I -antibody fragment PET using a large-bore clinical scanner that accommodates multiple animals simultaneously. **Page 1237**

Ogawa et al. investigate the role of macrophages in ^{18}F -FDG accumulation in atherosclerotic lesions and the utility of PET in identifying vulnerable plaques. **Page 1245**

Liu et al. present a novel technique using $^{99\text{m}}\text{Tc}$ -glucarate high-resolution SPECT

for assessing the severity of myocardial injury induced by ischemia–reperfusion and point to possible applications in kinetic studies of new myocardial imaging agents. **Page 1251**

Konijnenberg et al. present a computational rat model to facilitate and standardize organ dosimetry studies of peptide receptor radionuclide therapy and offer conclusions from initial calculations for ^{111}In , ^{117}Lu , and ^{90}Y **Page 1260**

ON THE COVER

The “motion-frozen” technique improves the display and quantification of gated myocardial perfusion SPECT images. Three-dimensional phase-to-phase motion vectors are derived by sampling the epi- and endocardial surfaces. In this illustration of displacement vectors used in image warping, the end-systolic epicardial surface is shown with perfusion data represented in color. Displacement vectors (white) show local motion between end systole and end diastole. The end-diastolic position of the epicardial surface is marked with red points.





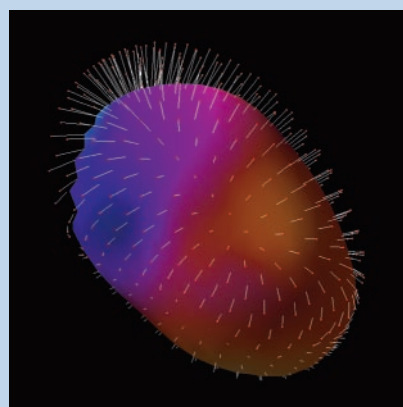

The Journal of
NUCLEAR MEDICINE

This Month in JNM

J Nucl Med. 2004;45:13A-14A.

This article and updated information are available at:
<http://jnm.snmjournals.org/content/45/7/13A>

Information about reproducing figures, tables, or other portions of this article can be found online at:
<http://jnm.snmjournals.org/site/misc/permission.xhtml>

Information about subscriptions to JNM can be found at:
<http://jnm.snmjournals.org/site/subscriptions/online.xhtml>

The Journal of Nuclear Medicine is published monthly.
SNMMI | Society of Nuclear Medicine and Molecular Imaging
1850 Samuel Morse Drive, Reston, VA 20190.
(Print ISSN: 0161-5505, Online ISSN: 2159-662X)

© Copyright 2004 SNMMI; all rights reserved.